p.N78S and p.R161Q germline mutations of the VHL gene are present in von Hippel-Lindau syndrome in two pedigrees

XIAO-PING QI^{1*}, WEN-TING LIU^{2*}, JIN-YU LI^{3*}, YUN DAI^{4*}, JU-MING MA¹, YAN ZHAO², JUN FEI¹, FENG LI¹, MAO SHEN¹, HANG-YANG JIN¹, ZHEN-GUANG CHEN¹, ZHEN-FANG DU², XIAO-LING CHEN² and XIAN-NING ZHANG²

¹Department of Urologic Surgery, The 117th PLA Hospital, Hangzhou, Zhejiang 310013;
²Department of Cell Biology and Medical Genetics, Research Center of Molecular Medicine, Institute of Cell Biology, Zhejiang University School of Medicine, Hangzhou, Zhejiang 310058; ³Department of Urologic Surgery, The 175th PLA Hospital, Zhangzhou, Fujian 363000; ⁴Department of Urologic Surgery, First Affiliated Hospital, Zhejiang University School of Medicine, Hangzhou, Zhejiang 310003, P.R. China

Received February 4, 2013; Accepted July 4, 2013

DOI: 10.3892/mmr.2013.1578

Abstract. Von Hippel-Lindau (VHL) disease is an autosomal dominant familial cancer syndrome. VHL is characterized by the development of renal cell carcinoma (RCC), hemangioblastomas of the central nervous system or retina and pheochromocytoma (PCC). RCC and PCC are known to be caused by germline mutations of six and ten genes, respectively. In the present study, 30 individuals from two unrelated pedigrees with type 2A and 2C VHL syndrome were investigated. The patients were clinically examined and treated by radical nephrectomy [or nephron-sparing surgery (NSS)] and cortical-sparing adrenalectomy (CSA), and all members of the two families underwent genetic screening. Two members from the first family were diagnosed with PCC and RCC, and three individuals from the second family who had only hypertension were diagnosed with PCC. Heterozygous variants of the VHL gene, c.A233G (p.N78S) within exon 1 and c.G482A (p.R161Q) within exon 3, were verified, respectively. Surgery was performed on all the patients, with the exception of an asymptomatic 5-year-old p.N78S male in family 1, in addition to genetic testing and genetic counseling. Further patient

*Contributed equally

Key words: pheochromocytoma, renal cell carcinoma, VHL gene, von Hippel-Lindau syndrome

follow-up was warranted with regard to blood pressure and health, although normal blood pressure and no local recurrence and distant metastasis of VHL were observed previously. The present study suggests that molecular genetic testing may aid the diagnosis and clinical management of VHL syndrome.

Introduction

Von Hippel-Lindau (VHL) disease (OMIM 193300) is an autosomal dominant familial cancer syndrome that increases susceptibility to several benign and malignant tumors, including central nervous system (CNS) hemangioblastomas, renal cysts and renal cell carcinoma (RCC), as well as pheochromocytoma (PCC). Additional tumors, such as pancreatic and endolymphatic sac tumors and epididymal and broad ligament cystadenomas, have also been previously described (1-6). VHL syndrome accounts for ~1/3 of patients with CNS hemangioblastoma, >50% of those with retinal angioma, 1%of those with RCC, 50% of those with apparently isolated familial PCC and 11% of those with an apparently sporadic PCC (7-9). VHL is present at a frequency of 1 in 36,000 live births in Eastern England (2,5). Similar to other hereditary syndromes, VHL has its own clinical classification based on genotype-phenotype associations. Based on clinical symptoms, patients with low-risk PCC (<5%) are classified as VHL type 1 and those with high-risk PCC (>60%) as VHL type 2. VHL type 2, according to 7-20% of VHL kindreds, is further subdivided into three hypotypes, 2A (patients with a low risk for RCC), 2B [patients with an increased risk (~70%) for RCC] and 2C (affected members with isolated PCC) (1,2,10).

VHL, the gene responsible for VHL disease, was identified in 1993 (11). It is a pleiotropic tumor suppressor gene located on chromosome 3 (3p25.3) that is widely expressed in fetal and adult tissues (11,12). Several *VHL* germline mutations have been identified in individuals with VHL disease, as well as somatic mutations in sporadic tumors (5,13-16). VHL type 1 families frequently harbor larger deletions and nonsense mutations in addition to missense variants in the *VHL* gene, and

Correspondence to: Professor Ju-Ming Ma, Department of Urologic Surgery, The 117th PLA Hospital, 14 Lingyin Road, Hangzhou, Zhejiang 310013, P.R. China E-mail: majm117@sina.com

Professor Xian-Ning Zhang, Department of Cell Biology and Medical Genetics, Research Center of Molecular Medicine, Institute of Cell Biology, Zhejiang University School of Medicine, 866 Yuhangtang Road, Hangzhou, Zhejiang 310058, P.R. China E-mail: zhangxianning@zju.edu.cn

patients with type 2 disease carry missense mutations almost exclusively (5,10). Up to 96% of patients with PCC have missense mutations (10).

The first VHL case with a germline mutation in China was reported by Huang *et al* (17) in 2004. In the present study, two frequent *VHL* germline mutations, c.A233G (p.N78S) and c.G482A (p.R161Q), are described in two families with type 2A and 2C VHL syndrome. Patients underwent surgery and were subsequently followed up.

Materials and methods

Patients. Two VHL syndrome pedigrees were investigated in this study; family 1, a three-generation pedigree including 6 individuals (Fig. 1A), and family 2, a four-generation pedigree containing 24 individuals (Fig. 1B). The present study was conducted in accordance with the Declaration of Helsinki and was approved by the Ethics Committees of the 117th PLA Hospital and Zhejiang University (Hangzhou, China). Written informed consent was provided by all the subjects in this study.

In family 1, the proband (F1-II-1), a 31-year-old male patient, presented with headache, paroxysmal hypertension (150-178/100-120 mmHg) and dizzy spells in 2009 with a 4-year history. Ultrasound (US) and magnetic resonance imaging (MRI) scans confirmed single masses, multiple tumors and multiple cysts in the right adrenal glands, bilateral kidney and pancreas, respectively (Fig. 2A and B). Following treatment with α -blockers, the patient underwent right adrenal tumorectomy and right nephron-sparing surgery (NSS). Right PCC and multiple right RCCs (Fuhrman Grade 2) were confirmed by histopathological examination. In 2012, the patient was diagnosed with bilateral epididymal head multiple nodules. Bilateral epididymal tubercle resection was performed and epididymal papillary adenoma was confirmed by histopathological examination. Additionally, the patient's younger brother (F1-II-3, 30 years old) presented with multiple right renal masses, epididymal nodules and multiple pancreatic cysts (Fig. 2C and D). Radical right nephrectomy was performed and histopathological analysis revealed right RCC with hemorrhagic cyst (Fuhrman Grade 2; Table I).

In family 2, the proband (F2-II-11), a 45-year-old female patient, presented with paroxysmal hypertension (180-210/100-120 mmHg), headache, palpitations and hyperhidrosis in 1985 at the age of 18. US scans showed an isolated mass in the right adrenal gland. Following treatment with α -blockers and phenoxybenzamine orterazosin hydrochloride, the patient underwent right adrenal tumorectomy, and PCC was confirmed by histopathological examination. In 2002, the son of the proband (F2-III-9, 9 years old) also presented with paroxysmal hypertension (140-160/100-110 mmHg) and headache. Biochemical examination indicated increased serum catecholamines, and an isolated mass in the right adrenal gland was confirmed by US and CT scans. Following treatment with α -blockers, right adrenal tumorectomy was performed. Histopathological analysis revealed a right adrenal PCC. In 2010, when the patient was 17 years old, laparoscopic adrenal tumorectomy with carbon dioxide pneumoperitoneum was performed based on the evidence of paroxysmal hypertension, headache, elevated serum catecholamines and

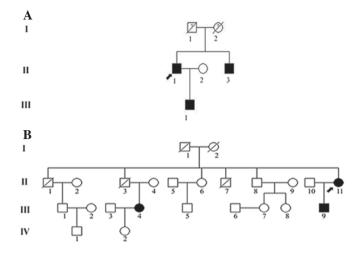

Figure 1. (A) Pedigree 1 with VHL type 2A; (B) Pedigree 2 with VHL type 2C. Arrows indicate probands. VHL, von Hippel-Lindau syndrome.

a mass in the left adrenal gland, but without right adrenal gland abnormalities. PCC was confirmed by histopathological examination. Another patient, the niece of the proband (F2-III-4, 33 years old), presented with headache, sustained hypertension, dizzy spells and excess serum catecholamines. Bilateral masses in the adrenal glands were confirmed by US and CT scans when the patient was 28 years old in 2007. High-dosage al blockade with doxazosin mesylate and hydrocortisone cortisol were administered prior to operation, and partial bilateral laparoscopic adrenalectomy with carbon dioxide pneumoperitoneum was performed. Histopathological examination indicated bilateral PCC. The 38-year-old father of this patient (F2-II-3, the proband's brother) succumbed to hypertensive intracerebral hemorrhage 21 years prior to this study (Table I). Among the members of family 2, three were diagnosed with PCC as the only symptom and no other systematic tumors, including CNS hemangioblastomas, renal cysts or RCC, were identified.

All five patients (F1-II-1, F1-II-3, F2-II-11, F2-III-4 and F2-III-9) were followed up. Biochemical and imaging examination did not reveal any evidence of recurrence of PCC and RCC and blood pressure returned to normal, with the exception of one case (patient F1-II-1) where left RCC remained evident and the patient agreed to undergo scheduled left NSS at a later stage. Patient F2-III-4 required steroid replacement therapy. However, patients F2-III-4 and F2-III-9 with bilateral tumorectomy or partial adrenalectomy did not develop adrenocortical insufficiency or Addisonian crisis during the period of observation.

Mutation analysis. Peripheral blood samples were collected for mutation analysis of the *RET* proto-oncogene and *VHL* tumor suppressor gene. Genomic DNA was extracted from whole-blood samples using the QIAamp blood kit (Qiagen, Hilden, Germany) according to the manufacturer's instructions. Polymerase chain reaction (PCR) amplification of all exons and the flanking splice junctions of *RET* and *VHL* was performed, followed by direct bidirectional DNA sequencing. One hundred unrelated controls with a similar ethnic background were also included in this study.

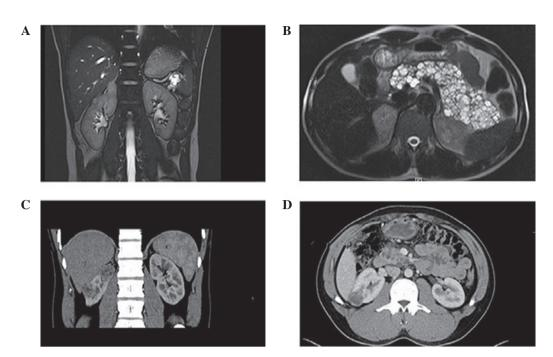

Figure 2. (A and B) A 31-year-old male patient from family 1 (F1-II-1). Abdominal magnetic resonance imaging (MRI) indicated a right adrenal tumor, bilateral multiple renal masses and multiple pancreatic cysts. (C and D) Brother of patient F1-II-1 (F1-II-3, 30 years old). Computed tomography of the abdomen showed multiple solid/cystic lesions in the right kidney and multiple pancreatic cysts. PCC and RCC were confirmed by pathological examination. PCC, pheochromocytoma; RCC, renal cell carcinoma.

Results

In family 1 with type 2A VHL syndrome, we identified a heterozygous variant, c.A233G (p.N78S), within exon 1 of the *VHL* gene in two affected cases and one clinically normal family member (F1-III-1, the proband's 5-year-old son; Fig. 3A). A heterozygous nucleotide substitution within exon 3 of the *VHL* gene, c.G482A (p.R161Q), was identified in the proband (F2-II-11) and two additional cases (F2-III-4 and F2-III-9) of family 2 with VHL type 2C (Fig. 3B). No mutants of the *RET* gene were identified in these cases.

Discussion

VHL disease-related PCC is a tumor of the main sympathetic paraganglion, the adrenal medulla, which is complicated by hypertension. PCC is usually benign, with ~20% malignant cases (18). Molecular genetic studies suggest that ~50% of individuals with apparent familial non-syndromic PCC have VHL germline mutations (18). Previous studies have shown that PCC occurs sporadically or as part of hereditary tumor-predisposition syndromes caused by germline mutations affecting one of the ten following susceptibility genes: VHL, RET, SDHA, SDHB, SDHC, SDHD, SDHAF2, NF1, TMEM127 or MAX (Table II) (1,2,19-27). The majority of familial cases of PCC and 10-20% of sporadic cases carry germline mutations of these genes (4). RCC represents 90-95% of neoplasms arising from the kidney, which is an important cause of death in VHL disease (7). RCC is rare in children and young adults, and occurs in both a nonfamilial and familial form. Hereditary RCC accounts for ~4% of RCC, including the following disorders: VHL disease; hereditary leiomyomatosis related to FH gene mutation;

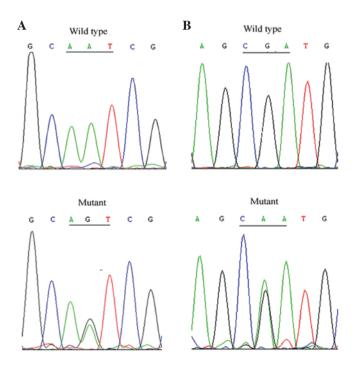

Figure 3. (A) DNA sequencing results showed a heterozygous A-to-G transition at the nucleotide position 233 (p.N78S) of the *VHL* gene in family 1. (B) DNA sequencing results showed a heterozygous G-to-A transition at the nucleotide position 482 (p.R161Q) of the *VHL* gene in family 2.

tuberous sclerosis, which results from the germline mutation of *TSC1* and *TSC2* genes; hereditary papillary renal cell carcinoma (HPRCC), which is associated with *MET* gene; and the gene responsible for Birt Hogg-Dubé syndrome, which has been reported to be the *FLCN* gene (Table II) (28-31). In a familial form, RCC occurs at an early age (with

		A rea of oncef	VHI	Cotacholomina can'in lavial (n.c./l)	Tumor size (cm)	ze (cm)		
Individual	Gender	Age at Unset (years)	mutation	(normal: DA, 100; E, 600; NE, 100)	PCC	RCC	Operation	Histology
F1-11-1	W	31	p.N78S	1	R, 4.1x3.4x3.9	R, 1.0x1.0x1.0; L, 1.0x1.0x0.8	R-Tumorectomy; R-NSS; Scheduled left NSS later	R-PCC, Bi-RCC
F1-II-3	Μ	30	p.N78S	ı	I	R, 4.0x3.0x2.5	Radical R-nephrectomy	R-RCC
F1-III-1	Μ	S	p.N78S	ı	I	ı		I
F2-II-11	Н	18	p.R161Q	ı	R, 5.5x4.5x2.8	ı	Tumorectomy	R-PCC
F2-III-9	W	9(R)/17(L)	p.R161Q	Elevated (DA, 88.64; E, 106.23; NE, 827.15)/Elevated (DA, 600.36; E. 297.94: NE, 1093.84)	L, 7.0x5.5x3.4; R, 5.6x3.8x3.0	I	Tumorectomy	Bi-PCC/He
F2-III-4	Ц	28	p.R161Q	Elevated (DA, 268.63; E, 1270.3; NE, 1802.25)	L, 6.0x4.7x3.5; R, 3.5x2.8x2.5	I	Bi-partial adrenalectomy	Bi-PCC/Si
RCC, renal cell carcinoma; l ochronous; Si, simultaneous.	ell carcinoma , simultaneou	; PCC, pheochrome is.	ocytoma; M, ma	RCC, renal cell carcinoma; PCC, pheochromocytoma; M, male; F, female; DA, dopamine; E, epinephrine; NE, norepinephrine; R, right; L, left; NSS, nephron sparing surgery; Bi-, bilateral; He, heter- ochronous; Si, simultaneous.	NE, norepinephrine; R	R, right; L, left; NSS, n	ephron sparing surgery; Bi-, bilat	eral; He, heter-

the exception of HPRCC) and usually presents bilaterally with a high incidence (7,31). According to a recent study, 20/255 patients (7.8%) with hereditary leiomyomatosis and RCC were reported to have primary adrenal lesions, including 4 patients with bilateral adrenal lesions and 4 with multiple nodules (28). Therefore, in future studies on PCC and RCC patients, targeted regions (all exons of VHL, RET, SDHA, SDHB, SDHC, SDHD, SDHAF2, NF1, TMEM127, MAX, FH, TSC1, TSC2, MET and FLCN) or exome sequencing should be analyzed (32).

The VHL gene has been conserved throughout evolution and is found in all multicellular organisms. The two VHL gene products, pVHL, a 30-kDa full-length protein [p30, 213 amino acids, NM 000551.2 (variant 1 mRNA)], and a 19-kDa protein [p19, 160 amino acids, NM_198156.1 (variant 2 mRNA)], suppress tumor formation in nude mice and regulate hypoxia-inducible factor- α (HIF- α) (33,34). pVHL has two domains, the β domain (N-terminal β -sheet domain), which contains a macromolecular binding site, and an α domain (N-terminal α -helical domain), which interacts with elongin C (35). The region between codon 75-82 is located in the β -binding domain of VHL protein; thus, the p.N78S mutation interferes with HIF binding, which results in the excessive transcription of HIF target genes, such as vascular endothelial growth factor (13). Codon 161 is located in the α domain and interacts with elongin C. The mutation in the α domain affects VHL tumor suppressor activity (36,37). Through errors in chromosomal replication during cell division, additional genes or modifying factors may be involved in the genetic basis of VHL (37).

VHL genotype-phenotype correlations have been previously established (5,17). The p.N78S mutation has been reported to be associated with PCC, RCC and CNS hemangioblastomas (8). The p.R161Q mutation was first reported by Tong *et al* (38) in Chinese VHL patients who had non-syndromic familial PCC without hypertension and is also known to be associated with retinal and CNS hemangioblastoma and RCC (10). For patients included in the present study, *VHL* mutations were consistent with the type 2A and 2C phenotypes. In particular, p.R161Q was associated with PCC with hypertension syndrome, and p.N78S had a more severe clinical phenotype (RCC and bilateral PCC) compared with p.R161Q. However, none of the mutations were associated with CNS hemangioblastomas.

The identification of the VHL tumor suppressor gene facilitates the diagnosis of VHL disease, particularly in patients who do not meet the clinical diagnostic criteria. It also has important implications on the estimation of risk for the development of further tumors in patients and of VHL disease in their relatives. In family 1, a young family member (F1-III-1, 5 years old) did not have an evident clinical phenotype but carried the p.N78S mutation. The identification of the VHL tumor suppressor gene is beneficial for the early prevention and treatment of VHL syndrome. Additionally, the mean age at diagnosis of PCC and RCC in VHL is ~30 and ~40 years, respectively (39,40). However, according to a clinical report, a 2.75-year-old female patient with PCC was found to carry a p.R161Q germline mutation (40). This is the youngest patient with PCC reported to date. For patients in the present study, the age of onset for patient F2-III-9 was 9 years, while the other two patients were 18 and 28 years

Table I. Clinical presentations of RCC and PCC with VHL mutations.

Table II. Summary of susceptionity genes associated with I CC and KCC.	Table II. Summary	y of susceptibility genes	s associated with PCC and RCC.
--	-------------------	---------------------------	--------------------------------

Gene (location)	Protein function	Clinical phenotype	(Ref.)
<i>RET</i> (10q11.2)	Tyrosine kinase receptor that plays a crucial role in regulating cell proliferation, migration, differentiation and survival through embryogenesis.	Multiple endocrine neoplasia type 2 (MEN 2)-autosomal dominantly inherited predisposition to medullary thyroid carcinoma and PCC. MEN 2A is characterized by medullary thyroid carcinoma, PCC and primary hyperparathyroidism. MEN 2B is characterized by medullary thyroid carcinoma, PCC and developmental anomalies (e.g., Marfanoid habitus and mucosal neuromas). PCCs in MEN 2 are characteristically adrenal and benign.	(22)
VHL (3p25)	Short protein with potent tumor suppressive activity.	Von Hippel-Lindau disease, autosomal dominantly inherited predisposition to PCC, retinal and cerebellar hemangioblastomas clear RCC, non-secretory pancreatic neuroendocrine tumors, endolymphatic tumors and visceral cysts (renal, pancreatic and epididymal). Rarely head and neck paragangliomas. Epididymal cystadenomas.	, (1)
<i>SDHA</i> (5p15)	Flavoprotein catalytic subunit of Complex II.	Autosomal dominantly inherited predisposition to PCC, head and neck paragangliomas (though infrequent cause of these tumors) (autosomal recessively inherited juvenile encephalopathy or neonatal cardiomyopathy).	(23)
<i>SDHB</i> (1p36)	Iron-sulfur protein catalytic subunit of Complex II.	Autosomal dominantly inherited predisposition to PCC, head and neck paragangliomas and renal cell carcinoma. High frequency of extra-adrenal PCC and malignancy.	(24)
<i>SDHC</i> (1q21)	One of the two transmembrane subunits of Complex II of the respiratory chain.	Autosomal dominantly inherited predisposition to head and neck paragangliomas, PCC.	(19)
<i>SDHD</i> (11q23)	One of the two transmembrane subunits of Complex II of the respiratory chain.	Autosomal dominantly inherited predisposition to parasympathetic head and neck paragangliomas and PCC. Tumor development generally occurs only in individuals who have inherited the mutation from their father (i.e., parent-of-origin effects on disease phenotype).	(20)
<i>SDHAF2</i> (11q12.2)	Mitochondrial assembly factor for Complex II, interacts directly with SDHA.	Autosomal dominantly inherited predisposition to head and neck paragangliomas and PCC.	(25)
<i>NF1</i> (17q11.2)	Studies on animal models show that homozygous mutant mice for the NF1 gene display a variety of developmental abnormalities leading to midgestation lethality.	Neurofibromatosis type 1 (von Recklinghausen disease) autosomal dominantly inherited predisposition to PCC, peripheral nervous system tumors (cutaneous, nodular and plexiform neurofibromas),intestinal and gastrointestinal stromal cell tumors, malignant gliomas and juvenile chromic leukemias.	(26)
<i>TMEM127</i> (2q11.2)	Transmembrane protein involved in protein trafficking.	Autosomal dominantly inherited predisposition to PCC and head and neck paragangliomas. Relatively late mean age of diagnosis (compared to VHL disease and SDHB mutations).	(27)
<i>MAX</i> (14q23)	Component of the MYC-MAX-MXD1 network and regulates cell proliferation, differentiation and apoptosis.	Autosomal dominant inheritance of bilateral PCC, confirming the association between genetic abnormalities and multiple tumors. An association with malignancy was also found.	(21)
FH (1q42-43)	FH is a Krebs cycle enzyme that converts fumarate to malate.	Hereditary leiomyomatosis and RCC is an autosomal dominant disorder characterized familial with an aggressive form of papillary kidney cancer and the development of cutaneous and uterine leiomyomas.	(28)
<i>TSC1</i> (9q34) and <i>TSC2</i> (16p13.3)	Proteins act as tumor growth suppressors, agents that regulate cell proliferation and differentiation.	Tuberous sclerosis or tuberous sclerosis complex is a rare multi-system genetic disease that causes non-malignant tumors to grow in the brain and on other vital organs such as the kidneys, heart, eyes, lungs and skin.	(29)

Table II.	Continued.
-----------	------------

Gene (location)	Protein function	Clinical phenotype	(Ref.)
<i>MET</i> (7q31)	MET transmembrane protein is a tyrosine kinase receptor which induces proliferation and differentiation of epithelial and endothelial cells, cell branching and invasion.	Hereditary papillary renal carcinoma is an autosomal dominant renal cancer syndrome in which affected individuals are at risk of developing multifocal bilateral type 1 papillary renal carcinoma.	(30)
<i>FLCN</i> (17q11.2)	FLCN forms a complex with folli- culin-interacting proteins (FNIP1 and FNIP2). These components intern bind to AMP-activated protein kinase.	Birt-Hogg-Dubé syndrome is an autosomal dominant disease, and affected individuals develop cutaneous fibrofolliculomas, pulmonary cysts, spontaneous pneumothoraces and renal tumors.	(31)

PCC, renal cell carcinoma; RCC, pheochromocytoma; SDHA, succinate dehydrogenase, subunit A; SDHB, succinate dehydrogenase, subunit B.

old when they were diagnosed with PCC. Thus, molecular genetic testing and genetic counseling for patients with PCC and RCC should be performed at an early age. Early diagnosis of VHL would be beneficial, since regular surveillance for tumors and early intervention are suggested to result in better prognosis.

Numerous studies have shown that VHL patients treated with NSS have a high incidence of local recurrence of new primary tumors, but a low risk of distant metastasis. Approximately 25% of VHL patients with more advanced RCC (>3 cm) develop metastatic disease (41,42). Radical bilateral nephrectomy should be performed when RCC >3 cm, and renal transplantation is required. Bilateral PCC is usually treated by CSA (adrenal tumorectomy or partial adrenalectomy). Patients may avoid hormone replacement, but there would be the risk of late recurrence. Total adrenalectomy may be considered as an alternative when there is a high incidence of multiple bilateral adrenal masses and large tumors; however, life-long steroid replacement is required. All the patients should be followed up regularly to aid the identification of the processing adrenocortical insufficiency or Addisonian crisis (3).

In the present study, the p.N78S mutation patient (F1-II-1) with multiple bilateral RCC (1.0 and 1.0 cm) and right PCC (4.1 cm) was subjected to right NSS and right CSA. The left RCCs were observed using imaging and exhibited no marked enlargement, while locoregional recurrence, distant metastasis and/or CNS were not found in two cases (F1-II-1 and F1-II-3) 39 and 6 months after the surgery, respectively. Among the three p.R161Q mutation patients, one (F2-III-9) had a left PCC 8 years after presenting with a right PCC at 9 years of age, one (F2-III-4) had simultaneous bilateral PCC and the other (F2-II-11) only presented with a right PCC at 18 years of age. All of them underwent bilateral or unilateral CSA and adrenocortical function was normal without steroid replacement. Therefore, identification of the underlying mutation not only confirms the diagnosis, but also provides useful information for genetic counseling and subsequent management decision making.

Acknowledgements

The authors thank all the patients and their families who agreed to participate in this study. This study was supported by the Key Scientific Research Project of Nanjing Military Command, China (09Z038 and 10Z036) and the National 973 Basic Research Program of China (2013CB911300)

References

- 1. Huang Y, Zhou D, Liu J, Zhou P, Li X and Wang Z: Germline mutations of the VHL gene in seven Chinese families with von Hippel-Lindau disease. Int J Mol Med 29: 47-52, 2012.
- Qi XP, Ma JM, Du ZF, *et al*: RET germline mutations identified by exome sequencing in a Chinese multiple endocrine neoplasia type 2A/familial medullary thyroid carcinoma family. PLoS One 6: e20353, 2011.
- 3. Qi XP, Chen XL, Ma JM, *et al*: RET proto-oncogene genetic screening of families with multiple endocrine neoplasia type 2 optimizes diagnostic and clinical management in China. Thyroid 22: 1257-1265, 2012.
- Gimenez-Roqueplo AP, Dahia PL and Robledo M: An update on the genetics of paraganglioma, pheochromocytoma, and associated hereditary syndromes. Horm Metab Res 44: 328-333, 2012
- 5. Vicha A, Holzerova M, Krepelova A, *et al*: Molecular cytogenetic characterization in four pediatric pheochromocytomas and paragangliomas. Pathol Oncol Res 17: 801-808, 2011.
- 6. Santarpia L, Lapa D and Benvenga S: Germline mutation of von Hippel-Lindau (VHL) gene 695 G>A (R161Q) in a patient with a peculiar phenotype with type 2C VHL syndrome. Ann N Y Acad Sci 1073: 198-202, 2006.
- Richards FM, Payne SJ, Zbar B, Affara NA, Ferguson-Smith MA and Maher ER: Molecular analysis of de novo germline mutations in the von Hippel-Lindau disease gene. Hum Mol Genet 4: 2139-2143, 1995.
- Neumann HP, Bausch B, McWhinney SR, et al: Germline mutations in nonsyndromic phaeochromocytoma. N Engl J Med 346: 1459-1466, 2002.
- 9. Neumann HP, Bender BU, Berger DP, *et al*: Prevalence, morphology and biology of renal cell carcinoma in von Hippel-Lindau disease compared to sporadic renal cell carcinoma. J Urol 160: 1248-1254, 1998.
- 10. Gong K, Zhang N, Zhang K and Na Y: The relationship of erythropoietin overexpression with von Hippel-Lindau tumour suppressor gene mutations between hypoxia-inducible factor- 1α and -2α in sporadic clear cell renal carcinoma. Int J Mol Med 26: 907-912, 2010.

- Latif F, Tory K, Gnarra J, et al: Identification of the von Hippel-Lindau disease tumor suppressor gene. Science 260: 1317-1320, 1993.
- Cantley J, Selman C, Shukla D, *et al*: Deletion of the von Hippel-Lindau gene in pancreatic beta cells impairs glucose homeostasis in mice. J Clin Invest 119: 125-135, 2009.
- Crossey PA, Richards FM, Foster K, et al: Identification of intragenic mutations in the von Hippel-Lindau disease tumour suppressor gene and correlation with disease phenotype. Hum Mol Genet 3: 1303-1308, 1994.
- 14. Glavac D, Neumann HP, Wittke C, *et al*: Mutations in the VHL tumor suppressor gene and associated lesions in families with von Hippel-Lindau disease from central Europe. Hum Genet 99: 271-280, 1996.
- Eng C, Crossey PA, Mulligan LM, *et al*: Mutations in the RET protooncogene and the von Hippel-Lindau disease tumour suppressor gene in sporadic and syndromic phaeochromocytomas. J Med Genet 32: 934-937, 1995.
- Kondo K, Yao M, Yoshida M, *et al*: Comprehensive mutational analysis of the VHL gene in sporadic renal cell carcinoma: relationship to clinicopathological parameters. Genes Chromosomes Cancer 34: 58-68, 2002.
- Huang YR, Zhang J, Wang JD and Fan XD: Genetic study of a large Chinese kindred with von Hippel-Lindau disease. Chin Med J (Engl) 117: 552-557, 2004.
- Opocher G and Schiavi F: Genetics of pheochromocytoma and paragangliomas. Best Pract Res Clin Endocrinol Metab 24: 943-956, 2010.
- Peczkowska M, Cascon A, Prejbisz A, et al: Extra-adrenal and adrenal phaeochromocytomas associated with a germline SDHC mutation. Nat Clin Pract Endocrinol Metab 4: 111-115, 2008.
- 20. Astuti D, Douglas F, Lennard TW, *et al*: Germline SDHD mutation in familial phaeochromocytoma. Lancet 357: 1181-1182, 2001.
- Comino-Mendez I, Gracia-Aznarez FJ, Schiavi F, et al: Exome sequencing identifies MAX mutations as a cause of hereditary pheochromocytoma. Nat Genet 43: 663-667, 2011.
- 22. Eng, C, Clayton D, Schuffeneckeret I, et al: The relationship between specific RET proto-oncogene mutations and disease phenotype in multiple endocrine neoplasia type 2. International RET mutation consortium analysis. JAMA 276: 1575-1579, 1996.
- 23. Korpershoek E, Favier J, Gaal J, et al: SDHA immunohistochemistry detects germline SDHA gene mutations in apparently sporadic paragangliomas and pheochromocytoma. J Clin Endocrinol Metab 96: E1472-E1476, 2011.
- 24. Astuti D, Latif F, Dallol A, *et al*: Gene mutations in the succinate dehydrogenase subunit SDHB cause susceptibility to familial pheochromocytoma and to familial paraganglioma. Am J Hum Genet 69: 49-54, 2001.
- Bayley JP, Kunst HP, Cascon A, *et al*: SDHAF2 mutations in familial and sporadic paraganglioma and phaeochromocytoma. Lancet Oncol 11: 366-372, 2010.
 Bausch B, Koschker AC, Fassnacht M, *et al*: Comprehensive
- Bausch B, Koschker AC, Fassnacht M, et al: Comprehensive mutation scanning of NF1 in apparently sporadic cases of pheochromocytoma. J Clin Endocrinol Metab 91: 3478-3481, 2006.

- 27. Neumann HP, Sullivan M, Winter A, *et al*: Germline mutations of the TMEM127 gene in patients with paraganglioma of head and neck and extraadrenal abdominal sites. J Clin Endocrinol Metab 96: E1279-E1282, 2011.
- Shuch B, Ricketts CJ, Vocke CD, *et al*: Adrenal nodular hyperplasia in hereiditary leiomyomatosis and renal cell cancer. J Urol 189: 430-435, 2013.
- 29. Dabora SL, Jozwiak S, Franz DN, *et al*: Mutational analysis in a cohort of 224 tuberous sclerosis patients indicates increased severity of TSC2, compared with TSC1, disease in multiple organs. Am J Hum Genet 68: 64-80, 2001.
- Schmidt L, Junker K, Weirich G, et al: Two North American families with hereditary papillary renal carcinoma and identical novel mutations in the MET proto-oncogene. Cancer Res 58: 1719-1722, 1998.
- 31. Toro JR, Wei MH, Glenn GM, et al: BHD mutations, clinical and molecular genetic investigations of Birt-Hogg-Dubé syndrome: a new series of 50 families and a review of published reports. J Med Genet 45: 321-331, 2008.
- 32. Qi XP, Du ZF, Ma JM, et al: Genetic diagnosis of autosomal dominant polycystic kidney disease by targeted capture and next-generation sequencing: utility and limitations. Gene 516: 93-100, 2013.
- 33. Iliopouluos O, Levy AP, Jiang C, Kaelin WG Jr and Goldberg MA: Negative regulation of hypoxia-inducible genes by the von Hippel-Lindau protein. Proc Natl Acad Sci USA 93: 10595-10599, 1996.
- Stebbins CE, Kaelin WG Jr and Pavletich NP: Structure of the VHL-ElonginC-ElonginB complex: implications for VHL tumor-suppressor function. Science 284: 455-461, 1999.
- 35. Okuda H, Hirai S, Takaki Y, *et al*: Direct interaction of the beta-domain of VHL tumor suppressor protein with the regulatory domain of atypical PKC isotypes. Biochem Biophys Res Commun 263: 491-497, 1999.
- Domene C and Illingworth CJ: Effects of point mutations in pVHL on the binding of HIF-1α. Proteins 80: 733-746, 2012.
- 37. Arjumand W and Sultana S: Role of VHL gene mutation in human renal cell carcinoma. Tumour Biol 33: 9-16, 2012.
- Tong AL, Zeng ZP, Li HZ, *et al*: von Hippel-Lindau gene mutation in non-syndromic familial pheochromocytomas. Ann N Y Acad Sci 1073: 203-207, 2006.
- 39. Akcaglar S, Yavascaoglu I, Vuruskan H and Oktay B: Genetic evaluation of von Hippel-Lindau disease for early diagnosis and improved prognosis. Int Urol Nephrol 40: 615-620, 2008.
- 40. Sovinz P, Urban C, Uhrig S, *et al*: Pheochromocytoma in a 2.75-year-old-girl with a germline von Hippel-Lindau mutation Q164R. Am J Med Genet A 152A: 1752-1755, 2010.
- 41. Walther MM, Choyke PL, Glenn G, Lyne JC, Rayford W, Venzon D and Linehan WM: Renal cancer in families with hereditary renal cancer: Prospective analysis of a tumor size threshold for renal parenchymal sparing surgery. J Urol 161: 1475-1479, 1999.
- 42. Steinbach F, Novick AC, Zincke H, *et al*: Treatment of renal-cell carcinoma in von Hippel-Lindau disease: a multicenter study. J Urol 153: 1812-1816, 1995.