

Large hemorrhage due to venipuncture in the elbow of a patient with severe hemophilia: A case report and literature review

JINGTONG LYU, WENJIE WU, ZHOU XIANG and FUGUO HUANG

Department of Orthopedics, West China Hospital, Sichuan University, Chengdu, Sichuan 610064, P.R. China

Received September 26, 2014; Accepted August 6, 2015

DOI: 10.3892/etm.2016.2990

Abstract. Hemophilia A, which is the most common form of hemophilia, is caused by a deficiency of clotting factor VIII. The incidence of hemophilia A is 1:10,000 people worldwide. The most common complication associated with hemophilia A is bleeding into joints, predominantly the knees, ankles, and elbows, which may lead to destruction or osteoarthritis of the specific joint. Various degrees of disability may follow these initial or recurrent hemorrhages. Subsequent to improvements in medical management, patients with hemophilia A currently have a life expectancy similar to that of the normal population. However, the management of patients with hemophilia A remains a clinical challenge for various reasons, including the lack of reliable and cost-effective treatment, and the high risk of intra- or post-operative hemorrhages. Large hemorrhages due to the phlebotomizing of young patients are very rare. To the best of our knowledge, the present case is the first report regarding the occurrence of a large hemorrhage due to venipuncture in the elbow of a patient with hemophilia A, and discusses the pathogenesis, clinical manifestation, and the medico-surgical treatment of this patient.

Introduction

In patients with hemophilia A, a crucial problem is the prevalence of factor VIII, treatment for which may be expensive. The most common complication associated with hemophilia A is bleeding into joints, predominantly the knees, ankles and elbows, which may lead to destruction or osteoarthritis of the joint. Various degrees of disability may follow these initial or recurrent hemorrhages.

Hemorrhage of the central nervous system is the most serious manifestation of the disease. A previous study

described the case of a 12-year-old boy with severe hemophilia A, in which a short half-life recombinant factor VII (rFVII) was administered to the bleeding patients at 2 h intervals. Subsequently, the dosage interval may be increased to 3, 4 or 6 h depending on the bleeding. Large hemorrhages due to the phlebotomizing of young patients are very rare. To the best of our knowledge, the present case is the first report regarding the occurrence of a large hemorrhage due to venipuncture in the elbow of a patient with hemophilia A.

Case report

A 22-year-old boy was diagnosed with hemophilia A 20 years prior to the present report, despite no relevant family history of hemophilia. Written informed consent was obtained from the patient. One month prior to admission in February 2013, a blood sample was taken from a vein in the right elbow of the patient. The venipuncture was followed by pain in the right arm, which is associated with the development of a hemorrhage. An ulcerative hemorrhage with local cutaneous necrosis was detected 10 days following the venipuncture, and the patient was admitted to the Department of Internal Medicine of West China Hospital (Chengdu, China) for further treatment. Coagulation function tests were conducted at 37°C. Firstly, kaolin was used to activate the XII, in order to replace the platelet factor 3 with cephalin. Then, Ca^{2+} was added to the solution to initiate clotting and observe the coagulation time. The time required for plasma coagulation was the activated clotting time. The activated partial thromboplastin time (APTT) of the patient was 104.6 sec (normal, 20-40 sec), and factor VIII activity was 1.0% (normal, 60-150%). An X-Ray of the elbow exhibited bone erosion and cyst formation. Hemorrhage of the elbow with hemophilic arthropathy and clotting factor VIII inhibitor formation was initially diagnosed. The hemorrhage of the hemophilic arthropathy was caused by the formation of clotting factor VIII. Paraffin fixing and staining with hematoxylin and eosin, the hemorrhagic, with synovium and hemosiderin were distinguished by different color and morphology.

Evacuation of the hematoma in the elbow was initially performed (Figs. 1-5). Intraoperatively, the lesion appeared initially tough with various stages of liquid and solid dark blue hemorrhage. The lesion, which adhered closely to the brachial artery, was completely removed. In addition, part of the musculus biceps brachii and biceps tendon were removed. Considering

Correspondence to: Professor Zhou Xiang, Department of Orthopedics, West China Hospital, Sichuan University, 37 Guoxue Lane, Chengdu, Sichuan 610064, P.R. China
E-mail: xiangzhou15@hotmail.com

Abbreviations: aPTT, activated partial thromboplastin time

Key words: hemophilia A, factor VIII, hemorrhage



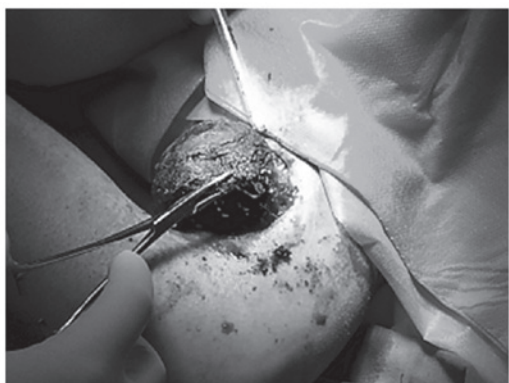

Figure 1. General appearance of the hemorrhage.



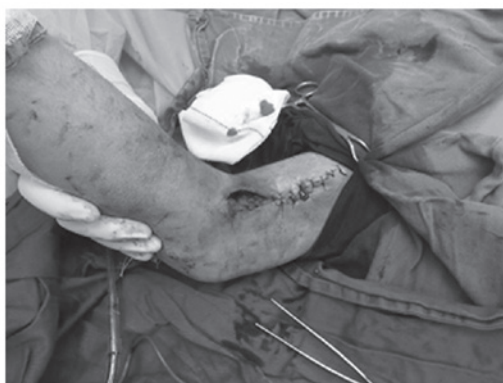

Figure 5. Incision closure.

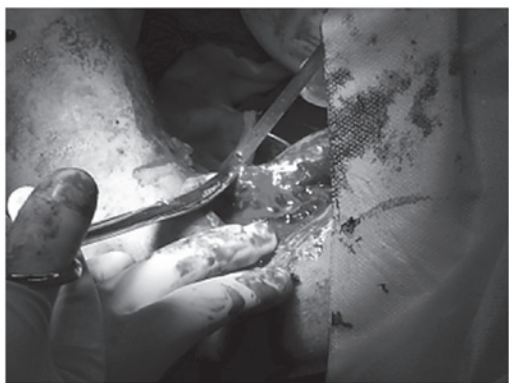

Figure 2. Initial operation procedure.

Figure 6. Bone tissue slice (magnification, x100).



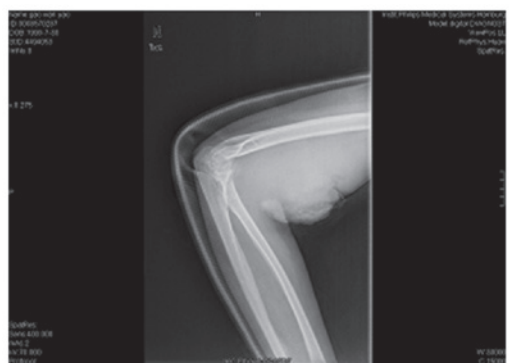

Figure 3. Angiography X-rays of the elbow.

Figure 7. Soft tissue slice (magnification, x100).



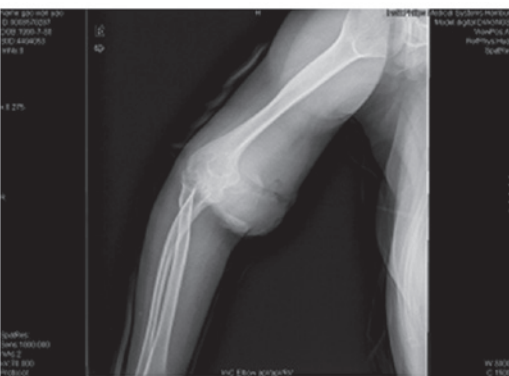

Figure 4. Angiography X-rays of the elbow.

the large size of the skin wound (~3x6 cm), the surgeon could not suture the incision; instead, the incision was covered with petrolatum gauze. Coagulation function tests demonstrated that, prior to the surgery, the APTT was 102.3 sec and remained unchanged following surgery. A total of 2,800 units of clotting factor VIII were prescribed every 12 h for the following 4 days, and the APTT was measured to be 102.3 sec following the continuous infusion of factor VIII.

A second operation was performed 10 days after the initial operation. The lesion appeared to be covered with granulation tissue, with necrotic tissue detected in the basal area of the lesion. In the second operation, the skin wound

(~3x6 cm) was sutured. The pathological diagnosis indicated that the primary component of the lesion was hemorrhagic, with synovium and hemosiderin (Figs. 6 and 7). The patient remained in good health with no deficit as of the last follow-up visit. The patient received a total of 2,400 units of factor VIII every 24 h for 3 days following the second operation. The APTT was 80.6 sec following the continuous infusion of factor VIII. The patient remained in good health with no symptoms at a 1-year follow-up examination.

Discussion

Hemophilia A is an inherited bleeding disorder caused by a deficiency in the synthesis of factor VIII (1). The bleeding tendency associated with hemophilia A is proportional to the degree of factor VIII deficiency. A genetic predisposition or congenital deficiency is currently considered the predominant etiological factor (2).

Large hemorrhages may occur in infants with hemophilia; the immature fragile vascular structure of lesions leads to frequent hemorrhages in injection sites. The lesion may also express growth factors, such as vascular endothelial growth factor and transforming growth factor- α , which further promote the proliferation of lesions (3,4). Without suitable treatment, these episodes often lead to severe arthropathy.

Few non-specialist health care professionals deal with patients with hemophilia A on a regular basis (5). For treatment of the disease, immunosuppressive therapy is required for the eradication of autoantibodies. Corticosteroids or combination therapy with cyclophosphamide is considered the standard treatment (6). Early diagnosis of the disease, communication with the patient and their parents/guardians, and implementation of the best treatment are essential.

Doctors aim to prevent bleeding symptoms and ensure that patients with hemophilia A have normal lifestyles; therefore, treatment with both conservative and aggressive therapeutic strategies is necessary. The factor VIII injection is used as the conservative treatment, surgical hematoma clearance is used as the aggressive treatment. The conservative treatment involves control of bleeding and may avoid operational risks, for example, the hemorrhage formation again, and can control bleeding by systemic administration. By contrast, the aggressive treatment may completely resolve the hematoma surgically. If rebreeding can be avoided, the aggressive treatment is the better choice. For the treatment of bleeding in patients with hemophilia, conservative treatment with factor VIII replacement is the primary choice (7). Surgical treatment in patients with hemophilia remains challenging due to the high risk of intra- or post-operative hemorrhage. In addition, fatal bleeding must be controlled during the perioperative period.

Conservative management in bleeding patients with severe hemophilia and factor VIII inhibitors includes the administration of activated and non-activated prothrombin complex concentrate (PCC) and, more frequently, the use of rFVII concentrate (8). It is recommended that rFVII be administered to bleeding patients, or those undergoing surgery, at 2 h intervals, at least during the initial 24 h period of treatment; subsequently, the dosage intervals may be increased to 3, 4 or 6 h, according to the type and extent of the surgical procedure or bleeding (9). Recombinant activated FVII or activated PCC should be used

to control the symptoms (10-12), and recombinant products are increasingly regarded as the preferred choice, due to a low risk of viral infection (5). Rituximab monotherapy may also be considered in the case of surgery-associated acquired hemophilia; however the effects of immunosuppressive therapies on postoperative wound healing remain unclear (13).

In the present case, the time between the use of conservative (the transfusion of factor VIII) and aggressive treatments (the surgery for evacuation of hematoma) was crucial, as an informed decision can avoid complex or frequent operations. For large hemorrhages, aggressive factor VIII replacement and emergency surgical treatment is still considered at the primary stage. The surgeon and hematologist must work together closely in order to obtain a successful outcome. Data from a previous prospective randomized controlled trial demonstrated that the co-treatment of a patient by a hematologist and surgeon reduces the incidence of joint hemorrhages and protects against the development of joint damage (5). Blood counts and coagulation function should be routinely monitored following surgery. In addition, it is recommended that factor VIII be infused regularly; the level should be raised to 80-100% for 7 days, and to 50% for a further 14 days (14).

The present case is the first, to the best of our knowledge, to report a case of a large hemorrhage caused by venipuncture in the elbow of a patient with hemophilia. The results indicate that a systematic analysis of patients to determine the appropriateness of transfusion with factor VIII should be considered for patients with hemophilia A prior to surgery.

In the future, it seems likely that modified molecules, which possess enhanced properties such as reduced immunogenicity and increased half-life, will become available. Numerous clinical trials targeting hemophilia A and B are currently underway (15,16). In addition, developments in gene therapy may provide an attractive model for the treatment of hemophilia, eliminating the need for regular injections of clotting factor VIII.

Acknowledgements

The authors wish to thank the staff of the Department of Pathology of the West China Hospital for their technical assistance.

References

1. Petrini P: Treatment strategies in children with hemophilia. *Pediatr Drugs* 4: 427-437, 2002.
2. Martínez-Lage JF, Torroba MA, Cuartero Pérez B, Almagro MJ, López López-Guerrero A and de la Rosa P: Cavernous hemangiomas of the cranial vault in infants: A case-based update. *Childs Nerv Syst* 26: 861-865, 2010.
3. Cosar M, Eser O, Aslan A, Korkmaz S, Boyaci G and Aktepe F: Intradiploic cavernous hemangioma of the skull in a child: A case report. *Childs Nerv Syst* 24: 975-977, 2008.
4. Politi M, Romeike BF, Papanagiotou P, Nabhan A, Struffert T, Feiden W and Reith W: Intraosseous hemangioma of the skull with dural tail sign: Radiologic features with pathologic correlation. *AJNR Am J Neuroradiol* 26: 2049-2052, 2005.
5. Giangrande PLF: Management of haemophilia. *Paed Child Health* 21: 344-347, 2011.
6. Sperr WR, Lechner K and Pabinger I: Rituximab for the treatment of acquired antibodies to factor VIII. *Haematologica* 92: 66-71, 2007.
7. Zhong W, Li G, Huang S, Chen H and You C: Intradiploic hemangioma with repeated hemorrhage in a child with hemophilia. *J Neurosurg Pediatr* 10: 56-59, 2012.

8. Shih SL, Lin JC, Liang DC and Huang JK: Computed tomography of spontaneous intracranial haemorrhage due to haemostatic disorders in children. *Neuroradiology* 35: 619-621, 1993.
9. Taylor CL, Selman WR and Ratcheson RA: Brain attack. The emergent management of hypertensive hemorrhage. *Neurosurg Clin N Am* 8: 237-244, 1997.
10. Rangarajan S, Yee T and Wilde J: Experience of four UK comprehensive care centres using FEIBA® for surgeries in patients with inhibitors. *Haemophilia* 17: 28-34, 2011.
11. Lauroua P, Ferrer AM and Guérin V: Successful major and minor surgery using factor VIII inhibitor bypassing activity in patients with haemophilia A and inhibitors. *Haemophilia* 15: 1300-1307, 2009.
12. Lak M, Sharifian RA, Karimi K and Mansouritorghabeh H: Acquired hemophilia A: Clinical features, surgery and treatment of 34 cases, and experience of using recombinant factor VIIa. *Clin Appl Thromb Hemost* 16: 294-300, 2010.
13. Kam G, Lee YS, Tan TT, Chow P and Ng HJ: Surgery-associated acquired haemophilia and response to combined rituximab and cyclosporine treatment. *Haemophilia* 17: 715-716, 2011.
14. Mahlangu JN and Gilham A; Medical and Scientific Advisory Council of the South African Haemophilia Foundation: Guideline for treatment of haemophilia in South Africa. *S Afr Med J* 98: 126-140, 2008.
15. Lak M, Sharifian RA, Karimi K and Mansouritorghabeh H: Acquired Hemophilia A: Clinical features, surgery and treatment of 34 Cases, and experience of using recombinant factor VIIa. *Clin Appl Thromb Hemost* 16: 294-300, 2010.
16. Huth-Kühne A, Baudo F, Collins P, Ingerslev J, Kessler CM, Lévesque H, Castellano ME, Shima M and St-Louis J: International recommendations on the diagnosis and treatment of patients with acquired hemophilia A. *Haematologica* 94: 566-575, 2009.