

Hemorrhagic pleural effusion related to acquired coagulation factor VIII deficiency: A case report

YU-PING LIU¹, XIANG-HUA LIN², XUE-KE WANG³, SHANG-ZHI YANG⁴ and CHANG-QING FAN⁵

Departments of ¹Endocrinology and Metabolism, ²Hematology, ³Urology, ⁴Radiotherapy and
⁵Cardiology, Xiamen Chang Gung Hospital, Xiamen, Fujian 361000, P.R. China

Received January 2, 2016; Accepted February 3, 2017

DOI: 10.3892/etm.2017.5339

Abstract. A patient with acquired hemophilia A (AHA) with hemorrhagic pericardial effusions was admitted to Xiamen Chang Gung Hospital (Xiamen, China) in August 2015. The patient had been experiencing progressive dyspnea for 1 week. Bloody effusion (~6.3 l) was drained from the membrane surrounding the heart over a period of 20 days. Biochemical, cytological and radiological examinations were unable to elucidate the reason for the effusion. Coincidentally, it was discovered that activated partial thromboplastin time prolongation could not be corrected by plasma mixing. Furthermore, immunologic and functional assays identified that the patient had factor VIII-deficient plasma. Finally, the coagulopathy was treated by infusion of cryoagglutinin and steroids to eradicate the coagulation inhibitor. The production of cardiac bloody effusions did not recur. Notably, the patient was diagnosed with AHA accompanied by the rare complication of pericardial effusions. The present case was the first to report AHA with the complication of pericardial effusions.

Introduction

Acquired hemophilia A (AHA) is a coagulopathy that results in soft tissue and mucocutaneous hemorrhage, and possibly even life-threatening intracranial hemorrhage (1). The present study reported a case of AHA with acquired factor VIII deficiency associated with hemorrhagic pericardial effusions. It is necessary to uncover the primary cause of this disease in order to effectively manage it; however, the causes are variable and there is no evidence to suggest why factor VIII deficiency is associated with hemorrhagic pericardial effusions. The major treatment for acquired hemophilia A with acquired factor VIII deficiency is management to avoid bleeding, eradicating

the inhibitor, treating underlying diseases and decreasing the risk of injuries that may cause iatrogenic bleeding (1). Bypassing agents are currently the most commonly used first line treatment; recombinant activated factor VII and factor VIII inhibitor bypassing activity (FEIBA) have been demonstrated to be effective treatments for acquired hemophilia (1). In the present study, the patient was treated with infusion of cryoagglutinin to prevent the production of continuous bloody pericardial effusions. This treatment was successful. The present study presents a case with hemorrhagic pleural effusions related to acquired coagulation factor VIII deficiency.

Case report

A 39-year-old Chinese man who had experienced progressive dyspnea for one week was admitted to the outpatient clinic of Xiamen Chang Gung Hospital (Xiamen, China) in August 2015. The patient had a history of hematoma of scrotum requiring negative pressure suction 2 years prior to admission to the hospital. Over the course of the week prior to admittance to the hospital, the patient became short of breath, experienced paroxysmal nocturnal dyspnea and was unable lie down on the bed. Furthermore, the patient was unable to climb the stairs. The patient complained of chest pain, which he described as a sense of constriction in his chest that gradually worsened. The patient had no notable medical history or familial genetic diseases.

On physical examination, the patient's vital signs included a heart rate of 101 beats per min, blood pressure of 108/51 mmHg and temperature of 36.4°C. When receiving oxygen via a nasal cannula (2 l/min), the patient was mildly tachypneic (19 breaths/min) with an oxygen saturation of 98%. Cardiovascular examination demonstrated distant heart sounds, normal first and second heart sounds and no murmurs, rubs or knocks. There was jugular venous distention to 16 cm above the manubriosternal angle. Lung examination did not demonstrate anything abnormal. The patient's abdomen was soft and nondistended. There was no peripheral edema, adenopathy or hepatosplenomegaly.

A chest X-ray revealed cardiomegaly and a medium left pleural effusion (Fig. 1). Echocardiography demonstrated sinus tachycardia. A subsequent transthoracic echocardiogram (Fig. 2) revealed a large circumferential pericardial effusion, with the area of the darkest liquid measuring 25 mm in the

Correspondence to: Dr Yu-Ping Liu, Department of Endocrinology and Metabolism, Xiamen Chang Gung Hospital, 123 Xiafei Road, Xiamen, Fujian 361000, P.R. China
E-mail: yuping@adm.cgmh.com.cn

Key words: acquired hemophilia A, acquired factor VIII deficiency, hemorrhagic pericardial effusions, cryoagglutinin, steroids

right ventricular anterior wall near to the apex, with evidence of right atrial and ventricular collapse and pericardial thickening. Enhanced chest computed tomography (Fig. 3) demonstrated evident pericardial effusion, and a small amount of pleural effusion on the left side. No evidence of malignant or metastatic lesions was found elsewhere in the body.

A routine blood test revealed a white blood cell count of 10.2×10^9 cells/l with 66.6% segment, 109 g/l hemoglobin and a platelet count of 240×10^9 platelets/l. A laboratory assessment was performed to determine coagulation function. Results were as follows: Prothrombin time, 17.2 sec (reference, 10-13 sec); plasma fibrinogen, 13.0 mg/l (reference, <5); active partial thromboplastin time, 42.8 sec (reference, 23.3-39.3 sec); plasma D-dimer, 3.36 mg/l (reference, 0-1 mg/l); coagulation factor IX, normal; and factor VIII activity, 14%. Coagulation factor antibodies were negative in coagulation factor inhibitor screening and titer tests in a Bethesda assay performed as previously described (2). Factor VIII 1 and 2 inversion analysis reports were negative. The patient was diagnosed with coagulation factor VIII deficiency.

Although the patient's blood pressure was normal, the jugular venous distention and distant heart sounds exhibited by the patient were consistent with progression to tamponade, thus pericardiocentesis was performed. Bloody effusion, amounting to ~6.3 l, was drained from the membrane surrounding the heart over a period of 20 days. Following drainage, the patient's health gradually improved and the patient exhibited resolution of dyspnea and normalization of physical examination after 3 months.

The pericardial fluid contained 1,950,000 red blood cells and 3,960 leukocytes/ μ l. The leukocyte composition was 64% neutrophils, 29% lymphocytes, 5% monocytes and 2% eosinophils. Fluid analysis demonstrated that fluid glucose was 6.03 mmol/l, fluid lactate dehydrogenase was 353.4 IU/l and total protein was 57 g/dl. Acid fast staining of the fluid was performed to identify acid-fast bacilli for 20 min at room temperature and the result was negative, as were the bacterial cultures. Fluid cytology revealed only reactive mesothelial cells.

Due to concern about possible hemorrhagic fluid, coagulopathy was performed using a transfusion approach. On gross examination, the thickened pericardium measured between 0.1 and 0.3 cm; however, acid-fast stains and culture remained negative.

On the sixth day after admission, the daily complete blood count was notable for the presence of immunoblasts. Flow cytometry of peripheral blood for lymphocyte subsets was performed. A repeat echocardiogram did not demonstrate re-accumulation of pericardial fluid; the patient remained asymptomatic and was discharged for outpatient evaluation. Informed consent was obtained from the patient.

Discussion

Certifying the etiological spectrum of pericardial bloody effusions is essential to allow for the diagnosis and treatment of the disease. Common causes of pericardial bloody effusions are malignancy, uremia and tuberculosis. Patients suffering with this symptom are often transferred to a cardiologist, respiratory physician or oncologist (3). Pericardial bloody effusion associated with factor VIII deficiency is a rare

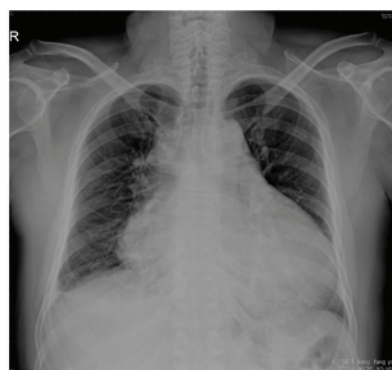

Figure 1. Chest X-ray demonstrating cardiac dilation.

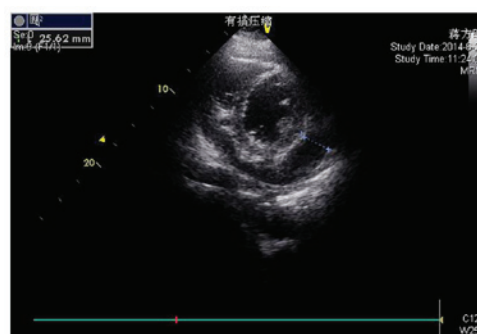

Figure 2. A transthoracic 2-dimensional echocardiogram prior to pericardiocentesis. Note the circumferential pericardial effusion (>2 mm) on the long-axis parasternal views on this transthoracic echocardiogram.

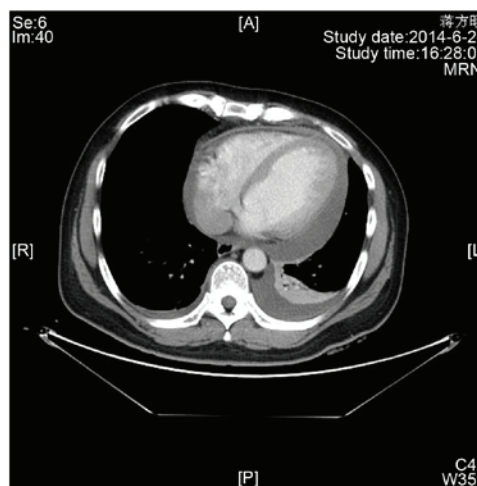

Figure 3. Contrast computed tomography scan. Evidence of low density in the circumferential pericardial effusion and mild left pleural effusion.

complication and may often be overlooked. Patients with factor VIII deficiency may develop serious and fatal complications, such as intracerebral hemorrhage, muscle bleeding, hematuria, epistaxis and gastrointestinal bleeding (4). The present study reported a life-threatening case of pericardial bloody effusion following cardiac tamponade and arrhythmia in a 39-year-old male whose factor VIII activity measured 14%.

Coagulation factor VIII, also known as Hageman factor, participates in the intrinsic coagulation system and initiates

the intrinsic coagulation pathway by activating coagulation factor XI (5). Acquired coagulation factor VIII deficiency is rare and has various causes, including autoimmune disease, malignancy, pregnancy, skin disorders, drugs and infection. Secondary to anti-factor VIII antibodies, which are usually diagnosed following the clinical presentation of cutaneous or soft tissue bleeding in adults, activated partial thromboplastin time (aPTT) showed prolongation as it did not correct with normal plasma addition incubation periods later (6). Finally, factor VIII deficiency was confirmed by the presence of very low levels of factor VIII in a Bethesda assay (2). Genetic testing has recently been made available to determine an individual's risk of developing or passing on hemophilia (7).

In the present case, the patient experienced hematoma of the scrotum 2 years prior to admission to Xiamen Chang Gung Hospital. The patient did not bleed during surgery until pericardiocentesis was performed, which revealed pericardial non-clotting red fluid with a red blood cell count of $\geq 100,000$ cells/mm³. Furthermore, investigations were conducted to determine the presence of tumor markers or pathogens and a tuberculosis smear and culture was performed. All of these investigations yielded negative results. Finally, it was discovered that aPTT prolongation of 42.8 sec (reference, 23.3-39.3 sec) was unable to be corrected by plasma mixing. Coagulation factor antibodies were negative in coagulation factor inhibitor screening and titer tests. The patient was diagnosed with coagulation factor VIII deficiency.

For the patient, the most effective treatment focused on eradication of the inhibitor in order to remiss the production of continuous bloody pericardial effusions. Along with pericardiocentesis, the coagulopathy was treated by infusion of cryoagglutinin and steroids to eradicate the coagulation inhibitor. After 3 months, the pericardium did not produce cardiac bloody effusions according to the echocardiogram and the patient had been successfully treated.

In conclusion, coagulation factor VIII deficiency is may cause hemorrhagic cardiac effusions. Hemorrhagic cardiac effusions are rare and may result in high mortality. The present case report highlights the successful management of an AHA

patient who exhibited life-threatening hemorrhagic pericardial effusions. Although the specific coagulation inhibitor was not identified in the patient, immunosuppressive therapy (steroids) was used according to treatment guidelines to suppress the inhibitor. In future, the inhibitor levels should be measured again to determine if the treatment was effective in the long-term in preventing recurrence of disease. Early recognition and intervention of coagulopathy and fatal cardiac effusions is essential for increasing the survival rate for this disorder.

Acknowledgements

We would like to thank the staff of the Intensive Care Unit, Xiamen Chang Gung Hospital, for their help in the management of this patient. We would like to thank the Hematology and Cardiology units at Xiamen Chang Gung Hospital for arranging investigations and assisting with patient management.

References

1. Higasa S: Diagnosis and treatment of congenital and acquired hemophilia. *Rinsho Ketsueki* 58: 857-865, 2017.
2. Collins PW and Percy CL: Advances in the understanding of acquired haemophilia A: Implications for clinical practice. *Br J Haematol* 148: 183-194, 2010.
3. Atar S, Chiu J, Forrester JS and Siegel RJ: Bloody pericardial effusions in patients with cardiac tamponade: Is the cause cancerous, tuberculosis, or iatrogenic in the 1990s? *Chest* 116: 1564-1569, 1999.
4. Ma AD and Carrizosa D: Acquired factor VIII inhibitors: Pathophysiology and treatment. *Hematology Am Soc Hematol Educ Program*: 432-437, 2006.
5. Fay PJ: Factor VIII structure and function. *Int J Hematol* 83: 103-108, 2006.
6. Huth-Kühne A, Baudo F, Collins P, Ingerslev J, Kessler CM, Lévesque H, Castellano ME, Shima M and St-Louis J: International recommendations on the diagnosis and treatment of patients with acquired hemophilia A. *Haematologica* 94: 566-575, 2009.
7. Matino D, Makris M, Dwan K, D'Amico R and Iorio A: Recombinant factor VIIa concentrate versus plasma-derived concentrates for treating acute bleeding episodes in people with haemophilia and inhibitors. *Cochrane Database Syst Rev*: CD004449, 2015.