

# Multiple brain abscesses caused by infection with *Candida glabrata*: A case report

ZIFENG ZHU<sup>1</sup>, ZHEHAO HUANG<sup>1</sup>, ZHENSHENG NAN LI<sup>2</sup>, XIANGLAN LI<sup>3</sup>, CHAO DU<sup>1</sup> and YU TIAN<sup>1</sup>

<sup>1</sup>Department of Neurosurgery, China-Japan Union Hospital of Jilin University, Changchun, Jilin 130033; <sup>2</sup>Department of Clinical Medicine, Norman Bethune Health Science Center of Jilin University, Changchun, Jilin 130021; <sup>3</sup>Laboratory of Fungus, Department of Dermatology, China-Japan Union Hospital of Jilin University, Changchun, Jilin 130033, P.R. China

Received November 28, 2016; Accepted June 29, 2017

DOI: 10.3892/etm.2018.5692

**Abstract.** The present case report described the initial diagnosis of a 25-year old female with a brain abscess consisting of two lesions 0.2 and 2.9 cm<sup>3</sup> in volume. The patient was initially treated with antibiotics; however, 2 months following initial treatment, the patient's condition deteriorated and she became vegetative. Following transfer to the China-Japan Union Hospital of Jilin University (Jilin, China) the two lesions had grown in volume to 9.0 and 13.0 cm<sup>3</sup>, respectively. The results of magnetic resonance spectroscopy and plasma 1-3-β-D-glucan activity suggested a possible fungal infection. Subsequently, a stereotactic biopsy was conducted, fluid was cultured and itraconazole treatment was initiated. Analysis of cultures confirmed a *Candida glabrata* infection and anti-fungal treatment was continued. Shortly following surgery, the patient regained consciousness and the ability to eat and speak. A follow-up MRI 8 months following biopsy confirmed disappearance of all lesions and no recurrence. To the best of our knowledge, this is the first English-language report of a brain abscess caused primarily by *Candida glabrata*.

## Introduction

Although >100 thousand fungal species are recognized, only a couple of hundred have been suggested to be pathogenic to humans and 10-15% of pathological fungi produce systemic and/or central nervous system (CNS) mycosis (1).

Species of *Candida* may cause intracranial abscesses and multiple cases have been described in the literature. The most common identified strain that causes infections is *Candida albicans* (*C. albicans*) (2-16); however, *C. parapsilosis* (17-19),

*C. tropicalis* (20), *C. encephalitis* (21) and *C. lusitanea* (22) infections have also been recorded. In a retrospective analysis of 128 cases of *Candida* bloodstream infections, the most frequently isolated species were *C. albicans* (64%), *C. glabrata* (20%), *C. tropicalis* (9%) and *C. parapsilosis* (5%) (23). Intracranial abscesses caused by fungal infections may present with various clinical syndromes, including basal meningitis, space occupying lesions, stroke syndromes, hydrocephalus and spinal infections (1). Compared to viral, bacterial or parasitic CNS disorders, symptomatic CNS fungal infection carries higher risks of morbidities and mortality (1). Different from other *Candida* species, *C. glabrata* is found as blastoconidia as a commensal and a pathogen, and infections are difficult to treat and typically resistant to various azole antifungal agents, particularly fluconazole (24-26). Consequently, *C. glabrata* infections have a high mortality rate in compromised, at-risk hospitalized patients (27). Although *C. glabrata* has been identified as causing infections of the bloodstream, to the best of our knowledge, the current report is the first to describe an intracranial abscess caused by *C. glabrata*.

Itraconazole has *in vitro* activity against many of the non-*albicans* *Candida* species, specifically *C. glabrata*; furthermore, an improved response rate to itraconazole has been indicated compared with fluconazole (27). The present case study reports the successfully treated cerebral abscess case due to *C. glabrata* specifying the surgical approach and itraconazole treatment. Furthermore, the present study reviewed the literature regarding this infection.

## Case report

Approval regarding the use of human data for experimental and clinical studies was obtained from the Ethics Committee of the China-Japan Union Hospital of Jilin University (Jilin, China) and written informed consent was obtained from the patient's family. The principles expressed in the Declaration of Helsinki were adhered to in order to maintain the integrity of the data.

The current study describes the case of a 25-year-old female patient, weighing 40 kg who presented with fever (38.7-39.0°C), phlegmy cough and numbness in the right hand. Within 24 h onset of these symptoms, the patient was unable to speak or move the upper and lower limbs on the right-hand side.

---

**Correspondence to:** Dr Chao Du or Dr Yu Tian, Department of Neurosurgery, China-Japan Union Hospital of Jilin University, 126 Xiantai Street, Changchun, Jilin 130033, P.R. China  
E-mail: duchao0987@yahoo.com  
E-mail: tianyu@jlu.edu.cn

**Key words:** *Candida glabrata*, brain abscess, lesions, stereotactic surgery, magnetic resonance imaging

The patient had undergone an anal polypectomy on November 10, 2014 at the Dehui Municipal Hospital (Jilin, China) to remove a flat, soft, polyp 5 cm in size that had been present outside the anus for >7 years. Pathology indicated that it was a benign papilloma. Relevant medical history included frequent colds and fevers ranging between 38-39°C, psoriasis involving the scalp, abdomen and all limbs from the age of 8 and a 12-year history of smoking (~20 cigarettes/day).

On December 29, 2014, the patient was admitted to the Neurology Clinic at the First Hospital of Jilin University with lethargy, uncooperativeness during physical examination, motor aphasia, left central facial paralysis, strong nuchal rigidity, level 1 right limb muscle strength, increased muscle tone, hyperreflexia and level 5 left limb muscle strength. The patient exhibited a positive bilateral Kernig sign, bilateral positive Babinski signs and bilateral positive Chaddock sign, which were indicative of meningeal irritation and pyramidal sign positive, is the clinical features of meningitis and pyramidal tract damage. However, peripheral blood and cerebrospinal fluid cultures tested negative for bacteria and fungi. An ultrasonographic examination indicated no perianal abscess. A computerized tomography (CT) scan of the lungs identified minor inflammatory changes in the right lung in all lobes and the lingula and lower lobe of the left lung. A CT scan of the head revealed multiple low-density patches of different sizes in the right frontal lobe, left corona radiata and left half-oval center. The CT value was 16-26 HU and the midline had not shifted. Minor inflammation was present on the bilateral maxillary sinuses and mastoid inflammation was evident in the middle ears. The patient was hospitalized on December 29, 2014 and began treatment with 125 ml mannitol three times a day via intravenous injection.

On December 31, 2014, the patient underwent a magnetic resonance imaging (MRI) scan of the head at the First Hospital of Jilin University. The results revealed multiple lesions and abnormal enhancements in the intracranial bilateral frontal and temporal lobes. Furthermore, the midline was shifted slightly to the right. Lesions were detected in the right frontal lobe (size, 8x8x8 mm; volume, 0.2 cm<sup>3</sup>; Fig. 1A-C) and left lateral temporal lobe (size, 19x19x20 mm; volume, 2.9 cm<sup>3</sup>; Fig. 1D-F). Cerebrospinal fluid (CSF) examination (3 tubes were collected, 2 ml per tube) identified colorless CSF with a pressure of 110 mmH<sub>2</sub>O (normal range, 80-180 mmH<sub>2</sub>O). The protein, glucose and chlorine levels in the CSF of the patient were 0.46 g/l (normal range, 0.12-0.60 g/l), 3.49 mmol/l (normal range, 2.2-3.9 mmol/l) and 129.3 mmol/l (normal range, 120.0-132.0 mmol/l), respectively. The patient exhibited a weakly positive Pandy's reaction. The patient's white blood cell (WBC) and erythrocyte count in the CSF was 599x10<sup>6</sup>/l (normal range, 0-8x10<sup>6</sup>/l) and 200x10<sup>6</sup>/l (normal range, 0x10<sup>6</sup>/l), respectively and multinucleate cell and monocyte levels were 9 and 91%, respectively. The level of immunoglobulin (Ig) G in the CSF was 15.90 mg/l (normal range, 0-34.0 mg/l) and the level of high-sensitivity C-reactive protein (CRP) was 7.51 mg/l (normal range, 0.0-5.0 mg/l). Hematological evaluation was performed in the 4-ml blood sample extracted from the patient. The sample was centrifuged at 1,342 x g at 4°C for 10 min before a WBC count of 11.12x10<sup>9</sup>/l (normal range, 4.0-10.0x10<sup>9</sup>/l), neutrophil percentage of 79% (normal range, 50-70%) and absolute neutrophil count of 8.73x10<sup>9</sup>/l (normal

range, 2.0-7.0x10<sup>9</sup>/l) were determined. The results of tests for syphilis and human immunodeficiency virus (HIV) were negative. The patient was diagnosed with a brain abscess, purulent meningitis and bilateral pneumonia. Vancomycin (1.0 g, twice a day) and meropenem (1.0 g, 6 times a day) were administered via intravenous injection. However, 11 days after this treatment was initiated, symptoms had worsened and the patient was unable to eat.

On January 19, 2015, the patient was transferred back to Dehui Municipal Hospital. The patient continued to receive treatment with vancomycin but not meropenem until a rash developed 10 days later and antibiotic therapy was stopped.

On January 29, 2015, the patient was hospitalized and examined at the neurosurgery clinic of the China-Japanese Union Hospital of Jilin University. Physical examination demonstrated that the patient was in a vegetative state. The patient was able to open their eyes but was unable to move them and unable to speak. The patient exhibited high tension in the lower limb muscles and stiff muscles. An MRI scan (non-contrast and contrast-enhanced) conducted 48 h after admittance to the China-Japanese Union Hospital revealed sheet-like and patch-like lesions on T1 and mixed isointense areas on T2 in the bilateral frontal lobe, parietal lobe, bilateral corona radiata area, semi-oval center and right occipital lobe. The internal signals were uneven, exhibiting a number of round-shaped hypointense lesions on T1 and hyperintense lesions on T2. The left frontal lobe exhibited an abnormal signal consisting of linear-shaped lesions that may have been caused by bleeding. The enhanced scan suggested that the lesions were diffuse and consisted of small patchy areas of ring-like enhancement surrounding them. The abscess in the left frontal cavity had increased to a volume of 13.0 cm<sup>3</sup> (size, 26x26x35 mm; Fig. 2A, C, E and F). The abscess in the left semi-oval center cavity had increased to a volume of 9.0 cm<sup>3</sup> (size, 25x22x30 mm; Fig. 2B, D-F). Magnetic resonance spectroscopy (MRS) was conducted and the solid entity on the cavity wall was scanned. The results identified an N-acetyl aspartate peak, a significant decrease in the creatine peak, an elevated choline peak, dual lactate (Lac) peaks (1.1-1.5 ppm) and a visible inositol peak (3.56-4.06 ppm) (data not shown). Following previous treatment with vancomycin and meropenem for 1 month, which had led to the deterioration of the patient's condition, medical therapy was changed to 1.0 g vancomycin in combination with 2.0 g ceftriaxone twice a day via intravenous injection.

A total of 2 days after admission, the patient's peripheral blood was examined for Ig levels (5 µl blood; centrifuged at 986 x g, at 4°C for 10 min) and complement proteins (3 µl blood; centrifuged at 986 x g, at 4°C for 10 min). The levels of IgG, IgM and IgA were 4.65 g/l (normal range, 8-16 g/l), 0.06 g/l (normal range, 0.5-2.2 g/l) and 0.525 g/l (normal range, 0.7-3.3 g/l), respectively. The levels of complement C3 and complement C4 were 0.788 g/l (normal range, 0.9-1.5 g/l) and 0.236 g/l (normal range, 0.2-0.4 g/l), respectively. Plasma 1-3-β-D-glucan activity (4 ml blood; centrifuged at 986 x g, at 4°C for 1 min), a fungal surrogate marker, was elevated at 225.50 pg/ml (normal range, 100.50-151.50 pg/ml). The patient remained negative for HIV. Taken together, these results suggested the possibility of a fungal infection; therefore, the patient was prepared for stereotactic surgery to target the intracranial lesions.

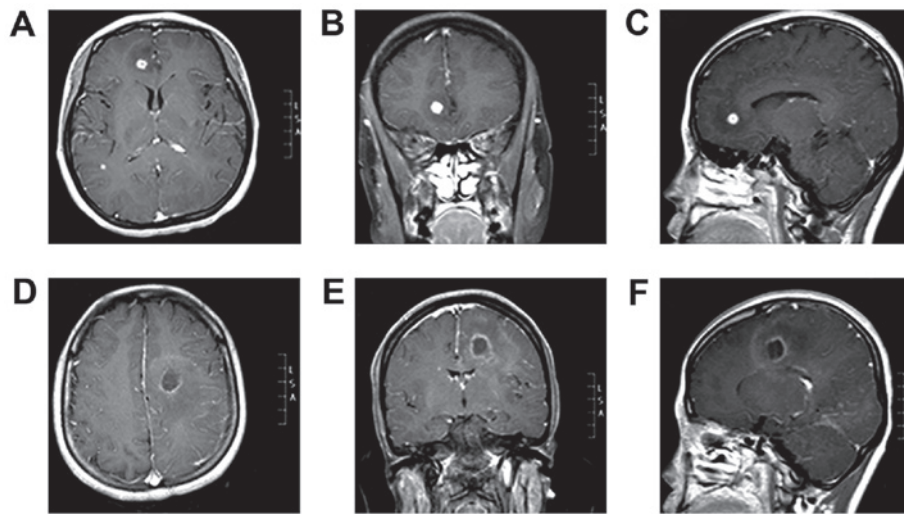

Figure 1. Initial magnetic resonance imaging scan indicating two brain abscess lesions. (A-C) Right frontal lobe lesions (size: 8x8x8 mm, volume 0.2 cm<sup>3</sup>). (D-F) Left temporal lobe lesions (size: 19x19x20 mm, volume 2.9 cm<sup>3</sup>). (A and D) Axial contrast-enhanced T1WI. (B and E) Coronal contrast-enhanced T1WI. (C and F) Sagittal contrast-enhanced T1WI. T1WI, T1 weighted image.

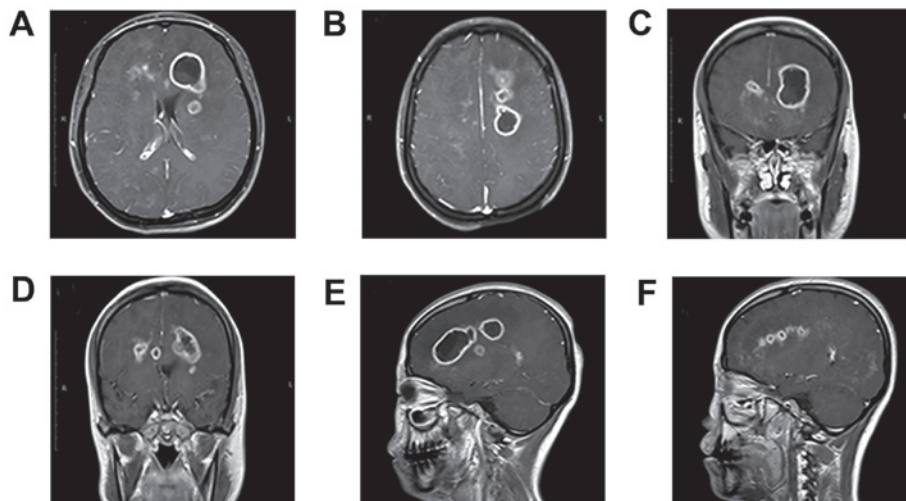

Figure 2. Magnetic resonance imaging scans following 1 month treatment indicating an increase in size of brain abscess lesions. The cavity of the abscess in the left frontal had a size of 26x26x35 mm and its volume increased to 13.0 cm<sup>3</sup>. The cavity of the abscess in the left semi-oval center was 25x22x30 mm and its volume increased to 9.0 cm<sup>3</sup>. (A) Axial contrast-enhanced image of the abscess in the left frontal lobe. (B) Axial contrast-enhanced image of the abscess in the left semi-oval center. (C) Coronal contrast-enhanced image of the abscess in the left frontal lobe. (D) Coronal contrast-enhanced image of the abscess in the left semi-oval center (E and F) sagittal contrast-enhanced image of the abscess in the left frontal lobe and left semi-oval center.

A total of 7 days after admission, the patient underwent a stereotactic biopsy of aspirate fluid from the intracranial cyst using Komai's stereotactic instrument (Fig. 3A and B). The CT-Stereotactic Frame used in the current study was manufactured by Mizuho Medical Co., Ltd. (Tokyo, Japan). The left frontal lobe lesion was initially targeted (Fig. 3C). During the attempt to puncture the target lesion, the needle encountered significant resistance prior to reaching the center. The texture was flexible and resistant and led to the hypothesis that the resistance encountered was the lesion wall. Following successful insertion of the needle into the abscess cavity, a syringe was used to aspirate 5.0 ml pale green fluid and 3.0 ml off-white, toothpaste-like cystic tissue. A silicone tube was then placed to for further drainage. The target was adjusted and subsequently, the lesion in the left semi-oval center was punctured (Fig. 3D). Using a spiral tissue biopsy needle, the

lesion wall tissue, which looked like an off-white, cheese-like substance to the naked eye, was partially removed. A total of 3.0 ml yellow-white, granular, millet-like content was also removed. None of the aspirated materials exhibited a noxious odor.

Following this procedure, it was considered that the patient may have a fungal infection. Following surgery, antibiotic treatment was attenuated and itraconazole solution (200 mg/day; Janssen Pharmaceutica N.V., Beerse, Belgium) antifungal treatment was administered twice daily via a nasogastric tube.

A CT scan of the head was conducted 1 day following the stereotactic surgery. This confirmed that the abscess in the left frontal cavity was notably smaller and a shadow of gas was present in the brain parenchyma (Fig. 3E). The drainage tube was positioned at the center of the abscess. The abscess in the left semi-oval center was also noticeably smaller (Fig. 3F). A

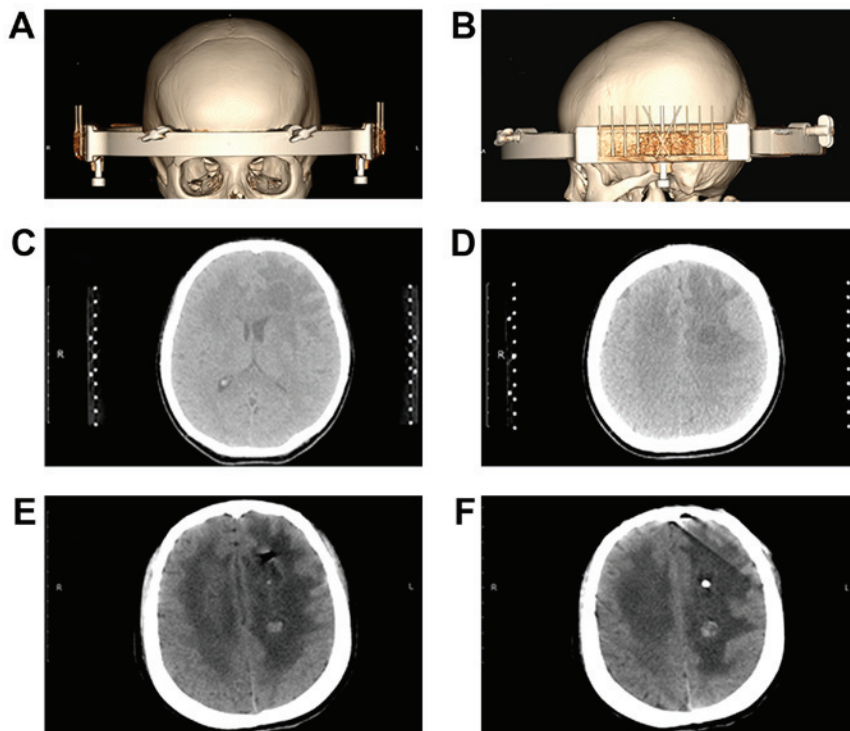

Figure 3. 3D CT images of stereotactic biopsy and cyst fluid aspiration surgery. (A) Stereotactic surgery localization and an axial image of 3D CT reconstruction. (B) Stereotactic surgery localization and sagittal image of 3D CT reconstruction. (C) Stereotactic surgery targeting the left frontal lesion selection. (D) Stereotactic surgery targeting the left semi-oval center lesion. (E) CT scan of the head conducted 1 day following stereotactic biopsy indicating a decrease in the size of the abscess in the left frontal cavity and a shadow of gas present in the brain parenchyma. (F) CT scan of the head conducted 1 day following stereotactic biopsy indicating the drainage tube positioned in the center of the abscess. The abscess in the left semi-oval center was notably smaller. A round and high-density shadow was present in the cavity. CT, computer topography; 3D, three-dimensional.

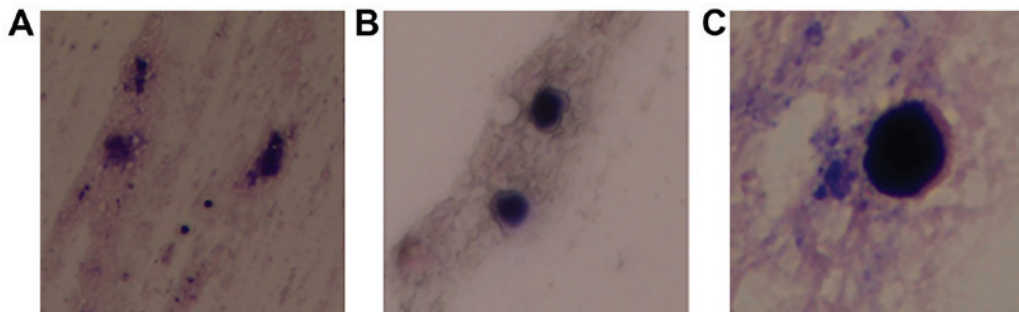

Figure 4. Cystic fluid cultured in CHROMagar *Candida* chromogenic medium indicated the presence of *Candida glabrata*. Magnifications of (A) x100, (B) x400 and (C) x1,000.

round, high-density shadow was present in the cavity, potentially as a result of minimal bleeding following the biopsy on the wall of the abscess cavity (Fig. 3F).

Tissue and aspirated fluids were sent to the pathology laboratory for analysis. Tissue from the cavity wall indicated local brain tissue gliosis and the presence of scattered inflammatory cells. Cystic fluid was cultured in CHROMagar *Candida* chromogenic medium (Chromagar; Paris, France). Cystic fluid was streaked onto sterile Petri dishes which contain 10 ml CHROMagar *Candida* chromogenic medium, and incubated in aerobic conditions at 35°C.) and purple colony growth was present following 7 days in culture. Following 2 weeks of culture, the medium exhibited a scattered, gram-staining, oval yeast that was identified as *C. glabrata* (Fig. 4). The steps of gram-staining were as follows: The colony was smeared on the

slide, stained with crystal violet for 1 min, rinsed gently with water, saturated with iodine for 1 min, rinsed with water again and decolorized with 75% alcohol for 20 sec. Subsequently, the slide was rinsed with water, counterstained with safranin for 1 min and rinsed with water again. The slide was observed under a light microscope. The cultured *C. glabrata* did not present any blastospores or mycelium, suggesting that the strain was in a low-activity state.

A total of 4 days following surgery, the patient regained consciousness and regained the ability to speak. Right limb muscle strength improved from level 2 to level 5. Levels of plasma 1-3- $\beta$ -D-glucan decreased to 88.20 pg/ml by February 14, 2015. The patient was discharged 10 days following surgery and began eating the following day. After a further 9 days, the patient was able to move the limbs on their right side. On March 5, 2015, the

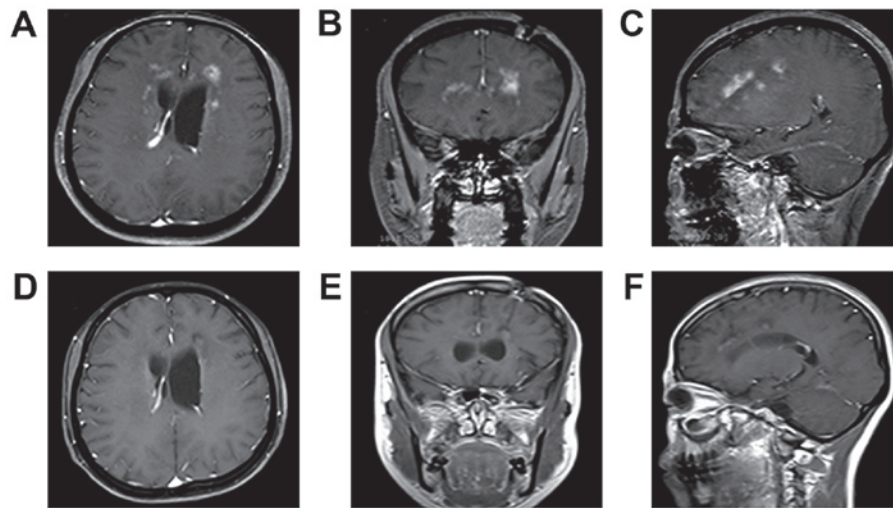

Figure 5. Follow-up magnetic resonance imaging images indicated no recurrence of *Candida glabrata* infection. (A-C) The lesion in the left frontal lobe decreased to a size of 12x11x10 mm and a volume of 0.7 cm<sup>3</sup> and the remaining original lesions exhibited no enhancement 2.5 months following stereotactic operation. (D-F) All lesions had disappeared 6 months following stereotactic operation. (A and D) Axial contrast-enhanced T1WI. (B and E) Coronal contrast-enhanced T1WI. (C and F) Sagittal contrast-enhanced T1WI; T1WI, T1 weighted image.

patient regained the ability to speak in complete sentences and was able to walk again on April 12, 2015.

A follow-up examination on April 20, 2015 included an MRI scan. A mild ring-like enhancement indicated the presence of a 0.7 cm<sup>3</sup> (12x11x10 mm) single lesion in the left frontal lobe. There was no enhancement shadow in place of the original lesions (Fig. 5A-C). The patient underwent 20-day, 1-month, 2-month and 2.5-month follow-up examinations to confirm full recovery of speech and mobility. During these follow-ups the patient reported a change in their eating habits, with an increased preference for meat instead of vegetables and also gained weight. An additional follow-up MRI scan conducted 8 months after surgery, which indicated the disappearance of all lesions (Fig. 5D-F), confirming treatment success. Up to now (24-month follow-up), there was no recurrence of *C. glabrata* infection.

## Discussion

*Candida* infections occur most often in patients with severe immune function defects (28), such as HIV infections (29). However, some patients develop brain abscesses following bone marrow transplantation (30). Although the patient in the current report did not have a history of compromised immune function, examination of peripheral blood for Ig levels and complement tests revealed lower than normal levels of IgG, IgM and complement C3, indicating an immune system abnormality. Cerebral abscesses secondary to *Candida* infection have been reported in previous studies (3,8,16); however, in the current study, it is considered that the patient's brain abscesses were primarily caused by *C. glabrata*.

The patient was initially diagnosed with a brain abscess by MRI and CSF examinations. It was confirmed following hospitalization that infection was not present in any other organs and there was no history of antibiotic use within 6 months of hospitalization. Following treatment with antibiotics, the patient's condition deteriorated. The patient lost the ability to eat and talk, and subsequently fell into a vegetative

state. Additional tests were conducted, including tests for CRP and the fungal surrogate marker, plasma 1-3- $\beta$ -D-glucan. The results of these tests suggested the possibility of a fungal infection. An MRI scan of the head identified that the abscesses had increased in size; therefore, the patient was prepared for stereotactic surgery to target the intracranial lesions. A section of the cystic wall was removed and aspirated fluid and tissue were removed from intracranial lesions with no complications. The patient underwent treatment with itraconazole and 1 day following surgery, the lesions were noticeably smaller. The patient's plasma 1-3- $\beta$ -D-glucan value decreased to within normal limits following treatment. The patient regained consciousness, right limb muscle strength and was able to speak 4 days following stereotactic surgery. Tissues and fluid were cultured for 2 weeks and *C. glabrata* was identified.

Although there have been numerous advances in diagnostic procedures and therapeutic strategies, patients with fungal infections of the brain typically have a poor prognosis (2). Factors associated with the poor prognosis of patients with *Candida* meningitis include: At >2 weeks prior to diagnosis of *Candida* meningitis, onset of intracranial hypertension, appearance of focal neurologic deficits and decreased glucose levels in the CSF (<35 mg/dl) was indicated (31). Successful management of patients requires practitioners to have a high degree of suspicion of a cerebral fungal infection, even as the severity of symptoms varies (12,32,33). Diagnosis is often difficult, as the results of neuroradiological investigations, including CT scans, MRS, radiography and laboratory assessments are often inconclusive (11,12). There have been several cases in which patients have experienced a loss of consciousness, fever, focal neurological deficits, headaches and seizures; however, examinations of the CSF, peripheral blood, urine and/or CT scans have failed to uncover the underlying cause(s) of their neurological issues (11,12,34). In addition, it can be difficult to differentiate between patients with cerebral aspergillosis and cerebral candidiasis since the two infections manifest with similar clinicopathological features (32). However, infection of the sino-nasal tract is

more common in patients with cerebral aspergillosis, whereas infections of the gastrointestinal tract are more common in patients with cerebral candidiasis (32). In the current report, it was hypothesized that the initial site of infection was the perineum and occurred following the patient's anal polypectomy.

A surgical approach combined with medical therapy is the most successful method of treating suspected fungal central nervous system (CNS) infections (2). Patients with intracranial fungal masses may be treated with stereotactic biopsy and/or partial or radical surgical excision of the mass(es), coupled with intravenously or intrathecally administered antifungal therapy (28,35). The most widely used medications for patients with CNS mycoses include liposomal amphotericin B, 5-fluorocytosine, fluconazole and itraconazole (28,31). In the current study, a stereotactic biopsy was performed on the patient. Tissue samples and aspirated fluids were sent to a pathology laboratory and after 2 weeks, *C. glabrata* was identified in culture. MRS was conducted during diagnosis of the patient. Although the patient exhibited a Lac peak, which is indicative of anaerobic metabolism in the lesion and suggestive of inflammatory processes, the results of MRS were inconclusive. Therefore, the use of MRS does not replace the requirement for tissue samples when diagnosing a brain abscess.

The outcome for the majority of patients with CNS fungal infections is poor. Mortality rates are ~50% which is attributed to delayed diagnosis and onset of treatment, the presence of serious underlying diseases or conditions, including HIV, transplant recipients and hematological malignancies, and the existence of multi-drug-resistant fungal organisms (5,28). In a study investigating patients undergoing bone marrow transplantation with a risk of mortality unrelated to the etiology of the brain abscess or choice of therapeutic regimen, the mortality rate was 97% (30). In cases where patients survive fungal CNS infections, they often face long-term neurological sequelae (28). Infection with *Candida* species has become the most prevalent cerebral mycosis detected at autopsy (2,11,12,31), indicating ineffective and/or inadequate eradication (19).

In the current study, a final diagnosis of *C. glabrata* cerebral mycosis was made following pathological examination of tissue and fluid samples obtained during stereotactic biopsy. Treatment with antifungal therapy led to recovery and the patient experienced no further neurological sequelae. Assessment of the patient's immunological status during the course of illness revealed lower than normal levels of IgG, IgM and complement C3, indicating the presence of an underlying immune system abnormality. Information gleaned from previous studies and the current case report have demonstrated that timing, neuroradiological investigations and typical clinical laboratory assessments, such as examination of CSF, do not lead to the diagnosis of cerebral mycosis.

In conclusion, all brain abscesses, including small abscesses should be biopsied as early as possible so that objective evidence of the underlying cause of the disease, particularly regarding the type of mycosis, maybe identified as early as possible following onset. To the best of our knowledge, the current case report is the first to be published in English describing a brain abscess caused primarily by *C. glabrata*.

## Acknowledgements

The present case report was supported by the Science and Technology Department of Jilin Province, China (grant nos. 20110472 and 20150204072SF).

## References

1. Raman Sharma R: Fungal infections of the nervous system: Current perspective and controversies in management. *Int J Surg* 8: 591-601, 2010.
2. Neves N, Santos L, Reis C and Sarmento A: *Candida albicans* brain abscesses in an injection drug user patient: A case report. *BMC Res Notes* 7: 837, 2014.
3. Wang GH, Dai CL, Liu YF and Li YM: Cerebral and renal abscess and retino-choroiditis secondary to *Candida albicans* in preterm infants: Eight case retrospective study. *Clin Exp Obstet Gynecol* 40: 519-523, 2013.
4. Ancalle IM, Rivera JA, Garcia I, Garcia L and Valcárcel M: *Candida albicans* meningitis and brain abscesses in a neonate: A case report. *Bol Asoc Med P R* 102: 45-48, 2010.
5. Njambi S, Huttova M, Kovac M, Freybergh PF, Bauer F and Muli JM: Fungal neuroinfections: Rare disease but unacceptably high mortality. *Neuro Endocrinol Lett* 28 (Suppl 2): S25-S26, 2007.
6. Prabhu RM and Orenstein R: Failure of caspofungin to treat brain abscesses secondary to *Candida albicans* prosthetic valve endocarditis. *Clin Infect Dis* 39: 1253-1254, 2004.
7. Marcinkowski M, Bauer K, Stoltenburg-Didinger G and Versmold H: Fungal brain abscesses in neonates: Sonographic appearances and corresponding histopathologic findings. *J Clin Ultrasound* 29: 417-421, 2001.
8. Gözdaşoğlu S, Ertem M, Büyükekeci Z, Yavuzdemir S, Bengisun S, Ozenci H, Taçyıldız N, Unal E, Yavuz G, Deda G and Aysev D: Fungal colonization and infection in children with acute leukemia and lymphoma during induction therapy. *Med Pediatr Oncol* 32: 344-348, 1999.
9. Burgert SJ, Classen DC, Burke JP and Blatter DD: Candidal brain abscess associated with vascular invasion: A devastating complication of vascular catheter-related candidemia. *Clin Infect Dis* 21: 202-205, 1995.
10. Kamitsuka MD, Nugent NA, Conrad PD and Swanson TN: *Candida albicans* brain abscesses in a premature infant treated with amphotericin B, flucytosine and fluconazole. *Pediatr Infect Dis J* 14: 329-331, 1995.
11. Radhakrishnan VV, Saraswathy A, Rout D and Mohan PK: Disseminated intra-cerebral microabscesses: A clinico-pathologic study. *Indian J Pathol Microbiol* 37: 171-178, 1994.
12. Pendlebury WW, Perl DP and Munoz DG: Multiple microabscesses in the central nervous system: A clinicopathologic study. *J Neuropathol Exp Neurol* 48: 290-300, 1989.
13. Wiethölter H, Thron A, Scholz E and Dichgans J: Systemic *Candida albicans* infection with cerebral abscess and granulomas. *Clin Neuropathol* 3: 37-41, 1984.
14. Thron A and Wiethölter H: Cerebral candidiasis: CT studies in a case of brain abscess and granuloma due to *Candida albicans*. *Neuroradiology* 23: 223-225, 1982.
15. Holyst J, Majewski A and Tyszkiewicz S: Massive cerebellar abscess due to *Candida albicans*. *Neurochirurgia (Stuttg)* 19: 126-129, 1976.
16. Black JT: Cerebral candidiasis: Case report of brain abscess secondary to *Candida albicans*, and review of literature. *J Neurol Neurosurg Psychiatry* 33: 864-870, 1970.
17. Bagheri F, Cervellione KL, Maruf M, Marino W and Santucci T Jr: *Candida parapsilosis* meningitis associated with shunt infection in an adult male. *Clin Neurol Neurosurg* 112: 248-251, 2010.
18. Andres RH, Guzman R, Weis J, Schroth G and Barth A: Granuloma formation and occlusion of an unruptured aneurysm after wrapping. *Acta Neurochir (Wien)* 149: 953-958, 2007.
19. Lipton SA, Hickey WF, Morris JH and Loscalzo J: Candidal infection in the central nervous system. *Am J Med* 76: 101-108, 1984.
20. Yoganathan S, Chakrabarty B, Gulati S, Kumar A, Kumar A, Singh M and Xess I: *Candida tropicalis* brain abscess in a neonate: An emerging nosocomial menace. *Ann Indian Acad Neurol* 17: 448-450, 2014.

21. Maschke M, Dietrich U, Prumbaum M, Kastrup O, Turowski B, Schaefer UW and Diener HC: Opportunistic CNS infection after bone marrow transplantation. *Bone Marrow Transplant* 23: 1167-1176, 1999.
22. Antunes NL, Hariharan S and DeAngelis LM: Brain abscesses in children with cancer. *Med Pediatr Oncol* 31: 19-21, 1998.
23. Schelenz S and Gransden WR: Candidaemia in a London teaching hospital: Analysis of 128 cases over a 7-year period. *Mycoses* 46: 390-396, 2003.
24. Hitchcock CA, Pye GW, Troke PF, Johnson EM and Warnock DW: Fluconazole resistance in *Candida glabrata*. *Antimicrob Agents Chemother* 37: 1962-1965, 1993.
25. Komshian SV, Uwaydah AK, Sobel JD and Crane LR: Fungemia caused by *Candida* species and *Torulopsis glabrata* in the hospitalized patient: Frequency, characteristics, and evaluation of factors influencing outcome. *Rev Infect Dis* 11: 379-390, 1989.
26. Willocks L, Leen CL, Brett RP, Urquhart D, Russell TB and Milne LJ: Fluconazole resistance in AIDS patients. *J Antimicrob Chemother* 28: 937-939, 1991.
27. Fidel PL Jr, Vazquez JA and Sobel JD: *Candida glabrata*: Review of epidemiology, pathogenesis, and clinical disease with comparison to *C. albicans*. *Clin Microbiol Rev* 12: 80-96, 1999.
28. Selby R, Ramirez CB, Singh R, Kleopoulos I, Kusne S, Starzl TE and Fung J: Brain abscess in solid organ transplant recipients receiving cyclosporine-based immunosuppression. *Arch Surg* 132: 304-310, 1997.
29. Pham LV, Quang AT, Ton Nu PA, Duc TT and Thi HN: *Cladophialophora bantiana* and *Candida albicans* mixed infection in cerebral abscess of an HIV-negative patient. *J Infect Dev Ctries* 2: 245-248, 2008.
30. Hagensee ME, Bauwens JE, Kjos B and Bowden RA: Brain abscess following marrow transplantation: Experience at the Fred Hutchinson cancer research center, 1984-1992. *Clin Infect Dis* 19: 402-408, 1994.
31. Sanchez-Portocarrero J, Pérez-Cecilia E, Corral O, Romero-Vivas J and Picazo JJ: The central nervous system and infection by *Candida* species. *Diagn Microbiol Infect Dis* 37: 169-179, 2000.
32. Larbcharoen N, Wongwichai S, Chongtrakool P, Boongird A, Noinang A, Watcharananan SP, Tunlayadechanont S, Witoonpanich R and Phudhichareonrat S: Cerebral aspergillosis and cerebral candidiasis; a retrospective analysis of clinicopathologic features in Ramathibodi Hospital. *J Med Assoc Thai* 93: 1443-1450, 2010.
33. Fennelly AM, Slenker AK, Murphy LC, Moussouttas M and DeSimone JA: *Candida* cerebral abscesses: A case report and review of the literature. *Med Mycol* 51: 779-784, 2013.
34. Kaji M, Shoji H and Oizumi K: Intractable meningitis and intracranial abscess following sinusitis due to *Candida* species. *Kurume Med J* 45: 279-281, 1998.
35. Yampolsky C, Corti M and Negroni R: Fungal cerebral abscess in a diabetic patient successfully treated with surgery followed by prolonged antifungal therapy. *Rev Iberoam Micol* 27: 6-9, 2010.



This work is licensed under a Creative Commons Attribution-NonCommercial-NoDerivatives 4.0 International (CC BY-NC-ND 4.0) License.