

Prognostic significance of CD68, CD163 and Folate receptor- β positive macrophages in hepatocellular carcinoma

KOJI MINAMI¹, KIYOKAZU HIWATASHI¹, SHINICHI UENO², MASAHIKO SAKODA¹, SATOSHI IINO¹, HIROSHI OKUMURA¹, MOTOYUKI HASHIGUCHI¹, YOTA KAWASAKI¹, HIROSHI KURAHARA¹, YUKO MATAKI¹, KOSEI MAEMURA¹, HIROYUKI SHINCHI³ and SHOJI NATSUGOE¹

Departments of ¹Digestive Surgery, Breast and Thyroid Surgery and ²Clinical Oncology, Graduate School of Medical and Dental Sciences, Kagoshima University; ³Department of Health Sciences, Kagoshima University, Kagoshima 890-8520, Japan

Received October 11, 2017; Accepted January 18, 2018

DOI: 10.3892/etm.2018.5959

Abstract. Cluster of differentiation (CD)68 may be used as a pan-macrophage or M1 marker, whereas CD163 may be used as an M2 marker. Furthermore, folate receptor (FR) β exhibits an M2-like functional profile. In the present study, CD68 and CD163 were used to evaluate and classify tumor-associated macrophages (TAMs). The expression of CD68, CD163 and FR β by TAMs in hepatocellular carcinoma (HCC) Tissues was investigated. Samples from 105 patients with HCC were evaluated using immunohistochemistry. The results revealed that CD68 and CD163 overexpression was associated with a worse prognosis. The number of CD68 positive cells observed was significantly higher in patients with stage IV cancer. Furthermore, an increase in CD68 positive cells was observed in patients with median tumor size ≥ 3.5 cm and in patients with poorly differentiated HCC. The number of CD163 positive cells was also significantly increased in patients with median tumor size ≥ 3.5 cm and in those with poorly differentiated HCC. A low CD163/68 ratio was correlated with a worse outcome. The ratio was significantly lower in patients with stage IV cancer, patients with des-gamma-carboxy prothrombin abnormalities, patients with blood vessel infiltration and patients with intrahepatic metastasis. The number of FR β positive cells was not correlated with clinicopathological features. The results

of the present study indicate that overexpression of CD68 and CD163 may be associated with a worse patient outcome. The evaluation of CD68 and CD163 positive cells in a cancer microenvironment is controversial. TAMs are not simply cells with single markers or restricted M1 or M2 phenotypes; they are more diverse and heterogeneous. Further studies are required to determine the cross-interaction between diverse TAMs and the tumor microenvironment.

Introduction

Hepatocellular carcinoma (HCC) is the most common liver cancer (1). Currently, HCC is the third most deadly and fifth most common cancer worldwide (1,2). Chronic infection with hepatitis B virus, which affects $\sim 5\%$ of the global population, or hepatitis C virus (HCV), affecting which affects 2% of the global population, is a risk factor for the development of HCC (3). In Japan, a large number of patients are infected with hepatitis and, in 2008, HCC was the fourth most deadly and the sixth most common cancer in Japan (4).

It has been reported that inflammation serves important roles in tumorigenesis. A number of environmental causes and risk factors for cancer are associated with certain forms of chronic inflammation; it has been suggested that $\leq 20\%$ of cancers, including HCC, are linked to chronic infections (5). Chronic inflammation has long been associated with an increased incidence of malignancy and similarities in regulatory mechanisms have been suggested. The infiltration of innate immune cells, including macrophages and neutrophils, into tumors promotes tumor development via various mechanisms (5). Tumor-associated macrophages (TAMs) are associated with myeloid-derived suppressor cells and are key prototypic components of inflammation that drive neoplastic progression (6). It is known that solid tumors are generally infiltrated by macrophages (7). Studies have revealed that a high degree of macrophage infiltration is associated with poor prognosis for a number of human malignancies, including hepatocellular, colon, breast and lung carcinoma, and brain gliomas (7-12).

Polarized M1 and M2 macrophages represent the extremes of a continuum of functional states for TAMs. The classically

Correspondence to: Professor Kiyokazu Hiwatashi, Department of Digestive Surgery, Breast and Thyroid Surgery, Graduate School of Medical and Dental Sciences, Kagoshima University, 8-35-1 Sakuragaoka, Kagoshima 890-8520, Japan
E-mail: khiwa@m.kufm.kagoshima-u.ac.jp

Abbreviations: HCC, hepatocellular carcinoma; HCV, hepatitis C virus; TAMs, tumor-associated macrophages; FR, Folate receptor; PBS, phosphate-buffered saline; ICGR15, indocyanine green retention rate at 15; AFP, α -fetoprotein; DCP, des-gamma-carboxy prothrombin; OS, overall survival; RFS, recurrence-free survival

Key words: hepatocellular carcinoma, cluster of differentiation 68, cluster of differentiation 163, folate receptor β , macrophage

activated M1 macrophages are potent effector cells that kill microorganisms and tumor cells and produce copious amounts of proinflammatory cytokines (13). M2 macrophages tune inflammatory responses and adaptive Th1 immunity to promote angiogenesis as well as tissue remodeling and repair (13). Previous studies have indicated that cluster of differentiation (CD)68 and CD163 are the most common TAM markers (14,15).

CD68, first identified as a KP1 monoclonal antibody, recognizes epitopes in a wide variety of tissue macrophages, including Kupffer cells, germinal center, splenic and lamina propria macrophages, and granulocyte precursors (16). CD163, first identified as an RM3/1 monoclonal antibody, was discovered during the search for specific differentiation markers for mononuclear phagocytes (17). CD163 has been confirmed to be a phenotypic marker of M2 macrophages that can be used to distinguish M2 and M1 macrophages (17).

The folate receptor (FR) family includes four members that bind folic acid with high affinity (18,19). The FR β gene encodes glycosyl phosphatidylinositol-anchored endocytic receptors expressed in certain epithelial tissues, normal myeloid tissues and acute myelogenous leukemia (20-22). FR β expression has been reported in TAMs, which exhibit an M2-like functional profile and exert potent immunosuppressive functions within the tumor environment (18).

In the present study the expression of CD68, CD163 and FR β in TAMs from 105 HCC specimens was investigated using immunohistochemistry. The association between these markers and clinicopathological features in patients with HCC was also assessed.

Patients and methods

Patient characteristics. A total of 105 patients with primary HCC were treated using hepatic partial resection at the Department of Digestive Surgery, Kagoshima University Graduate School of Medicine (Kagoshima, Japan) between January 1996 and December 2002. The patients comprised 83 men and 22 women, with a median age of 64.7 years. Of these patients, 19 patients tested positive for the hepatitis B surface antigen, 73 were positive for the antibody to HCV and 13 were negative for the two viruses. The mean tumor diameter was 46.4 mm (range 10-150 mm). Macroscopically, 67 cases (63.8%) had simple nodular tumors, whereas 38 cases (36.2%) comprised other types. Microscopically, 20 tumors (19.0%) were well-differentiated HCC, 74 tumors (70.5%) were moderately differentiated and 8 tumors (7.6%) were poorly differentiated. A total of 36 tumors had infiltrated blood vessels and 27 cases presented with intrahepatic metastasis. For comorbidities, 41 cases presented with hypertension, 34 cases with diabetes mellitus and 12 cases with hyperlipidemia (Table I). Patients with a history of treatment for HCC and synchronous or metachronous multiple cancers in other organs were excluded from the present study. Follow-up data were obtained from all patients post-surgery, with a median follow-up time of 53 months.

Informed consent. The present study was approved by the Ethics Committees of the Graduate School of Medical and Dental Sciences, Kagoshima University (Kagoshima, Japan;

Table I. Patients characteristics.

Parameter	Value
No.	105
Age (years)	64.7 \pm 16.3
Gender; male/female	83/22
Hepatitis B/Hepatitis C/negative for both virus	19/73/13
Mean tumor diameter (mm)	46.4
Gross structure; simple nodular/other	67/38
Histological differentiation; well/moderately/poorly	20/74/8
Infiltration to blood vessel; yes/no	36/69
Intrahepatic metastasis; yes/no	27/78
Hypertension; yes/no	41/64
Diabetes Mellitus; yes/no	34/71
Hyperlipidemia; yes/no	12/93

Data are presented as median \pm standard deviation.

registration number 25-39) and was conducted according to the Declaration of Helsinki. Written informed consent was obtained from each patient, including consent to publish and to report individual data from the participant.

Immunohistochemistry. Tissues were immersed into 10% neutral buffered formalin for 24 h at room temperature immediately after resection and then embedded with paraffin. Consecutive 4- μ m sections were cut from each paraffin-embedded block. Sections were immunostained with anti-CD68 (cat. no. M0876; Dako; Agilent Technologies, Inc., Santa Clara, CA, USA), anti-CD163 (cat. no. Mob460; Diagnostic BioSystems, Inc., Pleasanton, CA, USA) and FR β antibody, which was kindly provided by Professor Matsuyama, Department of Immunology, Graduate School of Medical and Dental Sciences, Kagoshima University (23). Briefly, following blocking with 0.3% H₂O₂/methanol for 30 min at room temperature, specimens were blocked with PBS containing 5% normal horse serum (Vector Laboratories Inc., Burlingame, CA, USA) for 30 min at room temperature. Anti-CD68, anti-CD163 and FR β antibodies were used at a dilution of 1:100. Following overnight incubation at 4°C with the primary antibodies, specimens were briefly washed in PBS and incubated at room temperature for 30 min with polymer detection system used at 1:1 dilution (cat. no. 424132; Histofine simple stain MAX PO; Nichirei Biosciences, Tokyo, Japan). The specimens were washed with PBS and developed for 2 min at room temperature using diaminobenzidine solution (Dako; Agilent Technologies, Inc.). Specimens were subsequently washed with water and counterstained with Meyer's hematoxylin for 30 sec at room temperature (Sigma-Aldrich; Merck KGaA, Darmstadt, Germany).

Evaluation of CD68, CD163 and FR β immunostaining. To evaluate the results of immunohistochemical staining, the immunostained sections were scanned using a BX50-32 light microscope and DP71-SET-A digital camera (both Olympus Corporation, Tokyo, Japan) at a magnification of x40. The sections were analyzed with cellSens Standard software

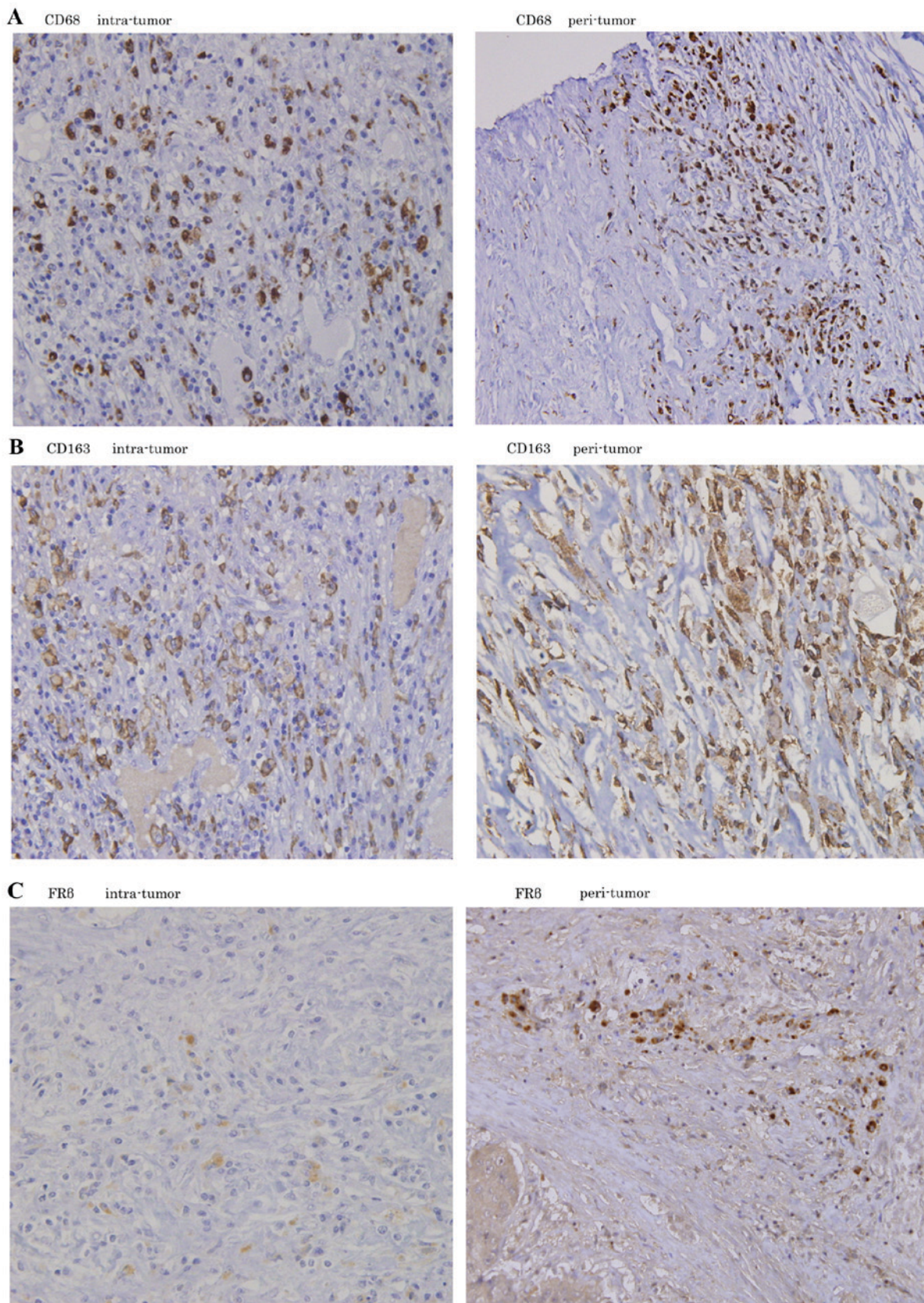

Figure 1. (A) CD68, (B) CD163 and (C) FR β positive cells in intra-tumor and peri-tumor lesions by immunohistochemistry. Magnification, x200. CD, cluster of differentiation; FR, folate receptor.

(v1.11; Olympus Corporation). The six fields of intra-tumor and peri-tumor lesions with the greatest staining intensity in each specimen were selected, the number positive cells

in each field was counted manually using high power (x200 magnification) light microscopy and the mean number of positive cells for each specimen was calculated. The peri-tumoral

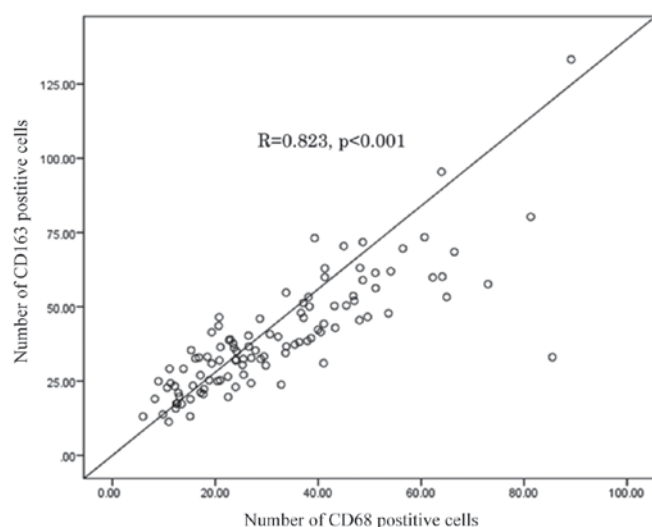

Figure 2. A significant correlation was observed between the number of CD68 and CD163 cells. CD, cluster of differentiation.

lesion was defined as the area within 2 mm from the external edge of the tumor. The intra-tumoral lesion was defined as the remaining area of the tumor. Two investigators assessed the slides without knowing the clinicopathological features and were blinded to each other's evaluation. They agreed on all slides examined. The mean values for the positive cells in the two locations were evaluated.

Clinicopathological factors. Clinicopathological factors selected for evaluation included preoperative laboratory values [including indocyanine green retention rate at 15 min (ICGR15) and tumor markers α -fetoprotein (AFP) and des-gamma-carboxy prothrombin (DCP)]. Histopathological diagnosis was based on evaluation of tumor size, the number of tumor nodules, lymph node metastasis and infiltration of blood vessels (portal vein and hepatic artery and/or vein). The tumor stage and pathological parameters were determined according to the General Rules for the Clinical and Pathological Study of Primary Liver Cancer (24). The overall survival (OS) was calculated from the date of resection to the date of mortality regardless of the cause. Recurrence-free survival (RFS) was calculated from the date of resection to the date that the tumor recurrence was diagnosed or from the date of resection to the last visit if recurrence was not diagnosed.

Statistical analysis. An unpaired t-test was used to evaluate continuous variables. Analysis of variance (ANOVA) was used to determine whether there was a significant difference between groups of tumor stage and histological differentiation. When ANOVA showed a significant result, the Tukey honest significance difference test was used to define between which groups there was a significant difference. The cumulative OS and RFS rates were calculated using the Kaplan-Meier method and tested using the Generalized Wilcoxon test. Data are presented as the mean \pm standard deviation. Correlations were analyzed using Pearson's correlation coefficient. Statistical analyses were performed using the SPSS statistical software package (version 24; IBM

Corp., Armonk, NY, USA). $P < 0.05$ was considered to indicate a statistically significant difference.

Results

CD68, CD163 and FR β expression in lesions. Positive staining for CD68, CD163 and FR β was assessed in intra-tumor and peri-tumor lesions, and was mainly observed in the cytoplasm of stroma cells. The majority of tumor cells and hepatic cells were negatively stained (Fig. 1).

Comparison of CD68 and CD163 expression with clinicopathological features. To elucidate the biological significance of CD68 and CD163 expression in HCC, the number of CD68 and CD163 positive cells was compared with the clinicopathological features of 105 patients. The number of CD68 positive cells was significantly correlated with that of CD163 positive cells ($R = 0.823$; $P < 0.001$; Fig. 2). The number of CD68 positive cells was significantly higher in patients with stage IV cancer compared with stage III cancer ($P = 0.035$; Table II) and lower in patients with simple nodular type tumors, which had good prognosis, compared with patients who were not diagnosed with simple nodular type tumors ($P = 0.021$; Table II). CD163 positive cells were significantly more abundant in patients with median tumor size ≥ 3.5 cm ($P = 0.049$; Table III) and in patients with poorly differentiated HCC ($P = 0.038$; Table III). The CD163/68 ratio was also compared with clinicopathological features. The ratio was significantly lower in patients with stage IV cancer ($P = 0.048$ vs. stage I; $P = 0.017$ vs. stage III; Table IV), DCP abnormalities ($P = 0.047$; Table IV), infiltration to blood vessels ($P = 0.016$; Table IV) and intrahepatic metastasis ($P = 0.050$; Table IV). A lower ratio appeared to be associated with the clinical malignancy.

Correlation between FR β expression, clinicopathological features, CD68 and CD163 expression. To clarify the role of the M2 macrophage in HCC, further examination was performed to evaluate the expression of FR β as another M2 macrophage marker, as well as the number of FR β positive cells compared with the clinicopathological features and CD68 and CD163 expression. No significant correlation was observed between FR β positive cells and clinicopathological features (Table V); however the number of FR β positive cells was significantly correlated with CD68 expression and with CD163 expression ($R = 0.694$, $P < 0.001$; $R = 0.471$, $P < 0.001$, respectively; data not shown).

Association between prognosis and CD68, CD163 and FR β expression. Patients were divided into subgroups depending on the number of CD68 and CD163 cells observed and the CD163/68 ratio, as well as into FR β positive or negative groups. The OS and RFS for the groups were then compared. No significant differences in OS and RFS were identified between groups (Figs. 3-6).

When a cut-off value of 1.0 was set for the CD163/68 ratio, OS (for the lower ratio group was significantly shorter compared with the higher ratio group median survival 84.2 vs. 72.3 months; $P = 0.046$; Fig. 7). However, no significant differences in RFS were identified between the two groups (Fig. 7).

Table II. The comparison for the number of CD68 positive cells with the clinic-pathological features.

Variables	CD68	P-value
Male (83)/female (22)	32.207±18.466	0.996
Tumor size ≥3.5 cm		
Yes (54)/No (51)	35.288±18.003	0.070
Tumor numbers ≥2		
Yes (40)/No (65)	34.959±18.654	0.220
Tumor stage		
I (17)	27.588±16.897	0.853 ^a
II (34)	31.762±17.335	0.035 ^b
III (35)	29.113±16.397	0.991 ^c
IV (19)	42.811±20.056	0.051 ^d
		0.922 ^e
		0.128 ^f
ICGR15 ≥10%		
Yes (63)/No (35)	32.150±16.162	0.739
AFP ≥10 ng/ml		
Yes (60)/No (31)	33.308±17.210	0.652
DCP ≥40 mAU/ml		
Yes (58)/No (19)	25.824±15.745	0.112
Pathological parameter		
Gross structure; simple nodular type		
Yes (67)/No (38)	37.553±20.218	0.021
Histological differentiation		
Well (13)	21.623±12.117	0.096 ^g
Moderately (79)	32.802±17.998	0.073 ^h
Poorly (10)	32.802±17.998	0.635 ⁱ
Infiltration to blood vessel		
Yes (36)/No (69)	34.082±18.126	0.442
Intrahepatic metastasis		
Yes (27)/No (78)	35.617±16.519	0.255

Data are presented as number, percent and median ± standard deviation, tested using the unpaired t-test. For the analysis of tumor stage and histological differentiation, analysis of variance was used followed by a Tukey honest significance difference test. ^aI vs. II; ^bIII vs. IV; ^cI vs. III; ^dI vs. IV; ^eII vs. III; ^fII vs. IV; ^gwell vs. moderately, ^hwell vs. poorly, ⁱmoderately vs. poorly.

Table III. The comparison for the number of CD163 positive cells with the clinic-pathological features.

Variables	CD163		P-value
Male (83)/female (22)	39.848 \pm 19.999	40.311 \pm 15.644	0.996
Tumor size \geq 3.5 cm			
Yes (54)/No (51)	43.507 \pm 20.927	36.173 \pm 16.321	0.049
Tumor numbers \geq 2			
Yes (40)/No (65)	40.706 \pm 16.880	39.476 \pm 20.460	0.750
Tumor stage			
I (17)/II (34)	35.977 \pm 14.359	40.407 \pm 23.241	0.865 ^a 0.709 ^b
III (35)/IV (19)	38.844 \pm 18.076	44.695 \pm 16.604	0.958 ^c 0.527 ^d 0.987 ^e 0.863 ^f
ICGR15 \geq 10%			
Yes (63)/No (35)	38.010 \pm 17.947	40.239 \pm 15.752	0.540
AFP \geq 10 ng/ml			
Yes (60)/No (31)	37.773 \pm 16.114	41.515 \pm 16.794	0.304
DCP \geq 40 mAU/ml			
Yes (58)/No (19)	39.627 \pm 16.721	33.766 \pm 13.859	0.172
Pathological parameter			
Gross structure; simple nodular type			
Yes (67)/No (38)	38.353 \pm 20.044	42.751 \pm 17.208	0.259
Histological differentiation			
Well (13)		29.715 \pm 9.846	0.164 ^g
Moderately (79)		40.083 \pm 19.151	0.038 ^h
Poorly (10)		49.455 \pm 24.717	0.305 ⁱ
Infiltration to blood vessel			
Yes (36)/No (69)	38.131 \pm 15.935	40.891 \pm 20.606	0.485
Intrahepatic metastasis			
Yes (27)/No (78)	40.917 \pm 15.603	39.608 \pm 20.251	0.761

Data are presented as number, percent and median \pm standard deviation, tested using the unpaired t-test. For the analysis of tumor stage and histological differentiation, analysis of variance was used followed by a Tukey honest significance difference test. ^aI vs. II; ^bIII vs. IV; ^cI vs. III; ^dI vs. IV; ^eII vs. III; ^fII vs. IV; ^gwell vs. moderately, ^hwell vs. poorly, ⁱmoderately vs. poorly.

Table IV. The comparison for the CD163/CD68 ratio with the clinic-pathological features.

Variables	CD163/68 ratio	P-value
Male (83)/female (22)	1.363±0.426	0.792
Tumor size ≥3.5cm		
Yes (54)/No (51)	1.318±0.356	0.213
Tumor numbers ≥2		
Yes (40)/No (65)	1.321±0.487	0.375
Tumor stage		
I (17)/II (34)	1.494±0.476	0.474 ^a
		0.017 ^b
		1.000 ^c
		0.048 ^d
		0.332 ^e
		0.404 ^f
III (35)/IV (19)	1.133±0.280	
ICGR15 ≥10%		
Yes (63)/No (35)	1.392±0.474	0.680
AFP ≥10 ng/ml		
Yes (60)/No (31)	1.349±0.466	0.876
DCP ≥40 mAU/ml		
Yes (58)/No (19)	1.310±0.380	0.047
Pathological parameter		
Gross structure; simple nodular type		
Yes (67)/No (38)	1.402±0.390	0.289
Histological differentiation		
Well (13)	1.635±0.648	0.039 ^g
Moderately (79)	1.322±0.373	0.548 ^h
Poorly (10)	1.450±0.433	0.642 ⁱ
Infiltration to blood vessel		
Yes (36)/No (69)	1.230±0.346	0.016
Intrahepatic metastasis		
Yes (27)/No (78)	1.230±0.359	0.050

Data are presented as number, percent and median ± standard deviation, tested using the unpaired t-test. For the analysis of tumor stage and histological differentiation, analysis of variance was used followed by a Tukey honest significance difference test. ^aI vs. II; ^bIII vs. IV; ^cI vs. III; ^dI vs. IV; ^eII vs. III; ^fII vs. IV; ^gwell vs. moderately, ^hwell vs. poorly, ⁱmoderately vs. poorly.

Table V. The comparison for the number of FR β positive cells with the clinic-pathological features.

Variables	CD163/68		P-value
Male (83)/female (22)	6.013 \pm 8.986	6.514 \pm 7.655	0.812
Tumor size \geq 3.5 cm			
Yes (54)/No (51)	6.761 \pm 8.915	5.437 \pm 8.483	0.438
Tumor numbers \geq 2			
Yes (40)/No (65)	7.343 \pm 9.967	5.365 \pm 7.792	0.259
Tumor stage			
I (17)/II (34)	4.853 \pm 6.780	5.150 \pm 6.676	0.999 ^a 0.184 ^b 0.997 ^c 0.228 ^d 1.000 ^e 0.156 ^f
III (35)/IV (19)	5.380 \pm 9.094	10.342 \pm 11.598	
ICGR15 \geq 10%			
Yes (63)/No (35)	6.589 \pm 9.568	4.309 \pm 6.252	0.208
AFP \geq 10 ng/ml			
Yes(60)/No(31)	6.889 \pm 9.784	4.932 \pm 7.041	0.326
DCP \geq 40 mAU/ml			
Yes (58)/No (19)	6.383 \pm 9.373	6.411 \pm 9.518	0.991
Pathological parameter			
Gross structure; simple nodular type			
Yes (67)/No (38)	4.912 \pm 7.440	8.245 \pm 10.312	0.059
Histological differentiation			
Well (13)		2.877 \pm 5.109	0.335 ^g
Moderately (79)		6.461 \pm 9.103	0.973 ^h
Poorly (10)		3.670 \pm 5.461	0.588 ⁱ
Infiltration to blood vessel			
Yes (36)/No (69)	7.358 \pm 10.723	5.471 \pm 7.424	0.293
Intrahepatic metastasis			
Yes (27)/No (78)	7.467 \pm 7.647	5.651 \pm 9.024	0.352

Data are presented as number, percent and median \pm standard deviation. The values were tested using the unpaired t-test. For the analysis of tumor stage and histological differentiation, analysis of variance was used followed by a Tukey honest significance difference test. ^aI vs. II; ^bI vs. III; ^cI vs. IV; ^dII vs. III; ^eII vs. IV; ^fIII vs. IV; ^gwell vs. moderately differentiated; ^hmoderately vs. poorly differentiated; ⁱwell vs. poorly differentiated.

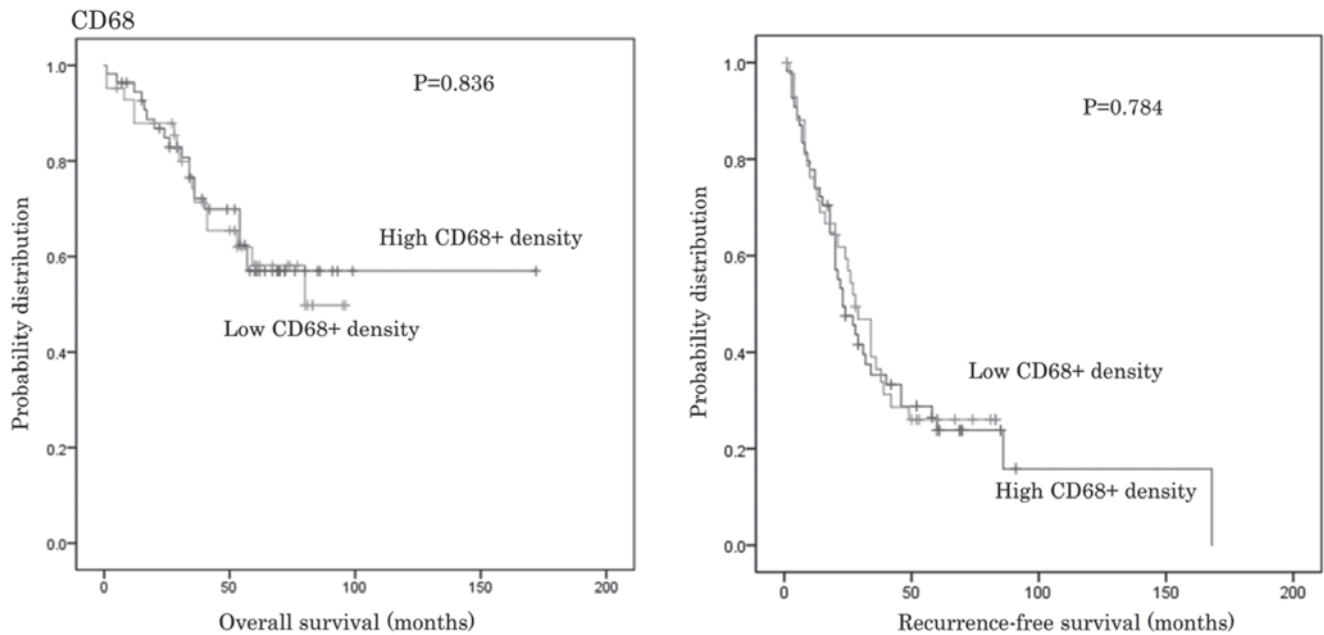

Figure 3. Patients were divided into CD68 expression with higher or lower values than average. No significant differences were identified in OS ($P=0.836$) and RFS ($P=0.784$), between patients with high and low expression of CD68. CD, cluster of differentiation; OS, overall survival; RFS, recurrence-free survival.

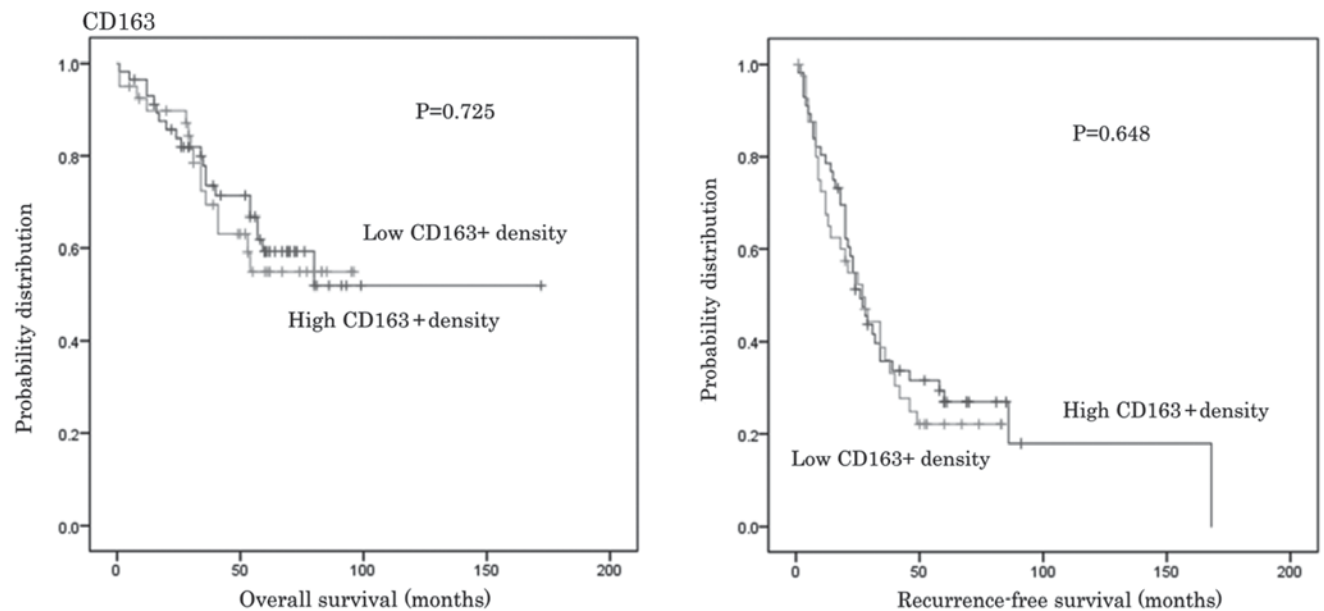

Figure 4. Patients were divided into CD163 expression with higher or lower values than average. No significant differences were identified in OS ($P=0.725$) and RFS ($P=0.648$), between patients with high and low expression of CD163. CD, cluster of differentiation; OS, overall survival; RFS, recurrence-free survival.

Discussion

Monocytes are recruited from the circulation at sites of injury, inflammation, infection and malignancy, where they differentiate into tissue macrophages (25). The expression of numerous myeloid lineage markers can change upon exposure to inflammatory mediators and secreted factors from invading cancer cells (26). There have been a number of studies involving macrophage surface markers and various classes of macrophages have been proposed (16-18).

TAMs, which express CD68 and CD163 in HCC, were evaluated using immunohistochemistry. The significance of

CD68 and CD163 positive cells in a cancer microenvironment is controversial. Previous studies have indicated that CD68 and CD163 are the most common TAM markers (14,15). CD68, as a pan-macrophage or M1 marker, and CD163 as an M2 marker, have frequently been used to evaluate and classify TAMs (14,27). The infiltration of CD68 and CD163 positive cells in tumors is correlated with poor patient prognosis in cancers, including hepatocellular, breast, bladder and ovarian cancer as well as hilar cholangiocarcinoma (8,28-31). The results of the present study demonstrated that high expression of CD68 and CD163 was associated with worse outcome. However, Koelzer *et al* (26), reported that strong infiltration was correlated with favorable

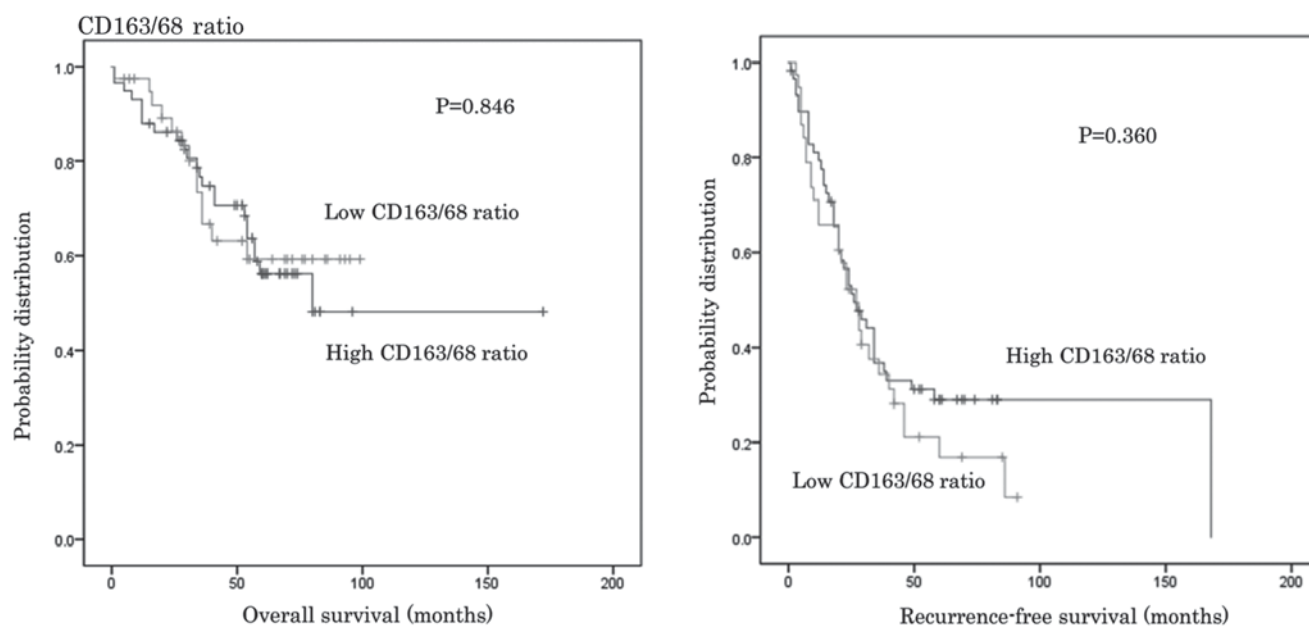

Figure 5. Patients were divided into CD163/68 ratio with higher or lower values than average. No significant differences were identified in OS ($P=0.846$) and RFS ($P=0.360$), between patients with high and low CD163/68 ratio. CD, cluster of differentiation; OS, overall survival; RFS, recurrence-free survival.

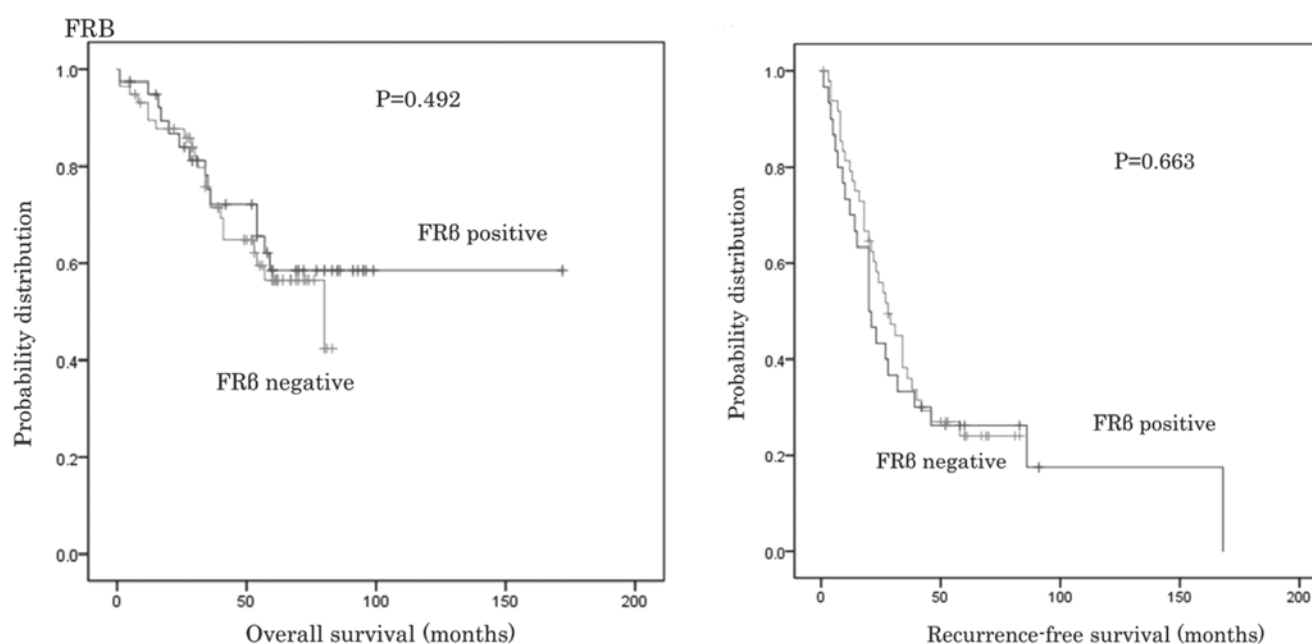

Figure 6. Patients were divided into FR β positive or negative groups with higher or lower values than average. No significant differences were identified in OS ($P=0.492$) and RFS ($P=0.663$), between patients positive for FR β and those negative for FR β . FR, folate receptor; OS, overall survival; RFS, recurrence-free survival.

clinicopathological features in colon cancer. They observed that 40% of all CD68 positive macrophages were CD163 positive, and 60% were inducible nitric oxide synthase (M1 macrophage marker) positive with double immunohistochemistry. In fact, a marked correlation between CD163 and CD68 was observed in the present study. These results may demonstrate that TAMs are not simply cells with single markers or restricted M1 or M2 phenotypes and that they are more diverse and heterogeneous, with cells exhibiting considerable plasticity driven by environmental factors. Additionally, organ type may influence the prognostic impact of macrophages (26).

The correlation between the CD163/68 ratio and clinicopathological features was assessed. The ratio was significantly lower in patients with stage IV cancer, DCP abnormalities, infiltration to blood vessels and intrahepatic metastasis (Table IV). The OS of the group with a CD163/68 ratio <1 was significantly shorter than that for the higher ratio group (Fig. 7). A lower CD163/68 ratio appeared to be associated with worse prognosis in the present study. Komohara *et al* (32) examined the association between the CD163/68 ratio and the patient prognosis in glioma. They identified a significantly improved survival rate for patients with a lower CD163/68

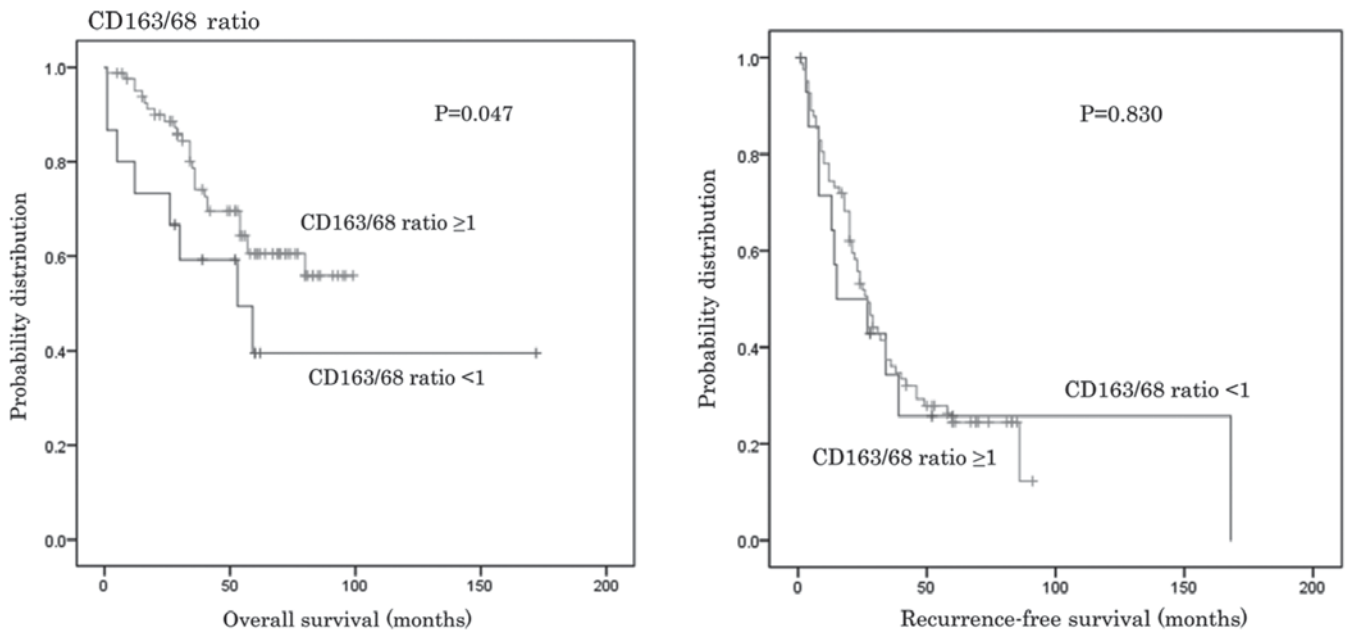

Figure 7. When a cut-off value of 1.0 was set for the CD163/68 ratio, OS for the lower ratio group was significantly shorter than that for the higher ratio group ($P=0.047$). However, no significant differences were identified in RFS in the two groups ($P=0.830$). CD, cluster of differentiation; OS, overall survival; RFS, recurrence-free survival.

ratio, and their results are in agreement with those of the present study. These results may also demonstrate that TAMs are diverse and heterogeneous and that the organ type influences the prognostic impact of macrophages.

The association between the number of FR β positive cells, M2 macrophage markers, and the clinicopathological features was also evaluated. Nagai *et al* (33) and Nagayoshi *et al* (23), demonstrated that all FR β -expressing cells were CD68 positive macrophages in glioblastoma, that the expression of FR β was limited to activated macrophages, and that TAM depletion by FR β monoclonal antibody reduced tumor growth into C6 glioma xenografts in nude mice. Puig-Kröger *et al* (18), also reported that FR β was a marker for M2 macrophages. However, de Boer *et al* (34), reported that FR β status did not correlate with OS, RFS or other clinicopathological factors in colon, ovarian, and breast cancer, and concluded that FR β positivity in tissue macrophages near an infiltrative tumor reflected not only a tumor-specific phenomenon but also an inflammatory process. The results of the current study also demonstrated that the number of FR β positive cells was not correlated to the clinicopathological features. This is because FR β positivity may reflect an inflammatory process, and our study group may possess not only tumor-specific but also inflammatory macrophages.

In conclusion, the present study on HCC demonstrated that high expression of CD68 and CD163 appeared to be associated with worse outcome. Particularly, a low CD163/68 ratio strongly correlated with worse results, and a CD163/68 ratio <1 was associated with worse prognosis. However, the number of FR β positive cells was not correlated with the clinicopathological features. As immunohistochemistry can only measure one or two markers per sample, it may not fully reflect the complex factors involved. This is a limitation of our and a number of immunohistochemistry studies. More advanced studies using different technologies

are expected, and further studies are required to determine the cross-interaction between diverse TAMs and the tumor microenvironment.

Acknowledgements

The authors want to thank Professor Takami Matsuyama from the Department of Immunology, Kagoshima University School of Medicine (Kagoshima, Japan), for offering us the FR β antibody.

Funding

No funding was received.

Availability of data and materials

The datasets used and/or analyzed during the current study are available from the corresponding author on reasonable request.

Authors' contributions

KM, KH, SU, MS, HO and SN contributed to the conception and design of this study. KM, KH, SU, MS, SI, YK, MH, HK, YM, KM and HS collected the patient's data and provided the figures. KM, KH, SU, MS, HO and SN were involved in drafting and revising the manuscript. All authors read and approved the final manuscript.

Ethics approval and consent to participate

The present study was approved by the ethics committees of the Graduate School of Medical and Dental Sciences, Kagoshima University, Japan (registration number 25-39) and was conducted according to the ethical guidelines of

the Declaration of Helsinki. Written informed consent was obtained from each patient.

Consent for publication

Not applicable.

Competing interests

The authors declare that they have no competing interests.

References

- El-Serag HB and Mason AC: Rising incidence of hepatocellular carcinoma in the United States. *N Engl J Med* 340: 745-750, 1999.
- Bosch FX, Ribes J and Borràs J: Epidemiology of primary liver cancer. *Semin Liver Dis* 19: 271-285, 1999.
- El-Serag HB: Epidemiology of viral hepatitis and hepatocellular carcinoma. *Gastroenterology* 142: 1264-1273.e1, 2012.
- Japan Ministry of Health, Labor and Welfare carried out in 2008.
- Grivennikov SI, Greten FR and Karin M: Immunity, inflammation, and cancer. *Cell* 140: 883-899, 2010.
- Yoshimura A: Signal transduction of inflammatory cytokines and tumor development. *Cancer Sci* 97: 439-447, 2006.
- Bacman D, Merkel S, Croner R, Papadopoulos T, Brueckl W and Dimmler A: TGF-beta receptor 2 downregulation in tumour-associated stroma worsens prognosis and high-grade tumours show more tumour-associated macrophages and lower TGF-beta1 expression in colon carcinoma: A retrospective study. *BMC Cancer* 7: 156, 2007.
- Kong LQ, Zhu XD, Xu HX, Zhang JB, Lu L, Wang WQ, Zhang QB, Wu WZ, Wang L, Fan J, *et al*: The clinical significance of the CD163+ and CD68+ macrophages in patients with hepatocellular carcinoma. *PLoS One* 8: e59771, 2013.
- Bolat F, Kayaselcuk F, Nursal TZ, Yagmurdu MC, Bal N and Demirhan B: Microvessel density, VEGF expression, and tumor-associated macrophages in breast tumors: Correlations with prognostic parameters. *J Exp Clin Cancer Res* 25: 365-372, 2006.
- Chen JJ, Lin YC, Yao PL, Yuan A, Chen HY, Shun CT, Tsai MF, Chen CH and Yang PC: Tumor-associated macrophages: The double-edged sword in cancer progression. *J Clin Oncol* 23: 953-964, 2005.
- Deininger MH, Meyermann R and Schluesener HJ: Expression and release of CD14 in astrocytic brain tumors. *Acta Neuropathol* 106: 271-277, 2003.
- Bingle L, Brown NJ and Lewis CE: The role of tumour-associated macrophages in tumour progression: Implications for new anticancer therapies. *J Pathol* 196: 254-265, 2002.
- Mantovani A, Sozzani S, Locati M, Allavena P and Sica A: Macrophage polarization: Tumor-associated macrophages as a paradigm for polarized M2 mononuclear phagocytes. *Trends Immunol* 23: 549-555, 2002.
- Elliott LA, Doherty GA, Sheahan K and Ryan EJ: Human tumor-infiltrating myeloid cells: Phenotypic and functional diversity. *Front Immunol* 8: 86, 2017.
- Pancione M, Giordano G, Remo A, Febbraro A, Sabatino L, Manfrin E, Ceccarelli M and Colantuoni V: Immune escape mechanisms in colorectal cancer pathogenesis and liver metastasis. *J Immunol Res* 2014, 686879, 2014.
- Pulford KA, Rigney EM, Micklem KJ, Jones M, Stross WP, Gatter KC and Mason DY: KP1: A new monoclonal antibody that detects a monocyte/macrophage associated antigen in routinely processed tissue sections. *J Clin Pathol* 42: 414-421, 1989.
- Zwadlo G, Voegeli R, Schulze Osthoff K and Sorg C: A monoclonal antibody to a novel differentiation antigen on human macrophages associated with the down-regulatory phase of the inflammatory process. *Exp Cell Biol* 55: 295-304, 1987.
- Puig-Kröger A, Sierra-Filardi E, Domínguez-Soto A, Samaniego R, Corcuera MT, Gómez-Aguado F, Ratnam M, Sánchez-Mateos P and Corbí AL: Folate receptor beta is expressed by tumor-associated macrophages and constitutes a marker for M2 anti-inflammatory/regulatory macrophages. *Cancer Res* 69: 9395-9403, 2009.
- Leamon CP and Jackman AL: Exploitation of the folate receptor in the management of cancer and inflammatory disease. *Vitam Horm* 79: 203-233, 2008.
- Ross JF, Wang H, Behm FG, Mathew P, Wu M, Booth R and Ratnam M: Folate receptor type beta is a neutrophilic lineage marker and is differentially expressed in myeloid leukemia. *Cancer* 85: 348-357, 1999.
- Pan XQ, Zheng X, Shi G, Wang H, Ratnam M and Lee RJ: Strategy for the treatment of acute myelogenous leukemia based on folate receptor beta-targeted liposomal doxorubicin combined with receptor induction using all-trans retinoic acid. *Blood* 100: 594-602, 2002.
- Hao H, Qi H and Ratnam M: Modulation of the folate receptor type beta gene by coordinate actions of retinoic acid receptors at activator Sp1/ets and repressor AP-1 sites. *Blood* 101: 4551-4560, 2003.
- Nagayoshi R, Nagai T, Matsushita K, Sato K, Sunahara N, Matsuda T, Nakamura T, Komiya S, Onda M and Matsuyama T: Effectiveness of anti-folate receptor beta antibody conjugated with truncated pseudomonas exotoxin in the targeting of rheumatoid arthritis synovial macrophages. *Arthritis Rheum* 52: 2666-2675, 2005.
- Liver Cancer Study Group of Japan: The General Rules for the Clinical and Pathological Study of Primary Liver Cancer. The 6th edition. Kanehara syuppan, 2015.
- Atanasov G, Hau HM, Dietel C, Benzing C, Krenzien F, Brandl A, Wiltberger G, Matia I, Prager I, Schierle K, *et al*: Prognostic significance of macrophage invasion in hilar cholangiocarcinoma. *BMC Cancer* 15: 790, 2015.
- Koelzer VH, Canonica K, Dawson H, Sokol L, Karamitopoulou-Diamantis E, Lugli A and Zlobec I: Phenotyping of tumor-associated macrophages in colorectal cancer: Impact on single cell invasion (tumor budding) and clinicopathological outcome. *Oncoimmunology* 5: e1106677, 2015.
- Yamaguchi T, Fushida S, Yamamoto Y, Tsukada T, Kinoshita J, Oyama K, Miyashita T, Tajima H, Ninomiya I, Munesue S, *et al*: Tumor-associated macrophages of the M2 phenotype contribute to progression in gastric cancer with peritoneal dissemination. *Gastric Cancer* 19: 1052-1065, 2016.
- Balermipas P, Rödel F, Liberz R, Oppermann J, Wagenblast J, Ghanaati S, Harter PN, Mittelbronn M, Weiss C, Rödel C and Fokas E: Head and neck cancer relapse after chemoradiotherapy correlates with CD163+ macrophages in primary tumour and CD11b+ myeloid cells in recurrences. *Br J Cancer* 111: 1509-1518, 2014.
- Ino Y, Yamazaki-Itoh R, Shimada K, Iwasaki M, Kosuge T, Kanai Y and Hiraoka N: Immune cell infiltration as an indicator of the immune microenvironment of pancreatic cancer. *Br J Cancer* 108: 914-923, 2013.
- Zhang B, Wang Z, Wu L, Zhang M, Li W, Ding J, Zhu J, Wei H and Zhao K: Circulating and tumor-infiltrating myeloid-derived suppressor cells in patients with colorectal carcinoma. *PLoS One* 8: e57114, 2013.
- Mahmoud SM, Lee AH, Paish EC, Macmillan RD, Ellis IO and Green AR: Tumour-infiltrating macrophages and clinical outcome in breast cancer. *J Clin Pathol* 65: 159-163, 2012.
- Komohara Y, Ohnishi K, Kuratsu J and Takeya M: Possible involvement of the M2 anti-inflammatory macrophage phenotype in growth of human gliomas. *J Pathol* 216: 15-24, 2008.
- Nagai T, Tanaka M, Tsuneyoshi Y, Xu B, Michie SA, Hasui K, Hirano H, Arita K and Matsuyama T: Targeting tumor-associated macrophages in an experimental glioma model with a recombinant immunotoxin to folate receptor beta. *Cancer Immunol Immunother* 58: 1577-1586, 2009.
- de Boer E, Crane LM, van Oosten M, van der Vegt B, van der Sluis T, Kooijman P, Low PS, van der Zee AG, Arts HJ, van Dam GM and Bart J: Folate receptor-beta has limited value for fluorescent imaging in ovarian, breast and colorectal cancer. *PLoS One* 10: e0135012, 2015.