

Case series of an alternative therapy for generalised lichen planus: Four case studies

LAWRENCE CHUKWUDI NWABUDIKE¹, MAGDALENA MIULESCU² and ALIN LAURENTIU TATU³

¹Department of Outpatient Dermatology, 'N. Paulescu' National Institute of Diabetes, 023553 Bucharest;

²Department of Morphological and Functional Sciences, Faculty of Medicine and Pharmacy,

'Dunărea de Jos' University of Galați; ³Medical and Pharmaceutical Research Unit/Competitive,

Interdisciplinary Research Integrated Platform, 'Dunărea de Jos', ReForm-UDJG,

Research Centre in the Field of Medical and Pharmaceutical Sciences, Faculty of Medicine, Department of

Pharmacy/Pharmacology Sciences, 'Dunărea de Jos' University of Galați, 800010 Galați, Romania

Received November 11, 2018; Accepted April 1, 2019

DOI: 10.3892/etm.2019.7677

Abstract. Lichen planus (LP) is an idiopathic, cell-mediated immune disorder, accompanied by itching. Spontaneous remission occurs. Topical and systemic therapies are utilised. Four cases of generalized LP with and without mucosal involvement treated homeopathically are presented. Case 1: A 48-year-old female presented with a 7-month history of generalized itchy rash, which had been diagnosed as LP, treated unsuccessfully with topical steroids and removal of dental fillings. Examination revealed violaceous papules on upper and lower limbs, oral mucosal lesions and an irregular, erythematous, blanching, macular rash on the chest. She received homeopathic *Ignatia amara* at medication dilution factor (MK) potency, weekly dose and went into remission at 3 months. Patient remains in remission. Case 2: A 65-year-old female presented with a 27-year history of generalized, LP, which had been unresponsive to topical steroids. Examination showed generalized, violaceous papules, with no mucosal involvement. She received homeopathic *Aurum metallicum*, MK potency, weekly, and went into remission. She relapsed at 8 months after onset of therapy, following a very stressful incident, but gained remission again with *Aurum metallicum* after 1 month of therapy. She remains in remission. Case 3: A 38-year-old male presented with a 21-year history of generalized LP. Medical history was significant for hepatitis B and asthma. Topical steroid therapy was only partially successful. Examination revealed generalized, violaceous

papules, with oral and genital involvement. He received homeopathic *Lycopodium* at MK potency, weekly, and remitted by 2 months. He remains in remission. Case 4: A 41-year-old male presented with a 12-year history of generalized hypertrophic LP, which had responded partially to topical steroids and ultraviolet A therapy. Medical history was significant for reduced sense of smell. Examination revealed generalized, violaceous, hypertrophic papules and nodules. He received homeopathic *Carcinosinum* at MK potency and remitted at 6-months. In its long-standing, generalized form, with mucosal involvement, LP may respond to individualized homeopathy. More research may clarify homeopathy's place in LP therapy.

Introduction

Lichen planus (LP) is an idiopathic, cell-mediated immune disorder, accompanied by itching, mucosal lesions and characteristic skin lesions in most cases. The clinical manifestations of LP have been described as the '6 Ps' of LP, namely: Pruritic, purple, polygonal, planar, papules and plaques, encompassing the main manifestations of this disorder (1). Different subtypes of LP are more prevalent in certain populations and sub groups, for example, actinic, hypertrophic, pigmentosus and childhood variants are more common in African American and darker-skinned populations. Of note, childhood LP has a greater male prevalence, which is unusual for an autoimmune disorder (1).

There is a potential for the development of malignancy in association with mucosal lesions. Spontaneous remission occurs. Topical and systemic therapies are utilized including potent topical steroids, topical calcineurin inhibitors, psoralen and ultraviolet A (PUVA), narrow band UVB, oral corticosteroids and acitretin (2).

Since these therapies are not without complications and may be ineffective in some cases, other treatment modalities with potential are welcome. Complementary and alternative or integrative therapies have been tried as a therapeutic possibility and as a way of avoiding the side effects of conventional therapies. A study of Ayurvedic medicine, combining herbs

Correspondence to: Dr Lawrence Chukwudi Nwabudike, Department of Outpatient Dermatology, 'N. Paulescu' National Institute of Diabetes, 5-7 Ion Movila Street, Sector 2, 023553 Bucharest, Romania

E-mail: chukwudi.nwabudike@live.com

Key words: mucosal lichen planus, generalized lichen planus, complementary and alternative medicine, homeopathic medicine, homeopathy

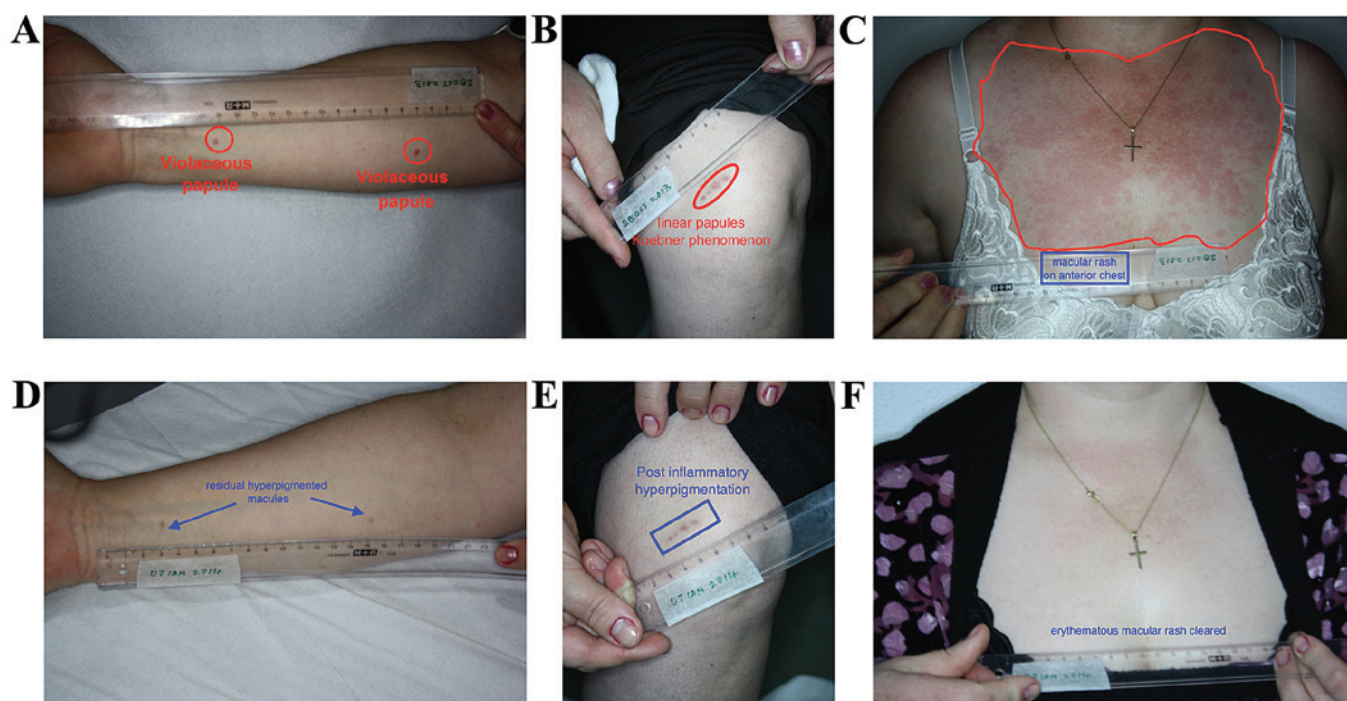

Figure 1. (A) Violaceous papules on right forearm. (B) Linear distribution of violaceous papules of left knee in Koebner phenomenon. (C) Erythematous, irregularly-defined macules on chest. (D) Remission with lesions cleared from forearm. (E) Residual hyperpigmentation of remitted lichen planus. (F) Remission of erythematous macules on chest.

and diet for LP therapy, reported 100% remission rates, although residual post-inflammatory hyperpigmentation and dryness were seen (3).

Homeopathy is a therapeutic system developed by the German physician, Samuel Hahnemann. It is based on the utilization of infinitesimal concentrations (extremely high dilutions) of substances to treat diseases and thus, is free of the side effects associated with conventional therapy. Its exact mechanism of action remains to be elucidated, but homeopathy enjoys increasing popularity with growth rates of 25% per year in India (4) and in the US, homeopathy was one of the most commonly used forms of CAM, used by 2.1% of the population (5).

Four cases of recalcitrant, generalized LP with and without mucosal involvement treated homeopathically are presented.

This study was approved by the Ethics Committee of Cabinet Medical Individual (Bucharest, Romania), and a written informed consent was provided by all the patients included in this study.

Case studies

Case 1. A 48-year-old female presented with a 7-month history of generalized LP. Topical corticosteroid treatment and removal of dental fillings did not ameliorate the condition. Examination revealed violaceous papules on upper and lower limbs, oral mucosal lesions and an irregular, erythematous, blanching, macular rash on the chest. She received the homeopathic medicine *Ignatia amara* at MK potency, weekly dosage and went into remission at 3 months. The patient relapsed (after presentation of the abstract of this work), following work-related stress and dental work, at 2.5 years after the last

visit. She presented with only oral lesions, which responded to *Ignatia amara* MK (Fig. 1A-F).

Case 2. A 65-year-old female presented with a 27-year history of generalized, LP, which was unresponsive to topical steroids. Examination showed generalized, violaceous papules, with no mucosal involvement. She received homeopathic *Aurum metallicum*, MK potency, weekly dosage, and went into remission. She relapsed at 8 months after onset of therapy, following a stressful incident, but remitted again with repetition of *Aurum metallicum* after 1 month of therapy. She remained in remission for 3 years until the death of her mother, which triggered a relapse for which she received *Aurum metallicum* again. This helped put her into remission once more (Fig. 2A-D).

Case 3. A 38-year-old male presented with a 21-year history of generalized LP. Medical history was significant for hepatitis B and asthma. Topical clobetasol had been tried with only limited success. Examination revealed generalized, violaceous papules, with oral and genital involvement. He received homeopathic *Lycopodium clavatum* at MK potency, weekly dosage, and remitted by 2 months. He remains in remission (Fig. 3A-D).

Case 4. A 41-year-old male presented with a 12-year history of itchy rash, which had responded partially to topical steroids and UVA therapy. Medical history was significant for reduced sense of smell. Examination revealed generalized, violaceous, hypertrophic papules, with dystrophic nails. He also had palmar and plantar hyperkeratosis. No mucosal lesions were observed. He received homeopathic *Carcinosinum* at MK

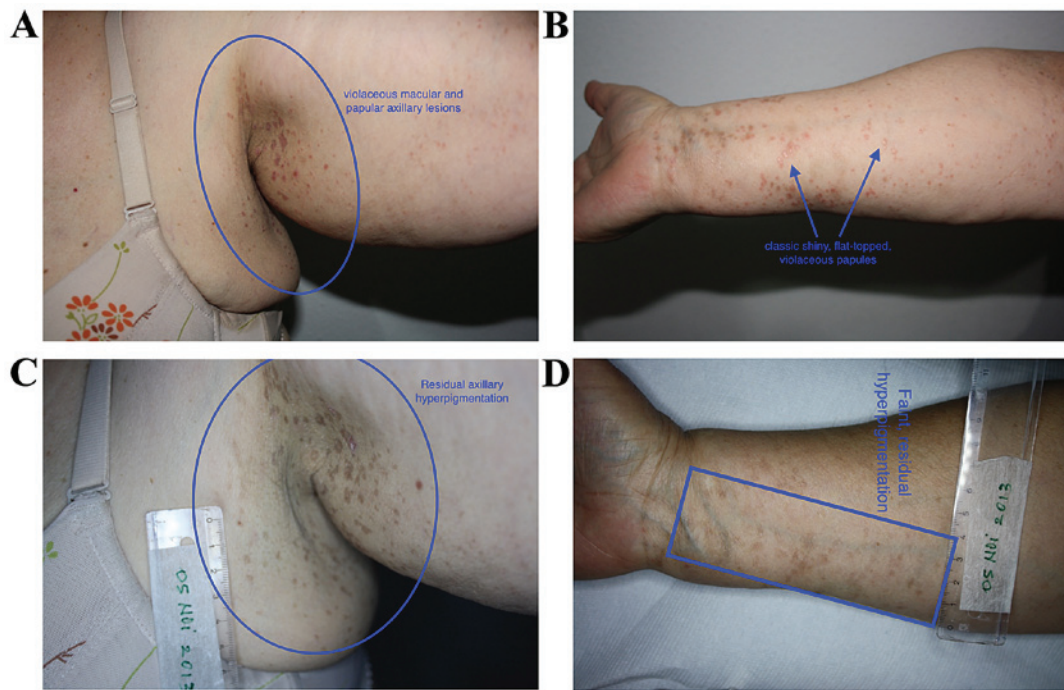

Figure 2. (A) Multiple, violaceous papules on left axilla. (B) Multiple shiny, flat-topped, violaceous papules on left forearm. (C) Healed lesions with hyperpigmented macules in left axilla. (D) Healed lesions with hyperpigmented macules on left forearm.

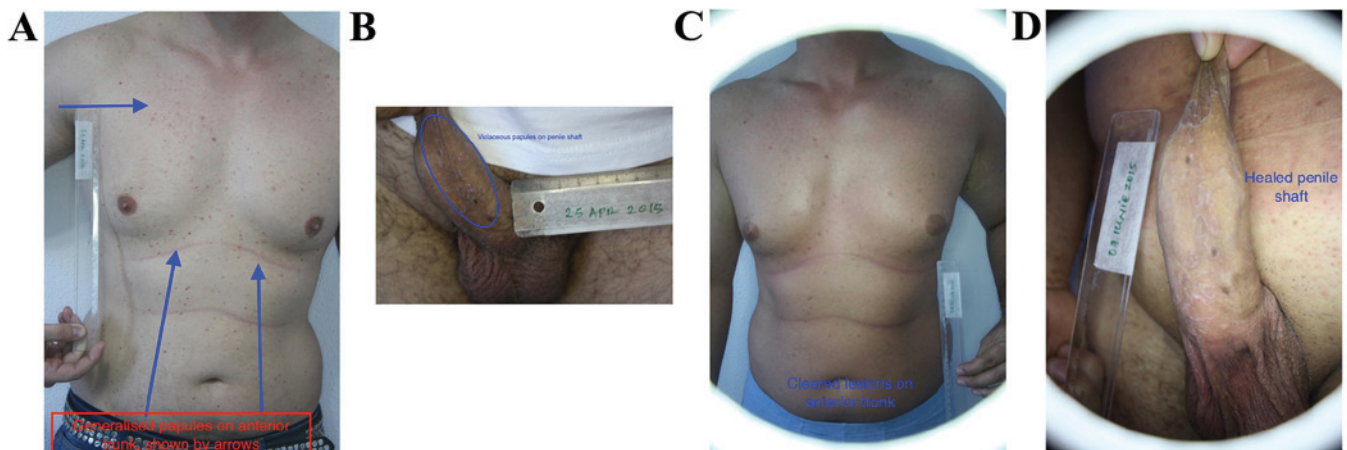

Figure 3. (A) Multiple, violaceous papules on anterior trunk. (B) Coalescent, violaceous papules on penile shaft. (C) Cleared lesions on the anterior trunk. (D) Healed penile lesions with residual scarring.

potency and remitted at 6 months, with improved sense of smell (Fig. 4A-D).

Discussion

LP is an idiopathic, autoimmune disorder primarily involving the cell-mediated immune system. It constituted 0.38 and 5% of dermatology patients (6,7) in India and Nigeria respectively, as well as 32-38/100,000 patients (8) in a UK review of GP practices.

Differential diagnosis of LP includes prurigo, eczema, psoriasis, drug eruption, oral leukoplakia, candida infection, Queyrat erythroplasia and genital lichen sclerosis (2,9,10). Distinguishing these conditions from LP is essential, as some of these conditions are not as benign as LP itself (11). In spite

of this, the diagnosis of LP is often straightforward as the violaceous lesions of LP tend to be characteristic and histopathology is reserved for difficult cases (9-11).

Histopathology of LP is characteristic, comprising a hyperkeratotic epidermis with irregular acanthosis and focal thickening of the granular layer. Colloid or civatte bodies, which are degenerative keratinocytes can be found in the lower epidermis. Other colloid bodies comprising IgM (occasionally IgG and IgA) with complement can also be seen. There are fibrin and fibrinogen deposits in the basement membrane zone. A band-like lymphocytic infiltrate (mostly helper T cells), Langhans cells and histiocytes can be seen.

Newer techniques, such as confocal microscopy, which is useful in other papulosquamous disorders, may also be of value in diagnosing LP (12).

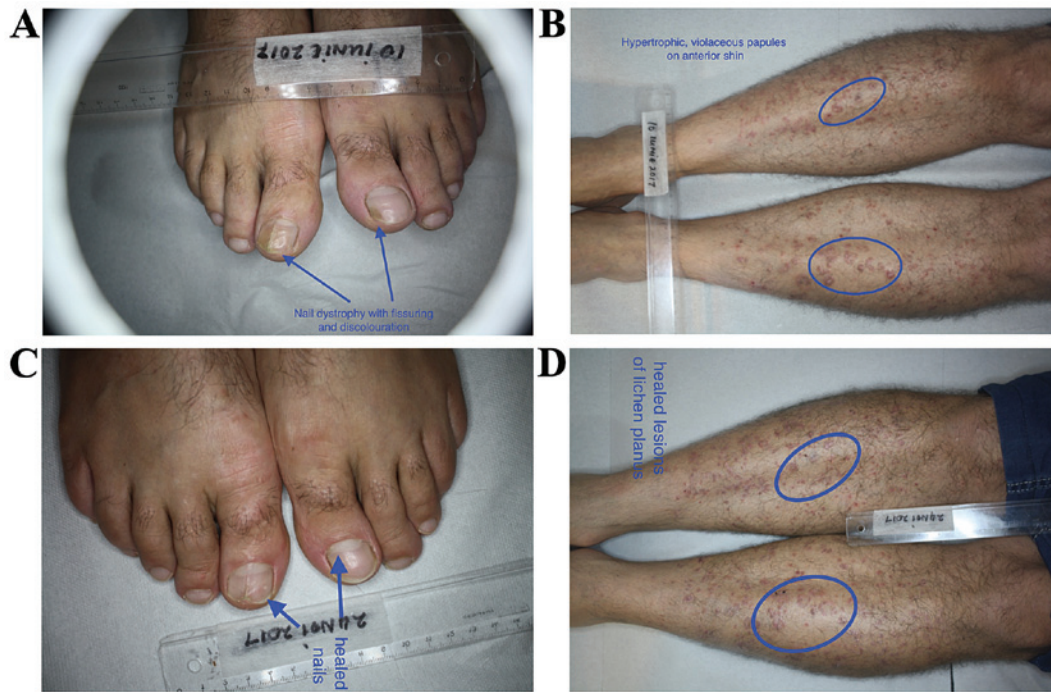

Figure 4. (A) Lichen planus nail dystrophy with discoloration and fissuring of toenails (midline ridge not part of lichen planus pathology). (B) Multiple, hypertrophic, violaceous papules on shins. (C) Remission of nail lesions (residual fissuring at tip of nail due to rate of nail growth in ridged area). (D) Residual lesions of healed lichen planus with some scarring.

Therapy of LP is aimed at controlling and suppressing the disorder, as curative treatment is not documented in the literature. This includes topical and oral steroids, topical and oral calcineurin inhibitors, PUVA, metronidazole, itraconazole, griseofulvin, hydroxychloroquine, dapsone and thalidomide (2,13). These options are fraught with side effects, some of which are potentially severe (13).

Complementary therapies have been tried for LP, including traditional Chinese medicine and herbs, such as Aloe vera (14). Some small studies have shown Aloe vera to be more effective than triamcinolide for oral LP (14).

Homeopathy is a complementary and alternative therapeutic method begun by the German physician Samuel Hahnemann. It utilizes infinitesimal quantities of medication to treat disease, thus, side effects such as allergies or potential teratogenicity are obviated.

A randomized controlled trial using the homeopathic medicine *Ignatia amara*, which is obtained by making a very high dilution of the plant, was carried out. The study group had 30 patients, with histopathologically confirmed erosive and/or atrophic LP. The follow-up period was 4 months. The patients were randomized to either placebo or *Ignatia* 30c. Mean lesion size and pain scores were significantly in favour of homeopathic treatment (15).

Homeopathic therapies are individualized, as homeopaths believe that personal traits produce individualized predispositions to disease. As a result, a homeopathic consultation is often like a psychological consultation, with the aim being to ascertain personality traits in the patient that can be matched by the profile of the homeopathic medicine. It is this match, rather than the physical pathology the patient presents with, that determines what homeopathic medicine may be used in each case. The homeopathic medicines used in these cases

were of vegetable origin (*Lycopodium* and *Ignatia*), chemical origin (*Aurum metallicum*) and human origin (*Carcinosinum*). The posology is determined by the intensity of the manifestation of the disease and whether it is acute or chronic.

Psychosomatic dermatology supports this mode of thinking and these psychosomatic skin disorders have been classified in such a way as to ease discomfort of dermatologists, via increased knowledge (16). This mode of thinking appears to mirror and support the theory of *locus minoris resistentiae* that has been posited in order to explain the occurrence of cutaneous disorders in various locations (17,18). Some of these disease locations have included unilateral occurrence of rosacea, nasal spinulosis, pityriasis folliculorum, unilateral blepharitis and endosymbiont proliferation (19-25). Various side effects such as skin atrophy, telangiectasia, acne, pustules, scaling, contact allergy, weight gain, sleep disturbances and localized proliferation of endosymbionts have been reported with conventional medications such as corticosteroids (26-33), but not with homeopathic therapies. Concerns regarding these side effects, including the carcinogenic potential of drugs used also for their anti-inflammatory properties have been raised and alternatives suggested (34-37).

Of note, nanomedicine has been associated with the mode of action of homeopathy and recent research suggests that homeopathic medicines may work by inducing the production of nanomolecules, which may then influence physiopathologic processes in the human body (38-40).

Although this case series is small ($n=4$), these cases were generalized, recalcitrant cases of LP, often with mucosal involvement. Dermatologists are aware that these are characteristically difficult to treat in daily clinical, dermatological practice. Thus, therapies that could potentially place the patient in remission would always be welcome. Homeopathy has

been found to be useful in lichen striatus, psoriasis, atopic dermatitis, acne, dermatitis herpetiformis, cutaneous T-cell lymphoma, amongst others (41-47). It is also a very cheap form of treatment, that is well tolerated by all categories of patients and can be used in pregnancy, for which there are many potential applications (48,49). Complementary and alternative medical therapies, including plant extracts have been used for the treatment of various diseases since ancient times, even during periods of economic downturn and their characteristics have been analysed in detail (50-60). Informed consent obliges us to fully disclose all positive and potential adverse effects of the therapies we propose to our patients. This ethical approach means that patients sometimes refuse to take the treatments offered to them for fear of adverse reactions as well as in resistance to the use of animals in biomedical research (61-63). This may cause them to turn to other therapeutic systems for help, even without consulting their primary physician thus, in order to properly educate our patients and bridge this gap, research into the usefulness of complementary therapies has been recommended (64,65).

Our results suggest that recalcitrant, long-standing, generalized LP, with mucosal involvement may respond to individualized homeopathy. Randomised controlled trials also support the potential role of homeopathy in the therapy of LP (11). Larger studies are needed to confirm these assertions and these may finally clarify homeopathy's place in LP therapy.

Acknowledgements

Not applicable.

Funding

No funding was received.

Availability of data and materials

The datasets used during the present study are available from the corresponding author upon reasonable request.

Authors' contributions

LCN examined the test subjects and evaluated the *in vivo* effects. MM performed the acquisition analysis and interpretation of the data. ALT contributed to the writing of the manuscript, as well as all revisions for intellectual content and scientific quality. All authors contributed to the conception and design of the study, as well as revising it. All authors read and approved the final manuscript to be published and agreed to be accountable for all aspects of the work in ensuring that questions related to the accuracy or integrity of any part of the work are appropriately investigated and resolved.

Ethics approval and consent to participate

This study was approved by the Ethics Committee of Cabinet Medical Individual (Bucharest, Romania), and a written informed consent was provided by all the patients included in this study.

Patient consent for publication

A written informed consent for the publication of the images was provided by all the participants.

Competing interests

The authors declare that they have no competing interests.

References

1. Gorouhi F, Davari P and Fazel N: Cutaneous and mucosal lichen planus: a comprehensive review of clinical subtypes, risk factors, diagnosis, and prognosis. *ScientificWorldJournal* 2014: 742826, 2014.
2. Usatine RP and Tinitigan M: Diagnosis and treatment of lichen planus. *Am Fam Physician* 84: 53-60, 2011.
3. Narahari SR, Prasanna KS and Sushma KV: Evidence-based integrative dermatology. *Indian J Dermatol* 58: 127-131, 2013.
4. Prasad R: Homoeopathy booming in India. *Lancet* 370: 1679-1680, 2007.
5. Dossett ML, Davis RB, Kaptchuk TJ and Yeh GY: Homeopathy use by US adults: Results of a National Survey. *Am J Public Health* 106: 743-745, 2016.
6. Alabi GO and Akinsanya JB: Lichen planus in tropical Africa. *Trop Geogr Med* 33: 143-147, 1981.
7. Bhattacharya M, Kaur I and Kumar B: Lichen planus: A clinical and epidemiological study. *J Dermatol* 27: 576-582, 2000.
8. Pannell RS, Fleming DM and Cross KW: The incidence of molluscum contagiosum, scabies and lichen planus. *Epidemiol Infect* 133: 985-991, 2005.
9. Brănișteanu DE, Pintilie A, Dimitriu A, Cerbu A, Ciobanu D, Oanță A and Tatu AL: Clinical, laboratory and therapeutic profile of lichen planus. *Rev Med Chir Soc Med Nat Iasi* 121: 25-32, 2017.
10. Brănișteanu DE, Pintilie A, Andreș LE, Dimitriu A, Oanță A, Stoleriu G and Brănișteanu DC: Ethioptogenic hypotheses in lichen planus. *Rev Med Chir Soc Med Nat Iasi* 120: 760-767, 2016.
11. Brănișteanu DE, Brănișteanu DC, Stoleriu G, Ferariu D, Voicu CM, Stoica LE, Căruntu C, Boda D, Filip-Ciobotaru FM, Dimitriu A, *et al*: Histopathological and clinical traps in lichen sclerosus: A case report. *Rom J Morphol Embryol* 57 (Suppl): 817-823, 2016.
12. Batani A, Brănișteanu DE, Ilie MA, Boda D, Ianosi S, Ianosi G and Caruntu C: Assessment of dermal papillary and micro-vascular parameters in psoriasis vulgaris using *in vivo* reflectance confocal microscopy. *Exp Ther Med* 15: 1241-1246, 2018.
13. Manousaridis I, Manousaridis K, Peitsch WK and Schneider SW: Individualizing treatment and choice of medication in lichen planus: A step by step approach. *J Dtsch Dermatol Ges* 11: 981-991, 2013.
14. Reddy RL, Reddy RS, Ramesh T, Singh TR, Swapna LA and Laxmi NV: Randomized trial of aloe vera gel vs triamcinolone acetonide ointment in the treatment of oral lichen planus. *Quintessence Int* 43: 793-800, 2012.
15. Mousavi F, Sherafati S and Mojaver YN: Ignatia in the treatment of oral lichen planus. *Homeopathy* 98: 40-44, 2009.
16. Nwabudike LC: Knowledge removes discomfort. *JAMA Dermatol* 154: 738-739, 2018.
17. Happle R and Kluger N: Answer to Tatu AL, Nwabudike LC: Koebner's sheep in Wolf's clothing - does the isotopic response exist as a distinct phenomenon? *J Eur Acad Dermatol Venereol* 32: e336-337, 2018.
18. Nwabudike LC and Tatu AL: Reply to Gambichler T *et al*: Altered epigenetic pathways and cell cycle dysregulation in healthy appearing skin of patients with koebnerized squamous cell carcinomas following skin surgery. *J Eur Acad Dermatol Venereol* 33: e3-e4, 2019.
19. Tatu AL, Ionescu MA and Cristea VC: Demodex folliculorum associated *Bacillus pumilus* in lesional areas in rosacea. *Indian J Dermatol Venereol Leprol* 83: 610-611, 2017.
20. Tatu AL, Clatici VG and Nwabudike LC: Rosacea-like demodicosis (but not primary demodicosis) and papulopustular rosacea may be two phenotypes of the same disease - a microbioma, therapeutic and diagnostic tools perspective. *J Eur Acad Dermatol Venereol* 33: e46-e47, 2019.
21. Tatu AL: Nasal Spinulosis. *J Cutan Med Surg* 21: 339, 2017.

22. Tatu AL and Cristea VC: Pityriasis folliculorum of the back thoracic area: Pityrosporum, keratin plugs, or demodex involved? *J Cutan Med Surg* 21: 441, 2017.
23. Tatu AL and Cristea VC: Unilateral blepharitis with fine follicular scaling. *J Cutan Med Surg* 21: 442, 2017.
24. Tatu AL and Nwabudike LC: Reply to: Kubiak K. *et al*: Endosymbiosis and its significance in dermatology. *J Eur Acad Dermatol Venereol* 32: e346-e347, 2018.
25. Tatu AL, Clatici V and Cristea V: Isolation of *Bacillus simplex* strain from *Demodex folliculorum* and observations about *Demodicosis spinulosa*. *Clin Exp Dermatol* 41: 818-820, 2016.
26. Tatu AL: Topical steroid induced facial rosaceiform dermatitis. *Acta Endocrinol (Buch)* 12: 232-233, 2016.
27. Tatu AL and Clatici VG: Some correlations between the clinical and dermoscopic features of steroid induced facial dermatitis. *J Am Acad Dermatol* 72 (Suppl): AB91, 2015.
28. Tatu AL, Ionescu MA, Clatici VG and Cristea VC: *Bacillus cereus* strain isolated from *Demodex folliculorum* in patients with topical steroid-induced rosaceiform facial dermatitis. *An Bras Dermatol* 91: 676-678, 2016.
29. Tatu AL, Ionescu MA and Nwabudike LC: Contact allergy to topical mometasone furoate confirmed by rechallenge and patch test. *Am J Ther* 25: e497-e498, 2018.
30. Tatu AL and Nwabudike LC: The treatment options of male genital Lichen sclerosus et atrophicus: Treatments of genital Lichen sclerosus. In: Proceedings of the 14th National Congress of Urogynecology and the National Conference of the Romanian Association for the Study of Pain. Eforie, Romania, pp262-264, 2017.
31. Tatu AL and Nwabudike LC: Male genital lichen sclerosus - a permanent therapeutic challenge. *J Am Acad Dermatol* 79 (Suppl 1): AB185, 2018.
32. Tatu AL and Nwabudike LC: Bullous reactions associated with COX-2 inhibitors. *Am J Ther* 24: e477-e480, 2017.
33. Gheorghe I, Tatu AL, Lupu I, Thamer O, Cotar AI, Pircalabioru GG, Popa M, Cristea VC, Lazar V and Chifiriuc MC: Molecular characterization of virulence and resistance features in *Staphylococcus aureus* clinical strains isolated from cutaneous lesions in patients with drug adverse reactions. *Rom Biotechnol Lett* 22: 12321-12327, 2017.
34. Tatu AL and Nwabudike LC: Metoprolol-associated onset of psoriatic arthropathy. *Am J Ther* 24: e370-e371, 2017.
35. Nwabudike LC and Tatu AL: Response to - chronic exposure to tetracyclines and subsequent diagnosis for non-melanoma skin cancer in a large Mid-Western US population. *J Eur Acad Dermatol Venereol* 32: e159, 2018.
36. Tatu AL, Ciobotaru OR, Miulescu M, Buzia OD, Elisei AM, Mardare N, Diaconu C, Robu S and Nwabudike LC: Hydrochlorothiazide: Chemical structure, therapeutic, phototoxic and carcinogenetic effects in dermatology. *Revista de Chimie* 69: 2110-2114, 2018.
37. Nwabudike LC, Elisei AM, Buzia OD, Miulescu M and Tatu AL: Statins. A review on structural perspectives, adverse reactions and relations with non-melanoma skin cancer. *Revista de Chimie* 69: 2557-2562, 2018.
38. Montagnier L, Aissa J, Ferris S, Montagnier JL and Lavallée C: Electromagnetic signals are produced by aqueous nanostructures derived from bacterial DNA sequences. *Interdiscip Sci* 1: 81-90, 2009.
39. Ion R and Boda D: Porphyrin-based supramolecular nanotubes generated by aggregation processes. *Revista de Chimie* 59: 205-207, 2008.
40. Chikramane PS, Suresh AK, Bellare JR and Kane SG: Extreme homeopathic dilutions retain starting materials: A nanoparticulate perspective. *Homeopathy* 99: 231-242, 2010.
41. Signore RJ: Treatment of lichen striatus with homeopathic calcium carbonate. *J Amer Ost College of Derm* 21: 43, 2011.
42. Nwabudike LC: Palmar and plantar psoriasis and homeopathy Case reports. *Our Dermatol Online* 8: 66-69, 2017.
43. Witt CM, Lütke R and Willich SN: Homeopathic treatment of patients with psoriasis - a prospective observational study with 2 years follow-up. *J Eur Acad Dermatol Venereol* 23: 538-543, 2009.
44. Nwabudike LC: Atopic dermatitis and homeopathy. *Our Dermatol Online* 3: 217-220, 2012.
45. Nwabudike LC: Case reports of acne and homeopathy. *Complement Med Res* 25: 52-55, 2018.
46. Nwabudike LC: Homeopathy in the treatment of dermatitis herpetiformis - a case presentation. *Homeopathic Links* 28: 44-46, 2015.
47. Nwabudike LC: Cutaneous T-cell lymphoma (Mycosis fungoides) treated by homeopathy: A 3-case report. *J Am Acad Dermatol* 76: AB92, 2017.
48. Tatu AL: The skin and nevi pigmentation during pregnancy. *J Am Acad Dermatol* 66 (Suppl 1): AB 148, 2012.
49. Tatu AL: Melasma and pregnancy. *Australas J Dermatol* 53 (Suppl 2): 37, 2011.
50. Tatu AL: Dermoscopic structural changes of nevi during pregnancy related to location. *J Am Acad Dermatol* 64 (Suppl 1): AB75, 2011.
51. Tatu AL: Skin tags and pregnancy. *Australas J Dermatol* 51 (Suppl 1): A48-A50, 2010.
52. Buzia OD, Fasie V, Mardare N, Diaconu C, Gurau G and Tatu AL: Formulation, preparation, physico-chemical analysis, microbiological peculiarities and therapeutic challenges of extractive solution of Kombucha. *Revista de Chimie* 69: 720-724, 2018.
53. Zălaru C, Crișan C, Călinescu I, Moldovan Z, Țărcomnicu I, Litescu S, Tatia R, Moldovan L, Boda D and Iovu M: Polyphenols in *Coreopsis tinctoria* Nutt. fruits and the plant extracts antioxidant capacity evaluation. *Open Chem* 12: 858-867, 2014.
54. Mihăilă B, Dinică RM, Tatu AL and Buzia OD: New insights in vitiligo treatments using bioactive compounds from *Piper nigrum*. *Exp Ther Med* 15: 1241-1246, 2018.
55. Buzia OD, Mardare N, Florea A, Diaconu C, Dinica RM and Tatu AL: Formulation and preparation of pharmaceuticals with anti-rheumatic effect using the active principles of capsicum annuum and piper nigrum. *Revista de Chimie* 69: 2854-2857, 2018.
56. Tatu AL and Ionescu MA: Multiple autoimmune syndrome type III - thyroiditis, vitiligo and alopecia areata. *Acta Endocrinol (Buch)* 13: 124-125, 2017.
57. Nwabudike LC and Tatu AL: Magistral prescription with silver nitrate and Peru balsam in difficult to heal diabetic foot ulcers. *Am J Ther* 25: e679-e680, 2018.
58. Ionescu C, Țărcomnicu I, Ionescu MA, Nicolescu TO, Boda D and Nicolescu F: Identification and characterization of the methanolic extract of hellebrigenin 3-acetate from helleborirrhizomes. Mass spectrometry. *Revista de Chimie* 1: 972-975, 2014.
59. Boda D and Ion R-M: Synthesis, spectral and photodynamic properties of lithium phthalocyanine. *Revista de Chimie* 65: 1271-1274, 2014.
60. Rațiu MP, Purcărea I, Popa F, Purcărea VL, Purcărea TV, Lupuleasa D and Boda D: Escaping the economic turn down through performing employees, creative leaders and growth driver capabilities in the Romanian pharmaceutical industry. *Farmacia* 59: 119-130, 2011.
61. Robu S, Chesaru BI, Diaconu C, Dumitriu BO, Tutunaru D, Stanescu U and Lisa EL: Lavandulahybrida: Microscopic characterization and the evaluation of the essential oil. *Farmacia* 64: 914-917, 2016.
62. Rogozea LM, Diaconescu DE, Dinu EA, Badea O, Popa D, Andreescu O and Leășu FG: Bioethical dilemmas in using animal in medical research. Challenges and opportunities. *Rom J Morphol Embryol* 56: 1227-1231, 2015.
63. Purcaru D, Preda A, Popa D, Moga MA and Rogozea L: Informed consent: How much awareness is there? *PLoS One* 9: e110139, 2014.
64. Jou J and Johnson PJ: Nondisclosure of complementary and alternative medicine use to primary care physicians: Findings from the 2012 national health interview survey. *JAMA Intern Med* 176: 545-546, 2016.
65. Nwabudike LC: Pustular eruption (iododerma?) in a patient with cancer treated with complementary and alternative medicine. *JAMA Dermatol* 154: 495-496, 2018.



This work is licensed under a Creative Commons Attribution-NonCommercial-NoDerivatives 4.0 International (CC BY-NC-ND 4.0) License.