

# High incidence of high-risk HPV in benign and malignant lesions of the larynx

ANAËLLE DURAY<sup>1</sup>, GÉRALDINE DESCAMPS<sup>1</sup>, MOHAMMAD ARAFA<sup>2</sup>, CHRISTINE DECAESTECKER<sup>3</sup>, MYRIAM REMMELINK<sup>4</sup>, NICOLAS SIRTAINÉ<sup>5</sup>, PERLE ERNOUX-NEUFCEUR<sup>1</sup>, EUGÈNE MUTIJIMA<sup>2</sup>, JOAN SOMJA<sup>2</sup>, CHRISTOPHE E. DEPUYDT<sup>7</sup>, PHILIPPE DELVENNE<sup>2</sup> and SVEN SAUSSEZ<sup>1,6</sup>

<sup>1</sup>Laboratory of Anatomy, Faculty of Medicine and Pharmacy, University of Mons, Mons;

<sup>2</sup>Department of Pathology, CHU Sart-Tilman, University of Liège, Liège; <sup>3</sup>Laboratory of Toxicology,

Institute of Pharmacy, <sup>4</sup>Department of Pathology, Hôpital Erasme, <sup>5</sup>Department of Pathology,

Faculty of Medicine, Institut Bordet, <sup>6</sup>Department of Oto-Rhino-Laryngology, CHU Saint-Pierre,

Université Libre de Bruxelles, Brussels; <sup>7</sup>Laboratory for Clinical Pathology and

Molecular Biology (Labo Lokeren, campus Riatol), Antwerp, Belgium

Received December 1, 2010; Accepted January 14, 2011

DOI: 10.3892/ijo.2011.1031

**Abstract.** The aim of this study was to determine the prevalence of human papillomavirus (HPV) in patients with laryngeal benign lesions (LBLs) and laryngeal squamous cell carcinomas (LSCCs) using a sensitive E6/E7 type-specific PCR. Paraffin-embedded samples from LBL (n=39) and LSCC patients (n=67) were evaluated for the presence of HPV DNA by GP5+/GP6+ consensus PCR and E6/E7 type-specific PCR for HPV types 6, 11, 16, 18, 31, 33, 35, 39, 45, 51, 52, 53, 56, 58, 59, 66 and 68. In LSCCs, immunohistochemical staining of p16, p53 and EGFR was also assessed. The E6/E7 type-specific PCR showed that 44 out of 59 LSCC patients (i.e., 75%) had high-risk (hr) HPV types and that 27 out of 35 LBL patients (i.e., 77%) had hrHPV types. HPV-16 viral load was significantly higher in LSCC than in LBL patients ( $p < 10^{-6}$ ). The presence of hrHPV DNA did not correlate with the proportion of disease-free patients. Comparable levels of p16, p53 and EGFR expression were observed in the hrHPV+ tumor group (100% p16+, 56% p53+ and 97% EGFR+) and in the HPV- or low-risk (lr) HPV+ tumor group (92% p16+, 66% p53+ and 100% EGFR+). A very high prevalence of oncogenic HPV-16 was found in a series of benign and malignant laryngeal lesions. LSCC appears to be characterized by an active hrHPV infection. In LSCCs, the hrHPV+ subgroup had a similar prognosis (in terms of risk of recurrence) as the HPV- subgroup.

## Introduction

Head and neck squamous cell carcinomas (HNSCCs) are characterized by varying rates of incidence and mortality around the world, such as higher rates in Southeast Asia and Eastern Europe (1). Besides being associated with well-established risk factors, such as smoking and alcohol use, the development of laryngeal carcinoma (LSCC) has also been reported to be associated with some human papillomaviruses (HPVs) (2). Nearly 30 years ago, Gissman and colleagues detected the DNA sequences of HPV-6 and -11 in genital and laryngeal papillomas (3). Laryngeal papillomatosis is the most prevalent benign tumor of the larynx in children, and mother-to-child transmission is probably involved in juvenile-onset papillomatosis (2). Several of the 120 HPV genotypes have been detected in LSCCs, and the prevalence of HPV has been estimated to range between 3-85% (2,4-10). Although the most important clinical manifestation of laryngeal HPV infection is laryngeal papillomatosis (HPV incidence: 83-100%), HPV DNA is also detected in normal mucosa (incidence: 20%) and in LSCCs (2). Indeed, Nunez *et al* (11) showed that post-mortem specimens of macroscopically normal laryngeal mucosa and hypopharyngeal mucosa were HPV+ in 25 and 18% of cases, respectively.

In laryngeal papilloma lesions, HPV-6 and HPV-11 are the most commonly encountered types, whereas HPV-16 is the most frequently detected type in laryngeal carcinomas. Recently, Mammas and co-authors showed that other HPVs such as HPV-13, 39, 40 and 56 were detected in recurrent respiratory papillomatosis (12). The course of adult-onset laryngeal papillomatosis remains unpredictable, but several studies have reported that HPV DNA is detectable both in biopsy specimens from uninvolved sites and from patients in remission (13). Malignant transformation of laryngeal papillomas is a rare event that occurs in only 3-7% of patients. Smoking and low-risk (lr) or high-risk (hr) HPV infections have been proposed to be cofactors in the conversion of laryngeal papillomas into carcinomas (14).

---

**Correspondence to:** Dr S. Saussez, Laboratory of Anatomy, Faculty of Medicine and Pharmacy, University of Mons, Pentagone 2A-Avenue du Champ de Mars 6, B-7000 Mons, Belgium  
E-mail: sven.saussez@umons.ac.be

**Key words:** human papillomavirus, PCR, typing, larynx, benign, carcinoma

Studies on the mucosal oncogenic types of HPV have demonstrated that the products of two early genes, the E6 and E7 oncoproteins, play crucial roles in malignant transformation (15). The E6 oncoprotein promotes the degradation of p53 via the ubiquitin pathway (16). The E7 oncoprotein has a strong affinity for pRb and promotes its degradation (5,17,18). The E5 oncoprotein has been suggested to play a role in the early stimulation of growth of HPV-infected cells via an interaction with EGFR (17,19).

The aim of this study was to assess the presence of HPV DNA (by GP5+/GP6+ consensus PCR and subsequent genotyping using E6/E7 type-specific PCR for 18 HPV types) in a series of 39 laryngeal benign lesions (LBLs) and 67 laryngeal squamous cell carcinomas (LSCCs) (stages I, II and IV) that were characterized during a long-term follow-up. Moreover, we examined the expression patterns of p16, p53 and EGFR and their correlation with the presence of HPV DNA to predict the survival of LSCC patients.

## Materials and methods

**Histopathological and clinical data.** Formalin-fixed, paraffin-embedded laryngeal squamous cell carcinoma (LSCC) specimens were obtained from 67 patients who underwent radical curative surgery between January 2001 and December 2007 at the Saint-Pieter Hospital (Brussels, Belgium). For each surgical specimen, we selected the paraffin block that presented the highest proportion of carcinoma and avoided the necrotic area frequently observed in the central part of the tumor. Clinical staging was performed according to the TNM classification system (20), and the data describing the tumors of the 67 LSCC patients are detailed in Table I. The diagnoses were based on the histological criteria previously described by Hyams *et al* (21). All laryngeal SCCs included in this study were primary tumors, and the patients did not have any distant metastases or recurrences. This retrospective study was approved by the local Institutional Review Board. All of the LSCC specimens used in this study came from patients who did not undergo chemotherapy and/or radiotherapy before surgery. Our clinical series of laryngeal SCC specimens represented a clinically and histopathologically homogeneous sample. The series of 39 LBLs was composed of 20 vocal nodules, 6 papillomas and 13 chronic laryngitis; the 39 LBLs are described in Table II.

**DNA extraction.** The formalin-fixed, paraffin-embedded tissue samples (n=106) were sectioned (10x5  $\mu$ m), deparaffinized, digested with proteinase K and incubated overnight at 56°C. DNA was purified using the QIAamp DNA Mini Kit (Qiagen, Benelux, Belgium) according to the manufacturer's recommended protocol.

**Detection of HPV by polymerase chain reaction (PCR) amplification.** HPV detection was performed by PCR using the GP5+/GP6+ primers (synthesized by Eurogentec, Liege, Belgium). The GP5+/GP6+ primers amplify a conserved sequence located within the L1 region of the HPV genome. The PCR amplification of the HPV-L1 DNA was performed in a 25- $\mu$ l reaction that consisted of 2  $\mu$ l of extracted DNA, 2.5  $\mu$ l 1X PCR buffer, 0.025 U Taq DNA polymerase (Roche, Mannheim,

Germany), 200  $\mu$ M dNTPs and 0.5 pmol of each primer. The cycling conditions for PCR were as follows: denaturation was performed at 94°C for 1 min, annealing was performed at 55°C for 90 sec, and extension was performed at 72°C for 2 min for a total of 45 amplification cycles. The first cycle was preceded by a 7-min denaturation step at 94°C, and the last cycle was followed by an additional 10-min extension step at 72°C. Aliquots (10  $\mu$ l) of each PCR product were electrophoresed on a 1.8% agarose gel and stained with ethidium bromide to visualize the amplified HPV-L1 DNA fragments.

**Real-time quantitative PCR amplification of HPV type-specific DNA.** All DNA extracts were tested for the presence of 18 different HPV genotypes using TaqMan-based real-time quantitative PCR that targeted type-specific sequences of the following viral genes: type 6 E6, type 11 E6, type 16 E7, type 18 E7, type 31 E6, type 33 E6, type 35 E6, type 39 E7, type 45 E7, type 51 E6, type 52 E7, type 53 E6, type 56 E7, type 58 E6, type 59 E7, type 66 E6, type 67 L1 and type 68 E7 (22). For the different real-time quantitative PCR assays, the analytical sensitivity ranged from 1-100 copies and was calculated using standard curves generated with plasmids containing the entire genome of the different HPV types (21). Real-time quantitative PCR of  $\beta$ -globin was performed for each sample to verify the quality of DNA and to measure the amount of input DNA (23,24). The following HPV types were considered to be high risk (hr): 16, 18, 31, 33, 35, 39, 45, 51, 52, 53, 56, 58, 59 and 66.

**Immunohistochemistry.** All tumor samples were fixed in 4% buffered formaldehyde for 24 h, dehydrated and embedded in paraffin. Immunohistochemistry was performed on 5- $\mu$ m thick sections mounted on silane-coated glass slides (25). Before starting the immunohistochemistry protocol, deparaffinized tissue sections were placed in a 0.01 M citrate buffer (pH 6.0) and briefly pre-treated in a 900-W microwave for 2x5 min. The sections were then incubated in a solution of 0.06% hydrogen peroxide for 5 min to block endogenous peroxidase activity, rinsed in phosphate-buffered saline (PBS; 0.04 M Na<sub>2</sub>HPO<sub>4</sub>, 0.01 M KH<sub>2</sub>PO<sub>4</sub> and 0.12 M NaCl, pH 7.4) and successively exposed to solutions containing avidin (0.1 mg/ml in PBS) and biotin (0.1 mg/ml in PBS) for 5 min each to prevent false-positive staining reactions from the presence of endogenous biotin. After thorough washing with PBS, the sections were incubated for 15 min in a solution of 0.5% casein in PBS and sequentially exposed to the following solutions at room temperature: i) the specific primary antibody, ii) the corresponding biotinylated secondary antibody (polyclonal goat anti-rabbit IgG) and iii) the avidin-biotin-peroxidase complex (ABC) kit. The samples were subjected to thorough washing between incubation steps to remove unbound proteins. The antigen-dependent presence of the peroxidase complex in the sections was visualized by incubation with the chromogenic substrates diaminobenzidine and H<sub>2</sub>O<sub>2</sub>. After rinsing, the sections were counterstained with luxol fast blue and mounted in synthetic medium. To exclude antigen-independent staining, the incubation steps with primary/secondary antibodies were omitted from the protocol in control samples. In all instances, these controls were negative. The biotinylated secondary antibodies and ABC kit were obtained from DakoCytomation

Table I. Clinical data.

Variable	Low-stage LSCCs Stages I & II 46 cases	High-stage LSCCs Stage IV 21 cases
Age (years)		
Range	36-88	43-78
Average	57	57
Sex (cases)		
Male	44	21
Female	2	-
Site (cases)		
Supraglottic area	5	10
Glottic area	34	1
Supraglottic and glottic areas	7	7
Subglottic and glottic areas	-	3
Histological grade (cases)		
Well differentiated	38	12
Moderately differentiated	7	9
Poorly differentiated	1	-
TNM stage (cases)		
T1N0M0	34	-
T2N0M0	12	-
T4N0M0	-	10
T4N1M0	-	5
T4N2M0	-	6
Tumor treatment (cases)		
CO <sub>2</sub> laser cordectomy	9	-
Frontolateral laryngectomy	2	-
Vertical partial laryngectomy	3	-
Supracricoid partial laryngectomy	29	3
Supraglottic laryngectomy	3	-
Total laryngectomy	-	18
Treatment of the neck (cases)		
Functional neck dissection	23	24
Radical neck dissection	-	2
Histology (cases)		
Positive margins	3	-
Larynx cartilage invasion	-	11
Positive node/capsular effraction	3/-	13/5
Recurrence (cases)		
Local recurrence	3	
Nodal recurrence	3	
Distant recurrence	-	6
Follow-up		
Range (months)	2-130	5-74
Average (months)	43	30

Table II. Clinical data.

Clinical data of patients with laryngeal benign lesions	
Diagnosis	
Vocal nodule	20 cases
Chronic laryngitis	13 cases
Papilloma	6 cases
Age (years)	
Range	7-83
Average	55
Sex (cases)	
Male	23
Female	16

(Glostrup, Denmark). The p16, p53 and EGFR antibodies were purchased, respectively, from Abcam (Cambridge, UK), DakoCytomation and Invitrogen (Camarillo, CA, USA). Assessments of p16, p53 and EGFR immunoreactivities were performed by two independent investigators who were blind to the clinical details of the patients. Tumors were classified in a binary manner as either p16, p53 and EGFR-positive (strong, diffuse staining) or p16, p53 and EGFR-negative (weak or absent staining; i.e., the labeling index (LI) corresponding to the percentage of immunopositive cells was  $\leq 5\%$ ).

**Data analysis.** Categorical data from the independent groups were compared using the  $\chi^2$  test or Fisher's exact test, as deemed appropriate. Survival was measured in months from the date of diagnosis until death or until the date at which the patient was last known to be alive. The standard survival time analyses were performed using Kaplan-Meier curves and Gehan's generalized Wilcoxon's and log-rank tests. The statistical analyses were performed using the Statistica software package (Statsoft, Tulsa, OK, USA).

## Results

**HPV status in benign laryngeal lesions.** Four out of 39 specimens had insufficient tissue quantities for DNA extraction after pathological evaluation and were therefore excluded from further analyses (Fig. 1). In the 35 remaining specimens,  $\beta$ -globin was positively amplified. In our series of 35 benign laryngeal lesion samples, we identified 27 lesions (77%) that were positive for hrHPVs. All of these specimens were positive for HPV-16. Moreover, multiple HPV types were detected in four lesions (i.e., one case was also positive for HPV-51 and three cases were infected with hrHPV types 6 or 11). In the hrHPV-negative subgroup (n=8), two specimens tested positive for HPV using the GP5+/GP6+ consensus primers and were considered to be infected with hrHPV types (Fig. 1). Only six benign lesions were negative in both GP5+/GP6+ and type-specific HPV PCR analyses (17%). Among the 27 hrHPV+ lesions, 12 were both positive for GP5+/GP6+ and type-specific HPV (hrHPV+ group), whereas 15 were negative for GP5+/GP6+

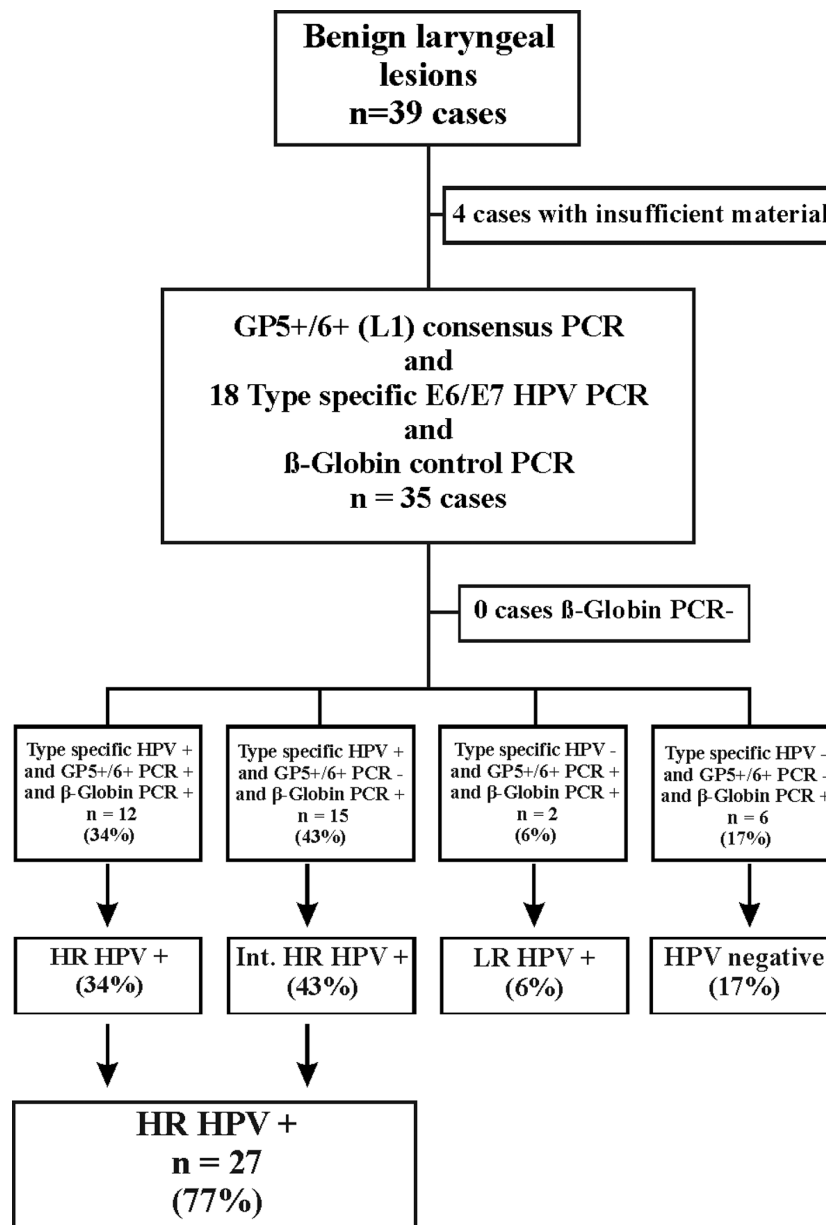

Figure 1. Flow diagram of the HPV PCR results from formalin-fixed, paraffin-embedded benign laryngeal lesion specimens included in this study. Archived tissue blocks were obtained from 39 patients with benign laryngeal lesions. These biopsies were collected from June 2001 to May 2009. Four samples could not be analyzed due to insufficient material, and  $\beta$ -globin could be amplified from all other samples. Therefore, 35 cases were analyzed by type-specific real-time PCR and GP5+/GP6+ consensus PCR. Among these patients, 77% tested positive for infection with one (type 16) or several types of hrHPV, 6% were positive for lrHPV and 17% were HPV-. Among the 27 patients with hrHPV+ tumors, 12 tumors were both GP5+/GP6+-positive and type-specific HPV-positive (hr-HPV+ group); however, 15 tumors were GP5+/GP6+-negative and type-specific HPV-positive, which corresponds to the integrated HPV+ group (int. hrHPV+).

and positive for type-specific HPV, which corresponds to the integrated HPV+ group (int. hrHPV+) (Fig. 1).

**HPV status in laryngeal squamous cell carcinoma specimens.** Six cases out of the 67 LSCC specimens had insufficient tissue quantities available for DNA extraction after pathological evaluation and therefore were excluded from further analyses (Fig. 2). Out of the remaining 61 cases, two other cases were also excluded because  $\beta$ -globin was not amplified from these samples. Ultimately, 59 specimens were tested with both quantitative real-time PCR with primers for 18 different HPV types and the GP5+/GP6+ primers (Fig. 2). From this clinical series of 59 LSCC tumor specimens, we identified 44 patients

(75%) with tumors that were positive for the following hrHPV types: HPV-16 (37 cases), -18 (10 cases), -33 (3 cases), -35 (1 case), -39 (1 case), -51 (5 cases) and -66 (3 cases). In 13 specimens, multiple hrHPVs were detected. In the hrHPV-negative subgroup (n=15), three tumors were positive for the GP5+/GP6+ consensus PCR and were considered to be infected with lrHPV (Fig. 2). Only 12 tumors were negative in both the GP5+/GP6+ and type-specific HPV PCR analyses (20%). Among the 44 hrHPV+ tumors, 23 were both GP5+/GP6+-positive and type-specific HPV-positive (hr-HPV+ group); however, 21 tumors were GP5+/GP6+-negative and type-specific HPV-positive, which corresponds to the integrated HPV+ group (int. hrHPV+) (Fig. 2). There were no significant differences between the

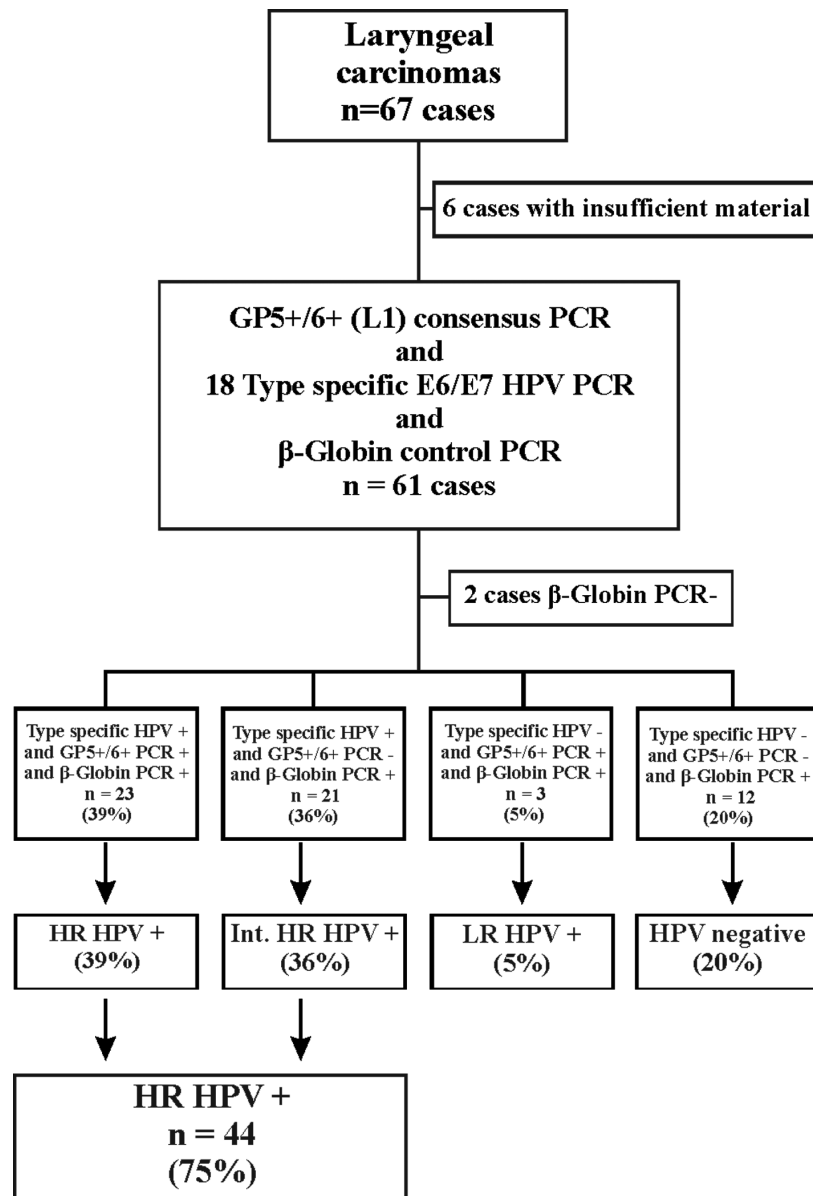

Figure 2. Flow diagram of the HPV PCR results from formalin-fixed, paraffin-embedded laryngeal carcinoma specimens included in this study. Archived tissue blocks were obtained from 67 patients who underwent curative surgery for laryngeal carcinoma between 2000 and 2007. Six samples could not be analyzed due to insufficient material, and for two other samples,  $\beta$ -globin could not be amplified. Therefore, 61 cases were analyzed by type-specific real-time PCR and GP5+/GP6+ consensus PCR. Among these patients, 75% tested positive for infection with one or several types of hrHPV, 5% were positive for lrHPV and 20% were HPV-. Among the 44 patients with hrHPV+ tumors, 23 tumors were both GP5+/GP6+-positive and type-specific HPV-positive (hr-HPV+ group); however, 21 tumors were GP5+/GP6+-negative and type-specific HPV-positive, which corresponds to the integrated HPV+ group (int. hrHPV+).

HPV+ and HPV- subgroups regarding tobacco use, age, stage and differentiation.

*Prognostic value of the presence of hr-HPV DNA in our series of laryngeal carcinomas.* Positive hrHPV status did not correlate with the proportion of disease-free patients in our series of 59 patients (Fig. 3). The 5-year disease-free survival was 87% in HPV- or lrHPV+ low-stage tumors versus 76% in hrHPV+ low-stage tumors (log-rank test, not significant: NS) (Fig. 3A). The 5-year disease-free survival was 60% in HPV- or lrHPV+ high-stage tumors versus 58% in hrHPV+ high-stage tumors (log-rank test, NS) (Fig. 3B). After grouping the low and high stages, the 5-year disease-free survival was 77% in HPV- or lrHPV+ laryngeal tumors versus 67% in hrHPV+ laryngeal tumors (log-rank test, NS) (Fig. 3C).

*Comparison of the HPV-16 viral loads in benign and malignant laryngeal lesions.* Using quantitative PCR, we compared the HPV-16 viral loads in LBLs and LSCCs. This comparison showed that LSCCs had higher HPV-16 viral loads (median: 504 copies/specimen) than LBLs (median: 37 copies/specimen) (Fig. 4A, Mann-Whitney U test,  $p < 10^{-6}$ ). A similar comparison between low- (median: 504 copies) and high-stage LSCCs (median: 780 copies) did not reveal any statistically significant difference in viral load (Fig. 4B, Mann-Whitney U test, not significant).

*EGFR expression as determined by immunohistochemistry.* Fig. 5A shows that typical EGFR immunostaining was located on the tumoral cell membrane. Of our LSCC specimens, 96% were EGFR+. We analyzed EGFR expression in relation to

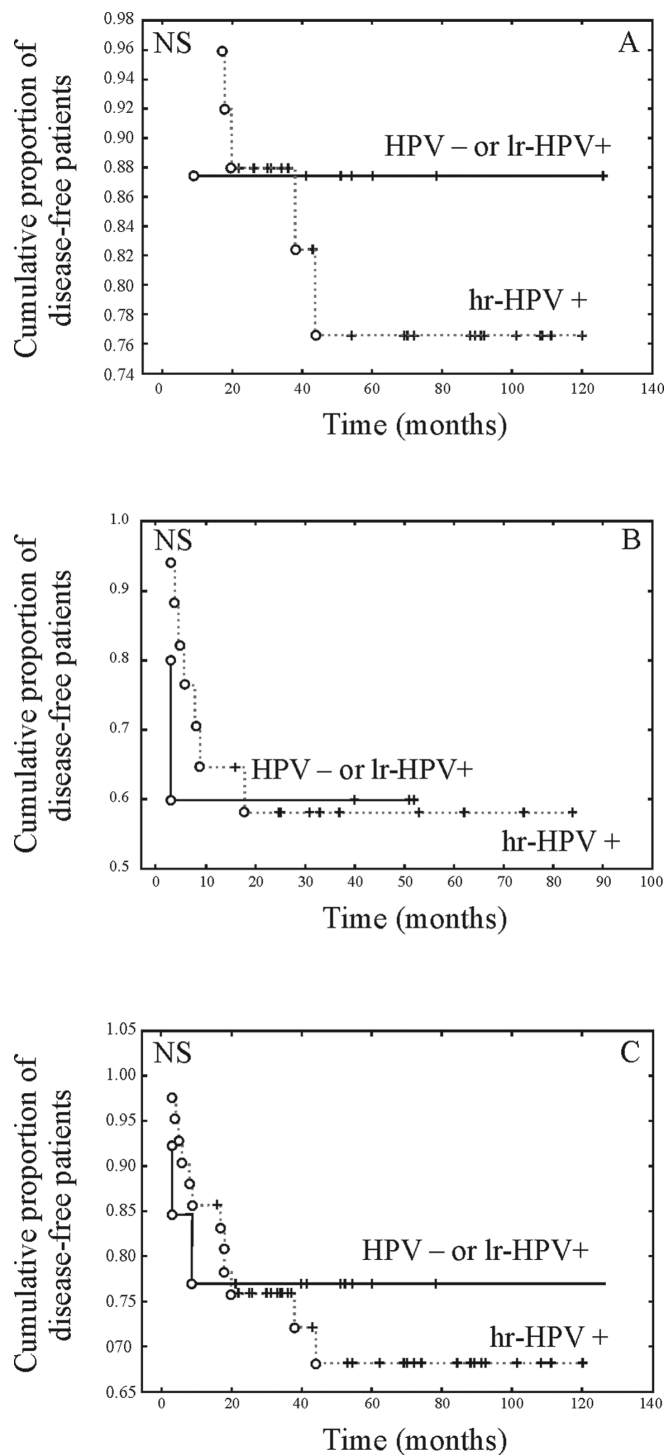

Figure 3. Disease-free survival curves for high-risk HPV+ (hrHPV+) versus HPV- and low-risk HPV+ (lrHPV+) patients with low- (A) and high-stage (B) laryngeal carcinoma. (C) Disease-free survival curves for all stages together. The p-values were not significant (NS).

HPV status, and no statistically significant difference was observed between the HPV- and lr-HPV+ subpopulations because both expressed EGFR in 100% of the specimens, and the hr-HPV+ carcinoma subpopulation was EGFR+ in 97% of cases. Comparison of the disease-free survival curves based on the EGFR immunohistochemical staining did not show any statistically significant differences (Fig. 5B).

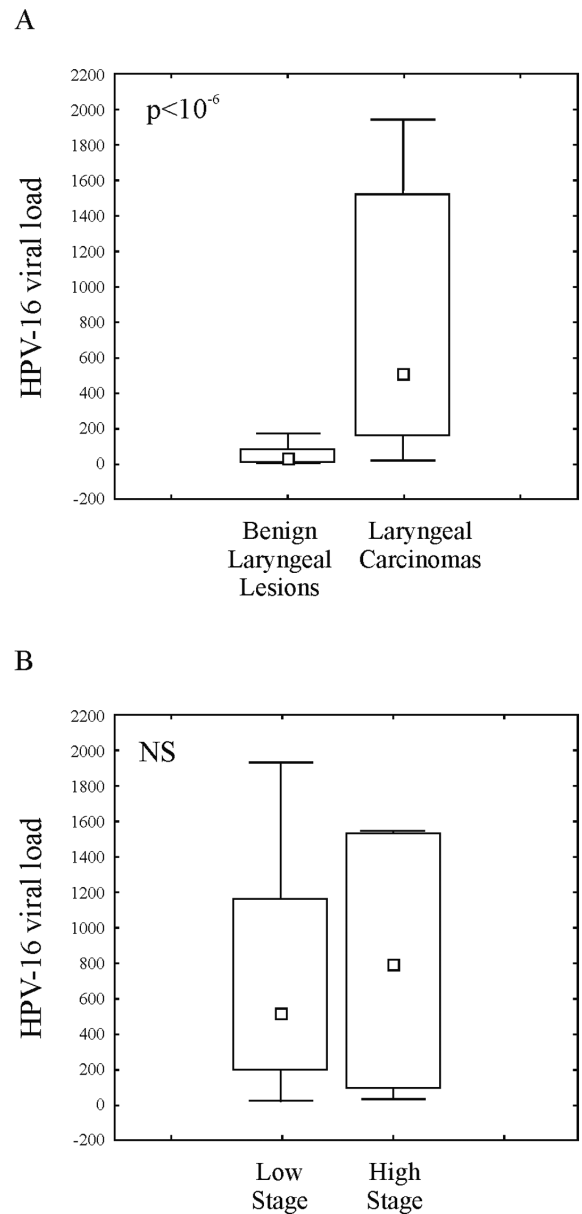

Figure 4. Mann-Whitney U test comparing the HPV-16 viral loads between LBLs and LSCCs (A) and between low- and high-risk carcinomas (B).

*p16 expression as determined by immunohistochemistry.* Expression of p16 was detected by immunohistochemistry in 97% of LSCCs. As shown in Fig. 5C, the p16 immunostaining was nucleocytoplasmic. LSCC patients with higher p16 expression had the lowest rate of local recurrence (20% recurrence 5 years after diagnosis) (Fig. 5C and D); however, there was no statistically significant differences between the four disease-free survival curves based on p16 immunohistochemical staining (Fig. 5D). All hrHPV+ tumors expressed p16.

*p53 expression as determined by immunohistochemistry.* Nuclear immunostaining of p53 was detected in 53% of our LSCC specimens (Fig. 5E and F). The percentage of p53+ LSCCs was comparable in both populations. Sixty-six percent of the HPV-/lr-HPV+ LSCCs were p53+. This percentage decreased to 56% in the hr-HPV+ LSCC subpopulation. p53

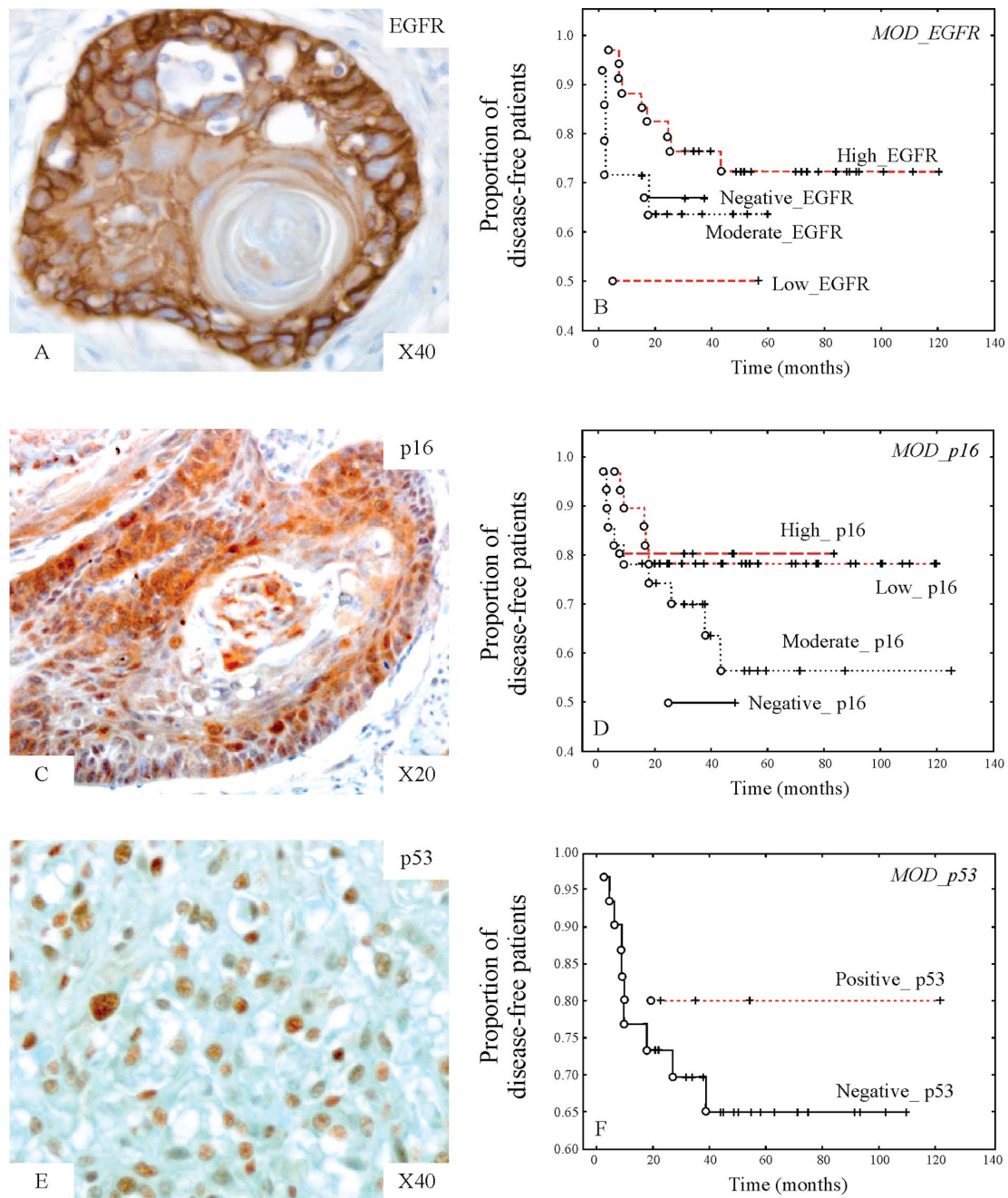

Figure 5. Typical EGFR, p16 and p53 immunohistochemical staining profiles for LSCCs (A, C and E). B, D and F show the survival curves of patients that express EGFR, p16 and p53 versus patients who do not express these three proteins.

overexpression did not correlate with the proportion of disease-free patients in our series of LSCCs.

## Discussion

Oncogenic human papillomaviruses (HPVs) have been proposed to be potential pathogenic factors in SCCs of the larynx. Studies dedicated to HPV infections in LSCCs have reported wide variations in frequency that range from 3 to 85% (2,4-10). LSCCs are infected with a spectrum of oncogenic and non-oncogenic HPV types. This huge variation in HPV prevalence in LSCCs could be due to technical and geographical factors. In fact, these studies were mainly performed in North America and Europe, and PCR was used for viral detection.

After 20 years of HPV research, many assays for HPV DNA detection are available, and each has limitations. Recent PCR-based assay systems, such as the quantitative type-specific methods, have very high sensitivities, whereas the GP5+/GP6+ PCR is less sensitive for HPV detection (24). Our results confirmed this difference in sensitivity, but the combination of both PCR techniques allowed us to detect integrated HPV types because the GP5+/GP6+ PCR detects the L1 region that is lost during integration, whereas the type-specific qPCR detects the E6/E7 regions. Therefore, the GP5+/GP6+ negative and type-specific HPV-positive cases correspond to the integrated HPV+ group (int. hrHPV+). Our results showed a high prevalence of hrHPV infection (i.e., 75%) in LSCCs. This is comparable to a previous study that showed a high

incidence of HPV infection in LSCCs (2). The multiplex qPCR used in this study was recently validated on a large series of 10,000 liquid cervical cell samples from female residents of Flanders (24). The frequency of hrHPV infection was 11% in women without cytological abnormalities, and the prevalence of hrHPV infection was the highest in 20-24-year-old women (29%) and decreased progressively with age (24). Moreover, we studied the incidence of HPV infections in a series of 80 patients undergoing tonsillectomies for hypertrophy, recurrent tonsillitis or snoring (unpublished data). These non-cancerous palatine tonsils showed a 28% incidence of HPV infection (unpublished data). This lower incidence in non-cancerous tonsils argues that the higher incidence in LSCCs is not due to contamination. Using the same qPCR methods in a series of 70 parotid tumors, only one case was HPV+. To prevent false-positives, precautions were taken to prevent tissue contamination. We recently showed that 82% of hypopharyngeal carcinomas were infected by hrHPV (18). Our results could be explained by the fact that we used a very sensitive (10-100 copies per PCR reaction) and type-specific real-time quantitative PCR analysis with a short amplification product (60-80 bp), which is less sensitive to the presence of degraded DNA in paraffin-embedded specimens. In a recent review dedicated to the molecular detection methods of HPV, Zaravinos and co-authors defined the PCR-based detection as a highly sensitive and specific method (26).

In our population of patients with LSCCs, there were no significant differences between the HPV+ and HPV- subgroups regarding tobacco use, age, stage, differentiation and clinical outcomes (recurrence and survival). Importantly, our clinical series was composed of patients with very long-term follow-up times (ranging from 2 to 130 months), which is crucial for assessing the prognostic implications of HPV infections. Although there is strong support in the literature for the association between HPV+ tumors and better prognoses, especially in oropharyngeal carcinomas, other studies did not find an improved prognosis for HPV-associated tumors (18,27-30). On the other hand, Rosenquist *et al* (31) showed that among patients with oral and oropharyngeal tumors, the hrHPV+ subgroup had a higher risk of recurrence or development of a second primary tumor but had a lower risk of death due to an intercurrent disease, compared to the hrHPV- group. The significance of hrHPV infection and its relationship with LSCC prognosis is still an important matter of debate.

hr-HPVs produce two oncoproteins, which are encoded by the E6 and E7 genes, that are responsible for the abrogation of important cellular processes, such as cell cycle control and apoptosis (16). The main function of E6 is to bind to the tumor suppressor gene product p53, while E7 binds to the phosphorylated retinoblastoma tumor suppressor gene product pRb (16). After hrHPV integration, abnormal expression of E6 and E7 in the squamous epithelium has been proposed to initiate tumor progression. The p16 tumor suppressor gene is also frequently upregulated in HPV+ HNSCCs because it is negatively regulated by pRb (32,33). Begum and colleagues (34) showed that p16 overexpression acts as a surrogate for HPV+ oropharyngeal SCCs in lymph node metastases of oropharyngeal carcinomas. On the other hand, loss of p16 protein expression is a common and early event in tobacco-related HNSCCs (33). Our results demonstrate that the biology

of laryngeal SCCs is probably more complex than previously thought and that tumorigenesis probably involves several different molecular pathways, including the tobacco-related pathway and the HPV-related pathway. Our clinical series was composed of tobacco-associated carcinomas, and 75% of these specimens were HPV+. These results confirm our previous findings with a clinical series of 75 stage IV hypopharyngeal carcinomas, in which 82% of tobacco/alcohol-associated carcinomas were HPV+ (18). Moreover, we did not find any statistically significant differences between p16, p53 and EGFR immunohistochemical staining in HPV+ and HPV- laryngeal carcinomas.

Our results strongly support the proposition that a higher HPV-16 load in LSCCs (viral load median: 504 copies) is indicative of an active HPV infection, compared to our series of benign laryngeal lesions (median: 37 copies). This finding clearly shows that tobacco-related carcinomas are associated with active HPV-16 infections unlike benign laryngeal lesions. In fact, Cohen and colleagues demonstrated that HPV+ tonsillar carcinomas that present a high HPV copy number are associated with a better prognosis than HPV- carcinomas (35). In our laryngeal series, stage IV carcinomas presented a higher HPV-16 copy number than stage I or II carcinomas; however, we did not find any statistically significant difference between HPV-16+ carcinomas with high copy numbers compared to those with low copy numbers.

Our results suggest that active HPV infections play a role in laryngeal carcinogenesis. The biology of tobacco-associated carcinomas is more complex than exclusively HPV-related carcinomas because we did not find any particular HPV biological signature using additional markers, including p16, p53 and EGFR. The question remains open as to whether there is any direct link between HPV infection and laryngeal cancers that could necessitate HPV vaccination in boys and girls (36). Prospective studies with large numbers of patients and controls are therefore required to confirm this hypothesis.

## Acknowledgements

C.D. and P.D.. are Senior Research Associates of the Belgian National Fund for Scientific Research (FNRS, Brussels, Belgium); P.E.N and A.D. are Ph.D. students supported by a grant from the FNRS (Bourse Télévie).

## References

1. Kreimer AR, Clifford GM, Boyle P and Franceschi S: Human papillomavirus types in head and neck squamous cell carcinomas worldwide: a systematic review. *Cancer Epidemiol Biomarkers Prev* 14: 467-475, 2005.
2. Aaltonen L-M, Rihkanen H and Vaheri A: Human papillomavirus in larynx. *Laryngoscope* 112: 700-707, 2002.
3. Gissmann L, Wolnik L, Ikenberg H, Koldovsky U, Schnürch HG and zur Hausen H: Human papillomavirus types 6 and 11 DNA sequences in genital and laryngeal papillomas and in some cervical cancers. *Proc Natl Acad Sci USA* 80: 560-563, 1983.
4. Almadori G, Cadoni G, Cattani P, *et al*: Detection of human papillomavirus DNA in laryngeal squamous cell carcinoma by polymerase chain reaction. *Eur J Cancer* 32: 783-788, 1996.
5. Boscolo-Rizzo P, Da Mosto MC, Fuson R, Frayle-Salamanca H, Trevisan R and Del Mistro A: HPV-16 E6 L83V variant in squamous cell carcinomas of the upper aerodigestive tract. *J Cancer Res Clin Oncol* 135: 559-566, 2009.



6. Gallo A, Degener AM, Pagliuca G, Pierangeli A, Bizzoni F, Greco A and De Vincentiis M: Detection of human papillomavirus and adenovirus in benign and malignant lesions of the larynx. *Otolaryngol Head Neck Surg* 141: 276-281, 2009.
7. García-Milián R, Hernández H, Panadé L, *et al*: Detection and typing of human papillomavirus DNA in benign and malignant tumours of laryngeal epithelium. *Acta Otolaryngol* 118: 754-758, 1998.
8. Koskinen WJ, Brøndbo K, Mellin Dahlstrand H, *et al*: Alcohol, smoking and human papillomavirus in laryngeal carcinoma: a Nordic prospective multicenter study. *J Cancer Res Clin Oncol* 133: 673-678, 2007.
9. Lindeberg H and Krogdahl A: Laryngeal cancer and human papillomavirus: HPV is absent in the majority of laryngeal carcinomas. *Cancer Lett* 146: 9-13, 1999.
10. Rees L, Birchall M, Bailey M and Thomas S: A systematic review of case-control studies of human papillomavirus infection in laryngeal squamous cell carcinoma. *Clin Otolaryngol Allied Sci* 29: 301-306, 2004.
11. Nunez DA, Astley SM, Lewis FA and Wells M: Human papilloma viruses: a study of their prevalence in the normal larynx. *J Laryngol Otol* 108: 319-320, 1994.
12. Mammas IN, Sourvinos G, Vakonaki E, Giamarelou P, Michael C and Spandidos DA: Novel human papilloma virus (HPV) genotypes in children with recurrent respiratory papillomatosis. *Eur J Pediatr* 169: 1017-1021, 2010.
13. Steinberg BM, Topp WC, Schneider PS and Abramson AL: Laryngeal papillomavirus infection during clinical remission. *N Engl J Med* 308: 1261-1264, 1983.
14. Doyle DJ, Henderson LA, LeJeune FE Jr and Miller RH: Changes in human papillomavirus typing of recurrent respiratory papillomatosis progressing to malignant neoplasm. *Arch Otolaryngol Head Neck Surg* 120: 1273-1276, 1994.
15. Spandidos DA: Oncogenes and tumor suppressor genes as paradigms in oncogenesis. *J BUON* 12: S9-S12, 2007.
16. Neufcoeur PE, Arafa M, Delvenne P and Saussez S: Involvement of human papillomavirus in upper aero-digestive tracts cancers. *Bull Cancer* 96: 941-950, 2009.
17. Almadori G, Cadoni G, Cattani P, *et al*: Human papillomavirus infection and epidermal growth factor receptor expression in primary laryngeal squamous cell carcinoma. *Clin Cancer Res* 7: 3988-3993, 2001.
18. Ernoux-Neufcoeur P, Arafa M, Decaestecker C, *et al*: Combined analysis of HPV DNA, p16, p21 and p53 to predict prognosis in patients with stage IV hypopharyngeal carcinoma. *J Cancer Res Clin Oncol* 137: 173-181, 2010.
19. Pim D, Collins M and Banks L: Human papillomavirus type 16 E5 gene stimulates the transforming activity of the epidermal growth factor receptor. *Oncogene* 7: 27-32, 2002.
20. Wittekind C, Greene FL, Hutter RVP, Klimpfinger M and Sobin LH: TNM Atlas. In: International Union Against Cancer (UICC). 6th edition. Berlin, 2004.
21. Hyams VJ, Batsakis JG and Michaels L (eds): Tumors of the upper respiratory tract and ear. In: Atlas of Tumor Pathology. Armed Forces Institute of Pathology, Washington, DC, 1988.
22. Depuydt CE, Benoy IH, Bailleul EJ, Vandepitte J, Vereecken AJ and Bogers JJ: Improved endocervical sampling and HPV viral load detection by Cervex-Brush Combi. *Cytopathology* 17: 374-381, 2006.
23. Depuydt CE, Boulet GA, Horvath CA, Benoy IH, Vereecken AJ and Bogers JJ: Comparison of MY09/11 consensus PCR and type-specific PCRs in the detection of oncogenic HPV types. *J Cell Mol Med* 11: 881-891, 2007.
24. Arbyn M, Benoy I, Simoons C, Bogers J, Beutels B and Depuydt C: Prevaccination distribution of human papillomavirus types in women attending at cervical cancer screening in Belgium. *Cancer Epidemiol Biomarkers Prev* 18: 321-330, 2009.
25. Saussez S, Decaestecker C, Lorfèvre F, *et al*: Increased expression and altered intracellular distribution of adhesion/growth-regulatory lectins galectins-1 and -7 during tumour progression in hypopharyngeal and laryngeal squamous cell carcinomas. *Histopathology* 52: 483-493, 2008.
26. Zaravinos A, Mammas IN, Sourvinos G and Spandidos DA: Molecular detection methods of human papillomavirus (HPV). *Int J Biol Markers* 24: 215-222, 2009.
27. Clayman GL, Stewart MG, Weber RS, el-Naggar AK and Grimm EA: Human papillomavirus in laryngeal and hypopharyngeal carcinomas. Relationship to survival. *Arch Otolaryngol Head Neck Surg* 120: 743-748, 1994.
28. Dahlstrand H, Näsman A, Romanitan M, Lindquist D, Ramqvist T and Dalianis T: Human papillomavirus accounts both for increased incidence and better prognosis in tonsillar cancer. *Anticancer Res* 28: 1133-1138, 2008.
29. D'Souza G, Kreimer AR, Viscidi R, *et al*: Case-control study of human papillomavirus and oropharyngeal cancer. *N Engl J Med* 356: 1944-1956, 2007.
30. Kumar B, Cordell KG, Lee JS, *et al*: Response to therapy and outcomes in oropharyngeal cancer are associated with biomarkers including human papillomavirus, epidermal growth factor receptor, gender and smoking. *Int J Radiat Oncol Biol Phys* 69: 109-111, 2007.
31. Rosenquist K, Wennerberg J, Annertz K, Schildt EB, Hansson BG, Bladström A and Andersson G: Recurrence in patients with oral and oropharyngeal squamous cell carcinoma: human papillomavirus and other risk factors. *Acta Otolaryngol* 127: 980-987, 2007.
32. Hara E, Smith R, Parry D, Tahara H, Stone S and Peters G: Regulation of p16<sup>CDKN2</sup> expression and its implications for cell immortalization and senescence. *Mol Cell Biol* 16: 859-867, 1996.
33. Psyrris A and Di Maio D: Human papillomavirus and head and neck cancer. *Nat Clin Pract Oncol* 5: 24-31, 2008.
34. Begum S, Gillison ML, Ansari-Lari MA, Shah K and Westra WH: Detection for papillomavirus in cervical lymph nodes: a highly effective strategy for localizing site of tumor origin. *Clin Cancer Res* 9: 6469-6475, 2003.
35. Cohen MA, Basha SR, Reichenbach DK, Robertson E and Sewell DA: Increased viral load correlates with improved survival in HPV-16-associated tonsil carcinoma patients. *Acta Otolaryngol* 128: 583-589, 2008.
36. Mammas IN, Sourvinos G, Zaravinos A and Spandidos DA: Vaccination against human papilloma virus (HPV): epidemiological evidence of HPV in non-genital cancers. *Pathol Oncol Res (In press)*.