

***PALB2* mutation in a woman with bilateral breast cancer: A case report**

HIROSHI NAKAGOMI^{1*}, YOSUKE HIROTSU^{2*}, KENICHIRO OKIMOTO^{2,4}, IKUKO SAKAMOTO³,
KENJI AMEMIYA², SATOKO NAKAGOMI⁵, TAKEO KUBOTA⁶, HITOSHI MOCHIZUKI² and MASAO OMATA^{2,7}

¹Department of Breast Surgery; ²Genome Analysis Center; ³Department of Gynecology, Yamanashi Prefectural Central Hospital, Kofu, Yamanashi 400-8506; ⁴Department of Gastroenterology and Nephrology, Chiba University, Chiba 260-8677;

⁵Graduate School of Interdisciplinary Research, University of Yamanashi, Kofu, Yamanashi 400-8511;

⁶Yamanashi Prefecture Red Cross Blood Center, Japanese Red Cross Society, Kofu, Yamanashi 409-3898;

⁷Graduate School of Medicine, University of Tokyo, Bunkyo, Tokyo 113-8655, Japan

Received November 23, 2016; Accepted February 8, 2017

DOI: 10.3892/mco.2017.1189

Abstract. Partner and localizer of breast cancer 2 (*PALB2*) was identified as a moderate-risk gene of breast and pancreas cancer. The present authors previously reported that no *PALB2* germline mutations with a deleterious frameshift or stop codons were identified in 155 Japanese patients with breast and/or ovarian cancer who were estimated to be at risk of hereditary cancer, according to the National Comprehensive Cancer Network (NCCN) criteria. In the present study, one patient with a deleterious mutation of *PALB2* (c. 2834+2 T>C) has been identified from a study of an additional 128 cases. Therefore, the prevalence of *PALB2* among Japanese patients is now estimated to be 0.35% (1/283). The proband was a 63-year-old woman with bilateral breast cancer, although she had experienced no other cancers. The proband had two elder sisters, the eldest of whom died from pancreatic cancer at 60 years of age. The proband's 40-year-old daughter was affected, but did not show any malignancies. There are only a few reports concerning *PALB2* mutations in Japan. To the best of our knowledge, this is the first case study to reveal the significance of DNA-repair genes in the development of malignancies in Japanese patients with breast cancer.

Introduction

The significance of the breast cancer 1 (*BRCA1*) and *BRCA2* mutations in familial breast and ovarian cancer has been well established (1,2). However, the mutations of these genes are estimated to cause, at most, 20-30% of cases of hereditary breast cancer (3). The present authors studied the *BRCA1/2* mutations in 191 patients in a previous study, but the prevalence was shown to be unexpectedly low (4,5). In fact, it was only 7% among the analyzed patients who had a family history of breast cancers.

Partner and localizer of *BRCA2* (*PALB2*) was identified as a moderate-risk gene in breast and pancreas cancer (6). *PALB2* is located on chromosome 16p12.2 containing 13 exons and 12 introns, and is involved in *BRCA2*-associated pathways (6). Recently, Antoniou *et al* (7) reported that *PALB2* carriers have a high risk of developing breast cancer, and concluded that the cumulative risk of mutation carrier was 34% by the age of 70 in their prospective follow-up study on 154 families.

The prevalence of the *PALB2* mutation was reported to be 1.2-3.4% in European countries, whereas it is very rare in Asian countries (8-18). To the best of our knowledge, no study has been performed that has identified the *PALB2* deleterious mutation in Japanese patients with breast cancer. From our first cohort data, no deleterious *PALB2* mutations were identified in 155 patients with breast and/or ovarian cancer who were estimated to be at risk of hereditary cancer according to the National Comprehensive Cancer Network (NCCN) criteria (19). In the present case study, an additional 128 cases having breast and/or ovarian cancer were studied, and the case of a patient with bilateral breast cancer is presented who harbors the deleterious mutation in *PALB2*. Factoring in the first cohort of 155 cases, the frequency of the *PALB2* mutation is now estimated at 0.35 % (1/283) in the Japanese population.

Case report

A 63-year-old female was referred to our hospital (Department of Breast Surgery, Yamanashi Prefectural Central Hospital, Kofu, Japan) due to the presence of a lump in her left breast and

Correspondence to: Dr Hiroshi Nakagomi, Department of Breast Surgery, Yamanashi Prefectural Central Hospital, 1-1-1 Fujimi, Kofu, Yamanashi 400-8506, Japan
E-mail: h-nakagomi@ych.pref.yamanashi.jp

Dr Yosuke Hirotsu, Genome Analysis Center, Yamanashi Prefectural Central Hospital, 1-1-1 Fujimi, Kofu, Yamanashi 400-8506, Japan
E-mail: hirotsu-bdyu@ych.pref.yamanashi.jp

*Contributed equally

Key words: *PALB2*, Japanese, breast cancer, pancreas cancer, case report

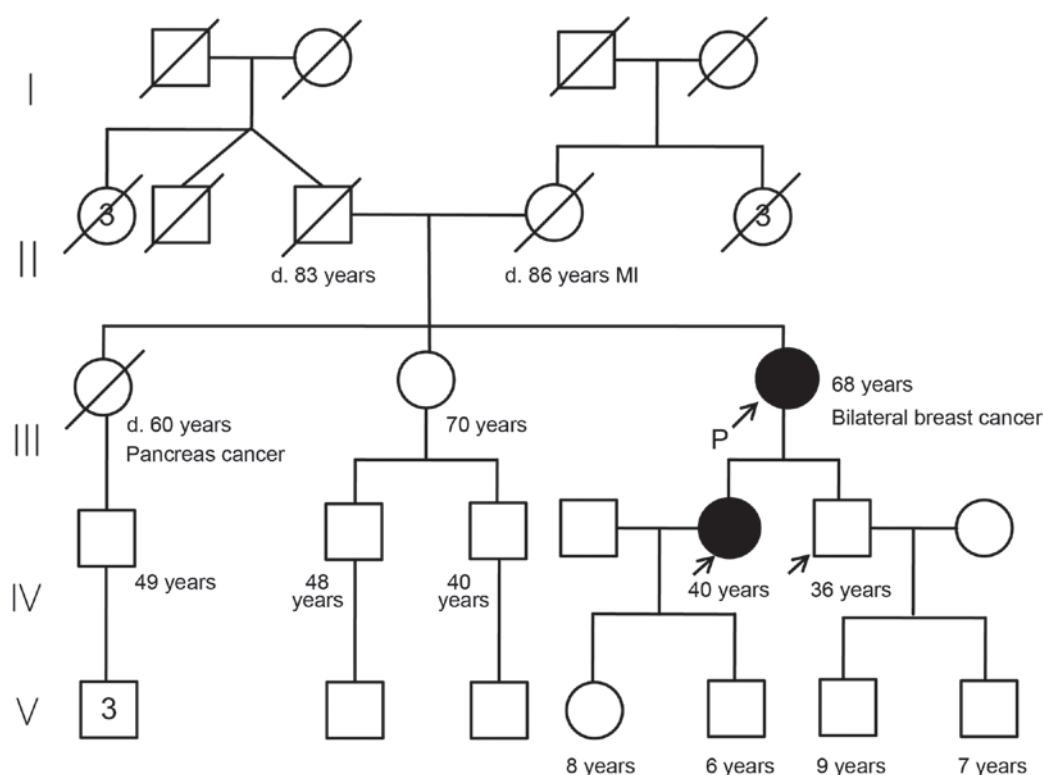

Figure 1. Chart showing the family pedigree of the case patient, showing that she had two elder sisters, one of whom (the eldest) died from pancreatic cancer at 60 years of age, while the other remained healthy at 70 years of age. The patient's parents died from causes unrelated to cancer. To the best of the patient's knowledge, no other family members (7 uncles or aunts, and 3 nephews and their descendants) have experienced cancer. The patient's 40-year-old daughter and 36-year-old son underwent genetic testing for the *PALB2* mutation, revealing the daughter is affected, whereas the son is not. The black circle indicates the affected individual, and the arrows indicate tested individuals. MI, myocardial infarction.

bloody discharge from the right-side nipple. The patient had no personal history of other cancers or diseases. Her family history is shown in the pedigree chart (Fig. 1). The patient had two gravidas and two parities.

The cytology of nipple discharge was performed by the clinic, revealing the presence of malignant cells. Mammography indicated segmental pleomorphic calcification in the right breast, and a spiculated polygonal tumor measuring 2 cm in diameter with pleomorphic calcification in the left breast. Furthermore, an irregularly shaped axillar lymph node was observed on the left side (Fig. 2).

Fine-needle aspiration cytology for the left-sided breast tumor also revealed the presence of malignant cells. The patient was diagnosed with bilateral breast cancer, and underwent a right-sided mastectomy and breast reconstruction, and left-sided breast-conserving therapy. Pathological findings revealed that the right-sided breast cancer was ductal carcinoma *in situ* (DCIS), with no lymph node metastasis, grade 2, estrogen receptor (ER) (7+) and progesterone receptor (PR) (3+) according to the Allred Score (20), and human epidermal growth factor 2 (HER2) (1+) according to the American Society of Clinical Oncology (ASCO)/College of American Pathologists (CAP) criteria (21). The left-sided breast cancer was invasive ductal carcinoma (non-specific type) with lymph node metastases (2/12), grade 2, ER (8+), PR (6+), and HER2 (1+). Epirubicin-cyclophosphamide (EC) adjuvant chemotherapy (epirubicin, 90 mg/m², and cyclophosphamide, 600 mg/m², 3 times a week for 4 cycles, followed by docetaxel, 75 mg/m², 3 times a week for 4 cycles)

was administered, and subsequently, radiation therapy (50 Gray) for the left-side breast was performed. The patient received oral hormone therapy with toremifene (40 mg/day) for 5 years.

The benefits and disadvantages of knowing the results of genetic testing were explained to the patient. Added to the explanation was the possibility that there could be uncertain results that would need to be clarified in future investigations. The patient and her family (40-year-old daughter and 36-year-old son) were referred to genetic counseling (S.N. and T.K.). Written informed consent was obtained from the patient and from her daughter and son.

Germline mutations for *BRCA1/2* and *PALB2* were analyzed using targeted sequencing, as previously reported (4,19,22). Briefly, the Ion AmpliSeq™ *BRCA1* and *BRCA2* and the Ion AmpliSeq™ *BRCA* Reflex Hereditary Cancer Research panels (Thermo Fisher Scientific, Inc., Waltham, MA, USA) were used, targeting the whole exons of the *BRCA1/2* genes and an additional 25 hereditary cancer-associated genes (22,23). Buffy coat DNA was used as a template, and the sequencing library was generated using an AmpliSeq Library kit 2.0 (Thermo Fisher Scientific, Inc.) (24-31). Next-generation sequencing analysis was subsequently performed on an Ion PGM or Ion Proton platform (Thermo Fisher Scientific, Inc.) (24-31).

A deleterious mutation of *PALB2* (chr16: 23635328, c. 2834+2 T>C) was identified (Fig. 3A), which is the first case in 283 analyzed patients in our hospital during the period between 2013 and 2016, i.e., 0.35% or 1/283 of Japanese patients were revealed to have the *PALB2* deleterious mutation. Furthermore

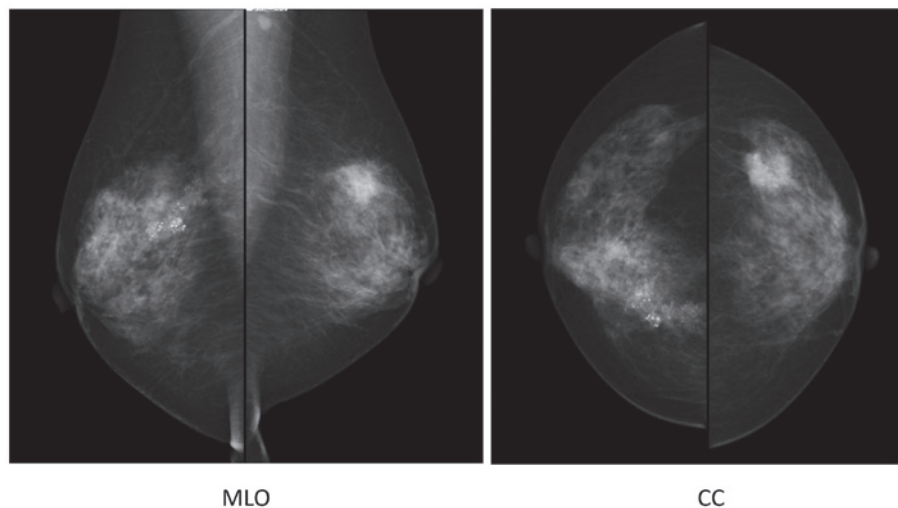

Figure 2. Mammography, showing segmental pleomorphic calcification in the right breast and a spiculated polygonal tumor measuring 2 cm in diameter with pleomorphic calcification in the left breast. Furthermore, an irregularly shaped axillar lymph node was observed on the left side. MLO, mediolateral-oblique (view); CC, cranial-caudal (view).

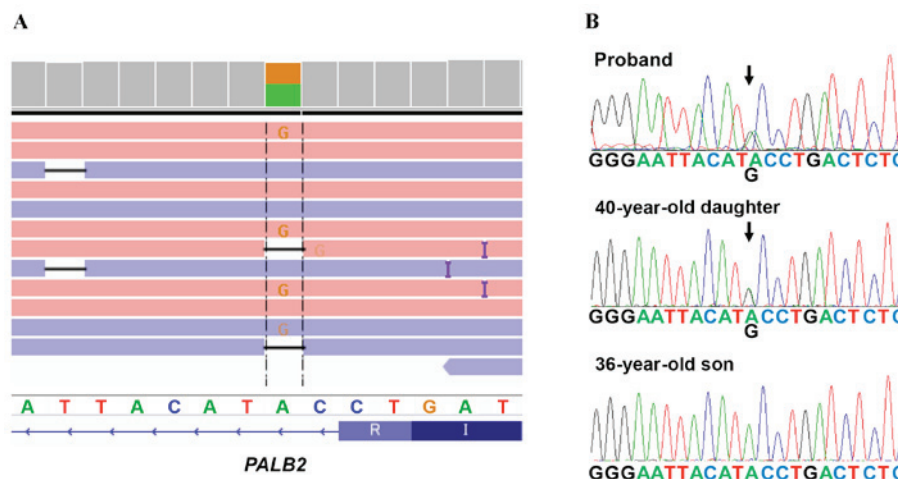

Figure 3. Genetic analysis of *PALB2* mutations. (A) Next-generation sequencing analysis for *PALB2* mutations. The patient had a deleterious mutation of *PALB2* (c. 2834+2 T>C). (B) Sanger sequencing revealed that the proband's 40-year-old daughter harbored the *PALB2* mutation, whereas the 36-year-old son did not.

the splice-site mutation in *PALB2* was not identified in the Exome Aggregation Consortium (ExAC), the Human Genetic Variation Database (HGVD), the Integrative Japanese Genome Variation (iJGVD) or the Catalogue Of Somatic Mutations In Cancer (COSMIC) databases. To the best of our knowledge, this variant has therefore not been reported previously, suggesting that our identified variant is novel one.

The pedigree chart of the patient is shown in Fig. 1. The patient had two elder sisters, the eldest of whom succumbed to pancreatic cancer at 60 years of age, whereas the other sister is alive and well at 70 years of age. The patients' parents died from causes unrelated to cancer. To the best of the patient's knowledge, no other family members (7 uncles or aunts, and 3 nephews and their descendants) have experienced cancer. The patient's 40-year-old daughter and 36-year-old son underwent gene informed consent to have genetic testing for the *PALB2* mutation. It was revealed that the daughter was affected, whereas the son was not (Fig. 3B). The mutation

was also confirmed using Sanger sequencing (Fig. 3B). The 40-year-old daughter is now receiving regular check-ups for malignancies, including those of the breast and pancreas.

Discussion

PALB2 serves a crucial role in the localization and stabilization of *BRCA2* in nuclear chromatin, which is essential for *BRCA2* to function in double-strand-break DNA repair by homologous recombination. *PALB2* mono-allelic mutations result in cancer development, and bi-allelic mutations lead to a type of Fanconi anemia (6).

Recently, Antoniou *et al* (7) reported that *PALB2* carriers have a high risk of developing breast cancer, and determined that the cumulative risk of mutation carrier was 34% by the age of 70 in their prospective follow-up study on 154 families. In the USA, Canada, and Europe, the frequency of *PALB2* deleterious mutations was revealed to vary from 1.1

to 3.4% (8-15). A total of 4 previous studies have arisen from Asia. One study by Cao *et al* (16) from China revealed 3 cases out of 360 (0.8%) with the deleterious mutations, although there were none from Korea (300 cases) or from Malaysia (122 cases) (17,18). The previous study by the present authors on Japanese patients (n=155) revealed that none of them had the deleterious mutation (19).

The *PALB2* mutation has been reported to be associated with the development of pancreatic cancer. The prevalence of the *PALB2* mutation among familial pancreatic cancer was reported to be ~3-4% in the USA and European countries (32,33). In Japan, Takai *et al* (34) recently reported that two deleterious *PALB2* mutations were detected in 54 familial pancreas cancer families, as well as three *BRCA2* and two *ATM* deleterious mutations. However, the association between *PALB2* mutations and the risk of pancreatic cancer has yet to be fully elucidated among the Japanese population.

In the present case study, a 60-year-old elder sister was known to have had pancreatic cancer. However, it was impossible to examine the *PALB2* germline mutations, since a DNA sample was not available from the sister. To reveal whether the identified *PALB2* splice-site mutation has affected tumor development, it will be better to perform segregation analysis in this family. As a minimum at the present time, the proband's daughter, who has the *PALB2* mutation, should continue to have regular check-ups assessing the risk of developing pancreatic cancer, as well as breast cancer.

Compared with the USA and European countries, analysis of *BRCA1/2* for the detection of hereditary breast and/or ovarian cancer has not been widely accepted in Japan. Reports originating from Japan remain few in number (5,35,36). Further investigations are required to reveal the genetic features of Japanese patients with breast and/or other cancers (ovary, pancreas, prostate, and so forth).

It is important to understand the association between carcinogenesis and the dysfunction of DNA-repair genes in Japanese patients due to the up-and-coming therapeutic strategies that employ poly(ADP-ribose) polymerase (PARP) inhibitors, such as Olaparib (37,38). Recently, multi-gene assays for hereditary cancer have been developed (23,39), and other genes associated with double-strand DNA repair, such as *PALB2*, *ATM*, *BARD1*, and *RAD51*, will be analyzed for patients with hereditary cancer. These analyses are expected to reveal the association between DNA-repair genes and carcinogenesis with various types of cancer.

In conclusion, to the best of our knowledge, this is the first identified case of *PALB2* mutations in a Japanese patient with breast cancer. The present study therefore suggests that the *PALB2* mutation is associated with the development of breast and pancreas cancer, even in Japanese patients. At present, the frequency of the germline mutation in *PALB2* is 0.35% (1/283 cases).

Acknowledgements

We thank Takuro Uchida, Yumi Kubota and Shino Kirito for their assistance. This study was approved by the institutional review board at Yamanashi Prefectural Central Hospital, and funded by a Grant-in-aid for Genome Research program from Yamanashi Prefecture.

References

1. Collaborative Group on Hormonal Factors in Breast Cancer: Familial breast cancer: Collaborative reanalysis of individual data from 52 epidemiological studies including 58,209 women with breast cancer and 101,986 women without the disease. *Lancet* 358: 1389-1399, 2001.
2. Kim H and Choi DH: Distribution of *BRCA1* and *BRCA2* mutations in Asian patients with breast cancer. *J Breast Cancer* 16: 357-365, 2013.
3. Melchor L and Benítez J: The complex genetic landscape of familial breast cancer. *Hum Genet* 132: 845-863, 2013.
4. Hirotsu Y, Nakagomi H, Sakamoto I, Amemiya K, Mochizuki H and Omata M: Detection of *BRCA1* and *BRCA2* germline mutations in Japanese population using next-generation sequencing. *Mol Genet Genomic Med* 3: 121-129, 2015.
5. Sakamoto I, Hirotsu Y, Nakagomi H, Ouchi H, Ikegami A, Teramoto K, Amemiya K, Mochizuki H and Omata M: *BRCA1* and *BRCA2* mutations in Japanese patients with ovarian, fallopian tube, and primary peritoneal cancer. *Cancer* 122: 84-90, 2016.
6. Tischkowitz M and Xia B: *PALB2*/FANCN: Recombining cancer and Fanconi anemia. *Cancer Res* 70: 7353-7359, 2010.
7. Antoniou AC, Casadei S, Heikkinen T, Barrowdale D, Pykäs K, Roberts J, Lee A, Subramanian D, De Leeneer K, Fostira F, *et al*: Breast-cancer risk in families with mutations in *PALB2*. *N Engl J Med* 371: 497-506, 2014.
8. Casadei S, Norquist BM, Walsh T, Stray S, Mandell JB, Lee MK, Stamatoyannopoulos JA and King MC: Contribution of inherited mutations in the *BRCA2*-interacting protein *PALB2* to familial breast cancer. *Cancer Res* 71: 2222-2229, 2011.
9. Zheng Y, Zhang J, Niu Q, Huo D and Olopade OI: Novel germline *PALB2* truncating mutations in African American breast cancer patients. *Cancer* 118: 1362-1370, 2012.
10. Hartley T, Cavallone L, Sabbaghian N, Silva-Smith R, Hamel N, Aleynikova O, Smith E, Hastings V, Pinto P, Tischkowitz M, *et al*: Mutation analysis of *PALB2* in *BRCA1* and *BRCA2*-negative breast and/or ovarian cancer families from Eastern Ontario, Canada. *Hered Cancer Clin Pract* 12: 19, 2014.
11. Rahman N, Seal S, Thompson D, Kelly P, Renwick A, Elliott A, Reid S, Spanova K, Barfoot R, Chagtai T, *et al*: *PALB2*, which encodes a *BRCA2*-interacting protein, is a breast cancer susceptibility gene. *Nat Genet* 39: 165-167, 2007.
12. Bogdanova N, Sokolenko AP, Iyevleva AG, Abysheva SN, Blaut M, Bremer M, Christiansen H, Rave-Fränk M, Dörk T and Imyanitov EN: *PALB2* mutations in German and Russian patients with bilateral breast cancer. *Breast Cancer Res Treat* 126: 545-550, 2011.
13. Catucci I, Peterlongo P, Ciceri S, Colombo M, Pasquini G, Barile M, Bonanni B, Verderio P, Pizzamiglio S, Foglia C, *et al*: *PALB2* sequencing in Italian familial breast cancer cases reveals a high-risk mutation recurrent in the province of Bergamo. *Genet Med* 16: 688-694, 2014.
14. Erkkö H, Xia B, Nikkilä J, Schleutker J, Syrjäkoski K, Mannermaa A, Kallioniemi A, Pykäs K, Karppinen SM, Rapakko K, *et al*: A recurrent mutation in *PALB2* in Finnish cancer families. *Nature* 446: 316-319, 2007.
15. Blanco A, de la Hoya M, Osorio A, Diez O, Miramar MD, Infante M, Martínez-Bouzas C, Torres A, Lasa A, Llort G, *et al*: Analysis of *PALB2* gene in *BRCA1*/*BRCA2* negative Spanish hereditary breast/ovarian cancer families with pancreatic cancer cases. *PLoS One* 8: e67538, 2013.
16. Cao W, Wang X and Li JC: Hereditary breast cancer in the Han Chinese population. *J Epidemiol* 23: 75-84, 2013.
17. Kim JH, Choi DH, Cho DY, Ahn SH, Son BH and Haffty BG: *PALB2* mutations 1592delT and 229delT are not present in Korean breast cancer patients negative for *BRCA1* and *BRCA2* mutations. *Breast Cancer Res Treat* 122: 303-306, 2010.
18. Phuah SY, Lee SY, Kang P, Kang IN, Yoon SY, Thong MK, Hartman M, Sng JH, Yip CH, Taib NA and Teo SH: Prevalence of *PALB2* mutations in breast cancer patients in multi-ethnic Asian population in Malaysia and Singapore. *PLoS One* 8: e73638, 2013.
19. Nakagomi H, Sakamoto I, Hirotsu Y, Amemiya K, Mochizuki H and Omata M: Analysis of *PALB2* mutations in 155 Japanese patients with breast and/or ovarian cancer. *Int J Clin Oncol* 21: 270-275, 2016.
20. Daltoé RD, Madeira KP, de Carvalho AA, de Rezende LC, Silva IV and Rangel LB: Evaluation of the progesterone receptor status in breast cancer using three different antibodies: A comparison by Allred score system. *Int J Clin Exp Pathol* 7: 331-339, 2014.

21. Wolff AC, Hammond ME, Schwartz JN, Hagerty KL, Allred DC, Cote RJ, Dowsett M, Fitzgibbons PL, Hanna WM, Langer A, *et al*: American Society of Clinical Oncology/College of American Pathologists guideline recommendations for human epidermal growth factor receptor 2 testing in breast cancer. *J Clin Oncol* 25: 118-145, 2007.
22. Hirotsu Y, Nakagomi H, Sakamoto I, Amemiya K, Oyama T, Mochizuki H and Omata M: Multigene panel analysis identified germline mutations of DNA repair genes in breast and ovarian cancer. *Mol Genet Genomic Med* 3: 459-466, 2015.
23. Kean S: Breast cancer. The 'other' breast cancer genes. *Science* 343: 1457-1459, 2014.
24. Hirotsu Y, Zheng TH, Amemiya K, Mochizuki H, Guleng B and Omata M: Targeted and exome sequencing identified somatic mutations in hepatocellular carcinoma. *Hepatol Res* 46: 1145-1151, 2016.
25. Goto T, Hirotsu Y, Oyama T, Amemiya K and Omata M: Analysis of tumor-derived DNA in plasma and bone marrow fluid in lung cancer patients. *Med Oncol* 33: 29, 2016.
26. Nakada H, Nakagomi H, Hirotsu Y, Amemiya K, Mochizuki H, Inoue M, Oyama T and Omata M: A study of tumor heterogeneity in a case with breast cancer. *Breast Cancer*: 29 Sep, 2016 (Epub ahead of print).
27. Amemiya K, Hirotsu Y, Goto T, Nakagomi H, Mochizuki H, Oyama T and Omata M: Touch imprint cytology with massively parallel sequencing (TIC-seq): A simple and rapid method to snapshot genetic alterations in tumors. *Cancer Med* 5: 3426-3436, 2016.
28. Hirotsu Y, Kojima Y, Okimoto K, Amemiya K, Mochizuki H and Omata M: Comparison between two amplicon-based sequencing panels of different scales in the detection of somatic mutations associated with gastric cancer. *BMC Genomics* 17: 833, 2016.
29. Hirotsu Y, Nakagomi H, Amemiya K, Oyama T, Inoue M, Mochizuki H and Omata M: Intrinsic HER2 V777L mutation mediates resistance to trastuzumab in a breast cancer patient. *Med Oncol* 34: 3, 2017.
30. Nakagomi H, Hirotsu Y, Amemiya K, Nakada H, Inoue M, Mochizuki H, Oyama T and Omata M: Rapid changes in circulating tumor DNA in serially sampled plasma during treatment of breast cancer: A case report. *Am J Case Rep* 18: 26-32, 2017.
31. Goto T, Hirotsu Y, Mochizuki H, Nakagomi T, Oyama T, Amemiya K and Omata M: Stepwise addition of genetic changes correlated with histological change from 'well-differentiated' to 'sarcomatoid' phenotypes: A case report. *BMC Cancer* 17: 65, 2017.
32. Slater EP, Langer P, Niemczyk E, Strauch K, Butler J, Habbe N, Neoptolemos JP, Greenhalf W and Bartsch DK: PALB2 mutations in European familial pancreatic cancer families. *Clin Genet* 78: 490-494, 2010.
33. Hofstatter EW, Domchek SM, Miron A, Garber J, Wang M, Composites K, Boghossian L, Miron PL, Nathanson KL and Tung N: PALB2 mutations in familial breast and pancreatic cancer. *Fam Cancer* 10: 225-231, 2011.
34. Takai E, Yachida S, Shimizu K, Furuse J, Kubo E, Ohmoto A, Suzuki M, Hruban RH, Okusaka T, Morizane C and Furukawa T: Germline mutations in Japanese familial pancreatic cancer patients. *Oncotarget* 7: 74227-74235, 2016.
35. Sugano K, Nakamura S, Ando J, Takayama S, Kamata H, Sekiguchi I, Ubukata M, Kodama T, Arai M, Kasumi F, *et al*: Cross-sectional analysis of germline BRCA1 and BRCA2 mutations in Japanese patients suspected to have hereditary breast/ovarian cancer. *Cancer Sci* 99: 1967-1976, 2008.
36. Nakamura S, Takahashi M, Tozaki M, Nakayama T, Nomizu T, Miki Y, Murakami Y, Aoki D, Iwase T, Nishimura S, *et al*: Prevalence and differentiation of hereditary breast and ovarian cancers in Japan. *Breast Cancer* 22: 462-468, 2015.
37. Lee JM, Ledermann JA and Kohn EC: PARP Inhibitors for BRCA1/2 mutation-associated and BRCA-like malignancies. *Ann Oncol* 25: 32-40, 2014.
38. Ledermann J, Harter P, Gourley C, Friedlander M, Vergote I, Rustin G, Scott CL, Meier W, Shapira-Frommer R, Safra T, *et al*: Olaparib maintenance therapy in patients with platinum-sensitive relapsed serous ovarian cancer: A preplanned retrospective analysis of outcomes by BRCA status in a randomised phase 2 trial. *Lancet Oncol* 15: 852-861, 2014.
39. Wooster R, Bignell G, Lancaster J, Swift S, Seal S, Mangion J, Collins N, Gregory S, Gumbs C and Micklem G: Identification of the breast cancer susceptibility gene BRCA2. *Nature* 378: 789-792, 1995.