

Differential immunohistochemical expression of DEC1, CK-1ε, and CD44 in oral atypical squamous epithelium and carcinoma *in situ*

FUYUKI SATO^{1,2}, UJJAL K. BHAWAL^{3,4}, SHOKO OSAKI², NAO SUGIYAMA²,
KOSUKE OIKAWA² and YASUTERU MURAGAKI²

¹Department of Diagnostic Pathology, Shizuoka Cancer Center, Sunto-gun, Shizuoka 411-8777; ²Department of Pathology, Wakayama Medical University School of Medicine, Wakayama 641-8509; ³Department of Biochemistry and Molecular Biology, Nihon University School of Dentistry at Matsudo, Chiba 271-8587, Japan; ⁴Department of Pharmacology, Saveetha Dental College, Saveetha Institute of Medical and Technical Sciences, Chennai, Tamil Nadu 600077, India

Received October 26, 2021; Accepted February 25, 2022

DOI: 10.3892/mmr.2022.12676

Abstract. Presence of nuclear atypia during histological investigation is often a cause of concern for pathologists while identifying tumor and non-tumor cells in a biopsy sample of oral mucosa. Nuclear atypia is observed in severe inflammation, ulcers and reactive changes. Therefore, additional methods, such as immunohistochemistry, may help precise diagnosis. When the atypia is suggestive of tumorous or reactive origin, the lesion is diagnosed as atypical squamous epithelium (ASE). When there is severe nuclear atypia in the mucosa, such as in disorders of nuclear polarity, large nuclei, and clear nucleolus, the lesion is diagnosed as carcinoma *in situ* (CIS). However, it is not easy to distinguish ASE and CIS using hematoxylin and eosin staining. The present study aimed to distinguish ASE from CIS using immunohistochemistry. A total of 32 biopsy samples of either ASE or CIS cases were selected and the level of casein kinase 1ε (CK-1ε), differentiated embryonic chondrocyte gene 1 (DEC1), proliferating cell nuclear antigen (PCNA) and CD44, which are four protein markers which have been previously linked to cancer progression, were analyzed. CK-1ε and CD44 expression was higher in CIS samples than in ASE samples. However, DEC1

expression was lower in CIS samples than in ASE samples. PCNA expression was not markedly different between the two groups. Additionally, it was found that DEC1-overexpressing cells had decreased levels of CK-1ε and CD44 compared with control cells, while CK-1ε-overexpressing cells had relatively unchanged levels of CD44, DEC1 and PCNA. These results suggested that DEC1 negatively regulates the expression of CK-1ε and CD44. Thus, DEC1, CK-1ε, and CD44 were identified as mechanistically linked and clinically relevant protein biomarkers, which could help distinguish ASE and CIS.

Introduction

Advanced oral squamous cell carcinoma (OSCC) is characterized by invasion of surrounding tissues, metastasis to lymph nodes, resistance to chemotherapy, and poor prognosis (1,2). Most OSCC cases develop from oral epithelial dysplasia (OED) and carcinoma *in situ* (CIS) (2,3). Clinically, the mass or ulcer is obtained from the tongue, gingiva, oral floor and buccal mucosa of the patients (1-4). Histologically, sampled tissue is diagnosed as atypical squamous epithelium (ASE), OED, CIS, or SCC, depending on the grade of nuclear atypia and stromal invasion (2,3,5). However, it is often difficult to determine ASE, OED, or CIS based on hematoxylin and eosin (H&E) findings alone (4-6). Therefore, immunohistochemistry may be helpful in such cases (4-6).

Casein kinase 1ε (CK-1ε) is an enzyme of the casein kinase family and regulates cell proliferation, migration, and circadian rhythm (7-9). The level of CK-1ε in ovarian cancer cells is higher than that in non-cancerous cells (10). Differentiated embryonic chondrocyte gene 1 (DEC1) is a basic helix-loop-helix transcription factor, which regulates inflammation, apoptosis, migration epithelial mesenchymal transition (EMT), cell differentiation, and circadian rhythm (11-16). It has been revealed that DEC1 is highly expressed in tumor cells compared with non-tumor cells of the cervical, pancreatic and oral lineages (12,13,15). Proliferating cell nuclear antigen (PCNA) is a nuclear marker of G1/S phase cell cycle regulation (17). It was recently demonstrated that differences in the localization of positive PCNA

Correspondence to: Dr Fuyuki Sato, Department of Diagnostic Pathology, Shizuoka Cancer Center, 1007 Shimonagakubo, Nagaizumi-cho, Sunto-gun, Shizuoka 411-8777, Japan
E-mail: f.sato@scchr.jp

Abbreviations: ASE, atypical squamous epithelium; CIS, carcinoma *in situ*; EMT, epithelial to mesenchymal transition; H&E, hematoxylin and eosin; OED, oral epithelial dysplasia; OSCC, oral squamous cell carcinoma; DEC1, differentiated embryonic chondrocyte gene 1; CK-1ε, casein kinase 1ε; PCNA, proliferating cell nuclear antigen

Key words: atypical squamous epithelium, carcinoma *in situ*, DEC1, CK-1ε, PCNA, CD44

staining may distinguish between conventional squamous cell carcinoma and basaloid squamous cell carcinoma (4). CD44 is a known cancer stem cell marker that regulates cell proliferation and migration and is highly expressed in dysplasia and OSCC compared with non-tumor cells (18-20). However, this has not been revealed in ASE and CIS. The present study aimed to immunohistochemically examine the expression levels of CK-1 ϵ , DEC1, PCNA and CD44 in biopsy samples of ASE and CIS.

Materials and methods

Tissue preparation. Histological biopsy specimens between December 2012 and December 2018 were retrieved from the archives of the Department of Diagnostic Pathology of Wakayama Medical University (Wakayama, Japan) according to the guidelines of the Japanese Society of Pathology. The present study was approved (approval no. 1715) by the Research Ethics Committee of Wakayama Medical University and histological specimens were retrieved from Wakayama Medical University hospital archives. Oral informed consents were provided by all patients for the use of their tissues.

A total of 20 cases of ASE and 12 cases of CIS were selected. Diagnoses were performed by at least two pathologists. In the present study, ASE tissues with or without inflammatory and benign lesions were used. CIS with obvious nuclear atypia was used but invasive OSCC was not included. Clinical and histological information are presented in Table I. The percentage of intensity score was calculated using Microsoft excel.

Immunohistochemistry. CK-1 ϵ , DEC1, PCNA and CD44 expression levels in ASE and CIS tissues were profiled using a Discovery Auto-Stainer with automated protocols (software Nex-ES v10.6) (Ventana Medical Systems, Inc.; Roche Diagnostics) as previously described (4).

Cell culture and treatment. CA9-22 cells (cat. no. JCRB0625) were obtained from the Japanese Cancer Research Resources Bank and used until passage five. CA9-22 cells stably overexpressing DEC1 (CA9-22DEC1) and control empty vector-transfected cells (CA9-22vector) were evaluated for stable cells as previously described (21). These cells were cultured in Dulbecco's modified Eagle's medium (Sigma-Aldrich; Merck KGaA) as previously described (4,21). Transient plasmid transfection of a FLAG-tagged CK-1 ϵ was performed using FuGENE HD (Promega Corporation) as previously described (22).

Western blotting. CA9-22 cells were lysed using M-PER lysis buffer (Thermo Fisher Scientific, Inc.) and protein concentration was determined by bicinchoninic acid (BCA) assay. 40 μ g of protein was loaded on 12.5% SDS-polyacrylamide gels. The separated proteins were subsequently transferred onto PVDF membranes, which were incubated with primary antibodies overnight at 4°C. The incubation with secondary antibodies was performed for 1 h at room temperature. Western blotting was performed as previously described (4). AE-9300 Ez capture MG (ATTO) was used to capture images. Three independent biological replicates were performed.

Antibodies. The following commercial antibodies were used: CK-1 ϵ (1:200, mouse monoclonal; cat. no. sc-373912; Santa

Cruz Biotechnology, Inc.), DEC1 (1:400; rabbit polyclonal; cat. no. NB100-1800; Novus Biologicals, LLC), PCNA (1:1,000; mouse monoclonal; cat. no. sc-56), HCAM (CD44; 1:200; mouse monoclonal; sc-7297; both from Santa Cruz Biotechnology, Inc.), FLAG (1:1,000; mouse monoclonal; cat. no. F3165) and actin (1:10,000; mouse monoclonal, A5441; both from Sigma-Aldrich; Merck KGaA). Anti-rabbit and mouse HRP IgG secondary antibodies (1:5,000; cat. nos. 17502 and 17601, respectively) were purchased from Immuno-Biological Laboratories, Co., Ltd.

Results

Histological features of ASE and CIS. Representative histological H&E-stained images for cases 1 and 2 of ASE, and 21 and 31 of CIS, respectively, are revealed in Fig. 1. Mild nuclear atypia was observed in the ASE samples, whereas severe nuclear atypia was observed in the CIS samples.

Immunohistochemical detection of CK-1 ϵ , DEC1, PCNA, and CD44 in ASE and CIS. Representative images of CK-1 ϵ and DEC1 immunoreactivities for cases 1 and 2 of ASE and 21 and 31 of CIS are shown in Fig. 2. A total of three grades (1, weak; 2, moderate; and 3, strong) of intensity were defined by immunohistochemistry. CK-1 ϵ was weakly expressed in the nuclei of ASE samples (100% with intensity levels 1-2), whereas it was strongly expressed in the nuclei of CIS samples (100% with intensity levels 2-3) (Tables I and II). By contrast, DEC1 was strongly expressed in ASE and weakly expressed in CIS. All ASE samples stained with DEC1 had an intensity of 2 or 3, while 88% of CIS samples stained with DEC1 had intensities of 1 or 2. Representative images of PCNA and CD44 immunoreactivities for cases 1 and 2 of ASE and 21 and 31 of CIS are presented in Fig. 3. PCNA was weakly and moderately expressed in the nucleus of ASE, and moderately and strongly expressed in the nucleus of CIS. Overall, 85% of the ASE samples stained with PCNA had intensities of 1 or 2, while 60% had an intensity of 2. Collectively, 100% of the CIS samples stained with PCNA had intensities of 2 and 3. Furthermore, 90% of ASE samples stained with CD44 had intensities of 1 and 2, while 84% of the CIS samples had intensities of 2 and 3.

DEC1 overexpression decreases the expression of CK-1 ϵ and CD44 in oral cancer cells. It was further examined whether DEC1 overexpression in CA9-22 cells (CA9-22DEC1) affected the levels of CK-1 ϵ and CD44. CA9-22-DEC1-overexpressing cells exhibited decreased expression of CK-1 ϵ and CD44 (Fig. 4). In addition, it was previously reported that DEC1 overexpression decreases the expression of PCNA (21). The transient overexpression of CK-1 ϵ was effective, but it had little effect on the expression of CD44, DEC1 and PCNA. The present study suggested immunohistochemical strategies for distinguishing between ASE and CIS in Fig. 5.

Discussion

In the present study, the expression of CK-1 ϵ , DEC1, PCNA, and CD44 was examined in ASE and CIS biopsy samples. It was previously reported that DEC1 expression was increased in invasive cancer cells compared with that in non-cancerous cells (13). Notably, DEC1 expression was lower in CIS than

Table I. Immunohistochemical detection of CK-1ε, DEC1, PCNA and CD44 in ASE and CIS.

Case	Age/Sex	Lesions	Diagnosis	CK-1ε	DEC1	PCNA	CD44
1	60/F	Tongue	ASE	1	3	2	1
2	55/M	Tongue	ASE	1	3	2	2
3	75/F	Tongue	ASE	1	2	1	1
4	62/M	Tongue	ASE	1	3	1	1
5	70/M	Tongue	ASE	1	2	2	1
6	67/F	Tongue	ASE	1	3	3	3
7	76/F	Tongue	ASE	1	3	3	1
8	28/F	Gingiva	ASE	1	2	1	1
9	69/F	Gingiva	ASE	1	2	1	1
10	65/F	Gingiva	ASE	1	3	1	1
11	58/F	Gingiva	ASE	1	3	2	1
12	59/F	Gingiva	ASE	1	3	2	1
13	77/F	Gingiva	ASE	1	3	2	1
14	84/F	Gingiva	ASE	2	2	2	3
15	74/M	Buccal	ASE	1	3	2	1
16	68/F	Buccal	ASE	1	2	2	2
17	74/M	Buccal	ASE	1	3	3	1
18	76/F	Buccal	ASE	1	3	2	2
19	77/F	Oral floor	ASE	1	3	2	1
20	54/F	Palate	ASE	2	3	2	1
21	67/M	Tongue	CIS	3	1	3	2
22	78/M	Tongue	CIS	3	3	2	2
23	68/M	Tongue	CIS	2	1	3	2
24	60/M	Tongue	CIS	3	1	3	3
25	55/F	Tongue	CIS	3	2	3	2
26	74/M	Gingiva	CIS	3	1	2	1
27	69/F	Gingiva	CIS	2	1	3	2
28	71/M	Gingiva	CIS	2	1	3	3
29	80/F	Buccal	CIS	2	1	2	3
30	69/F	Buccal	CIS	3	3	2	3
31	84/F	Palate	CIS	3	1	2	3
32	78/F	Palate	CIS	2	1	2	1

CK-1ε, DEC1, PCNA and CD44 intensity was classified as follows: 1, weak; 2, moderate; and 3, strong. CK-1ε, casein kinase 1ε; DEC1, differentiated embryonic chondrocyte gene 1; PCNA, proliferating cell nuclear antigen; ASE, atypical squamous epithelium; CIS, carcinoma *in situ*; F, female; M, male.

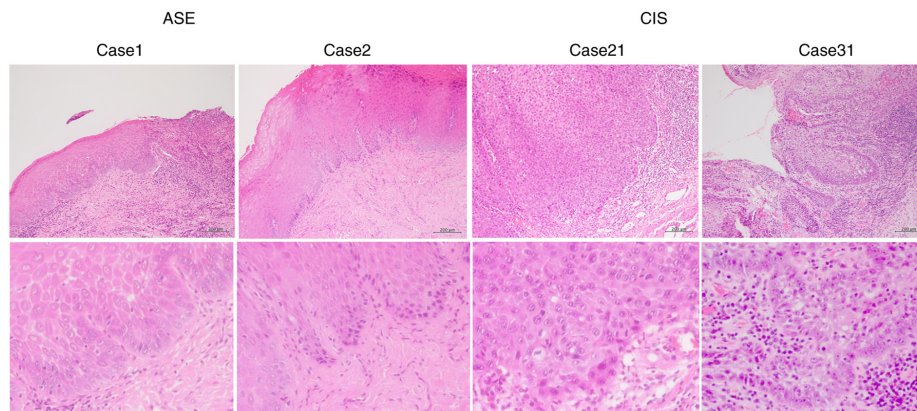

Figure 1. Histological features of ASE and CIS. Representative hematoxylin and eosin stain images of cases 1 and 2 of ASE and 21 and 31 of CIS. Top panel, x100 magnification. Bottom panel, x400 magnification. Scale bars, 200 μm. ASE, atypical squamous epithelium; CIS, carcinoma *in situ*.

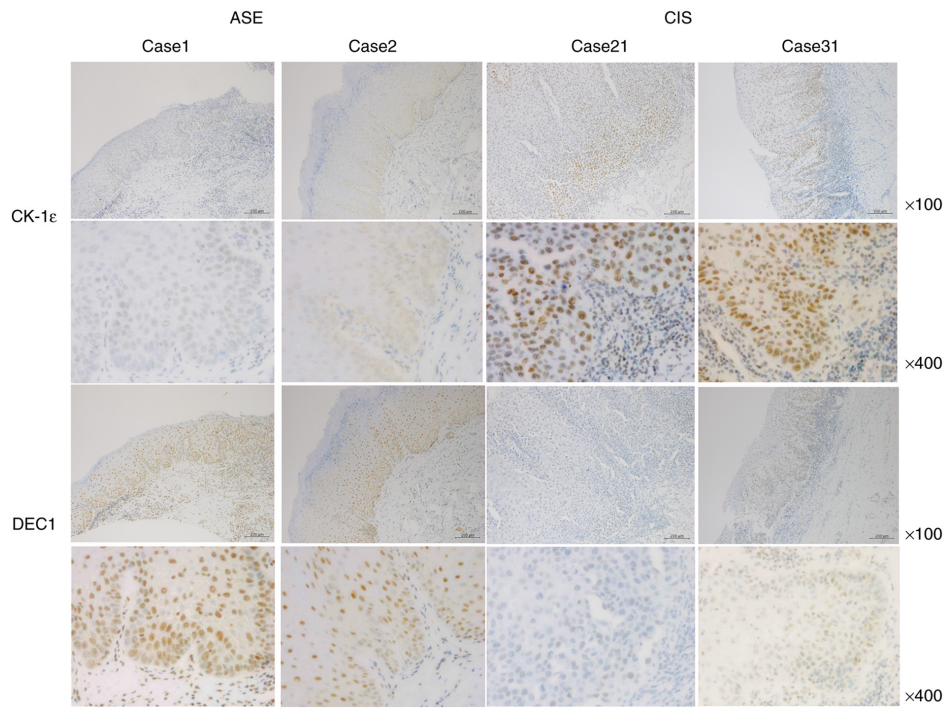

Figure 2. Immunoreactivities of CK-1 ϵ and DEC1 in ASE and CIS. Representative images for immunoreactivities of CK-1 ϵ and DEC1 in cases 1 and 2 of ASE and 21 and 31 of CIS. Top panel, x100 magnification. Bottom panel, x400 magnification. Scale bars, 200 μ m. CK-1 ϵ , casein kinase 1 ϵ ; DEC1, differentiated embryonic chondrocyte gene 1; ASE, atypical squamous epithelium; CIS, carcinoma *in situ*.

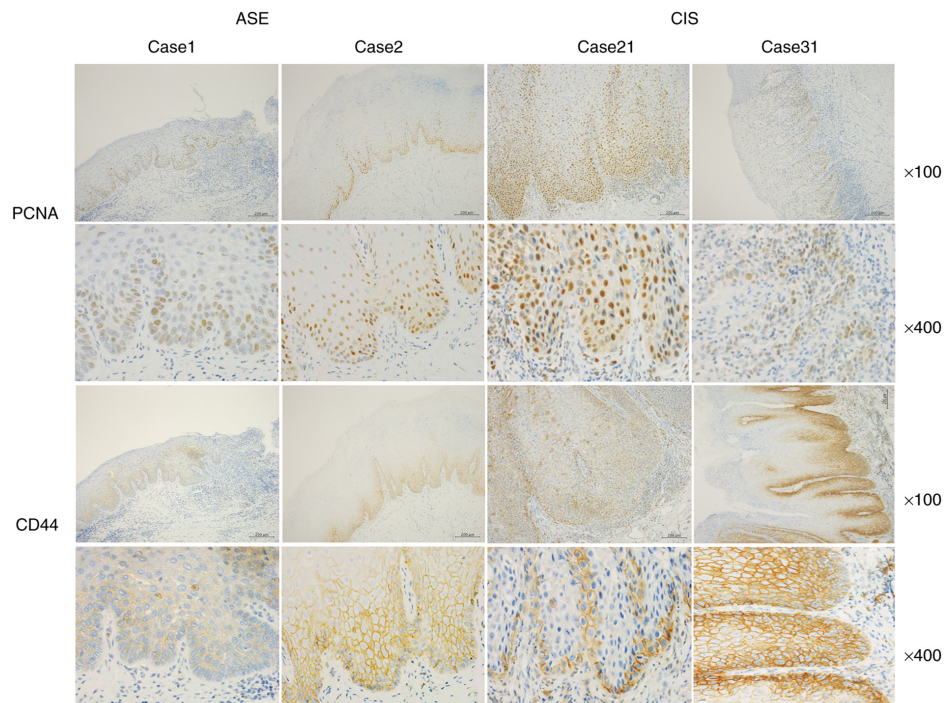

Figure 3. Immunoreactivities of PCNA and CD44 in ASE and CIS. Representative images for immunoreactivities of PCNA and CD44 in cases 1 and 2 of ASE and 21 and 31 of CIS. Top panel, x100 magnification. Bottom panel, x400 magnification. Scale bars, 200 μ m. PCNA, proliferating cell nuclear antigen; ASE, atypical squamous epithelium; CIS, carcinoma *in situ*.

in ASE samples. In addition, DEC1 was reported to be more highly expressed in spindle lesions of EMT than in conventional invasive lesions (12,15). Although DEC1 expression was lower in CIS compared with ASE samples, invasive processes such as EMT from CIS may induce DEC1

expression. It is well known that transforming growth factor beta (TGF β) induces EMT and DEC1 expression in various cancer cells (15,23-27). Consistent with this finding, DEC1 expression was higher in ASE and invasive OSCC samples than that in CIS samples (12,13,15).

Table II. Percentage of intensity score of CK-1ε, DEC1, PCNA and CD44 in ASE and CIS.

Intensity	CK-1ε (%)	DEC1 (%)	PCNA (%)	CD44 (%)
ASE				
1	90	0	25	75
2	10	30	60	15
3	0	70	15	10
CIS				
1	0	75	0	16
2	42	8	50	42
3	58	17	50	42

CK-1ε, casein kinase 1ε; DEC1, differentiated embryonic chondrocyte gene 1; PCNA, proliferating cell nuclear antigen; ASE, atypical squamous epithelium; CIS, carcinoma *in situ*.

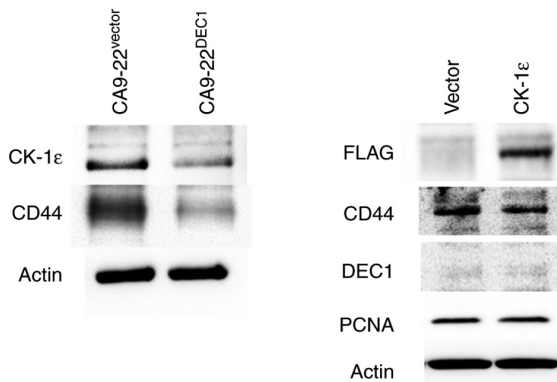

Figure 4. DEC1 overexpression decreases the expression of CK-1ε and CD44 in oral cancer CA9-22 cells. Representative western blots of CK-1ε, CD44, and actin in cells with a control vector or cells stably overexpressing DEC1 (left panel). Representative western blots of FLAG, CD44, DEC1, PCNA and actin in cells expressing control vector or cells transiently overexpressing CK-1ε. DEC1, differentiated embryonic chondrocyte gene 1; CK-1ε, casein kinase 1ε; PCNA, proliferating cell nuclear antigen.

It has been reported that DEC1 promotes tumor progression, EMT, metastasis, and anti-apoptotic activity via hypoxia-inducible factor-1α, TGFβ and SMAD3 (14,21). CD44 promotes tumor proliferation, invasion and anti-apoptotic functions (28). DEC1 negatively regulates the expression of stem cell markers SOX2 and c-MYC in cervical cancer cells (12). Consistent with this, it was observed that the cancer stem cell marker CD44 was decreased in CA9-22-DEC1-overexpressing cells. In addition, opposite expression patterns of DEC1 and CD44 were observed in ASE and CIS samples. These results suggested that DEC1 negatively regulated CD44 expression, although both the expression levels of DEC1 and CD44 were higher in invasive cancer cells. DEC1 regulates target genes by binding E-boxes and spl sites (14,16,22). Notably, overexpression of circadian clock gene Period2 (*PER2*) decreased CD44 expression in lung cancer cells (29). Since DEC1 negatively regulates *PER2* through E-boxes (14,16), it is possible that DEC1 regulates CD44 via E-boxes. It was hypothesized that DEC1 suppresses CD44 expression to slow the invasive progression of OSCC. Future

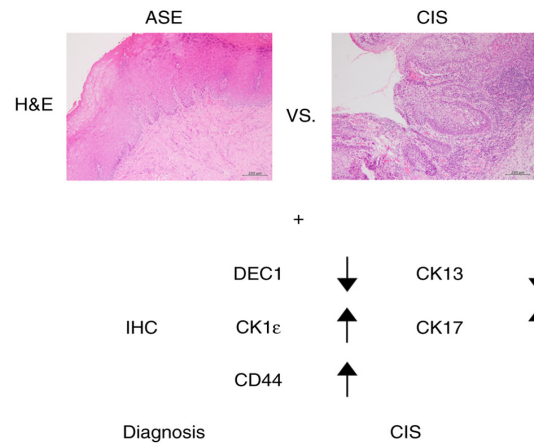

Figure 5. Pathological differentiation of ASE and CIS. Immunohistochemical findings of CK13, CK17, DEC1, CK-1ε and CD44 may help distinguish between ASE and CIS. A diagnosis of CIS using IHC is indicated by decreased expression of CK13 and DEC1 and increased expression of CK17, CK-1ε and CD44. ASE, atypical squamous epithelium; CIS, carcinoma *in situ*; DEC1, differentiated embryonic chondrocyte gene 1; CK-1ε, casein kinase 1ε; IHC, immunohistochemistry; H&E, hematoxylin and eosin staining.

studies are required to clarify how DEC1 regulates CD44. It was revealed that CK-1ε expression is similar to that of CD44. Low expression levels of CK-1ε have been associated with poor prognosis in advanced OSCC (30). These previous results suggested that CK-1ε expression is inversely correlated with DEC1 in CIS and in invasive OSCC. Therefore, DEC1 negatively regulates CK-1ε. In the present study, no marked changes in PCNA were identified in ASE and CIS. However, it was observed that DEC1 overexpression decreased the PCNA expression in CA9-22 cells, as previously described (21). It was hypothesized that DEC1 negatively regulates PCNA in invasive OSCC but not in CIS. Clarification on how these molecules functionally regulate ASE and CIS, using a mouse model, is warranted in future studies.

CK13 and CK17 have been previously used to distinguish between ASE and CIS (1,6). In CIS, the expression of CK13 is decreased whereas that of CK17 is increased. The use of additional immunohistochemical markers such as CK-1ε, DEC1, CD44, CK13 and CK17 is suggested to distinguish ASE and CIS. However, changes in these immunohistochemical markers are often observed upon severe inflammation, such as in active ulcers and in ASE. Furthermore, the usefulness of biopsies to distinguish between ASE and CIS is limited since ASE occasionally exhibits severe nuclear atypia. Therefore, the difference between ASE and CIS should be clarified using resected samples. Another limitation was the small sample size and the absence of statistical analysis to quantify results in the present study. As a result, a larger number of samples needs to be examined in future studies.

Acknowledgements

Not applicable.

Funding

The present study was supported by JSPS KAKENHI (grant no. 16K09624).

Availability of data and materials

The datasets used and/or analyzed during the current study are available from the corresponding author on reasonable request.

Authors' contributions

FS performed experiments, pathological diagnosis and wrote the draft of the manuscript. SO and NS performed immunohistochemistry and western blotting. FS, SO and NS confirmed the authenticity of all the raw data. YM checked pathological diagnosis. UKB and KO helped acquisition of data and interpretation of data. UKB, KO and YM revised the manuscript. All authors read and approved the final manuscript.

Ethics approval and consent to participate

The present study was approved (approval no. 1715) by the Research Ethics Committee of Wakayama Medical University (Wakayama, Japan) and histological specimens were retrieved from Wakayama Medical University hospital archives. Oral informed consents were provided by all patients for the use of their tissues.

Patient consent for publication

Not applicable.

Competing interests

The authors declare that they have no competing interests.

References

- Ikeda M, Shima K, Kondo T and Semba I: Atypical immunohistochemical patterns can complement the histopathological diagnosis of oral premalignant lesions. *J Oral Biosci* 62: 93-98, 2020.
- Speight PM and Farthing PM: The pathology of oral cancer. *Br Dent J* 225: 841-847, 2018.
- Brouns E, Baart J, Karagozoglu Kh, Aartman I, Bloemena E and van der Waal I: Malignant transformation of oral leukoplakia in a well-defined cohort of 144 patients. *Oral Dis* 20: e19-e24, 2014.
- Sato F, Bhawal UK, Tojyo I, Fujita S, Murata SI and Muragaki Y: Differential expression of claudin-4, occludin, SOX2 and proliferating cell nuclear antigen between basaloid squamous cell carcinoma and squamous cell carcinoma. *Mol Med Rep* 20: 1977-1985, 2019.
- Odell E, Kujan O, Warnakulasuriya S and Sloan P: Oral epithelial dysplasia: Recognition, grading and clinical significance. *Oral Dis* 27: 947-976, 2021.
- Nobusawa A, Sano T, Negishi A, Yokoo S and Oyama T: Immunohistochemical staining patterns of cytokeratins 13, 14, and 17 in oral epithelial dysplasia including orthokeratotic dysplasia. *Pathol Int* 64: 20-27, 2014.
- Fish KJ, Cegielska A, Getman ME, Landes GM and Virshup DM: Isolation and characterization of human casein kinase I epsilon (CKI), a novel member of the CKI gene family. *J Biol Chem* 270: 14875-14883, 1995.
- Lee C, Etchegaray JP, Cagampang FR, Loudon AS and Reppert SM: Posttranslational mechanisms regulate the mammalian circadian clock. *Cell* 107: 855-867, 2001.
- Wang Z, Zhou L, Wang Y, Peng Q, Li H, Zhang X, Su Z, Song J, Sun Q, Sayed S, *et al*: The CK1δ/ε-AES axis regulates tumorigenesis and metastasis in colorectal cancer. *Theranostics* 11: 4421-4435, 2021.
- Rodriguez N, Yang J, Hasselblatt K, Liu S, Zhou Y, Rauh-Hain JA, Ng SK, Choi PW, Fong WP, Agar NY, *et al*: Casein kinase I epsilon interacts with mitochondrial proteins for the growth and survival of human ovarian cancer cells. *EMBO Mol Med* 4: 952-963, 2012.
- Wang X, Sato F, Tanimoto K, Rajeshwaran N, Thangavelu L, Makishima M and Bhawal UK: The potential roles of Dec1 and Dec2 in Periodontal inflammation. *Int J Mol Sci* 22: 10349, 2021.
- Sato F, Bhawal UK, Sugiyama N, Osaki S, Oikawa K and Muragaki Y: Potential role of DEC1 in cervical cancer cells involving overexpression and apoptosis. *Clocks Sleep* 2: 26-38, 2020.
- Bhawal UK, Sato F, Arakawa Y, Fujimoto K, Kawamoto T, Tanimoto K, Ito Y, Sasahira T, Sakurai T, Kobayashi M, *et al*: Basic helix-loop-helix transcription factor DEC1 negatively regulates cyclin D1. *J Pathol* 224: 420-429, 2011.
- Sato F, Bhawal UK, Yoshimura T and Muragaki Y: DEC1 and DEC2 crosstalk between circadian rhythm and tumor progression. *J Cancer* 7: 153-159, 2016.
- Wu Y, Sato F, Yamada T, Bhawal UK, Kawamoto T, Fujimoto K, Noshiro M, Seino H, Morohashi S, Hakamada K, *et al*: The BHLH transcription factor DEC1 plays an important role in the epithelial-mesenchymal transition of pancreatic cancer. *Int J Oncol* 41: 1337-1346, 2012.
- Honma S, Kawamoto T, Takagi Y, Fujimoto K, Sato F, Noshiro M, Kato Y and Honma K: Dec1 and Dec2 are regulators of the mammalian molecular clock. *Nature* 419: 841-844, 2002.
- Tsai ST and Jin YT: Proliferating cell nuclear antigen (PCNA) expression in oral squamous cell carcinomas. *J Oral Pathol Med* 24: 313-315, 1995.
- Yu SS and Cirillo N: The molecular markers of cancer stem cells in head and neck tumors. *J Cell Physiol* 235: 65-73, 2020.
- Bourguignon LYW, Earle C and Shiina M: Activation of matrix hyaluronan-mediated CD44 signaling, epigenetic regulation and chemoresistance in head and neck cancer stem cells. *Int J Mol Sci* 18: 1849, 2017.
- Ghazi N, Saghravanian N, Taghi Shakeri M and Jamali M: Evaluation of CD44 and TGF-β expression in oral carcinogenesis. *J Dent (Shiraz)* 22: 33-40, 2021.
- Sato F, Otsuka T, Kohsaka A, Le HT, Bhawal UK and Muragaki Y: Smad3 suppresses epithelial cell migration and proliferation via the clock gene Dec1, which negatively regulates the expression of clock genes Dec2 and Per1. *Am J Pathol* 189: 773-783, 2019.
- Sato F, Muragaki Y and Zhang Y: DEC1 negatively regulates AMPK activity via LKB1. *Biochem Biophys Res Commun* 467: 711-716, 2015.
- Ooshima A, Park J and Kim SJ: Phosphorylation status at Smad3 linker region modulates transforming growth factor-β-induced epithelial-mesenchymal transition and cancer progression. *Cancer Sci* 110: 481-488, 2019.
- Roberts AB, Tian F, Byfield SD, Stuelten C, Ooshima A, Saika S and Flanders KC: Smad3 is key to TGF-beta-mediated epithelial-to-mesenchymal transition, fibrosis, tumor suppression and metastasis. *Cytokine Growth Factor Rev* 17: 19-27, 2006.
- Kon N, Hirota T, Kawamoto T, Kato Y, Tsubota T and Fukada Y: Activation of TGF-beta/activin signalling resets the circadian clock through rapid induction of Dec1 transcripts. *Nat Cell Biol* 10: 1463-1469, 2008.
- Ehata S, Hanyu A, Hayashi M, Aburatani H, Kato Y, Fujime M, Saitoh M, Miyazawa K, Imamura T and Miyazono K: Transforming growth factor-beta promotes survival of mammary carcinoma cells through induction of antiapoptotic transcription factor DEC1. *Cancer Res* 67: 9694-9703, 2007.
- Zawel L, Yu J, Torrance CJ, Markowitz S, Kinzler KW, Vogelstein B and Zhou S: DEC1 is a downstream target of TGF-beta with sequence-specific transcriptional repressor activities. *Proc Natl Acad Sci USA* 99: 2848-2853, 2002.
- Guo Q, Yang C and Gao F: The state of CD44 activation in cancer progression and therapeutic targeting. *FEBS J*: Sep 3, 2021 (Epub ahead of print).
- Xiang R, Cui Y, Wang Y, Xie T, Yang X, Wang Z, Li J and Li Q: Circadian clock gene Per2 downregulation in non-small cell lung cancer is associated with tumour progression and metastasis. *Oncol Rep* 40: 3040-3048, 2018.
- Lin SH, Lin YM, Yeh CM, Chen CJ, Chen MW, Hung HF, Yeh KT and Yang SF: Casein kinase I epsilon expression predicts poorer prognosis in low T-stage oral cancer patients. *Int J Mol Sci* 15: 2876-2891, 2014.



This work is licensed under a Creative Commons Attribution-NonCommercial-NoDerivatives 4.0 International (CC BY-NC-ND 4.0) License.