

A clinical study of cytokine-induced killer cells for the treatment of refractory lymphoma

ZHI GUO*, HAO LIU*, XUE-PENG HE, XIAO-HUA TAN, YAN ZHOU,
XIA CHEN, YU-JIE SHI, XIAO-DONG LIU and HUI-REN CHEN

Department of Hematology, Beijing Military General Hospital, The Affiliated
Hospital of Anhui Medical University, Beijing, P.R. China

Received November 2, 2010; Accepted February 28, 2011

DOI: 10.3892/ol.2011.269

Abstract. Cytokine-induced killer (CIK) cell therapy, an adoptive T-cell immunotherapy, has been reported to be a safe and effective mode of treatment for patients with metastatic diseases, lymphoma and acute leukaemia. To investigate the clinical efficacy of cytokine-induced killer cells for the treatment of refractory lymphoma, the present clinical study was conducted. A total of 8 male patients with a mean age of 41 years (range 22-65) who were pathologically diagnosed with malignant lymphoma (Hodgkin's disease, 2 and non-Hodgkin's lymphoma, 6) were enrolled. CIK cells were expanded by priming with IFN- γ , monoclonal antibody (mAb) to CD3 and IL-1 α , followed by the addition of IL-2 the following day using peripheral blood mononuclear cells (PBMCs) of the 8 male patients. The CIK cells were then transfused back to the patients as treatment. On day 13, the CIK cell count reached $7-18 \times 10^9$ (mean, 12.7×10^9), a 44- to 140-fold increase (mean, 98-fold). The average percentage of cells expressing CD3⁺, CD4⁺, CD8⁺ and CD3⁺CD56⁺ were also increased from 50.9 ± 3.5 , 29.9 ± 1.7 , 41.3 ± 3.2 , $1.6 \pm 0.2\%$ to 90.2 ± 1.6 , 40.6 ± 5.5 , 52.8 ± 4.9 and $33.1 \pm 4.0\%$, respectively. Patients showed measurable radiographic tumor reduction, increased T-cell subset levels, and relief of symptoms after treatment. No severe toxicity or side effects were reported. CIK cells developed by this culture method have a high *in vitro* proliferation rate and tumor-killing capacity. In conclusion, CIK cell treatment of patients with malignant lymphoma achieves effective clinical responses, causing few side effects.

Introduction

High-dose chemotherapy with autologous hematopoietic stem cell transplantation has been the cornerstone of salvage therapy for patients with relapsed or refractory lymphoid malignancies. However, this method has limited applications. Recently, alternative treatment strategies such as immunotherapeutic interventions, which activate autologous effector cells to identify and kill tumor targets have been explored.

Cytokine-induced killer (CIK) cell therapy, a novel T-cell adoptive immunotherapy, was first introduced by Schmidt-Wolf *et al*, in 1991, where CIK cells were developed by growing peripheral blood mononuclear cells in the presence of interferon (IFN)- γ , anti-CD3 mAb, and interleukin (IL)-2 (1). Since then, the development of CIK cell adoptive immunotherapy for the treatment of malignant diseases has received considerable attention. CIK cells are *ex vivo* activated and expanded CD8⁺ natural killer T cells that have been shown to have anti-tumor activity (2,3). CIK cells are thought to have high cytotoxic activity against lymphoma cells, while exhibiting little toxicity against a subset of normal human hematopoietic precursor cells. Preclinical studies have shown that the adoptive transfer of CIK cells significantly reduces tumor burden and improves survival in hematological malignancies and solid tumors in mouse models (4). In clinical studies, autologous CIK cell therapy was found to ameliorate the symptoms of patients with primary hepatocellular carcinoma, rhabdomyosarcoma and renal cancer, and no severe side effects were found (5-7). CIK cells have been found to reduce acquisition of homing molecules required for the entry of cells into inflamed graft-versus-host disease (GVHD) target organs, causing GVHD (8). CIK cells can also be an alternative to bulk donor lymphocyte infusion (DLI) (9).

In a previous study, the culture method for cytokine-induced killer cells was investigated using CD3 mAb, IL-2, IFN- γ and IL-1 α *in vitro* (3). Results of that study showed that CIK cells developed by PMBCs, collected from patients with refractory lymphoma, possessed the ability to achieve a high proliferation rate, and the immunophenotype of the cells indicated strong antitumor activities.

In this study, CIK cells were developed under good manufacturing practice (GMP) laboratory conditions and were transfused back to the patients for treatment. The CIK cell

Correspondence to: Dr Zhi Guo, Department of Hematology, Beijing Military General Hospital, Dongcheng, Beijing 100700, P.R. China
E-mail: lhg2010@yahoo.com.cn

*Contributed equally

Key words: cytokine-induced killer cells, malignant lymphoma, adoptive immune therapy

Table I. General conditions of the patients.

Pt. no.	Age (years)	Gender	ECOG performance status	Pathological type	Stage	Extranodal organ involvement	Tumor (>10 cm)	Chemotherapy (x no. of cycles)	Other treatment	Response	Clinical course (months)
1	22	M	0	HL MC	IVB	Lung, spleen, marrow	0	ABVD x6 MOPP x3	Interferon	NR	18
2	26	M	1	HL NS	IVB	Lung, thoracic-abdominal wall, marrow	0	ABVD x4 MOPP x3	Radiotherapy	NR	16
3	36	M	1	NHL DLBCL	IVA	Liver, spleen, pancreas, marrow	0	CHOP x3 DICE x3	MabThera	NR	10
4	39	M	2	NHL ALXL	IVB	Liver, spleen, marrow	0	CHOP x3 CHOEP x3 DICE x2	Radiotherapy	NR	12
5	41	M	1	NHL SMZL	IVB	Liver, spleen, pancreas, thoracic wall, marrow	0	CHOP x5 ESHAP x3 DICE x3	MabThera	NR	35
6	45	M	0	NHL DLBCL	IVB	Lung, liver	0	CHOP x3 ESHAP x2 DICE x1	Interferon	NR	12
7	55	M	4	NHL ALXL	IVB	Lung, thoracic-abdominal wall, marrow	1	BCHOP x3 ESHAP x2 DICE x2	Radiotherapy	NR	13
8	65	M	3	NHL MCL	IVA	Lung, pancreas, liver, marrow	0	CHOP x3 DICE x3	MabThera	NR	12

M, male; HL, Hodgkin's lymphoma; NHL, non-Hodgkin's lymphoma; MC, mixed cellularity; NS, nodular sclerosis; DLBCL, diffuse large B-cell lymphoma; SMZL, splenic marginal zone lymphoma; MCL, mantle cell lymphoma; NR, no response.

count and phenotype was investigated, and the clinical efficacy on patients was also measured.

Materials and methods

Patients. A total of 8 male patients with a mean age of 41 years (range 22-65), who were pathologically diagnosed with malignant lymphoma (Hodgkin's disease, 2 and non-Hodgkin's lymphoma, 6) and admitted to the Beijing Military Hospital from September 2006 to December 2009, were treated. The patients signed an informed consent approved by the Beijing Ethics Commission. Patients had involvement of at least 2-3 extranodal organs at onset. ABVD, CHOP, MINI, ESHAP, DICE and VIP chemotherapy for 6-10 cycles were administered without remission (Table I).

Peripheral blood mononuclear cell collection and separation. Peripheral blood (5-6 l) of each patient was circulated, and 50-100 ml peripheral blood mononuclear cell (PBMCs) concentrates were collected using a CS3000 Plus blood cell separator. We purified the PBMC concentrates with equal amounts of Ficoll-Paque Plus, centrifuged at 2,000 rpm for 20 min at room temperature, and then mixed with sterile saline, centrifuged at 1,500 rpm for 5 min at 4°C.

CIK cell culture and count. Subject to GMP laboratory conditions, $0.6-1.2 \times 10^{10}$ PBMCs were obtained from each patient and among these $1-2 \times 10^8$ CD3⁺CD56⁺ were effector cells. PBMC concentrates were cultured in 10% AB serum/RPMI-1640 with a cell concentration of $1-3 \times 10^6$ /ml at 37°C and 5% CO₂ in culture bags. Anti-CD3 mAb (100 ng/ml), recombinant human IL-1α (100 U/ml) and recombinant human IFN-γ (1,000 U/ml) were added on day 1. Recombinant human IL-2 (300 U/ml) was added on day 2. Culture solution was changed every 3 days, and recombinant IL-2 and recombinant IFN-γ were added to maintain its concentration. The cell survival rate was evaluated by trypan blue staining on days 1, 4, 7, 10 and 13 of culture. In accordance with the ideal conditions for adoptive cellular immunotherapy, after 10-13 days, with cell viability >70%, CD3⁺CD56⁺ NKT >30%, CD3⁺ CD8⁺ T cells >30%, bacterial and fungal cultures negative, the cells were subsequently harvested.

CIK cell phenotype analysis. Phenotypic analysis of the CIK cells was achieved by using fluorescein-labeled monoclonal antibodies to CD3⁺ and CD16⁺ and phycoerythrin-labeled antibodies to CD56⁺, CD4⁺ and CD8⁺. Cells were incubated with antibodies for 30 min at 4°C. The immunophenotype of the PBMCs was also analyzed as a comparison.

CIK cell transfusion. The CIK cells were diluted with 100 ml saline and transfused back to the patients, 1/3 to 4 fractions at a time, once every 2-3 days. The cell count at each transfusion was >10⁹. Deproteinized nutrition cell extract of calf blood and >2,000 ml fluid were administered following transfusion.

CIK cell treatment. During every course of treatment, CIK cells were infused 2-5 times. Each time the number of infused cells was not <10⁹, and the total number of cells per

Table II. CD3⁺CD56⁺ effector cell count (x10⁸) at different culture times.

Sample no.	Day 1	Day 4	Day 7	Day 10	Day 13
1	1.5	4.5	7.3	45	180
2	1.2	3.7	6.9	35	130
3	1.8	3.4	5.1	38	160
4	1.0	2.8	4.6	32	140
5	1.4	2.9	5.6	36	130
6	1.6	2.6	4.3	30	70
7	1.2	2.8	4.6	33	120
8	1.2	1.9	3.8	28	90
Average	1.3±0.3	3.0±0.8	5.2±1.3	34.6±5.3	127.5±35.3

Table III. Immunophenotype of the 8 samples before and after culture.

Sample no.	CD3 ⁺		CD4 ⁺		CD8 ⁺		CD3 ⁺ CD56 ⁺	
	Culture Before	Culture After	Culture Before	Culture After	Culture Before	Culture After	Culture Before	Culture After
1	45.9	90.2	31.2	42.5	41.9	58.3	1.8	38.8
2	54.2	90.4	29.4	41.3	40.1	57.2	1.7	32.6
3	51.6	89.6	33.2	39.5	38.8	52.8	1.5	36.6
4	49.9	91.2	27.8	32.2	45.5	57.4	1.3	32.1
5	56.3	88.6	30.1	47.1	36.6	46.3	1.5	28.8
6	48.7	92.3	28.8	35.5	45.1	51.5	2.1	27.5
7	53.2	91.6	28.6	34.8	38.9	45.4	1.8	36.7
8	47.6	87.6	30.6	46.6	43.5	53.8	1.6	31.4

treatment was >5x10⁹. Indomethacin (25 mg, oral) or phen-
ergan (25 mg, intramuscular injection) was administered
to the patients 30 min before treatment to prevent adverse
reactions. Saline infusion was administered 2 h prior to cell
transfusion, to ensure smooth fluid pipe flow. In the first
year, the treatment of CIK cells should be repeated every
3-6 months, while in the second year treatment can be
repeated every 6 months. After that, the CIK therapy should
be performed once every year.

Main outcome measures. According to the Cheson criteria,
the response criteria were: complete response (CR), partial
response (PR), no response (NR) and progression of disease
(PD). Primary clinical effect assessment included radio-
graphic images (CT/ECT/PETCT); secondary clinical effect
evaluation included T-cell subsets, biochemical, hemogram,
bone marrow morphology test and clinical symptoms; and
safety assessment included side effects, mortality rate and
complications.

Statistical analysis. Data were analyzed using SPSS 13.0 soft-
ware (SPSS, Chicago, IL, USA). The results were expressed
as mean ± SD. A complete randomized analysis of variance
was used to compare differences among groups. P<0.05 was
considered to be statistically significant.

Results

CIK count. The total CIK cell count was 7-18x10⁹
(median 12.7x10⁹). The absolute count was increased 44-
to 140-times (median 98) compared to the previous culture. The
survival rate evaluated by trypan blue staining was >90%
(Table II).

CIK phenotype. The average count of the CD3⁺, CD4⁺,
CD8⁺ and CD3⁺CD56⁺ cells for the 8 samples was increased
to 90.2±1.6, 40.6±5.5, 52.8±4.9 and 33.1±4.0% on day 13
(Table II), compared to 50.9±3.5, 29.9±1.7, 41.3±3.2 and
1.6±0.2% before culture. CD3⁺CD56⁺ cells consisted of 2%
of the PBMCs before culture, and the percentage increased to
8.4% on day 7, reaching 40-50% on day 13. Considering the
total proliferation rate of CIK cells, the absolute number for
this type of cell was multiplied hundreds of times (Table III).

Measurement of the clinical effect. Radiographic images of
the patients included positron emission tomography-computed
tomography (PET-CT), emission computed tomography
(ECT) or computerized tomography (CT) one month before
and after treatment. Metastasis in the liver, spleen, pancre-
atic tail, abdominal aorta, and bone marrow of one case
(SMZL) was eradicated, and the other 2 cases (DLBCL,

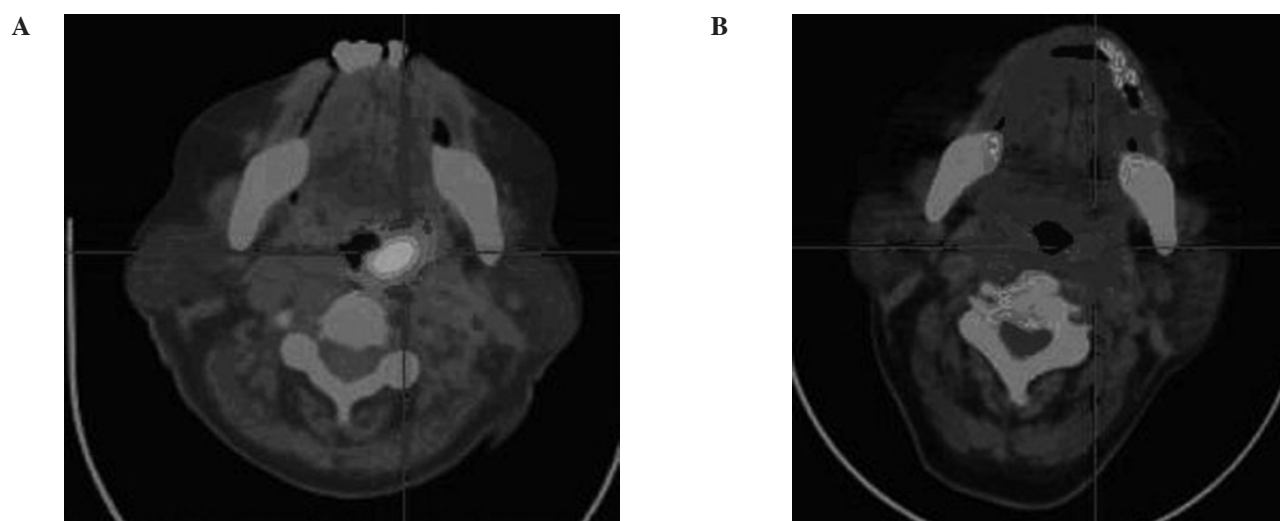

Figure 1. (A) PET-CT image of a patient (male, NHL DLBCL) showing metastasis of the posterior wall of the pharynx prior to treatment. (B) PET-CT image of the same patient (male, NHL DLBCL) showing metastasis of the posterior wall of the pharynx which was totally eradicated following treatment.

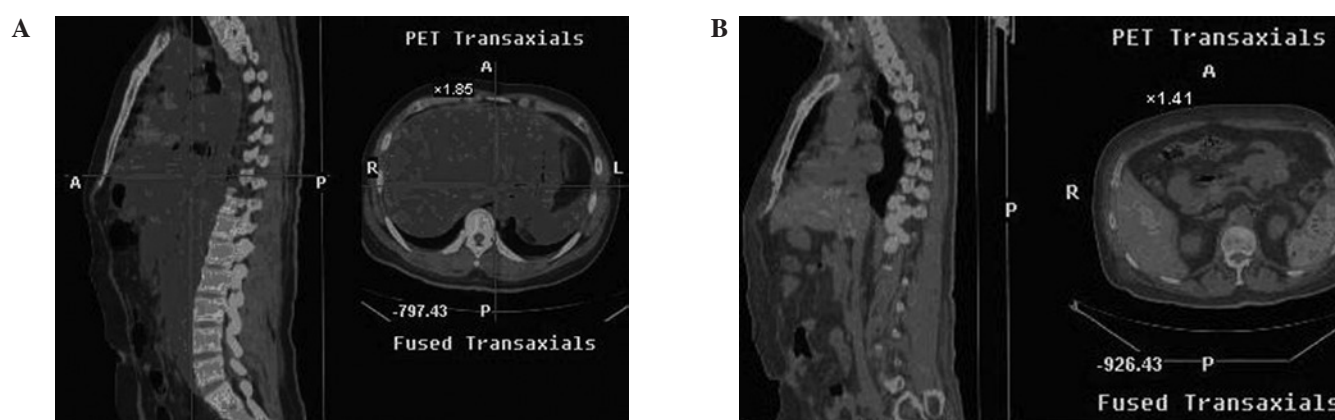

Figure 2. (A) PET-CT image of a patient (male, NHL, SMZL) showing extranodal involvement prior to treatment. (B) PET-CT image of the same patient (male, NHL, SMZL) showing extranodal involvement which was almost eradicated following treatment.

MC) also showed measurable radiographic tumor reduction of the metastases in the lung, liver, and spleen. Other cases also showed tumor reduction (Fig. 1A, the hypermetabolic area prior to CIK treatment as shown in PET-CT; Fig. 1B, following CIK treatment, the hypermetabolic area of the same patient showing measurable radiographic tumor reduction) (Fig. 2A, liver metastasis prior to treatment as shown in PET-CT; Fig. 2B, the metastasis of liver in the same patient following treatment).

T-cell subsets. T-cell subsets were determined when the nucleated cells of the patients were sampled 1 week prior to and after the administration of CIK cell transfusion.

The ratio of CD3⁺, CD4⁺ and CD8⁺ cells in the peripheral blood cells in the 8 male patients improved significantly following CIK cell transfusion ($P < 0.05$) (Table IV).

Bone marrow examination. Patients with bone marrow infiltration had reevaluation of the bone marrow after treatment. The lymphoma cells in the bone marrow of 1 case (SMZL) achieved complete remission compared to 16% before treat-

ment. Other cases also showed reduced levels of lymphoma cells in the bone marrow.

Results of biochemical and hemogram tests of the patients before and after the treatment indicated that the CIK therapy had little toxicity (Table V).

Side effects associated with the CIK treatment. During and after CIK cell transfusion, all of the 8 patients had varying degrees of fever, usually occurring 1-2 h after the transfusion which lasted for ~8-15 h. The temperatures were ~38°C. Some patients also developed sustainable low heat one week after treatment. Analgesics were administered. The fever was considered to be the result of metabolic syndrome. One patient developed headache, nausea and vomiting while 2 patients exhibited irritation, which disappeared after treatment withdrawal. None of the patients experienced skin allergies, itching, tachycardia, liver and kidney failure or other adverse reactions.

Complications and symptoms. No incidents of any significant complications following CIK cell transfusion were noted.

Table IV. The ratio of CD3⁺, CD4⁺ and CD8⁺ cells in the peripheral blood cells of the 8 patients.

	CD3 ⁺	CD4 ⁺	CD8 ⁺	CD4 ⁺ /CD8 ⁺
Before treatment	61.8±5.6	28.1±5.2	30.0±9.5	0.8±0.5
After treatment	69.8±6.2	32.1±5.6	32.5±11.5	1.0±0.4

Table V. General conditions of the patients after treatment.

Pt. no.	Age (years)	Gender	ECOG Performance status	Extra-organ involvement	Tumor	CIK transfusion times/cycle (cell count/cycle x10 ⁹)	Cell count (x10 ⁹)	Cycles	Response
1	22	M	0	None	0	3 (6,8,4)	18	1	PR
2	26	M	0	Lung, bone marrow Thoracic-abdominal wall	0	3 (5,5,3)	13	1	PR
3	36	M	0	Liver, bone marrow	0	3 (5,6,5)	16	1	PR
4	39	M	0	Liver, spleen Thoracic-abdominal wall	0	3 (3,8,3)	14	1	PR
5	41	M	0	—	0	4 (2,8,1,2)	13	1	CR
6	45	M	0	—	0	3 (3,3,1)	7	1	PR
7	55	M	2	Bone marrow Thoracic-abdominal wall	0	4 (3,3,4,2)	12	1	PR
8	65	M	1	Pancreas, liver Bone marrow	0	2 (6,3)	9	1	PR

M, male; CR, complete response; PR, partial response.

Most of the patients had improved physical conditions, such as sleep, physical strength and appetite. No delayed side effects occurred.

Discussion

Refractory lymphoma is generally defined as treatment ineffective after at least 2 cycles of chemotherapy, or relapse shortly after withdrawal. Although autologous hematopoietic cell transplantation has proven to be an effective therapy for patients with refractory and relapsed malignant lymphoma, feasibility and affordability limit its widespread application. Therefore, applicable and effective strategies should be developed. A variety of treatment strategies have been explored, including cytokines, activated NK cells and monoclonal antibodies.

In the present study, CIK cells were cultured using PBMCs collected by a blood cell separator from 8 patients with refractory lymphoma *in vitro*. We previously demonstrated that CIK cells developed in this way possess the ability to achieve a high proliferation rate, and the immunophenotype of the cells indicates strong anti-tumor activities. The time course for the addition of IFN- γ was found to be crucial in enhancing the cytotoxic activity. The addition of IL-2 following that of IFN- γ led to an increase in cytotoxicity. Furthermore, the combination of IFN- γ and anti-CD3 enhances the proliferative effect of the anti-CD3 treatment with an increase in cytotoxicity by IFN- γ .

This is the first study to evaluate the clinical efficacy of CIK cell treatment on patients with refractory lymphoma. The anti-tumor effect of CIK cells was shown mainly for lymphoma cell lines and leukemic blasts either *in vitro* or *in vivo* (2,10,11). The mechanism of CIK anti-tumor activity mainly involves the following procedures: CD3⁺CD56⁺ cells release large amounts of cytotoxic granules that dissolve target cells. In addition, CIK cells secrete a variety of cell-activating factors, such as IFN- γ , TNF and IL-2, which not only directly inhibit tumor growth, but also regulate the body's immune system response to the indirect killing of tumor cells. CIK cells also induce tumor cell apoptosis. Their cytotoxic effect is mediated by a perforin/granzyme-dependent mechanism, and targeted tumor recognition capacity appears to be partly mediated by NKG2D, an activating receptor on NK cells, and the adhesion receptor leukocyte function-associated antigen-1 (LFA-1) (12,13). Recently, it has been reported that CIK cells use tumor necrosis factor-related apoptosis-inducing ligand (TRAIL) to activate caspase-3, which is responsible for apoptosis (6).

We assessed T-cell subsets before and after treatment, which reflected the immune function of the patients. The results showed that CIK cell therapy significantly improved CD3⁺, CD4⁺, CD4⁺CD8⁺ T-cell counts, which is crucial for malignant lymphoma patients whose immune functions are extremely low after routine treatment. In addition, patients with loss of appetite and sleep, showed relief of these symptoms following treatment, showing that patient quality of life

is significantly improved. Furthermore, no serious side effects occurred after CIK treatment, indicating that CIK therapy is safe for clinical application although larger population cohorts should be investigated. To gain a better understanding of the long-term efficacy of CIK therapy, follow-up of these patients is required.

In conclusion, CIK cells are readily isolated and expanded from peripheral blood mononuclear cells of patients with malignant lymphoma. Due to the low level of side effects and effective anti-tumor activity, CIK therapy may be a novel option in the treatment of patients with refractory and relapsed malignant lymphoma.

References

- Schmidt-Wolf IG, Negrin RS, Kiem HP, *et al*: Use of a SCID mouse/human lymphoma model to evaluate cytokine-induced killer cells with potent antitumor cell activity. *Exp Med* 174: 139-149, 1999.
- Linn YC and Hui KM: Cytokine-induced killer cells: NK-like T cells with cytolytic specificity against leukemia. *Leuk Lymphoma* 44: 1457-1462, 2003.
- Leemhuis T, Wells S, Scheffold C, *et al*: A phase I trial of autologous cytokine-induced killer cells for the treatment of relapsed Hodgkin disease and non-Hodgkin lymphoma. *Biol Blood Marrow Transplant* 11: 181-187, 2005.
- Chan JK, Hamilton CA, Cheung MK, *et al*: Enhanced killing of primary ovarian cancer by retargeting autologous cytokine-induced killer cells with bispecific antibodies: a preclinical study. *Clin Cancer Res* 12: 1859-1867, 2006.
- Shi M, Zhang B, Tang ZR, *et al*: Autologous cytokine-induced killer cell therapy in clinical trial phase I is safe in patients with primary hepatocellular carcinoma. *Clin Trial* 10: 1146-1151, 2004.
- Kuci S, Rettinger E, Voss B, *et al*: Efficient lysis of rhabdomyosarcoma cells by cytokine-induced killer cells: implications for adoptive immunotherapy after allogeneic stem cell transplantation. *Haematologica* 95: 1579-1586, 2010.
- Sangiolo D, Mesiano G, Carnevale SF, *et al*: Cytokine induced killer cells as adoptive immunotherapy strategy to augment graft versus tumor after hematopoietic cell transplantation. *Expert Opin Biol Ther* 9: 831-840, 2009.
- Nishimura R, Baker J, Beilhack A, *et al*: *In vivo* trafficking and survival of cytokine-induced killer cells resulting in minimal GVHD with retention of anti-tumor activity. *Blood* 112: 2563-2574, 2008.
- Sangiolo D, Martinuzzi E, Todorovic M, *et al*: Alloreactivity and anti-tumor activity segregate within two distinct subsets of cytokine-induced killer (CIK) cells: implications for their infusion across major HLA barriers. *Inter Immunol* 20: 841-848, 2008.
- Alvarnas JC, Linn YC, Hope EG, *et al*: Expansion of cytotoxic CD3⁺CD56⁺ cells from peripheral blood progenitor cells of patients undergoing autologous hematopoietic cell transplantation. *Biol Blood Marrow Transplant* 7: 216-222, 2001.
- Kornacker M, Moldenhauer G, Herbst M, *et al*: Cytokine-induced killer cells against autologous CLL: direct cytotoxic effects and induction of immune accessory molecules by interferon-gamma. *Int J Cancer* 119: 1377-1382, 2006.
- Mehta BA, Schmidt-Wolf IG, Weissman IL, *et al*: Two pathways of exocytosis of cytoplasmic granule contents and target cell killing by cytokine-induced CD3⁺CD56⁺ killer cells. *Blood* 86: 3493-3499, 1995.
- Verneris MR, Karami M, Baker J, *et al*: Role of NKG2D signaling in the cytotoxicity of activated and expanded CD8⁺ T cells. *Blood* 103: 3065-3072, 2004.