

Rapid long-lasting biochemical and radiological response to sorafenib in a case of advanced hepatocellular carcinoma

ASSUNTA MARIA TERESA GERARDI¹, LUCA PIO STOPPINO², ARCANGELO LISO³,
LUCA MACARINI² and MATTEO LANDRISCINA¹

Units of ¹Clinical Oncology, ²Radiology and ³Hematology, Department of Medical and Surgical Sciences,
University of Foggia, Foggia I-71100, Italy

Received August 15, 2012; Accepted November 26, 2012

DOI: 10.3892/ol.2013.1131

Abstract. The multikinase inhibitor sorafenib has demonstrated an overall survival benefit in phase III hepatocellular carcinoma (HCC) trials and has become the new standard of care for advanced stages of this disease. However, in clinical practice, the vast majority of patients obtain disease stabilization and occasionally tumor shrinkage. Furthermore, the appropriate timing of sorafenib therapy initiation, in order to maximize its clinical activity, remains under debate. We report a case of 4-year sorafenib treatment in a patient with an advanced hepatitis C virus (HCV)-related HCC with extensive infiltration of the inferior *vena cava*. Sorafenib treatment induced a rapid complete biochemical response and a long-term favorable outcome. Additionally, no major toxicities or detrimental effects on quality of life were observed. Thus, it is likely that a subgroup of human HCC may be highly sensitive to sorafenib; new molecular determinants are required to select those patients who may benefit from this therapy. Furthermore, a prompt initiation of treatment when the hepatic function is not compromised is a prerequisite for maximizing the clinical activity of sorafenib.

Introduction

Sorafenib is an oral multikinase inhibitor that is clinically active in advanced hepatocellular carcinoma (HCC) and is the present standard of care in the advanced stage of this particular malignancy. The analysis of sorafenib activity in two phase III placebo-controlled clinical trials undertaken in patients with advanced HCC in Western countries (the Sharp trial) and in the Asia-Pacific area, demonstrated that sorafenib induces an

overall survival benefit that typically involves disease stabilization, whereas objective responses are rare (1-2). Herein, we report a case of an advanced hepatitis C virus (HCV)-related HCC with extensive infiltration of the inferior *vena cava* (BCLC stage C), which demonstrated a rapid complete biochemical response and a long-term favorable outcome with prolonged sorafenib treatment. Written informed consent was obtained from the patient.

Case report

In January 2007, a 72-year-old man with a clinical history of HCV-related hepatopathy was diagnosed with HCC. A computed tomography (CT) scan revealed a lesion of 1.5 cm in diameter in hepatic segment VIII with contrast enhancement in arterial phase (BCLC stage A, Child-Pugh A). Additionally, the patient's α -fetoprotein (α FP) serum level was 487.3 ng/ml. Between March and November 2007, the patient was treated with 4 courses of percutaneous ethanol injections, which demonstrated an initial, but transitory, clinical benefit. In February 2008, the patient was referred to the Unit of Clinical Oncology, Department of Medical and Surgical Sciences (Foggia, Italy) due to rapid progression of the disease. The CT scan revealed a large mass (8.6 cm in diameter) in hepatic segment VIII, which was formed by multiple confluent nodules, infiltrating the inferior *vena cava*, altering the liver border and exhibiting typical arterial contrast enhancement (Figs. 1A and B). A chest CT scan did not detect extrahepatic metastasis. Based on these features, the malignancy was classified as BCLC stage C. The hepatic function was well-retained, with no clinical signs of liver dysfunction (Child-Pugh A) and an α FP serum level of 179.674 ng/ml.

As it was not possible to further use locoregional therapies, treatment with sorafenib (400 mg twice a day) was initiated. Notably, a rapid and sustained decrease in α FP serum level was observed with a normalization of the serum value (6.1 ng/ml) evident within 3 months of therapy. By contrast, the liver imaging showed an initial disease stabilization and, thereafter, a slow but progressive tumor shrinkage. Upon hepatic ultrasonography and CT scan the neoplastic lesion measured 7.4 cm in October 2008 (following 6 months of therapy), 5.3 cm in June 2009 and 4.0 cm in September 2010 (Fig. 1C).

Correspondence to: Dr Matteo Landriscina, Clinical Oncology Unit, Department of Medical and Surgical Sciences, University of Foggia, 1 Viale Pinto, Foggia I-71100, Italy
E-mail: m.landriscina@unifg.it

Key words: hepatocellular carcinoma, sorafenib, α -fetoprotein, tumor shrinkage, targeted therapy.

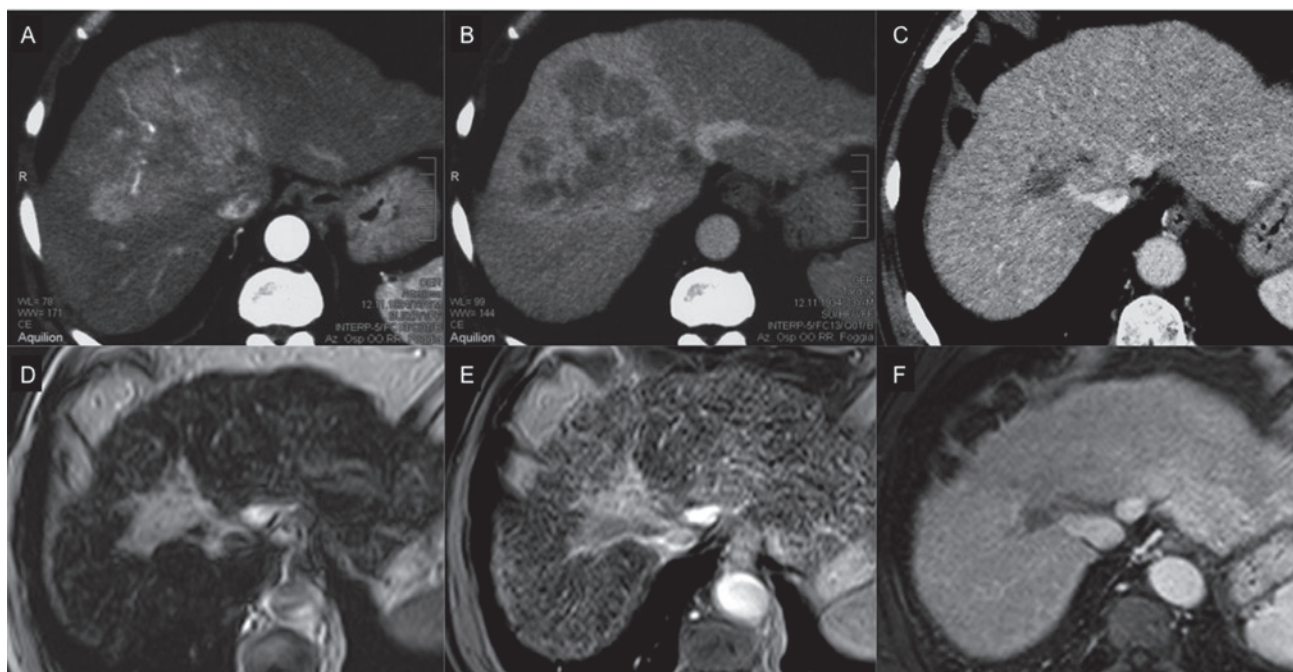

Figure 1. (A and B) Axial computed tomography (CT) scans at the baseline in arterial (A) and delayed (B) phases revealing a hypervascular mass in hepatic segment VIII. (C) Axial CT scan following 30 months of sorafenib therapy in the portal venous phase, revealing a hypodense lesion with a significant size reduction. (D and E) Double-contrast MRI scan following 35 months of sorafenib therapy, revealing a barely hyperintense lesion in a T2-weighted image after hepato-specific superparamagnetic iron oxide (SPIO) contrast agent administration (D) and a homogeneous lesion enhancement in a T1-weighted image after gadolinium administration (E), resembling fibrotic tissue. (F) MRI performed after 48 months of therapy, revealing substantial stability of the disease in a T1-weighted image following gadolinium administration.

A double-contrast magnetic resonance imaging (MRI) scan with sequential use of hepato-specific superparamagnetic iron oxide (SPIO) and paramagnetic (gadolinium) contrast agents was performed in February 2011, revealing an area with slight signs of vascularization in hepatic segment VIII that resembled fibrotic tissue (Figs. 1D and E). Sorafenib was well-tolerated and the patient only presented with a grade 2 (NCI-CTCAE v3.0) hand-foot skin reaction, which was managed with urea cream; a grade 1-2 asthenia and occasional grade 2 hematological toxicities (leucopenia and thrombocytopenia), which were managed by 1-2 weeks of drug interruption. After 4 years, the patient has remained under sorafenib therapy, while α FP serum levels have remained within the normal range and radiological imaging has not exhibited any signs of disease progression (Fig. 1F).

Discussion

Two issues are of particular significance in the present case report: i) the rapid biochemical complete response, followed by a slow but progressive and long-lasting tumor shrinkage; and ii) the lack of major toxicities, despite 4 years of essentially uninterrupted treatment. Sorafenib is the only molecular-targeted agent that has demonstrated a clinical benefit in phase III studies in advanced HCC (1-2). However, under sorafenib therapy, the majority of patients demonstrate disease stabilization, while tumor shrinkage is a less common occurrence. Complete responses have not been noted in phase III clinical trials (1-2), while a number of recent studies have

described major responses to sorafenib (3-7). Concordant with recent literature, the present case report suggests that a subset of HCCs may be particularly responsive to sorafenib and may undergo long-lasting tumor shrinkage. Thus, molecular determinants of susceptibility to sorafenib are required, in order to select patients that are more likely to benefit from this molecular-targeted agent and prolonged treatment. In this regard, we hypothesize that a rapid normalization of α FP serum levels may represent a surrogate marker of sensitivity to sorafenib. This hypothesis is concordant with recent reports demonstrating that the α FP response is a statistically significant prognostic factor for survival in HCC patients treated with sorafenib (8-9). Thus, early evaluation of α FP may be regarded as a reliable alternative to response evaluation criteria in solid tumors (RECIST) to capture sorafenib activity in HCC.

Notably, no major life-threatening toxicities or detrimental effects on quality of life were observed in the present case report, despite the 4 years of essentially uninterrupted treatment. This result is even more significant considering that the median duration of treatment in the phase III Sharp trial was 5.3 months (range 0.2-16.1) (1). A prompt initiation of sorafenib therapy, when the hepatic function has not yet been compromised, and an optimal management of side effects represent two prerequisites to allow a safe and, in the case of demonstrated efficacy, prolonged treatment for HCC patients. Consistently, recent studies have highlighted the importance of prolonged sorafenib administration, even at reduced doses, and personalized toxicity management to achieve tumor responses to sorafenib therapy (10).

References

1. Llovet JM, Ricci S, Mazzaferro V, Hilgard P, Gane E, Blanc JF, de Oliveira AC, Santoro A, Raoul JL, Forner A, Schwartz M, *et al*; SHARP Investigators Study Group: Sorafenib in advanced hepatocellular carcinoma. *N Engl J Med* 359: 378-390, 2008.
2. Cheng AL, Kang YK, Chen Z, Tsao CJ, Qin S, Kim JS, Luo R, Feng J, Ye S, Yang TS, Xu J, *et al*: Efficacy and safety of sorafenib in patients in the Asia-Pacific region with advanced hepatocellular carcinoma: a phase III randomised, double-blind, placebo-controlled trial. *Lancet Oncol* 10: 25-34, 2009.
3. Nakazawa T, Hidaka H, Shibuya A and Koizumi W: Rapid regression of advanced hepatocellular carcinoma associated with elevation of des-gamma-carboxy prothrombin after short-term treatment with sorafenib - a report of two cases. *Case Rep Oncol* 3: 298-303, 2010.
4. Di Lorenzo G, Imbimbo M, Leopardo D, Marciano R, Federico P, Buonerba C, Salvatore B, Marinelli A and Palmieri G: A long-lasting response to sorafenib treatment in an advanced hepatocellular carcinoma patient. *Int J Immunopathol Pharmacol* 23: 951-954, 2010.
5. Chelis L, Ntinou N, Souftas V, Deftereos S, Xenidis N, Chamalidou E, Maltezos E and Kakolyris S: Complete response after sorafenib therapy for hepatocellular carcinoma in an HIV-HBV co-infected patient: Possible synergy with HAART? A case report. *Med Oncol* 28: S165-S168, 2010.
6. Inuzuka T, Nishikawa H, Sekikawa A, Takeda H, Henmi S, Sakamoto A, Saito S, Kita R, Kimura T, Osaki Y and Kudo M: Complete response of advanced hepatocellular carcinoma with multiple lung metastases treated with sorafenib: a case report. *Oncology* 81: 152-157, 2011.
7. Sacco R, Bargellini I, Gianluigi G, Bertini M, Bozzi E, Altomare E, Battaglia V, Romano A, Bertoni M, Capria A, Bresci G, *et al*: Complete response for advanced liver cancer during sorafenib therapy: case report. *BMC Gastroenterol* 11: 4, 2011.
8. Yau T, Yao TJ, Chan P, Wong H, Pang R, Fan ST and Poon RT: The significance of early α -fetoprotein level changes in predicting clinical and survival benefits in advanced hepatocellular carcinoma patients receiving sorafenib. *Oncologist* 16: 1270-1279, 2011.
9. Personeni N, Bozzarelli S, Pressiani T, Rimassa L, Tronconi MC, Sclafani F, Carnaghi C, Pedicini V, Giordano L and Santoro A: Usefulness of alpha-fetoprotein response in patients treated with sorafenib for advanced hepatocellular carcinoma. *J Hepatol* 57: 101-107, 2012.
10. Abbadessa G, Rimassa L, Pressiani T, Carrillo-Infante C, Cucchi E and Santoro A: Optimized management of advanced hepatocellular carcinoma: four long-lasting responses to sorafenib. *World J Gastroenterol* 17: 2450-2453, 2011.