

# Scapular osteochondrolipoma: Imaging features with pathological correlation

JUN NISHIO<sup>1</sup>, SOSHI IDETA<sup>1</sup>, HIROSHI IWASAKI<sup>2</sup> and MASATOSHI NAITO<sup>1</sup>

Departments of <sup>1</sup>Orthopaedic Surgery and <sup>2</sup>Pathology, Faculty of Medicine, Fukuoka University, Fukuoka 814-0180, Japan

Received February 2, 2013; Accepted June 20, 2013

DOI: 10.3892/ol.2013.1455

**Abstract.** Osteochondrolipoma is an extremely rare histological variant of lipoma with osseous and cartilaginous differentiation. The present study reports an unusual case of an osteochondrolipoma occurring in the left scapular region of a 49-year-old male. The physical examination revealed a 3-cm, hard, non-tender and minimally mobile mass. Plain radiography revealed a faintly ossified soft-tissue mass without evidence of bone erosion. Computed tomography (CT) confirmed the presence of a lesion and the normal appearance of the scapula. Magnetic resonance imaging (MRI) showed a well-circumscribed subcutaneous mass with an almost homogeneous high signal intensity on the T1- and T2-weighted sequences. Contrast-enhanced fat-suppressed T1-weighted sequences demonstrated a faint peripheral and septal enhancement of the mass. A marginal excision of the tumor was performed. Histologically, the tumor was predominantly composed of mature adipocytes mixed with thin trabeculae of mature bone. In addition, small amounts of mature hyaline cartilage and osteoid were identified in the periphery of the lesion. Based on these findings, the tumor was diagnosed as an osteochondrolipoma. The patient demonstrated no evidence of local recurrence within six months of follow-up. Although rare, osteochondrolipoma should be considered as a differential diagnosis of a well-defined, calcified/ossified, subcutaneous mass in the scapular region.

## Introduction

Lipoma is the most common mesenchymal neoplasm in humans and may appear in any location of the body (1). The condition has a peak incidence in the fifth to seventh decades of life. Ordinary lipoma usually presents as a soft, slow-growing, painless mass in the subcutaneous tissue or deep

soft tissues (2). Cytogenetic analysis has revealed identical translocation, t(3;12)(q27;q13-15), in a subset of lipomas (1). Occasionally, histological subtypes are recognized by a mixture of other mesenchymal elements that form an intrinsic part of the tumor. One example of this is an osteochondrolipoma, which has distinct osseous and cartilaginous components. The etiology of this condition is unclear. The present study reports an unusual example of an osteochondrolipoma arising in the scapular region of a middle-aged male. The differential diagnosis of this tumor is also discussed. Written informed consent for this publication was obtained from the patient.

## Case study

A 49-year-old male was referred to Fukuoka University Hospital with a one-month history of a painless, palpable mass in the left scapular region. There was no history of antecedent trauma. A physical examination revealed a hard, non-tender and minimally mobile mass, measuring ~3.0x3.0 cm. The range of motion of the left shoulder was normal. The neurological and vascular examinations were unremarkable. The patient's medical history was non-contributory.

Plain radiographs revealed a faintly ossified, soft-tissue mass without evidence of bone erosion (Fig. 1). Computed tomography (CT) demonstrated and confirmed an incompletely ossified shell in the lesion (Fig. 2). Magnetic resonance imaging (MRI) showed a well-circumscribed subcutaneous mass. The mass exhibited an almost homogeneous high signal intensity on the T1- and T2-weighted sequences (Fig. 3A and B). Contrast-enhanced fat-suppressed T1-weighted sequences demonstrated a faint peripheral and septal enhancement of the mass (Fig. 3C). There was no evidence of bone involvement. A diagnosis of a soft-tissue chondroma, extraskeletal osteochondroma or a benign soft-tissue tumor, such as a osteolipoma, was suggested and the lesion was marginally excised.

The excised specimen consisted of a well-circumscribed mass with a smooth surface. The cut sections of the mass revealed a predominantly yellow, fatty appearance with small white to gray areas (Fig. 4A). Microscopically, the tumor was predominantly composed of mature adipocytes mixed with thin trabeculae of mature bone (Fig. 4B). In addition, small amounts of mature hyaline cartilage and osteoid were identified in the periphery of the lesion (Fig. 4C and D). Cellular atypia or mitotic figures were not observed. Based on these features, the tumor was diagnosed as an osteochondrolipoma.

---

*Correspondence to:* Dr Jun Nishio, Department of Orthopaedic Surgery, Faculty of Medicine, Fukuoka University, 7-45-1 Nanakuma, Jonan-ku, Fukuoka 814-0180, Japan  
E-mail: jnishio@cis.fukuoka-u.ac.jp

**Key words:** osteochondrolipoma, scapula, magnetic resonance imaging, pathology

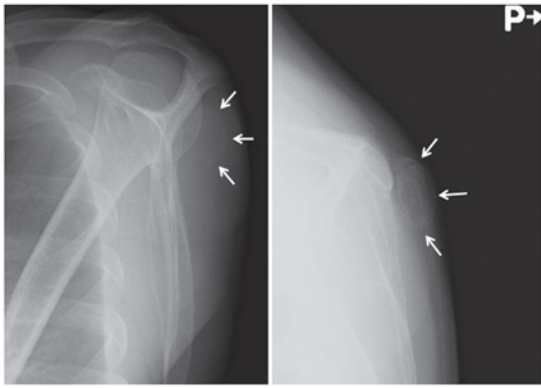

Figure 1. Plain radiographs revealing a faintly ossified soft-tissue mass (arrows), without evidence of bone erosion.

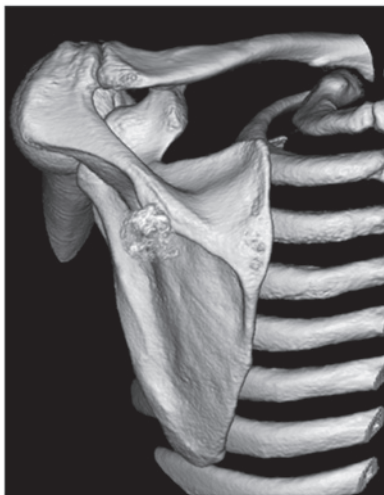

Figure 2. Three-dimensional computed tomography (CT) image showing the presence of a lesion and the normal appearance of the scapula.

The post-operative course was uneventful. At the six-month follow-up appointment, the patient was doing well without evidence of local recurrence.

## Discussion

Osteochondrolipoma is one of the less common histological subtypes of lipoma. The condition may occur at almost any site of the body, notably in the oral cavity (3). Unlike the mass of the present case, osteolipomas tend to be large lesions that have been present for a long period of time (4-6). A marginal excision is curative and local recurrence is rare. An osteochondrolipoma has the same prognosis as a simple lipoma. Recently, a reciprocal translocation  $t(3;12)(q27;q13-15)$  has been observed in three cases of osteolipoma (7), supporting the association between osteolipomas and simple lipomas.

The pathogenesis of osteochondrolipomas remains uncertain. Lin *et al* (8) reported that mesenchymal stem cells (MSCs) may be identified in human lipomas and that their characteristics are similar to adipose-derived MSCs. Therefore, the occurrence of osseous and cartilaginous differentiation may be a reflection of the presence of MSCs in certain lipomas. In contrast, certain authors have proposed a hypothesis that

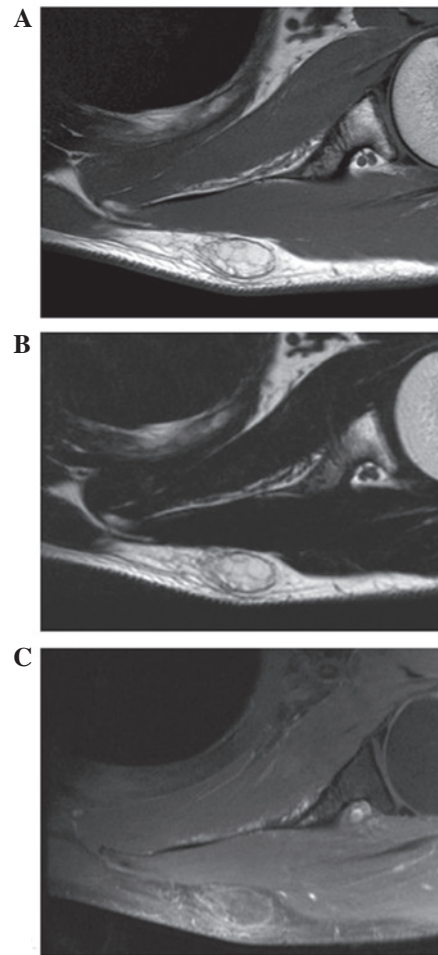

Figure 3. Axial magnetic resonance imaging (MRI) of an osteochondrolipoma in the left scapular region. (A) T1-weighted sequence showing the mass with an almost homogeneous high signal intensity. (B) T2-weighted sequence showing the mass with almost homogeneous high signal intensity. (C) Contrast-enhanced fat-suppressed T1-weighted sequence showing a faint peripheral and septal enhancement of the mass.

ossification/calcification may be caused by repetitive trauma or, possibly, ischemia (4,5,7,9).

CT is of great value in the evaluation of osteochondrolipoma (10). The procedure is useful for documenting the presence of fatty and osseous elements. In the current case, CT clearly demonstrated the presence of surrounding ossification and an association between the tumor and the adjacent bone. MRI is generally considered to be the preferred imaging modality for the evaluation of adipocytic tumors. Simple lipomas have been described as showing homogeneous signal intensities that are identical to subcutaneous fat on all MR pulse sequences, with a complete loss of signal following fat suppression (11). Ossification, calcification and fibrous connective tissue appear as low signal intensity areas on all MR pulse sequences (10,12). In the present case, however, it was difficult to detect and evaluate the peripheral ossifications using MRI.

The differential diagnosis for osteochondrolipoma includes soft-tissue chondromas, extraskeletal osteochondromas, myositis ossificans, ossifying fibromyxoid tumors, chondroid lipomas and well-differentiated liposarcomas.

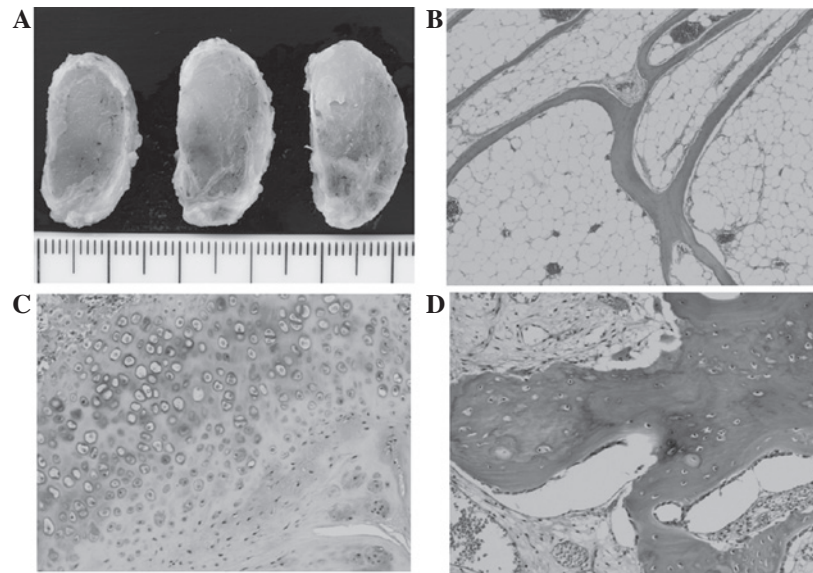

Figure 4. (A) Cut sections of osteochondrolipoma displaying a predominantly yellow, fatty appearance with small white to gray areas. (B) The tumor is composed of mature adipocytes mixed with thin trabeculae of mature bone. (C) Mature hyaline cartilage and (D) bony trabeculae may be observed.

Soft-tissue chondromas, also known as extraskeletal chondromas, are relatively rare, benign cartilaginous tumors that usually occur in middle-aged adults, with a slight male predominance (13). These chondromas typically present as slow-growing, painless nodules or masses in the hands and feet, particularly in the fingers. MRI usually reveals a low-intermediate signal intensity on T1-weighted sequences and an extremely high signal intensity on T2-weighted sequences (14). Histologically, a soft-tissue chondroma is composed of mature hyaline cartilage with variable amounts of fibrosis or myxoid change. An extraskeletal osteochondroma is a variant of an extraskeletal chondroma that has undergone extensive enchondral ossification (15,16).

Myositis ossificans is a benign, self-limiting condition that predominantly affects active adolescents and young adults, with a slight male predominance. It usually presents as a rapidly-growing, painful mass that expands for six-eight weeks in the extremities, particularly in the anterior thigh. Plain radiographs and CT scans are used to examine this condition and demonstrate the zoning phenomenon, with a peripheral rim of ossification that represents mature bone. MRI usually shows an intermediate signal intensity on T1-weighted sequences and a high signal intensity on T2-weighted sequences (14,17). Histologically, myositis ossificans is characterized by a zonal proliferation of fibroblasts and bone-forming osteoblastic elements.

Ossifying fibromyxoid tumors, first described by Enzinger *et al* in 1989 (18), are rare soft-tissue tumors of uncertain lineage that usually occur in adults, with a male predominance. These tumors typically present as slow-growing, painless, well-circumscribed, subcutaneous masses in the extremities (19). Plain radiographs reveal a non-specific soft-tissue mass with an incomplete rim of ossification. MRI usually shows an intermediate signal intensity on T1-weighted sequences and an intermediate to high signal intensity on T2-weighted sequences (20). Histologically, ossifying fibromyxoid tumors are composed of uniform round, ovoid

or spindle-shaped cells that are arranged in nests and cords and deposited in a variably fibromyxoid stroma. A balanced or unbalanced translocation,  $t(6;12)(p21;q24)$ , appears to be characteristic of an ossifying fibromyxoid tumor (19).

Chondroid lipomas are rare variants of lipomas that usually occur in young and middle-aged adults, with a female predominance. These lipomas typically present as slow-growing, painless masses in the proximal extremities and limb girdles (1). Chondroid lipomas may also exhibit ossification or calcification (21-23). MRI usually reveals a heterogeneous signal intensity on T1-weighted sequences and a variable heterogeneous high signal intensity on T2-weighted sequences (22). Histologically, chondroid lipomas are composed of strands and nests of round cells and mature adipocytes in a myxochondroid matrix. A reciprocal translocation,  $t(11;16)(q13;p13)$ , resulting in a C11orf95-MKL2 fusion gene, is highly specific for a chondroid lipoma (24).

Well-differentiated liposarcomas are the most common form of liposarcoma that are encountered in late adult life. The condition typically presents as a slow-growing, painless mass in the lower extremities, particularly the thigh. The presence of ossification within a well-differentiated liposarcoma is a rare occurrence (25). MRI usually shows a largely lipomatous mass representing >75% of the lesion and non-adipose components in a thick septa (>2 mm) of irregular aspect or nodular foci (11). Histologically, a well-differentiated liposarcoma predominantly consists of mature adipocytes with a variable number of spindle-shaped cells with hyperchromatic nuclei and multivacuolated lipoblasts. Cytogenetically, a well-differentiated liposarcoma is characterized by the presence of a supernumerary ring and giant marker chromosomes (1).

In summary, the imaging features of an osteochondrolipoma with a clinicopathological correlation have been described. Clinicians should consider osteochondrolipoma as a possible diagnosis for a well-defined, calcified/ossified, subcutaneous mass in the scapular region.

## Acknowledgements

This study was supported in part by the Ogata Foundation and the Foundation for the Promotion of Medical Science.

## References

1. Nishio J: Contributions of cytogenetics and molecular cytogenetics to the diagnosis of adipocytic tumors. *J Biomed Biotechnol* 2011: 524067, 2011.
2. Nielsen GP and Mandahl N: Lipoma. In: World Health Organization Classification of Tumours of Soft Tissue and Bone. Fletcher CDM, Bridge JA, Hogendoorn PCW and Mertens F (eds). IARC Press, Lyons, pp20-21, 2013.
3. Kuyama K, Fifita SF, Komiya M, Sun Y, Akimoto Y and Yamamoto H: Rare lipomatous tumors with osseous and/or chondroid differentiation in the oral cavity report of two cases and review of the literature. *Int J Dent* 2009: 143460, 2009.
4. Obermann EC, Bele S, Brawanski A, Knuechel R and Hofstaedter F: Ossifying lipoma. *Virchows Arch* 434: 181-183, 1999.
5. Demiralp B, Alderete JF, Kose O, Ozcan A, Cicek I and Basbozkurt M: Osteolipoma independent of bone tissue: a case report. *Cases J* 2: 8711, 2009.
6. Cheng S, Lu SC, Zhang B, Xue Z and Wang HW: Rare massive osteolipoma in the upper part of the knee in a young adult. *Orthopedics* 35: e1434-e1437, 2012.
7. Fritchie KJ, Renner JB, Rao KW and Esther RJ: Osteolipoma: radiological, pathological, and cytogenetic analysis of three cases. *Skeletal Radiol* 41: 237-244, 2012.
8. Lin TM, Chang HW, Wang KH, Kao AP, Chang CC, Wen CH, Lai CS and Lin SD: Isolation and identification of mesenchymal stem cells from human lipoma tissue. *Biochem Biophys Res Commun* 361: 883-889, 2007.
9. Heffernan EJ, Lefaivre K, Munk PL, Nielsen TO and Masri BA: Ossifying lipoma of the thigh. *Br J Radiol* 81: e207-e210, 2008.
10. Yabe Y, Kumagai J, Koizumi N, Kawamura M, Ono S and Hatori M: Osteolipoma arising adjacent to the sternoclavicular joint. A case report. *Ups J Med Sci* 111: 257-261, 2006.
11. Gaskin CM and Helms CA: Lipomas, lipoma variants, and well-differentiated liposarcomas (atypical lipomas): results of MRI evaluations of 126 consecutive fatty masses. *AJR Am J Roentgenol* 182: 733-739, 2004.
12. Minutoli F, Mazziotti S, Gaeta M, Vinci S, Mastroeni M and Blandino A: Ossifying lipoma of the parapharyngeal space: CT and MRI findings. *Eur Radiol* 11: 1818-1821, 2001.
13. Chung EB and Enzinger FM: Chondroma of soft parts. *Cancer* 41: 1414-1424, 1978.
14. Kransdorf MJ and Meis JM: From the archives of the AFIP. Extraskelatal osseous and cartilaginous tumors of the extremities. *Radiographics* 13: 853-884, 1993.
15. Gulati Y, Maheshwari A, Sharma V, Mattoo R, Arora D and Gupta N: Extraskelatal osteochondroma of the thigh: a case report. *Acta Orthop Belg* 71: 115-118, 2005.
16. Sheff JS and Wang S: Extraskelatal osteochondroma of the foot. *J Foot Ankle Surg* 44: 57-59, 2005.
17. Nishio J, Nabeshima K, Iwasaki H and Naito M: Non-traumatic myositis ossificans mimicking a malignant neoplasm in an 83-year-old woman: a case report. *J Med Case Rep* 4: 270, 2010.
18. Enzinger FM, Weiss SW and Liang CY: Ossifying fibromyxoid tumor of soft parts: A clinicopathological analysis of 59 cases. *Am J Surg Pathol* 13: 817-827, 1989.
19. Nishio J: Updates on the cytogenetics and molecular cytogenetics of benign and intermediate soft tissue tumors. *Oncol Lett* 5: 12-18, 2013.
20. Ideta S, Nishio J, Aoki M, Ishimatsu T, Nabeshima K, Iwasaki H and Naito M: Imaging findings of ossifying fibromyxoid tumor with histopathological correlation: A case report. *Oncol Lett* 5: 1301-1304, 2013.
21. Hyzy MD, Hogendoorn PC, Bloem JL and De Schepper AM: Chondroid lipoma: findings on radiography and MRI (2006:7b). *Eur Radiol* 16: 2373-2376, 2006.
22. Hoch B, Hermann G, Klein MJ and Abdelwahab IF: Ossifying chondroid lipoma. *Skeletal Radiol* 37: 475-480, 2008.
23. Setiawati R, Dimpudus FJ and Sun Z: Chondroid lipoma of the right thigh: Correlation of imaging findings and histopathology of an unusual benign lesion. *Australas Med J* 5: 355-358, 2012.
24. Huang D, Sumegi J, Dal Cin P, Reith JD, Yasuda T, Nelson M, Muirhead D and Bridge JA: C11orf95-MKL2 is the resulting fusion oncogene of t(11;16)(q13;p13) in chondroid lipoma. *Genes Chromosomes Cancer* 49: 810-818, 2010.
25. Javery O, Jagannathan JP, Saboo SS, O'Regan K, Hornick JL and Ramaiya N: Case report: atypical lipomatous tumor with unusual extensive metaplastic ossification. *Cancer Imaging* 12: 25-30, 2012.