

# Clinical analysis of 47 cases of solitary fibrous tumor

WEI GE, DE-CAI YU, GANG CHEN and YI-TAO DING

Department of General Surgery, Nanjing Drum Tower Hospital,  
The Affiliated Hospital of Nanjing University Medical School, Nanjing, Jiangsu 210008, P.R. China

Received January 14, 2015; Accepted July 15, 2016

DOI: 10.3892/ol.2016.4967

**Abstract.** The aim of the present study was to summarize the clinical manifestations, diagnosis, treatment, and prognosis of solitary fibrous tumor (SFT). In total, 47 cases of SFTs diagnosed by postoperative pathology between January 2002 and September 2014 were retrospectively reviewed, and the general information, clinical manifestations, imaging techniques, treatment, pathology and follow-up findings were analyzed. Of the 47 patients, clinical characteristics were collected in 37 cases (18 men and 19 women; mean age, 44.1 years; age range, 13-72 years). The maximum diameters of the tumors were 1.5-25 cm, with a mean diameter of 8.8 cm. The symptoms were various and non-specific. Imaging examinations following iodinated contrast administration showed the SFTs to be well-defined, cystic or solid mass and enhanced. On color Doppler ultrasound, SFTs were described as hypoechoic, clear, irregular masses. All patients underwent surgical resection, and SFT was diagnosed by postoperative pathological and immunohistochemical examination. Of the 47 patients, 25 received complete follow-up of 5-130 months, with a median follow-up period of 35.2 months, that included a color Doppler ultrasound or computed tomography (CT) scan every 6-12 months. At the end of the follow-up period all patients were alive and healthy, with the exception of one patient, who presented with recurrence 15 months after surgery. The findings of the present study showed SFT to be a rare systemic disease with no particular clinical manifestations. In the cases reviewed in the present study, CT, magnetic resonance imaging scans and color Doppler ultrasound were important for the diagnosis of SFT, while the definitive diagnosis relied on pathological and immunohistochemical examinations. Surgery, the primary treatment for SFT, was performed, and, following complete removal of the tumor, the prognosis was favorable.

## Introduction

Solitary fibrous tumor (SFT), also known as hemangiopericytoma, is a fibroblastic mesenchymal tumor that was first described by Klemperer and Rabin in 1992 (1). SFTs are rare entities accounting for <2% of all soft tissue sarcomas (2). Although SFTs are commonly found in the pleura, according to the literature, 50-70% of these tumors are extrapleural and can manifest in the head and neck, abdomen and pelvis (3). This condition is rare and only limited cases of SFT have been reported. Due to the rarity of this tumor, preoperative diagnosis is challenging and no consensus has been reached on standard treatment. The present study summarizes the diagnosis, treatment and prognosis of 47 cases of SFTs from the literature, in order to determine the clinicopathological profile of SFT. To the best of our knowledge, the present retrospective study on SFT is the largest reported to date.

## Patients and methods

**Patients.** Patient files from the Department of Pathology of the Nanjing Drum Tower Hospital, The Affiliated Hospital of Nanjing University Medical School, (Nanjing, China) from the period between January 2002 and September 2014 were retrospectively reviewed, and 47 cases of SFT were identified, including 39 inpatients and 8 outpatients. The present study was approved by the Institutional Review Board of Nanjing Drum Tower Hospital. Informed consent for participation in the study was obtained from all patients. All patients had been diagnosed with SFT by a pathological examination. Patient information, including age and gender, details of the lesion, clinical symptoms at the time of diagnosis, auxiliary and pathological examination findings, treatment and follow-up, was recorded.

**Auxiliary examination types and findings.** The findings of different types of auxiliary examination, including computed tomography (CT), magnetic resonance imaging (MRI) scans and color Doppler ultrasound, were reviewed. A histopathological examination of paraffin-embedded surgical specimens was performed to confirm the diagnosis using standard hematoxylin and eosin staining and immunohistochemical techniques. Immunohistochemical staining was performed using a Dako EnVision System (Dako, Glostrup, Denmark), according to the manufacturer's instructions. The primary antibodies included rabbit polyclonal antibodies against vimentin

---

*Correspondence to:* Mr. Gang Chen, Department of General Surgery, Nanjing Drum Tower Hospital, The Affiliated Hospital of Nanjing University Medical School, 321 Zhongshan Road, Nanjing, Jiangsu 210008, P.R. China  
E-mail: 331812195@qq.com

**Key words:** solitary fibrous tumor, clinical analysis, pleura

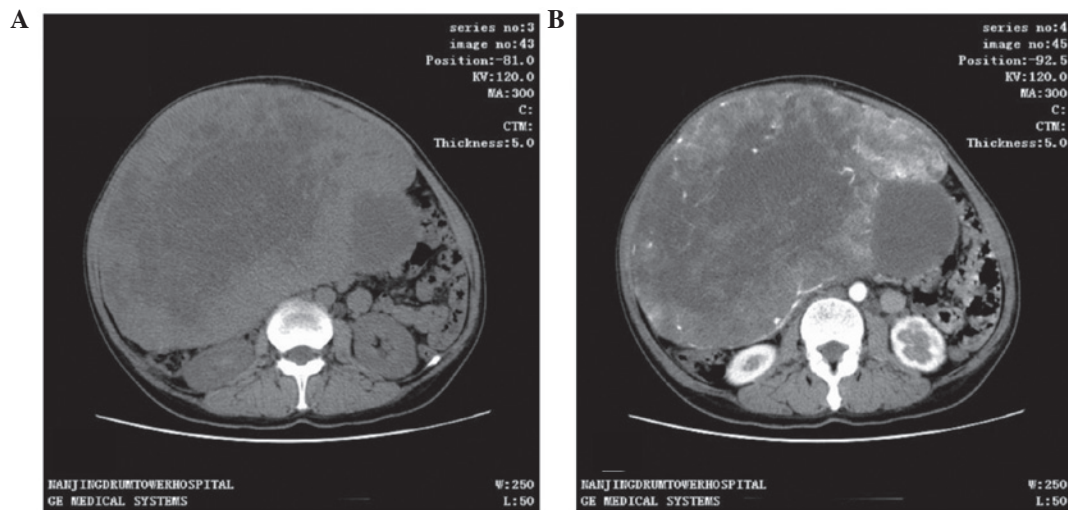

Figure 1. A 50-year-old female presented with a large abdominal mass. Computed tomography scan showing (A) a well-fined cystic or solid mass measuring 24.5x17.4 cm and (B) an uneven enhancement of the tumor following iodinated contrast administration.

(sc-5565; 1:200), cluster of differentiation (CD)34 (sc-9095; 1:100), actin (sc-7210; 1:200), desmin (sc-14026; 1:200), cytokeratin (CK; sc-134493; 1:100), S100 (sc-7849-R; 1:100), B-cell lymphoma 2 (bcl-2; sc-783; 1:200), CD99 (sc-241355; 1:200), CD117 (sc-3936; 1:200), epithelial membrane antigen (EMA; sc-6826; 1:200) and smooth muscle actin (SMA; sc-92040; 1:200; all Santa Cruz Biotechnology Inc., Dallas, TX, USA). 3,3'-diaminobenzidine was used as the chromogen.

## Results

**Baseline characteristics.** Out of the 47 screened patients, full clinical characteristics were collected from 37 (18 men and 19 women; age range, 13-72 years; mean age, 44.1 years) and are summarized in Table I. The maximum diameter of the tumors was 1.5-25 cm, with a mean diameter of 8.8 cm. The patients' symptoms were various and non-specific, and included pain, cough, inhibited defecation and frequent micturition. In total, 23 of the 37 patients (62.2%) had no symptoms at all, and the tumor was discovered incidentally during physical examination. Common lesion locations included the lungs, pleura, chest wall and pelvic cavity, while certain rare sites, including the thyroid, groin, eyebrow bow, bladder, kidney, eye, mediastinum and sigmoid mesocolon, were discovered.

CT scan was the most frequent diagnostic imaging technique used. CT images captured following iodinated contrast administration from 30 of the 37 cases showed SFTs as well-defined, cystic or solid mass, and enhanced (Fig. 1). In total, 11 out of 37 patients underwent an MRI scan, in which SFTs were shown as lobulated, heterogeneous soft tissue with short T1-weighted (T1WI) and a flake long T2-weighted imaging (T2WI) signal. Contrast-enhanced MRI scans demonstrated heterogeneous contrast enhancement (Fig. 2). Color Doppler ultrasound was performed in 14 out of 37 patients and found the tumors to be hypoechoic, clear, irregular masses. All patients underwent successful surgical resection with no serious complications, and no

postoperative mortality was recorded. No patient underwent other adjuvant therapy.

**Pathological findings.** All patients were definitively diagnosed with SFT by postoperative pathological and immunohistochemical examination. Macroscopically, most tumors appeared as solid, well-encapsulated, smooth to firm soft tissue masses, with a gray-white to red-brown color on the cut surface. Microscopically, the tumors were shown to be comprised of spindle or short spindle cells and various quantities of vascular tissue. In certain regions, the cells were arranged in short, ill-defined fascicles, whereas in others they were arranged irregularly.

**Immunohistochemical findings.** Immunohistochemistry showed the following: The positive rates of vimentin, CD34, CD99, bcl-2, actin, desmin, CK, S100, CD117, EMA and SMA were 13/13 (100.0%), 40/46 (87.0%), 25/31 (80.6%), 30/38 (79.0%), 6/21 (28.6%), 2/35 (5.7%), 0/18 (0%), 6/40 (15%), 2/18 (11.1%), 3/13 (23.1%) and 7/15 (46.7%), respectively. The immunohistochemical indexes were selected according to the location of primary lesion, as different tissues have different specific markers. The representative pathological and immunohistochemical images of a patient that presented with SFT in the diaphragm are shown in Fig. 3. The immunohistochemical results for this patient were as follows: CD34<sup>+</sup>, CD99<sup>+</sup>, neurofilament<sup>+</sup>, bcl-2<sup>+</sup>, desmin<sup>+</sup>, actin<sup>+</sup>, S100<sup>-</sup>, Ki67<sup>+</sup> 1% and  $\beta$ -catenin<sup>+</sup>.

**Follow-up information.** A total of 25 patients received complete follow-up lasting 5-130 months (median follow-up period, 35.2 months), during which they underwent a color Doppler ultrasound or CT scan every 6-12 months. At the time of writing, all patients were alive and healthy. Only 1 patient (4%) presented with recurrent SFT 15 months after the first surgery, and had a disease-free survival following the second operation. The status of each patient at the last follow-up is summarized in Table I. The follow-up data from 22 patients of the total 47 (12 of the 37) were either lost or could not be obtained.

Table I. Clinical data of 37 patients with solitary fibrous tumor.

Case no./ gender/age <sup>a</sup>	Symptom	Location	Treatment	Margin status	Diameter	Recurrence	Metastasis	Follow-up, months
1/F/48	No	Chest wall	SE	Negative	3.0	No	No	NED, 130
2/M/35	No	Lung	SE	Negative	6.0	NA	NA	NA
3/F/48	No	Thoracic cavity	SE	Negative	21.0	NA	NA	NA
4/M/49	Pharyngeal dryness	Pharynx side clearance	SE	Negative	4.0	NA	NA	NA
5/F/41	Pain	Infratemporal fossa	SE	Negative	5.7	NA	NA	NA
6/F/44	No	Diaphragm	SE	Negative	8.0	NA	NA	NA
7/F/53	Abdominal pain	Mesentery of small intestine	SE	Negative	7.5	NA	NA	NA
8/M/55	Chest pain	Posterior superior iliac spine	SE	Negative	NA	No	No	NED, 40
9/F/44	No	Kidney	SE	Negative	11.0	NA	NA	NA
10/M/47	No	Forearm	SE	Negative	10.0	NA	NA	NA
11/F/62	No	Chest wall	SE	Negative	8.0	No	No	NED, 68
12/F/13	Knees ache	Knee	SE	Negative	4.0	NA	NA	NA
13/M/23	No	Nasal cavity	SE	Negative	5.0	No	No	NED, 65
14/M/62	No	Pelvic cavity	SE	Negative	9.0	NA	NA	NA
15/F/51	Neck Pain	Cervical vertebra	SE	Negative	2.0	No	No	NED, 57
16/M/53	No	Lung	SE	Negative	3.0	No	No	NED, 55
17/M/49	Abdominal distension	Abdomen	SE	Negative	18.0	NA	NA	NA
18/M/47	No	Thoracic cavity	SE	Negative	8.0	No	No	NED, 50
19/M/53	No	Hip joint	SE	Negative	10.0	No	No	NED, 45
20/M/55	Frequency of urination	Pelvic cavity	SE	Negative	14.0	No	No	NED, 44
21/F/13	Cough	Lung	SE	Negative	5.0	No	No	NED, 39
22/M/27	Pain	Hip	SE	Negative	16.0	NA	NA	NA
23/F/48	Headache, tinnitus	Temporal lobe	SE	Negative	6.0	No	No	NED, 35
24/F/39	Chest pain	Mediastinum	SE	Negative	11.0	No	No	NED, 33
25/M/61	No	Gastrocolic ligament	SE	Negative	5.0	No	No	NED, 33
26/F/58	No	Kidney	SE	Negative	8.0	Yes	No	NED, 15 after 2nd surgery
27/F/40	No	Bladder	SE	Negative	5.0	No	No	NED, 30
28/F/64	No	Lung	SE	Negative	NA	No	No	NED, 18
29/M/49	No	Pleura	SE	Negative	3.5	No	No	NED, 18
30/M/60	No	Testis	SE	Negative	7.0	No	No	NED, 18
31/F/22	No	Inguinal ligament	SE	Negative	7.0	No	No	NED, 14
32/M/21	No	Diaphragm	SE	Negative	24.0	No	No	NED, 12
33/M/72	No	Lung	SE	Negative	6.0	No	No	NED, 11
34/F/16	No	Chest wall	SE	Negative	8.5	No	No	NED, 10
35/F/34	Abdominal pain	Stomach	SE	Negative	11.0	No	No	NED, 9
36/M/24	Constipation	Pelvic cavity	SE	Negative	NA	No	No	NED, 10
37/F/50	No	Sigmoid mesocolon	SE	Negative	25.0	No	No	NED, 5

<sup>a</sup>Age is measured in years. F, female; M, male; SE, surgical excision; NA, data not available; NED, no evidence of disease.

## Discussion

SFT was first described as a rare spindle cell tumor that arises

from the visceral pleura (4); however, over time, SFT was identified in various other locations outside of the thoracic cavity, such as the meninges (5,6), orbit (7), nasal cavity (8),



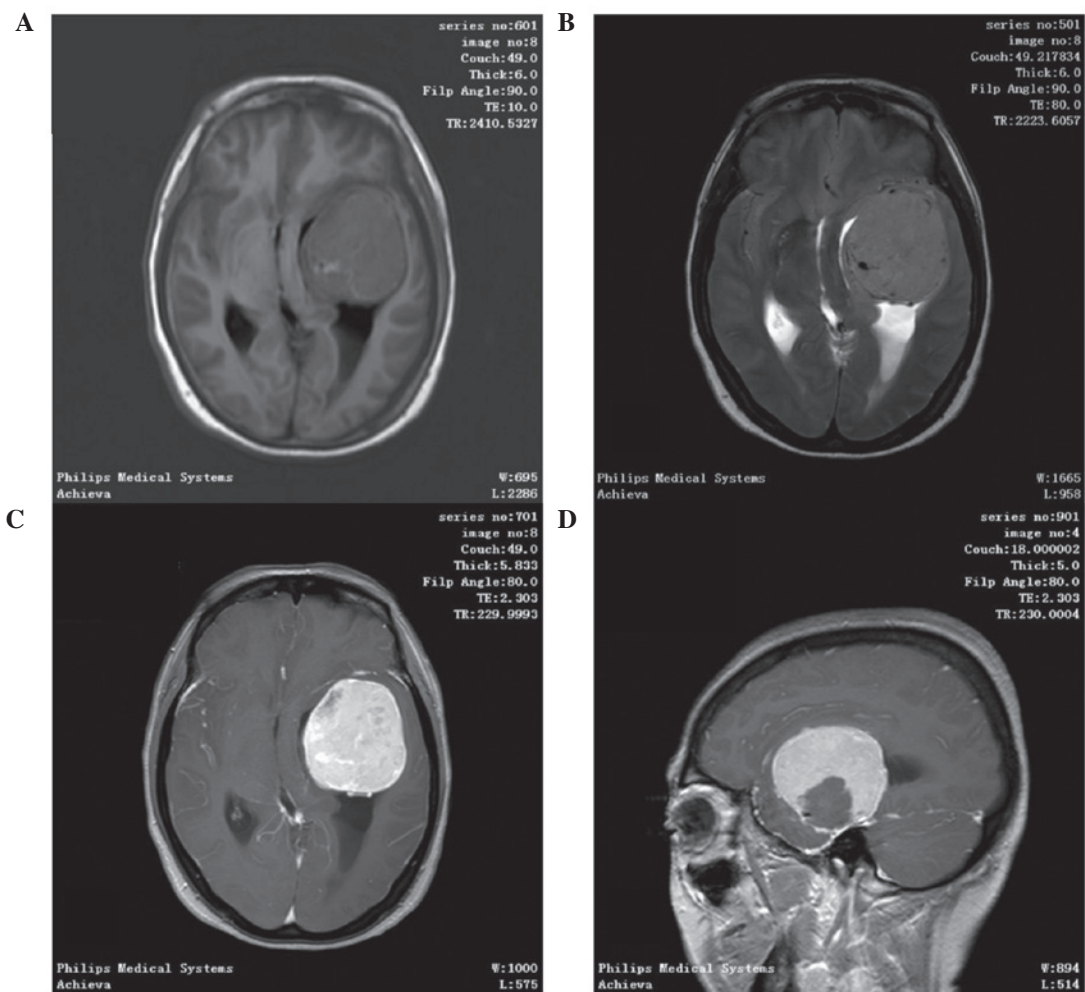

Figure 2. A 48-year-old female presented with a headache that had lasted for 1 month. Magnetic resonance imaging scan showing a well-defined and round soft tissue mass measuring 5x5 cm. (A) T1-weighted image; (B), T2-weighted image; (C) arterial phase; (D) sagittal view.

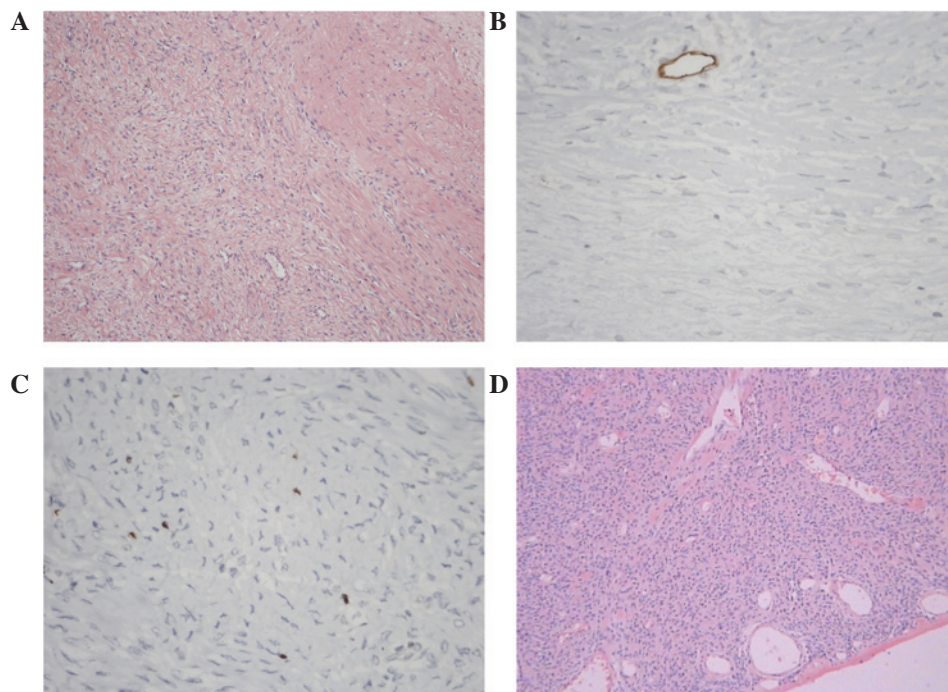

Figure 3. Microscopic examination of a solitary fibrous tumor located in the diaphragm of a patient, showing proliferating spindle cells with a bundle or flow pattern, determined by hematoxylin and eosin staining. Clusters of spindle cells were readily identifiable, and no nuclear atypia, mitotic activity or necrosis was evident; magnification, (A) x100 and (B) x400. Immunohistochemical examination showing that the tissue was (C) β-catenin and (D) B-cell lymphoma-2 positive.

salivary gland (9), parapharyngeal space (10) and paranasal sinuses (11). The present study reviewed numerous cases of SFT manifesting in locations outside the thoracic cavity, such as the thyroid, groin, bladder, sigmoid mesocolon and posterior superior iliac spine, locations that had not been previously reported. According to the literature (12), SFT is usually encountered in middle-aged people with an equal distribution between genders; however, it has also been reported in young patients (13). Consistent with these findings, the gender ratio in the present study was 0.95 (18 men and 19 women) and the mean age was 44.1 years. The symptoms varied depending on the lesions; the majority of patients (23/37) presented with physical symptoms. The diameter of SFTs is usually large (commonly >8cm) (14). In the present study, 50% patients had a tumor measuring >8 cm.

SFTs do not express any tumor markers, and diagnostic techniques include CT, MRI scans and color Doppler ultrasound, despite the fact that their results may not be specific (9). These imaging tests often provide the first clue to the identification of the tumors, depiction of local extent and invasion of adjacent structures, which is useful in guiding surgery. On CT scan, SFT appears as a well-defined, heterogeneous or homogeneous isodense mass, and shows moderate to marked enhancement following contrast administration (15,16). On color Doppler ultrasound, it has the appearance of a hypoecho, clear, and irregular mass (17). On MRI, it has been shown to exhibit intermediate signal intensity on T1WI images, and enhancement on T2WI images, which was in accordance with the findings of the present study (18,19). None of these methods, however, could achieve accurate diagnosis; the final diagnosis has been reported to rely on surgical resection and pathological examination (20,21).

In the present study, all patients underwent surgical resection. Macroscopically, the majority of SFTs appear as rounded, encapsulated masses of homogenous density, with a yellow/brown-to-white whorled appearance of the cut surface (22). Microscopically, SFTs are shown to be comprised of spindle or short spindle cells and varying quantities of vascular tissue (9). The micro and macroscopic results of the present study were in accordance with the findings of previous studies. Immunohistochemically, SFT shows immunoreactivity with vimentin and CD34, with the largest part of tumor also displaying positive results for bcl-2 and CD99; however, the specimens do not express EMA or S-100 proteins (23). The immunohistochemical analysis results of the current study validated the previous findings.

The primary treatment of SFT is surgical resection with negative margins (24). All patients from the present study underwent complete resection without adjuvant treatments, such as radiotherapy or chemotherapy. Tumors that cannot be completely excised or that show malignant histological features may respond to radiation and/or chemotherapy. Xue *et al* (25) described a case of non-recurrent malignant SFT of the nasal and paranasal areas, and found that the combination of cytoreductive surgery with intensity-modulated radiation and stereotactic body radiation therapies have a good result. Studies have also demonstrated that preoperative embolization may be employed prior to surgical resection for highly vascular tumors (26,27). Immunotherapy, for example with interferon, may also be effective (28).

A previous study showed that the prognosis of patients with SFT is favorable (29). Patients that underwent complete tumor resection showed 100% survival at a mean follow-up period of 1.9 years (29). In the present study, all 25 patients that received a complete follow-up were alive at the time of writing. The longest follow-up period among these patients was 130 months. The recurrence rate of SFT was 4%.

In conclusion, SFT is a rare systemic disease with no particular clinical manifestations. In the cases reviewed in the present study, CT and MRI scans and color Doppler ultrasound were important for the diagnosis of SFT; however, the final diagnosis relied on pathological and immunohistochemical examinations. Surgery was the primary treatment for SFT, and the prognosis following complete tumor resection was favorable.

## References

1. Klemperer P and Coleman BR: Primary neoplasms of the pleura. A report of five cases. *Am J Ind Med* 22: 1-31, 1992.
2. Gold JS, Antonescu CR, Hajdu C, Ferrone CR, Hussain M, Lewis JJ, Brennan MF and Coit DG: Clinicopathologic correlates of solitary fibrous tumors. *Cancer* 94: 1057-1068, 2002.
3. van Houdt WJ, Westerveld CM, Vrijenhoek JE, van Gorp J, van Coevorden F, Verhoef C and van Dalen T: Prognosis of solitary fibrous tumors: A multicenter study. *Ann Surg Oncol* 20: 4090-4095, 2013.
4. England DM, Hochholzer L and McCarthy MJ: Localized benign and malignant fibrous tumors of the pleura. A clinicopathologic review of 223 cases. *Am J Surg Pathol* 13: 640-658, 1989.
5. Ogawa K, Tada T, Takahashi S, Sugiyama N, Inaguma S, Takahashi SS and Shirai T: Malignant solitary fibrous tumor of the meninges. *Virchows Arch* 444: 459-464, 2004.
6. Saceda-Gutiérrez JM, Isla-Guerrero AJ, Pérez-López C, Ortega-Martínez R, Gómez de la Riva A, Gandia-González ML, Gutiérrez-Molina M and Rey-Herranz JA: Solitary fibrous tumors of the meninges: Report of three cases and literature review. *Neurocirugía (Astur)* 18: 496-504, 2007 (In Spanish).
7. Adeleye AO, Ogun OA and Ogun GO: Orbital solitary fibrous tumor. Another rare case from Africa. *Int Ophthalmol* 30: 315-318, 2010.
8. Kessler A, Lapinsky J, Berenholz L, Sarfaty S and Segal S: Solitary fibrous tumor of the nasal cavity. *Otolaryngol Head Neck Surg* 121: 826-828, 1999.
9. O'Regan EM, Vanguri V, Allen CM, Eversole LR, Wright JM and Woo SB: Solitary fibrous tumor of the oral cavity: Clinicopathologic and immunohistochemical study of 21 cases. *Head Neck Pathol* 3: 106-115, 2009.
10. Jeong AK, Lee HK, Kim SY and Cho KJ: Solitary fibrous tumor of the parapharyngeal space: MR imaging findings. *AJNR Am J Neuroradiol* 23: 473-475, 2002.
11. Kim TA, Brunberg JA, Pearson JP and Ross DA: Solitary fibrous tumor of the paranasal sinuses: CT and MR appearance. *AJNR Am J Neuroradiol* 17: 1767-1772, 1996.
12. Cho KJ, Ro JY, Choi J, Choi SH, Nam SY and Kim SY: Mesenchymal neoplasms of the major salivary glands: Clinicopathological features of 18 cases. *Eur Arch Otorhinolaryngol* 265 (Suppl 1): S47-S56, 2008.
13. Mathew GA, Ashish G, Tyagi AK, Chandrashekhara R and Paul RR: Solitary Fibrous Tumor of Nasal Cavity: A Case Report. *Iran J Otorhinolaryngol* 27: 307-312, 2015.
14. Huang SC, Li CF, Kao YC, Chuang IC, Tai HC, Tsai JW, Yu SC, Huang HY, Lan J, Yen SL, *et al*: The clinicopathological significance of NAB2-STAT6 gene fusions in 52 cases of intrathoracic solitary fibrous tumors. *Cancer Med* 5: 159-168, 2016.
15. Chis O and Albu S: Giant solitary fibrous tumor of the parotid gland. *Case Rep Med* 2014: 950712, 2014.
16. Li XM, Reng J, Zhou P, Cao Y, Cheng ZZ, Xiao Y and Xu GH: Solitary fibrous tumors in abdomen and pelvis: Imaging characteristics and radiologic-pathologic correlation. *World J Gastroenterol* 20: 5066-5073, 2014.
17. Park SB, Park YS, Kim JK, Kim MH, Oh YT, Kim KA and Cho KS: Solitary fibrous tumor of the genitourinary tract. *AJR Am J Roentgenol* 196: W132-W137, 2011.

18. Bauer JL, Miklos AZ and Thompson LD: Parotid gland solitary fibrous tumor: A case report and clinicopathologic review of 22 cases from the literature. *Head Neck Pathol* 6: 21-31, 2012.
19. Messa-Botero OA, Romero-Rojas AE, Chinchilla Olaya SI, Díaz-Pérez JA and Tapias-Vargas LF: Primary malignant solitary fibrous tumor/hemangiopericytoma of the parotid gland. *Acta Otorrinolaringol Esp* 62: 242-245, 2011 (In Spanish).
20. Hunt I, Ewanowich C, Reid A, Stewart K, Bédard EL and Valji A: Managing a solitary fibrous tumour of the diaphragm from above and below. *ANZ J Surg* 80: 370-371, 2010.
21. Kita Y: Pleural solitary fibrous tumor from diaphragm, being suspected of liver invasion; report of a case. *Kyobu Geka* 65: 338-340, 2012 (In Japanese).
22. Wang H, Chen P, Zhao W, Shi L, Gu X and Xu Q: Clinicopathological findings in a case series of abdominopelvic solitary fibrous tumors. *Oncol Lett* 7: 1067-1072, 2014.
23. Zhong Q and Yuan S: Total resection of a solitary fibrous tumor of the sellar diaphragm: A case report. *Oncol Lett* 5: 1783-1786, 2013.
24. Gengler C and Guillou L: Solitary fibrous tumour and haemangiopericytoma: Evolution of a concept. *Histopathology* 48: 63-74, 2006.
25. Xue Y, Chai G, Xiao F, Wang N, Mu Y, Wang Y and Shi M: Post-operative radiotherapy for the treatment of malignant solitary fibrous tumor of the nasal and paranasal area. *Jpn J Clin Oncol* 44: 926-931, 2014.
26. Zerón-Medina J, Rodríguez-Covarrubias F, García-Mora A, Guerrero-Hernandez M, Chablé-Montero F, Albores-Saavedra J and Medina-Franco H: Solitary fibrous tumor of the pelvis treated with preoperative embolization and pelvic exenteration. *Am Surg* 77: 112-113, 2011.
27. Botchu R, Khan AN, Adair W and Elabassy M: Solitary fibrous tumor made resectable after successful endovascular embolization. *J Gastrointest Cancer* 42: 287-291, 2011.
28. Cuello J and Brugués R: Malignant solitary fibrous tumor of the kidney: Report of the first case managed with interferon. *Case Rep Oncol Med* 2013: 564980, 2013.
29. Manglik N, Patil S and Reed MF: Solitary fibrous tumour of the parotid gland. *Pathology* 40: 89-91, 2008.