

Benign metastasizing leiomyoma and 18-FDG-PET/CT: A case report and literature review

YUSUKE SAWAI, TOSHIKI SHIMIZU, YUTA YAMANAKA, MAIKO NIKI and SHOSAKU NOMURA

First Department of Internal Medicine, Kansai Medical University, Moriguchi, Osaka 570-8507, Japan

Received August 23, 2016; Accepted March 10, 2017

DOI: 10.3892/ol.2017.6609

Abstract. Pulmonary benign metastasizing leiomyoma (PBML) is a rare disease entity that usually occurs in females of reproductive age with a previous history of uterine myoma. It is typically characterized by multiple pulmonary tumors consisting of benign leiomyoma cells. In the present study, two cases of PBML are discussed. The patient in each case underwent 2-deoxy-2-(fluorine-18)-fluoro-D-glucose positron emission tomography/computed tomography (18-FDG-PET/CT) scans. One patient demonstrated a lack of 18-FDG uptake and a quiescent clinical course. However, the second patient exhibited a markedly high uptake of 18-FDG and aggressive cell proliferation. The two tumors revealed significant differences in metabolic behavior and in clinical course; however, they were similar with regard to cellular appearance. A review of previous studies concerning the findings of 18-FDG-PET/CT in published cases of PBML was also conducted and is presented here.

Introduction

Pulmonary benign metastasizing leiomyoma (PBML) is a rare disease entity that usually occurs in females of reproductive age with a prior history of uterine myoma. PBML was first described by Steiner in 1939 (1). PBML is typically characterized by multiple pulmonary tumors containing benign leiomyoma cells (2). Patients are usually asymptomatic and the tumors grow gradually (3). In the present study, two cases of PBML are presented, each of which include the results of 2-deoxy-2-(fluorine-18)-fluoro-D-glucose positron emission tomography/computed tomography (18-FDG-PET/CT) scans. The first patient demonstrated an absence of 18-FDG uptake and a quiescent clinical course. However, the second patient

exhibited a markedly high uptake of 18-FDG and the aggressive proliferation of tumor cells was detected. The two tumors revealed significant differences in metabolic behavior and clinical course, yet were alike in regard to cellular appearance. A literature review on the findings of 18-FDG-PET/CT scans in previous published cases of PBML was also conducted and is discussed here.

Case

Case 1. A 38-year-old female was diagnosed with papillary adenocarcinoma of the thyroid gland following a fine-needle aspiration biopsy in Kansai Medical University Takii Hospital in July 2009. However, a CT scan of the chest revealed the presence of multiple nodules of varying sizes in each of the lungs (Fig. 1A). Consequently, an 18-FDG-PET/CT scan was performed. A lesion with high 18-FDG uptake [maximum standard uptake value (SUV_{max}), >4.9] was observed in the left lobe of the thyroid gland (Fig. 1B and C). However, the results revealed that none of the pulmonary nodules demonstrated 18-FDG uptake (SUV_{max} , <1.6; Fig. 1C and D). To elucidate whether the pulmonary nodules were metastatic, a CT-guided needle biopsy of the lungs was performed.

Histological examination was performed as part of routine clinical practice. Briefly, the 7- μ m thick sections obtained from formalin-fixed and paraffin-embedded tissues were used for further examination. Resected tissue was fixed in 10% formalin neutral buffer solution (Muto Pure Chemicals Co., Ltd., Tokyo, Japan) at room temperature overnight. Hematoxylin and eosin (H&E) staining was used according to standard clinical histological examination. Light microscopy (BM43/DP27, original magnification, x400; Olympus Corporation, Tokyo, Japan) was used for observation. H&E staining was performed with Tissue-Tek DRS Slide Stainer (Sakura Fine Tek Europe B.V., Flemington, Netherlands) according to manufacturer's protocol. Immunohistochemical staining for α SMA and Ki-67 was performed with Histofine Histostainer 36A (Nichirei Biosciences Inc., Tokyo, Japan) using primary antibodies against α SMA and Ki-67 according to manufacturer's protocol.

The 4 μ m thick sections obtained from formalin-fixed and paraffin-embedded tissues were deparaffinized in xylene and rehydrated in a graded series of alcohol to water. Antigen retrieval was performed using 10 mM citrate buffer (pH 6.0) at 121°C for 15 min. Sections were washed in TBS. Antigen

Correspondence to: Dr Toshiaki Shimizu, First Department of Internal Medicine, Kansai Medical University, 10-15 Fumizono-cho, Moriguchi, Osaka 570-8507, Japan
E-mail: shimizto@takii.kmu.ac.jp

Key words: benign metastasizing leiomyoma, 2-deoxy-2-(fluorine-18)-fluoro-D-glucose positron emission tomography/computed tomography

retrieval was not performed when examining the expression of α SMA. Sections were blocked with 3% H_2O_2 at room temperature for 10 min and then incubated for 1 h at room temperature with the antibodies against α SMA (catalog no. 712021; clone no. 1A4; pre-diluted working solution for Histostainer) or Ki-67 (catalog no. 718017; clone no. SP6; pre-diluted working solution for Histostainer) (both from Nichirei Biosciences Inc., Tokyo, Japan).

The sections were subsequently incubated with the Histofine Simple Stain MAX PO (Nichirei Biosciences Inc.) for 30 min at room temperature according to the manufacturer's protocol. Staining was visualized by adding 3,3'-diaminobenzidine (K5007; Dako; Agilent Technologies, Inc., Santa Clara, CA, USA) for 10 min at room temperature. Sections were counterstained with haematoxylin for 1 min and then dehydrated with a series of alcohols and xylene.

The lung biopsy tissue specimen revealed a disordered arrangement of spindle-shaped tumor cells (Fig. 2A), and immunohistochemical examination indicated that the cells stained positive for α -smooth muscle actin (α -SMA). The Ki-67 ratio was <1% (Fig. 2B and C). These findings were consistent with the phenotypic characteristics of benign leiomyoma (1). At the age of 37, the patient had experienced extensive genital bleeding due to a uterine myoma, and an emergency total hysterectomy with a right oophorectomy was performed. Histological examination of the preexisting uterine myoma tissue specimens, which were obtained during a previous surgical resection (Japan Community Health Care Organization Hoshigaoka Medical Center, Osaka, Japan), was performed as aforementioned. The results of the histological examination revealed the presence of intravascular leiomyomatosis, which is associated with the pathogenesis of PBML (4). Thus, a definitive diagnosis of PBML was established.

As the pulmonary lesions were not attributable to metastases of thyroid cancer, the patient underwent a subtotal thyroidectomy with a curative intention. The tumor-node-metastasis classification pathological stage of the tumor was identified to be pT1aN1aM0 (5). With regard to PBML, observation without the use of aggressive therapy is recommended when the tumor is clinically quiescent (3).

Case 2. A 62-year-old post-menopausal female was referred to Kansai Medical University Takii Hospital for an investigation due to the presence of numerous pulmonary nodules detected in a routine chest radiography in August 2013. The patient had experienced bilateral upper back pain for two weeks prior to the first appointment at this hospital. The patient had no history of uterine myoma. A chest CT revealed the presence of a tumor in the right upper lung that was 60 mm in diameter and numerous nodular lesions of varying sizes in each of the lungs, in addition to a soft tissue mass that was 70 mm in diameter in the left second rib (Fig. 3A). The parameters assessed included complete blood count and standard clinical laboratory examinations, and the expression levels of specific tumor markers were within normal limits, including carcinoembryonic antigen, serum cytokeratin-19 fragments and Pro-gastrin-releasing peptide. Contrast-enhanced magnetic resonance imaging of the head revealed a tumor in the left parietal lobe that was 20 mm in diameter, with an edema. As the patient was

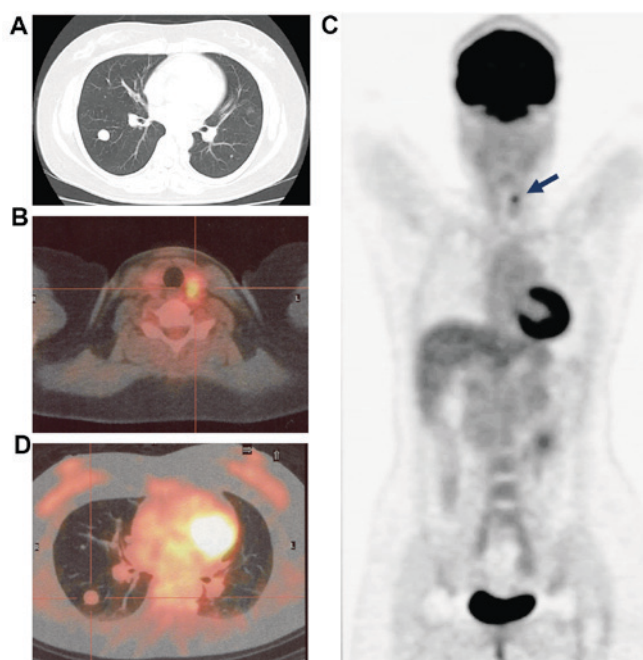

Figure 1. Radiological findings for case 1. (A) CT scan of the pulmonary nodule. (B) A lesion exhibiting high 18-FDG uptake ($\text{SUV}_{\text{max}} > 4.9$) was detected in the tumor of the left lobe of the thyroid gland (arrow). (C) The fusion image of 18-FDG-PET/CT in the coronal plane. Only one lesion in the thyroid gland exhibited a positive accumulation of 18-FDG (arrow). (D) The fusion image of 18-FDG-PET/CT in the horizontal plane. The pulmonary nodule demonstrated no significant 18-FDG uptake ($\text{SUV}_{\text{max}} < 1.6$). CT, computed tomography; 18-FDG-PET/CT, 2-deoxy-2-(fluorine-18)-fluoro-D-glucose positron emission tomography/CT; SUV_{max} , maximum standard uptake value.

suspected to have a lung cancer with pulmonary, bone and brain metastases, an 18-FDG-PET/CT scan was performed. The results indicated abnormally high 18-FDG uptake in the right upper lung tumor, the left third rib tumor, atlas vertebra, fourth thoracic vertebra, bilateral ilia and multiple bilateral pulmonary nodules in the lungs (Fig. 3B-D; SUV_{max} , 20.1). Subsequently, a CT-guided needle biopsy of the right upper lung tumor was performed. Histological examination of the lung biopsy tissue specimen revealed a disordered arrangement of spindle-shaped tumor cells with mild atypia (Fig. 2D). Immunohistochemical examination revealed that the cells stained positive for α -SMA (Fig. 2E). By contrast, CD34, S-100, estrogen receptor (ER) and progesterone receptor (PgR) expression was not detected in these cells. The Ki-67 ratio was <1% (Fig. 2F). These findings are consistent with the phenotypic characteristics of benign leiomyoma. In order to confirm the pathological diagnosis, an additional CT-guided needle biopsy of the tumor of the left rib was performed. The results of the second biopsy tissue specimen from the tumor of the left rib corroborated the findings from the first biopsy specimen obtained from the tumor in the right lung. Consequently, a definitive diagnosis of PBML was established. The patient received whole brain irradiation followed by palliative irradiation for the pulmonary nodules in the right upper lung and left second rib. However, no treatment response was observed and the tumors were identified to be growing (Fig. 4). After three months, the patient was re-admitted to hospital due to a consciousness

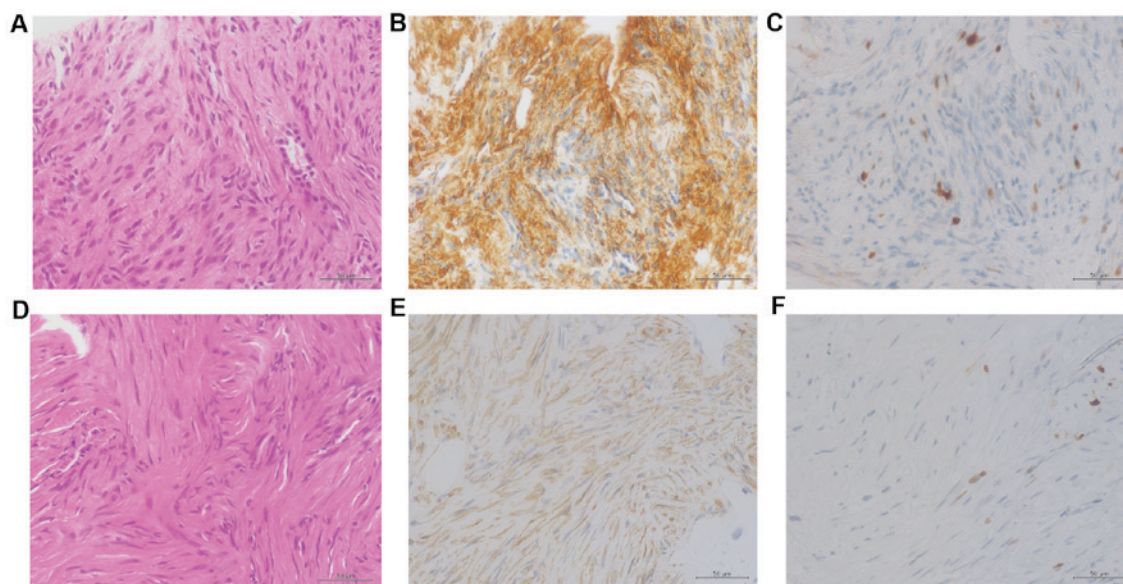

Figure 2. Histological findings of the biopsy tissue specimen. (A-C) The histological findings of the biopsy specimen from case 1. (D-F) The histological findings of the biopsy specimen from case 2. (A and D) Results of H&E staining. The tissue samples exhibited a similar appearance consisting of interlaced bundles of spindle shaped tumor cells. (B and E) Immunohistochemical staining for α -SMA. The tumor cells each stained positive for α -SMA. (C and F) Immunohistochemical staining for Ki-67 antigen. Staining for Ki-67 revealed positive expression in $<1\%$ of the two tumors. Original magnification, $\times 400$. H&E, hematoxylin and eosin. α -SMA α -smooth muscle actin.

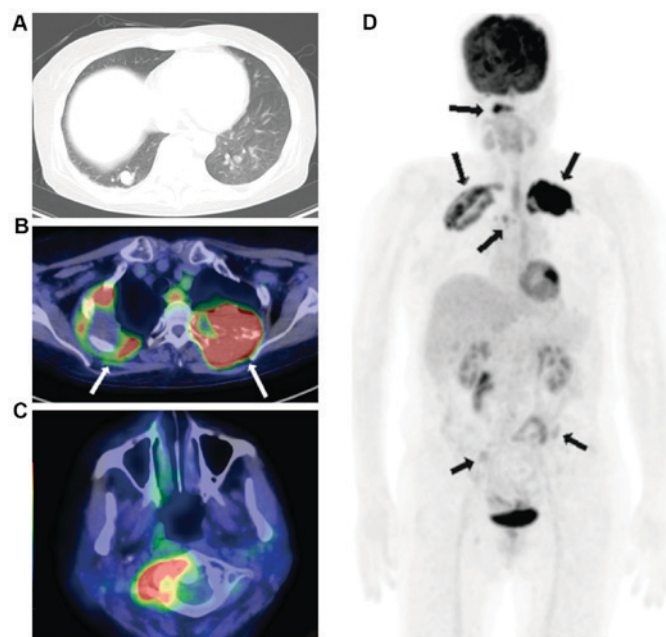

Figure 3. Radiological findings for case 2. (A) The image of CT for pulmonary nodule. (B) The fusion image of 18-FDG-PET/CT in horizontal plane. The left pulmonary nodule exhibited a notably high 18-FDG uptake ($SUV_{max} > 20.1$). The right pleural thickening also demonstrated marked 18-FDG uptake ($SUV_{max} > 10.1$). (C) A lesion exhibiting high 18-FDG uptake ($SUV_{max} > 12.1$) was detected in the right side of the atlas vertebra. (D) The fusion image of 18-FDG-PET/CT in the coronal plane. Numerous lesions had a positive accumulation of 18-FDG (arrows). CT, computed tomography; 18-FDG-PET/CT, 2-deoxy-2-(fluorine-18)-fluoro-D-glucose positron emission tomography/CT; SUV_{max} , maximum standard uptake value.

disorder. Corticosteroids and glycerin were administered, and the neurological symptoms were temporarily improved. However, the patient succumbed to septicemia with *Clostridium perfringens*.

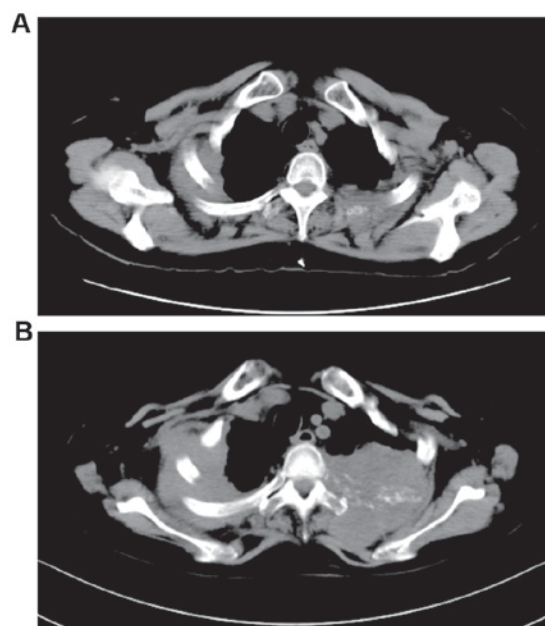

Figure 4. Time-dependent change in the radiological findings for Case 2. (A) The CT scan image of pleural thickening at the initial appointment. (B) The CT scan of pleural thickening at the time of readmission. CT, computed tomography.

Discussion

To date, the metabolic behavior of PBML in 18-FDG-PET/CT has attracted a high degree of interest. A number of previous reports have demonstrated that there is a lack of 18-FDG uptake in PBML. However, to the best of our knowledge, there has not yet been a systematic review with respect to the 18-FDG-PET/CT findings for PBML. Therefore, a literature review of prior case reports concerning patients with PBML

Table I. Characteristics of patients with PBML with 18-FDG-PET/CT findings.

Author, year	Age	Status	FDG uptake (SUV _{max})	Ki-67 index	ER	PgR	(Refs.)
Chan <i>et al</i> , 2005							(6)
Case 1	49	Pre	No uptake (<i>ca.</i> 1.4)	NE	+	+	
Case 2	45	HRT	No uptake (<i>ca.</i> 2.0)	NE	NE	NE	
Moon <i>et al</i> , 2009	52	Post	No uptake (NE)	NE	+	+	(7)
di Scioscio <i>et al</i> , 2009	64	HRT	No uptake (NE)	<1%	+	+	(8)
Lee, 2007	51	NE	No uptake (NE)	NE	NE	NE	(9)
Londero <i>et al</i> , 2008	52	HRT	Low uptake (NE)	NE	+	+	(10)
Kasai <i>et al</i> , 2009	53	HRT	No uptake (NE)	NE	-	+	(11)
Lin <i>et al</i> , 2010							(12)
Case 1	38	NE	Low uptake (0.2-2.2)	NE	NE	NE	
Case 2	37	HRT	Non avid (0.7-2.9)	NE	NE	NE	
Clément-Duchêne <i>et al</i> , 2010	55	HRT	No uptake (NE)	NE	NE	NE	(13)
Lin and Bradshaw, 2010	44	Pre	No uptake (NE)	NE	+	+	(14)
Caminati <i>et al</i> , 2011	69	NE	No uptake (NE)	NE	+	+	(15)
Ogawa <i>et al</i> , 2011	65	NE	Low uptake (<i>ca.</i> 3.8)	NE	NE	NE	(16)
Yoon <i>et al</i> , 2011	34	Pre	Faint uptake (NE)	NE	NE	NE	(17)
Ni <i>et al</i> , 2012	46	NE	Non avid (<i>ca.</i> 3.1)	NE	NE	NE	(18)
Nakajo <i>et al</i> , 2012	50	HRT	No uptake (<i>ca.</i> 1.5)	<1%	+	+	(19)
Fu <i>et al</i> , 2012	46	HRT	No uptake (NE)	<5%	NE	+	(20)
Alraiyes <i>et al</i> , 2013	40	HRT	No uptake (NE)	NE	+	+	(21)
Okabe <i>et al</i> , 2013	47	Pre	No uptake (NE)	NE	+	NE	(22)
Tsunooka <i>et al</i> , 2013							(23)
Case 1	51	NE	No uptake (NE)	<1%	+	+	
Case 2	58	HRT	No uptake (NE)	<1%	+	+	
Mogi <i>et al</i> , 2013	35	NE	No uptake (NE)	NE	+	+	(24)
Chen <i>et al</i> , 2013							(25)
Case 1	47	NE	No uptake (NE)	NE	+	+	
Case 2	47	HRT	Moderately (NE)	<3%	+	+	
Case 3	53	NE	Moderately (NE)	<5%	+	+	
Ağaçkiran <i>et al</i> , 2013	44	HRT	Increased (1.92-4.60)	<3%	+	+	(26)
Loukeri <i>et al</i> , 2014	47	Pre	Low uptake (<i>ca.</i> 2.2)	<3%	+	NE	(27)
Jeon <i>et al</i> , 2013	57	HRT	Low uptake (NE)	NE	+	+	(28)
Okita <i>et al</i> , 2013	44	HRT	No uptake (NE)	NE	NE	NE	(29)
Jin <i>et al</i> , 2013	43	HRT	Minimal (0.9-1.8)	<1%	+	+	(30)
Taftaf <i>et al</i> , 2014	52	HRT	Positive uptake (NE)	NE	+	NE	(31)
Ma and Cao, 2015	45	HRT	No uptake (NE)	<1%	+	+	(32)
Wei <i>et al</i> , 2015	47	HRT	No uptake (NE)	<5%	NE	NE	(3)
Wang <i>et al</i> , 2016	48	NE	Low uptake (0.5-2.1)	NE	NE	NE	(33)
Present case-1	38	HRT	No uptake (<1.6)	<1%	NE	NE	
Present case-2	62	Post	High uptake (20.1)	<1%	-	-	

ER, estrogen receptor; PgR, progesterone receptor; HRT, hysterectomy; Pre, premenopausal; Post, postmenopausal; NE, not evaluated; *ca.*, circa; 18-FDG-PET/CT, 2-deoxy-2-(fluorine-18)-fluoro-D-glucose positron emission tomography/computed tomography; SUV_{max}, maximum standard uptake value.

and 18-FDG-PET/CT findings was conducted. In total, 34 cases were identified in 29 reports (3,6-33). In addition to these 34 cases, the present two cases were added and a total of 36 cases of PBML were reviewed. The results are summarized in Table I. The median age of the patients included was 47 years (range, 34-69 years). A total of 5 patients were pre-menopausal,

2 were post-menopausal and 19 patients had previously received a hysterectomy. The conditions of the reproductive systems of the remaining 10 patients were unconfirmed. All of the total 36 cases were of benign leiomyoma. However, only one patient exhibited malignant transformation (16). With regard to the 18-FDG-PET/CT findings, the accumulation of

18-FDG varied significantly. According to the discretion of the researchers, the patients were assigned into the following three groups: No (minimal) uptake, low (moderate) uptake and high (positive) uptake. A total of 25 patients (69.4%) were assigned to the no uptake group, 8 patients (22.2%) were assigned to the low uptake group and 3 patients (8.3%) were assigned to the high uptake group. However, only one patient out of those 3 had a tumor that demonstrated aggressive behavior. The SUV_{max} values were identified in 13/36 cases and the median value was determined to be 2.2 (range, 1.4-20.1). The Ki-67 proliferation index ranged from 0-5% in those 13 cases and a total of 7/13 cases had a Ki-67 index <1%. Consequently, there was no significant correlation observed between the uptake of 18-FDG in the tumors and the Ki-67 index. The expression of ER and PgR within the tumors was also assessed. In total, 21/23 patient tissue samples exhibited positive staining for ER (91.3%) and 20/21 had positive staining for PgR (95.2%). However, the patient in case 2 was determined to be double negative for ER and PgR.

It has previously been reported that 18-FDG-PET/CT is useful for distinguishing malignant leiomyosarcoma from benign leiomyoma (34,35). In general, SUV values for leiomyosarcoma were observed to be significantly greater than those for leiomyoma. However, numerous reports for 18-FDG-avid leiomyoma were also identified (36-38). Furthermore, a series of comprehensive analyses for those patients who underwent 18-FDG-PET/CT revealed that small proportion of benign uterine leiomyomas exhibited positive 18-FDG uptake. In the present study, a case of 18-FDG-avid PBML is detailed. Summarizing previous studies indicated that 33 PBML cases involved 18-FDG non-avid tumors, and only 3 were 18-FDG-avid tumors. No particular phenotype was identified to be associated with 18-FDG-avid PBML. Further investigations are required in order to improve present understanding of the biological characteristics of PBML, thus leading to its optimal management.

References

- Steiner PE: Metastasizing fibroleiomyoma of the uterus: Report of a case and review of the literature. *Am J Pathol* 15: 89-110, 1939.
- Ki EY, Hwang SJ, Lee KH, Park JS and Hur SY: Benign metastasizing leiomyoma of the lung. *World J Surg Oncol* 11: 279, 2013.
- Wei WT and Chen PC: Benign metastasizing leiomyoma of the lung: A case report and literature review. *Oncol Lett* 10: 307-312, 2015.
- Mahmoud MS, Desai K and Nezhat FR: Leiomyomas beyond the uterus; benign metastasizing leiomyomatosis with paraaortic metastasizing endometriosis and intravenous leiomyomatosis: A case series and review of the literature. *Arch Gynecol Obstet* 291: 223-230, 2015.
- Wada N, Nakayama H, Suganuma N, Masudo Y, Rino Y, Masuda M and Imada T: Prognostic value of the sixth edition AJCC/UICC TNM classification for differentiated thyroid carcinoma with extrathyroid extension. *J Clin Endocrinol Metab* 92: 215-218, 2007.
- Chan JW, Law WL, Cheung SO, Lee MP, Ng CK, Lee S, Ko KM, Ma CC, Liu JY, Chan TM and Mok TY: Benign metastasizing leiomyoma: A rare but possible cause of bilateral pulmonary nodules in Chinese patients. *Hong Kong Med J* 11: 303-306, 2005.
- Moon H, Park SJ, Lee HB, Kim SR, Choe YH, Chung MJ, Jin GY and Lee YC: Pulmonary benign metastasizing leiomyoma in a postmenopausal woman. *Am J Med Sci* 338: 72-74, 2009.
- di Scioscio V, Feraco P, Miglio L, Toni F, Malvi D, Pacilli AM, Fasano L, Fabbri M and Zompatori M: Benign metastasizing leiomyoma of the lung: PET findings. *J Thorac Imaging* 24: 41-44, 2009.
- Lee SM: Incidental multiple pulmonary nodules: Benign metastasizing leiomyoma and ^{18}F -FDG PET/CT. *Nucl Med Mol Imaging* 41: 258-259, 2007.
- Londero AP, Perego P, Mangioni C, Lellé RJ, Londero F and Marchesoni D: Locally relapsed and metastatic uterine leiomyoma: A case report. *J Med Case Rep* 2: 308, 2008.
- Kasai Y, Masuya D, Matsuoka H, Yoshimatsu H and Suzuki Y: Value of FDG-PET in a case of benign metastasizing leiomyoma. *The Jpn Assoc Chest Surg* 23: 871-874, 2009.
- Lin X, Fan W, Lang P, Hu Y, Zhang X and Sun X: Benign metastasizing leiomyoma identified using ^{18}F -FDG PET/CT. *Int J Gynaecol Obstet* 110: 154-156, 2010.
- Clément-Duchêne C, Vignaud JM, Régent D and Martinet Y: Benign metastasizing leiomyoma with lung cystic lesions and pneumothoraces: A case report. *Resp Med CME* 3: 183-185, 2010.
- Lin TK and Bradshaw DA: Benign metastasizing leiomyoma in a patient without gynecologic symptoms. *Chest* 138: 89A, 2010.
- Caminati A, Cavazza A, Mirenda MR and Harari S: A 69-year-old female with multiple, bilateral pulmonary nodules. *Eur Respir Rev* 20: 56-59, 2011.
- Ogawa M, Hara M, Ozawa Y, Moriyama S, Yano M, Shimizu S and Shibamoto Y: Benign metastasizing leiomyoma of the lung with malignant transformation mimicking mediastinal tumor. *Clin Imaging* 35: 401-404, 2011.
- Yoon G, Kim TJ, Sung CO, Choi CH, Lee JW, Lee JH, Bae DS and Kim BG: Benign metastasizing leiomyoma with multiple lymph node metastasis: A case report. *Cancer Res Treat* 43: 131-133, 2011.
- Ni Y, Shi G, Wan H, Shen J, Jiang X and Yuan F: Pulmonary benign metastasizing leiomyoma: Case report and review of the literature. *Clin Exp Obstet Gynecol* 39: 249-251, 2012.
- Nakajo M, Nakayama H, Sato M, Fukukura Y, Nakajo M, Kajiya Y, Yanagi M, Tabata K and Higashi M: FDG-PET/CT finding of benign metastasizing leiomyoma of the lung. *Acta Radiol Short Rep* 1: pii: arsr.2012.120012, 2012.
- Fu Y, Li H, Tian B and Hu B: Pulmonary benign metastasizing leiomyoma: A case report and review of the literature. *World J Surg Oncol* 10: 268, 2012.
- Alraiyes AH, Kheir F, Hirsh S, Salerno D, Bernal-Green L and Daroca P: A 40-year-old woman with multiple lung nodules. *Chest* 143: 1826-1829, 2013.
- Okabe R, Shoji T and Huang CL: Benign metastasizing leiomyoma of the lung with spontaneous pneumothorax. *Thorac Cardiovasc Surg Rep* 2: 26-28, 2013.
- Tsunooka N, Hirayama K and Inazawa K: Benign lung metastasizing leiomyoma: A report of 2 cases. *Nihon Rinsho Geka Gakkai Zasshi (Journal of Japan Surgical Association)* 74: 2428-2433, 2013.
- Mogi A, Hirato J, Kosaka T, Yamaki E and Kuwano H: Benign metastasizing leiomyoma of the lung: Report of a case. *Gen Thorac Cardiovasc Surg* 61: 719-722, 2013.
- Chen S, Zhang Y, Zhang J, Hu H, Cheng Y, Zhou J, Shen L and Chen H: Pulmonary benign metastasizing leiomyoma from uterine leiomyoma. *World J Surg Oncol* 11: 163, 2013.
- Ağaçkiran Y, Findik G, Ustün LN, Aydoğdu K and Kaya S: Pulmonary benign metastasizing leiomyoma: An extremely rare case. *Türk Patoloji Derg*: Apr 9, 2014 (Epub ahead of print).
- Loukeri AA, Pantazopoulos IN, Tringidou R, Giampoudakis P, Valaskatzi A, Loukeri PA and Kampolis CF: Benign metastasizing leiomyoma presenting as cavitating lung nodules. *Respir Care* 59: e94-e97, 2014.
- Jeon HW, Choi SH, Sung SW and Park JK: Pulmonary benign metastasizing leiomyoma: Report of three cases. *World J Surg Oncol* 11: 281, 2013.
- Okita R, Yasuda K, Nojima Y, Maeda A, Yukawa T, Saisho S, Shimizu K, Akiyama T, Miyagi Y, Oda T and Nakata M: CT, MRI and ^{18}F -FDG PET-CT findings of pulmonary benign metastasizing leiomyoma: A case report. *Open J Thoracic Surg* 3: 127-129, 2013.
- Jin X, Meng Y, Zhu Z, Jing H and Li F: Elevated ^{99m}Tc 3PRGD2 activity in benign metastasizing leiomyoma. *Clin Nucl Med* 38: 117-119, 2013.
- Taftaf R, Starnes S, Wang J, Shipley R, Namad T, Khaled R and Abdel Karim N: Benign metastasizing leiomyoma: A rare type of lung metastases-two case reports and review of the literature. *Case Rep Oncol Med* 2014: 842801, 2014.

32. Ma H and Cao J: Benign pulmonary metastasizing leiomyoma of the uterus: A case report. *Oncol Lett* 9: 1347-1350, 2015.
33. Wang HC, Wang YB, Chen XH and Cui LL: Uterine intravenous leiomyomatosis with intracardiac extension and pulmonary benign metastases on FDG PET/CT: A case report. *Korean J Radiol* 17: 289-294, 2016.
34. Schwarzbach MH, Dimitrakopoulou-Strauss A, Willeke F, Hinz U, Strauss LG, Zhang YM, Mechtersheimer G, Attigah N, Lehnert T and Herfarth C: Clinical value of [18-F] fluorodeoxyglucose positron emission tomography imaging in soft tissue sarcomas. *Ann Surg* 231: 380-386, 2000.
35. Nagamatsu A, Umesaki N, Li L and Tanaka T: Use of 18F-fluorodeoxyglucose positron emission tomography for diagnosis of uterine sarcomas. *Oncol Rep* 23: 1069-1076, 2010.
36. Ak I, Ozalp S, Yalcin OT, Zor E and Vardareli E: Uptake of 2-[18F]fluoro-2-deoxy-D-glucose in uterine leiomyoma: Imaging of four patients by coincidence positron emission tomography. *Nucl Med Commun* 25: 941-945, 2004.
37. Shida M, Murakami M, Tsukada H, Ishiguro Y, Kikuchi K, Yamashita E, Kajiura H, Yasuda M and Ide M: F-18 fluorodeoxyglucose uptake in leiomyomatous uterus. *Int J Gynecol Cancer* 17: 285-290, 2007.
38. Vriens D, de Geus-Oei LF, Flucke UE, van der Kogel AJ, Oyen WJ, Vierhout ME and van der Meer JW: Benign uterine uptake of FDG: A case report and review of literature. *Neth J Med* 68: 379-380, 2010.