

CT and MR imaging features in phosphaturic mesenchymal tumor-mixed connective tissue: A case report

ZHENSHAN SHI^{1*}, YIQIONG DENG^{2*}, XIUMEI LI¹, YUEMING LI¹,
DAIRONG CAO¹ and VIKASH SAHADEO COOSSA³

¹Department of Radiology, First Affiliated Hospital of Fujian Medical University;

²Department of Radiology, Fuzhou Children's Hospital; ³Fujian Medical University, Fuzhou, Fujian 350005, P.R. China

Received July 12, 2017; Accepted December 19, 2017

DOI: 10.3892/ol.2018.7945

Abstract. Phosphaturic mesenchymal tumor-mixed connective tissue (PMT-MCT) is rare and usually benign and slow-growing. The majority of these tumors is associated with sporadic tumor-induced osteomalacia (TIO) or rickets, affect middle-aged individuals and are located in the extremities. Previous imaging studies often focused on seeking the causative tumors of TIO, not on the radiological features of these tumors, especially magnetic resonance imaging (MRI) features. PMT-MCT remains a largely misdiagnosed, ignored or unknown entity by most radiologists and clinicians. In the present case report, a review of the known literature of PMT-MCT was conducted and the CT and MRI findings from three patient cases were described for diagnosing the small subcutaneous tumor. Typical MRI appearances of PMT-MCT were isointense relative to the muscles on T1-weighted imaging, and markedly hyperintense on T2-weighted imaging containing variably flow voids, with markedly heterogeneous/homogenous enhancement on post contrast T1-weighted fat-suppression imaging. Short time inversion recovery was demonstrated to be the optimal sequence in localizing the tumor.

Introduction

Phosphaturic mesenchymal tumor (PMT) is a polymorphous group of extremely rare mesenchymal tumors that often result in hypophosphatemic osteomalacia/rickets, caused by the overproduction of the phosphaturic hormone fibroblast growth factor 23 (FGF23) (1-7). PMTs occur more frequently in

middle-aged adults, although the age of the patients can range from 3 to 73 years, and are originated predominantly from soft tissue or bone involving a single site (8,9). The vast majority of PMTs are benign, small, subcutaneous and undetectable on physical examination (10-12). The female to male ratio in patients with PMT is 1:1.2. The most common subtype of PMT is the mixed connective tissue, which accounts for >70% of cases (13).

Historically, it has been documented that many kinds of mesenchymal neoplasms have been classically associated with tumor-induced osteomalacia (TIO) (14,15). TIO, also known as oncogenic osteomalacia, is a rare paraneoplastic syndrome in which vitamin D-resistant osteomalacia occurs due to the presence of a tumor (16). Therefore, in addition to distinguishing the four different histological subtypes of PMTs previously described (17), it is more important to discriminate this neoplasm from other vascular tumors preoperatively. Furthermore, these tumors frequently occur in variable odd locations making discovery very difficult. As a consequence, these tumors remain a largely misdiagnosed, ignored or unknown entity by most radiologists and clinicians.

Owing to the rarity of PMT, our knowledge of imaging features of this entity has come mostly from the context of case reports or very small case series in the endocrinology, osteology, nuclear medicine, and pathology literature. There have been >300 cases of PMTs described in the literature so far (16). While many of these studies have focused on the pathologic characterization and whole-body imaging modalities of choice in the investigation of PMTs, to the best of our knowledge, there have been no prior reports on the computed tomography (CT) and magnetic resonance imaging (MRI) features of PMTs in the radiology literature. Based on clinical and laboratory examination, musculoskeletal radiologists can originally make the diagnosis of PMTs given the typical CT and MRI findings, but unfortunately the diagnosis has appeared to be often delayed in the radiology community.

To overcome this diagnostic problem, the current study discusses three cases of PMT-MCT in the soft tissue using routine MRI examination. All three patients presented with nonspecific clinical presentation, including diffuse pain, myalgia, muscle spasms, muscle weakness and fatigue. In the current case report, the CT and MRI findings of the three patient cases, for diagnosing the soft-tissue tumor, are

Correspondence to: Dr Dairong Cao, Department of Radiology, First Affiliated Hospital of Fujian Medical University, 20 Cha-Zhong Road, Fuzhou, Fujian 350005, P.R. China
E-mail: shizhenshan@fjmu.edu.cn

*Contributed equally

Key words: oncogenic osteomalacia, phosphaturic mesenchymal tumor, magnetic resonance imaging, computed tomography

described. Furthermore, a comprehensive review of the clinicopathological features of PMTs that have been previously reported in the medical literature is discussed.

Case report

Case 1. A 59-year-old male presented with a five-year history of fatigue and generalized muscle pain (Table I). He was admitted to the First Affiliated Hospital of Fujian Medical University (Fuzhou, China) in August 2016. The long-term muscle pain became increasingly worse with temporary relief from physiotherapy and analgesics. Routine blood test was performed at the time of admission with the results of hypophosphatemia, normal calcium and parathyroid hormone (PTH) levels (Table II). Slightly elevated cystatin-C and an elevation of alkaline phosphatase (ALP) were noted (Table II). The preoperative bone metabolism markers were presented in Table III. A clinical diagnosis of hypophosphatemic osteomalacia of unknown etiology was considered and treatment with oral phosphorus and high-dose vitamin D was initiated. A whole-body Tc bone scintigraphy scan was performed as a first step and no lesions were identified. Additional whole-body ^{18}F -fluorodeoxyglucose (FDG) positron emission tomography (PET)/CT scan was ordered to detect the causative tumor. A promising focus of intense FDG uptake was detected in the right ankle (Fig. 1). The CT scan revealed a small round homogeneous soft-tissue mass, which was located between the distal end of the tibia and fibula and thought to be a PMT (Fig. 2). Subsequent MRI revealed a small subcutaneous tumor (1.2x1.1x0.9 cm), which appeared isointense to the muscles on T1-weighted imaging, slightly hyperintense on T2-weighted imaging, markedly hyperintense on short tau inversion recovery (STIR) coronal imaging (Fig. 3), and displayed homogeneous enhancement on postcontrast T1-weighted fat-suppression imaging (Fig. 4). The tumor was radically resected and diagnosed as PMT-MCT pathologically (Fig. 5; Table IV). Table V lists the levels of postoperative bone metabolism markers and ALP at 8 months following surgery. Muscle pain was relieved quickly after the operation, and serum phosphorus levels gradually recovered to normal.

Case 2. A 52-year-old female presented with left posterior chest pain for the duration of ten years. She was admitted to the First Affiliated Hospital of Fujian Medical University (Fuzhou, China) in July 2008. Further physical examination revealed a large left chest wall tumor involving the 9-11th ribs. The serum bone metabolism markers were presented in Table III. A whole-body Tc bone scintigraphy scan was used to identify a potential tumor of osteomalacia. An area of abnormal absence of uptake in the 10th rib and slight increased uptake in the 9th and 11th rib were observed. The patient was subsequently referred for plain CT and contrast-enhanced MRI scans for evaluation. The axial CT of the chest revealed a large poorly circumscribed mass (14x9x8 cm). The lesion appeared heterogeneously hypointense on T1WI, hyperintense on fat-saturated T2WI containing prominent vascular flow voids, and marked heterogeneous enhancement on fat-saturated T1-weighted sequences (Fig. 6). Surgical resection of the lesion was conducted, and the pathologic findings confirmed a PMT-MCT with no evidence of malignancy (Fig. 7; Table IV). Table V lists

the levels of postoperative bone metabolism markers and ALP at 8 months following surgery. The patient recovered well during the postoperative period, and the chest pain diminished over time. Furthermore, preoperative serum phosphate levels were marked low at 0.38 mmol/l (normal range, 0.81-1.55 mmol/l) and the levels normalized to 1.1 mmol/l at 2 months after the surgery (Table II).

Case 3. A 59-year-old female presented with left chest muscle spasms with pain which worsened progressively for the duration of one year. She was admitted to the First Affiliated Hospital of Fujian Medical University (Fuzhou, China) in April 2016. On admission, no significant abnormality was observed on physical examination. No muscle atrophy was found initially. Laboratory data disclosed hypophosphatemia with a serum phosphorus level of 0.68 mmol/l (normal range, 0.81-1.55 mmol/l), with normal serum PTH and calcium levels (Table II). Urinary excretion of phosphorus over 24 h increased to 8.91 mmol/l (normal range, 0.96-1.62 mmol/l).

Radiographs of her bones revealed diffused demineralization and DEXA bone densitometry scan revealed marked decrease of bone density in both lumbar spine (0.751 g/cm²; T-score, -3.6) and left femoral neck (0.439 g/cm²; T-score, -4.5). A whole-body Tc bone scintigraphy scan was performed and it demonstrated a focal area of increased uptake in the 10th rib. The patient began taking phosphorus and high-dose vitamin D orally. One month later, her condition did not improve considerably. Extensive radiology evaluation including CT and MR scan was performed. Axial CT scan revealed a small soft-tissue mass (1.5x1.5x0.5 cm) in the lower posterior chest wall. The neoplasm appeared homogeneously isointense on T1WI, hyperintense on fat-saturated T2WI (Fig. 8), and marked homogeneous enhancement on fat-saturated T1-weighted sequences. Subsequent surgical resection was conducted, and the neoplasm was removed and the surgical specimen was pathologically diagnosed to be a PMT-MCT (Fig. 9; Table IV). Four days after the operation serum phosphorus levels normalized to 0.82 mmol/l, and one month after the operation muscle pain was completely relieved. Table V lists the levels of postoperative ALP at 8 months after surgery.

Discussion

Clinicopathological features and tumor detection. The clinical symptoms of PMTs are nonspecific and typically include, but not limited to, diffused pain, muscle weakness, pathologic bone fracture, motor weakness, skeletal deformities, height loss and generalized debilitated state secondary to osteomalacia (18-24). In addition, patients often present with a firm, slow-growing, unpalatable soft-tissue mass when the tumors arise within the extremities (25-27). Approximately 53% of reported cases occur in the bone, ~45% in soft tissue, and ~2% in the skin (28-32). The typical biochemical parameters are hypophosphatemia resulting from renal phosphate wasting, an inappropriately low serum 1,25-dihydroxyvitamin D₃, normal 25-hydroxyvitamin D₃, normal or slightly low serum calcium and elevated ALP levels (8,25,33-35). The clinical and biochemical characteristics of the patients presented in the current report were similar to those observed in previously published literature, in which the tumor was situated elsewhere

Table I. Patient demographics and phosphaturic mesenchymal tumor diagnostic characteristics.

Patient	Age at time of diagnosis (years)	Sex	Tumor location (soft tissue)	Size (cm)	Presenting symptom	Time to diagnosis (years)	Pathologic fracture
Case 1	59	Male	Right ankle joint	1.2x1.1x0.9	Fatigue, generalized muscle pain	5	No
Case 2	52	Female	Left posterior chest	14.0x9.0x8.0	Left posterior chest pain	10	No
Case 3	59	Female	Left posterior chest	1.5x1.5x0.5	Left chest noticed muscle spasms with pain	1	No

Table II. Preoperative laboratory values.

Patient	Serum phosphate (mmol/l)	Calcium (mmol/l)	PTH (pmol/l)	CRP (mg/l)	ALP (U/l)	ESR (mm/h)	Cystatin-C (mg/l)	GFR (ml/min)	Urine Bence-Jones protein	Treatment	Postoperative serum phosphate (mmol/l)
Case 1	0.46	2.20	4.36	1.87	294	17	1.12	125.96	Negative	Surgery	1.28
Case 2	0.38	2.31	5.32	2.65	334	3	0.56	175.70	Negative	Surgery	1.1
Case 3	0.52	2.17	5.83	3.41	282	22	n/a	81.42	Negative	Surgery	0.82
Normal range	0.81-1.55	2.03-2.54	1.6-6.9	0-8	45-125	0-15	0.40-1.10	>80			0.81-1.55

PTH, Parathyroid Hormone; CRP, C-reactive protein; ALP, alkaline phosphatase; ESR, erythrocyte sedimentation rate; GFR, glomerular filtration rate; n/a, not available.

Table III. Preoperative bone mineralism markers.

Patient	Total 25-hydroxy vitamin D (ng/ml)	Osteocalcin (ng/ml)	Beta-CrossLaps (ng/ml)	TPINP (ng/ml)
Case 1	35.09	33.09	0.95	103.60
Case 2	5.6	19.77	0.599	39.61
Normal range	20-70 (<5 marked decrease; 5-10 modest decrease; 10-20 slight decrease; >200 intoxication)	14-46	0-0.704	16.89-65.491 (pre-menopause, 5.13-58.59; post-menopause with HRT treatment, 14.28-58.92; post-menopause without HRT treatment, 20.25-76.31)

TPINP, total procollagen type 1 N-terminal propeptide; HRT, hormone replacement therapy.

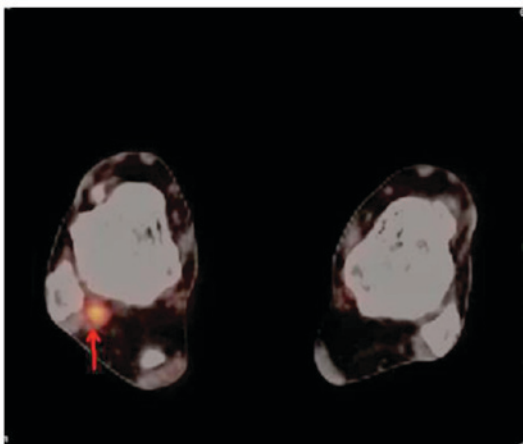

Figure 1. Axial ^{18}F -FDG PET/CT scan reveals a small subcutaneous focus of intense FDG uptake (red arrow) in the right ankle. FDG, fludeoxyglucose; PET/CT, positron emission tomography/computed tomography.

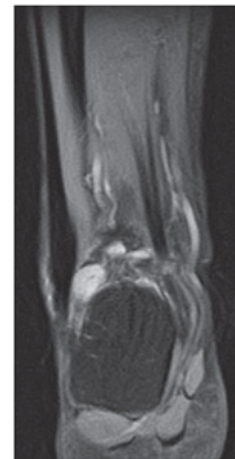

Figure 3. A phosphaturic mesenchymal tumor-mixed connective tissue with small tumor size appears markedly uniform hyperintense on short tau inversion recovery coronal imaging.

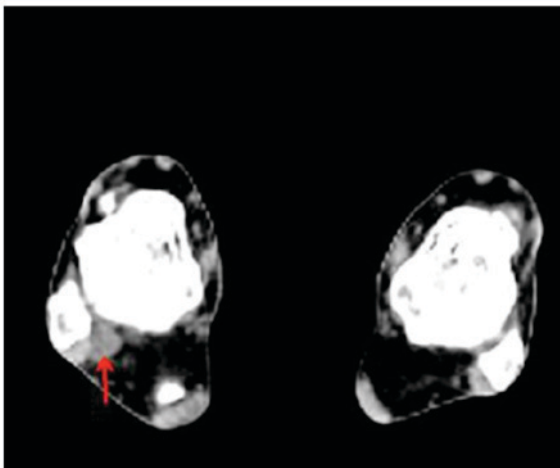

Figure 2. Computed tomography scan reveals a small round homogeneous isodense soft-tissue mass (1.2x1.1x0.9 cm; red arrow) located between the distal end of the tibia and fibula.

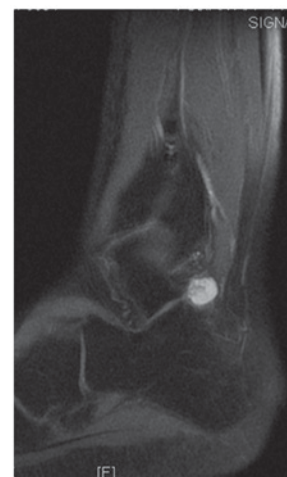

Figure 4. A phosphaturic mesenchymal tumor-mixed connective tissue displays homogeneous vivid enhancement on postcontrast T1-weighted fat-suppression imaging.

in the body. In case 1, a slightly elevated serum Cystatin-C was also observed, associated with renal tubule damage.

Pathologically, four morphologic patterns of PMTs have been described and widely accepted: primitive-appearing

mixed connective tissue, osteoblastoma-like, nonossifying fibroma-like, and ossifying fibroma-like (10,11,17,36,37). It is now believed that the latter three variants may reflect

Table IV. Pathological features and imaging modalities.

Patient	Histopathological diagnosis	Immunohistochemical findings										Imaging
		BCL2	Vimentin	CD68	CD56	SMA	CK	P63	EMA	KI67	S-100	
Case 1	PMT-MCT	+	+	+	+	-	-	-	-	+ 5%	-	Tc bone scintigraphy+ PET/CT+MRI
Case 2	PMT-MCT		+	+	+	-	-		-	+ 5%	-	Tc bone scintigraphy+CT+MRI
Case 3	PMT-MCT	+	+	+	+	+	-	+		2%		Tc bone scintigraphy+CT+MRI

PMT-MCT, phosphaturic mesenchymal tumors-mixed connective tissue; SMA, smooth muscle actin; CK, cytokeratin; P63, tumor protein 63; EMA, epithelial membrane antigen; PET/CT, positron emission tomography/computed tomography; MRI, magnetic resonance imaging.

Table V. Postoperative (8 months) bone metabolism marker and ALP levels.

Patient	Total 25-hydroxy vitamin D (ng/ml)	Osteocalcin (ng/ml)	beta-CrossLaps (ng/ml)	TPINP (ng/ml)	ALP (U/l)
Case 1	28.27	35.12	0.65	38.27	199
Case 2	9.25	17.54	0.43	39.61	223
Case 3	-	-	-	-	207
Normal range	20-70 (<5 marked decrease; 5-10 modest decrease; 10-20 slight decrease; >200 intoxication)	14-46	0-0.70	16.89-65.491 (pre-menopause, 5.13-58.59; post-menopause with HRT treatment, 14.28-58.92; post-menopause without HRT treatment, 20.25-76.31)	45-125

ALP, alkaline phosphatase; TPINP, total procollagen type 1 N-terminal propeptide; HRT, hormone replacement therapy.

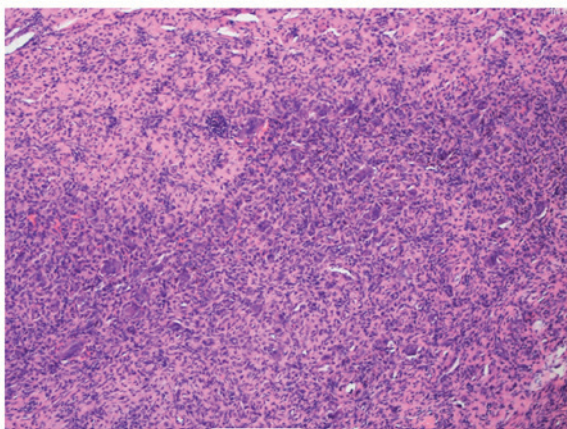

Figure 5. Histological examination of the phosphaturic mesenchymal tumor-mixed connective tissue in Case 1 exhibits swirling bundles of spindle cells with moderate atypia, greater mitotic activity, scattered multinucleated giant cells, and focal matrix production. A representative image is shown from hematoxylin & eosin staining at x10 original magnification.

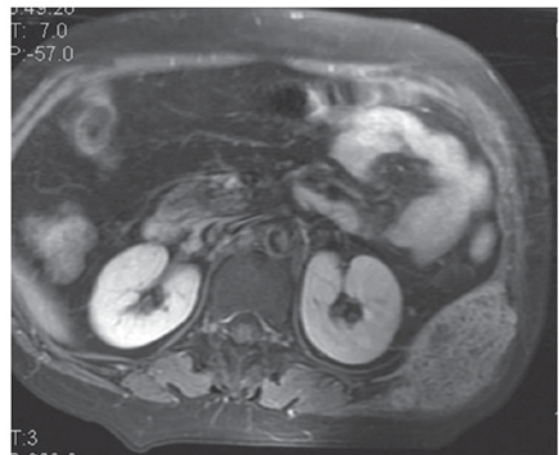

Figure 6. A phosphaturic mesenchymal tumor-mixed connective tissue with large tumor size (14x9x8 cm) displays markedly heterogeneous enhancement on fat-saturated T1-weighted sequence containing prominent vascular component.

different bone-specific reaction patterns considered within the spectrum of PMT-MCTs (38-40). The classic microscopic characterization of a PMT-MCT is that of a variably

prominent vascular proliferation of plump oval, spindled to stellate cells with generally low nuclear grade, and very low or usually absent mitotic activity. The spindled cells are

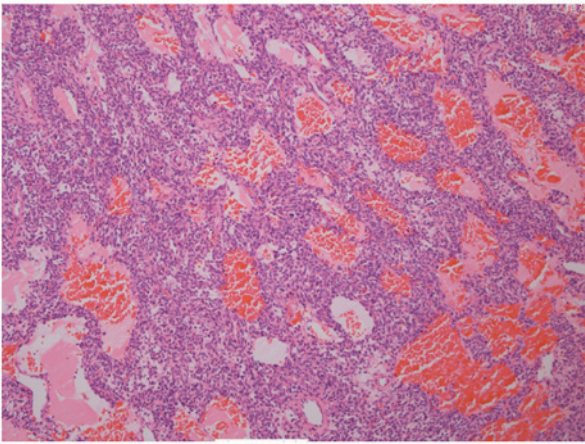

Figure 7. Histological examination of the phosphaturic mesenchymal tumor-mixed connective tissue in Case 2 exhibits bland spindle cells, prominent vascularity, and focal matrix production with stellate cells. A representative image is shown from hematoxylin & eosin staining at x10 original magnification.

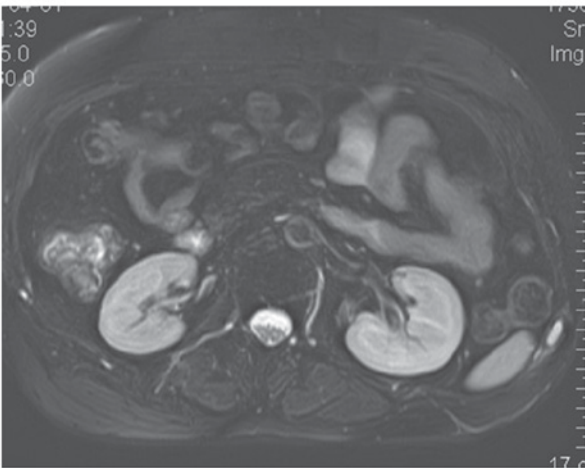

Figure 8. A phosphaturic mesenchymal tumor-mixed connective tissue with small tumor size (1.5x1.5x0.5 cm) located in the tenth intercostal space appears uniform hyperintense on fat-saturated T2-weighted imaging.

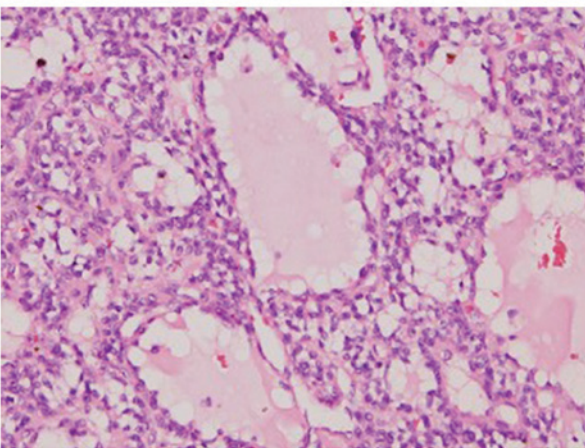

Figure 9. Histological examination of the phosphaturic mesenchymal tumor-mixed connective tissue in Case 3 reveals similar characteristics to Case 2, with bland spindle cells, prominent vessels, and a focal matrix production. A representative image is shown from hematoxylin & eosin staining at x10 original magnification.

typically embedded distinctively within a 'grungy', calcified, myxoid to chondromyxoid matrix and often include other findings, including osteoclast-like giant cells, mature fat cells, chondroid or osteoid-like matrix, poorly developed cartilage or bone, areas of hemorrhage and microcysts. Histopathology analysis reveals that pancytokeratin, desmin, S-100 and CD34 are not expressed in the tumor cells (13,27,31,41,42), similar to what was observed in the present cases.

In order to identify the causative tumor of TIO, multiple noninvasive imaging techniques, such as ultrasonography, whole body CT and MRI, ^{18}F -FDG PET/CT, ^{201}Tl scintigraphy, $^{99\text{m}}\text{Tc}$ -MIBI SPECT, $^{99\text{m}}\text{Tc}$ bone scintigraphy, ^{111}In -pentetreotide or octreotide scintigraphy, $^{99\text{m}}\text{Tc}$ -HYNIC-TOC scan, and ^{68}Ga -DOTATATE PET/CT have been pursued (23,43-54). Recently, ^{68}Ga -DOTANOC is firstly deemed as a sufficiently sensitive and specific in detecting an occult tumor (43,46). In China, however, since somatostatin-based functional scans are not approved, ^{18}F -FDG PET/CT and $^{99\text{m}}\text{Tc}$ bone scintigraphy are usually used when diagnosing mesenchymal tumors (55).

CT and MR features and differential diagnosis. The majority of the published literature on imaging studies of PMTs is focused on the choice of optical imaging modality in localizing the tumor, not on the imaging features of PMTs. On CT scans, the tumor exhibits a round/oval, well-bordered, isodense/hypodense soft tissue mass and displays a uniform enhancement when the tumor is small (45,56), similar to what was observed in the present cases. The typical MR appearances of PMT-MCT are isointense relative to the muscles on T1-weighted imaging and markedly hyperintense on T2-weighted imaging, with markedly homogenous enhancement on post contrast T1-weighted fat-suppression imaging. However, the variable tumor sizes result in different MRI imaging features. PMT-MCT with small tumor size displays homogenous signal intensity on both T2WI and T1WI and uniform enhancement on post-contrast T1WI. In contrast, a large tumor displays heterogeneous signal intensity on T2WI and T1WI and heterogeneous enhancement on post-contrast T1WI. The areas of heterogeneous low signals are consistent with vascular flow voids within large tumors.

Case 2 had a large chest mass and the tumor displayed an oval, poorly-bordered, isodense mass on CT scan, heterogeneously decreased signal intensity on T1WI, increased signal intensity on T2WI containing multiple abnormal tortuous vascular flow voids with a vivid enhancement, validated by pathology that the tumor contained prominently vascular components with abundant giant cells. The lesions were clearly depicted as high signal intensity on both STIR and diffusion weighted imaging (DWI), however, the findings were considered nonspecific. Since DWI may have resulted from T2 shine-through effect and has poor spatial resolution, high solution STIR sequence should be the optimal sequence in localizing the tumor (8,57-59).

In the present cases, the neoplasms occurred in soft tissue and followed a benign clinical course. The differential possibilities for PMT-MCTs include any soft tissue mass, such as neurofibroma, hemangioendothelioma, fibroma, neurofibrosarcoma, hemangioma, leiomyoma, giant cell tumor, giant cell reparative granuloma, tenosynovitis, ganglion cyst, histiocytoma, desmoid tumor and neuroma. On the basis of

histologic and pathologic findings, radiological features and the characteristic clinical signs, the neoplasms were concluded to be PMT-MCTs, which show similar morphology to those soft-tissue tumors previously reported.

To the best of our knowledge, this is the first report of radiological and histological description of a large PMT-MCT (Case 2), which arises from chest wall and causes oncogenic osteomalacia. Thus, it appears to be essential that this entity should be considered among the chest wall tumors.

Treatment and prognosis. The PMT-MCT frequently has an infiltrating growth pattern, as reported in the present cases, and this may explain the high rates of local recurrence (44,60-64). Early, complete surgical resection remains the definitive treatment of PMT-MCTs. It has been previously reported that ~90% of patients with PMT-MCTs are cured by excision (20,34,65-67). All three of the current patients were treated with surgery, which led to the normalization of serum phosphate levels and resolution of symptoms. A key point of surgery is the total removal of the tumor. Wide negative margins are essential for preventing local recurrence of PMT-MCTs, even though bone resection may be required. In addition, intralesional treatment is insufficient to control the tumors occurring in bone and radical resection should be planned. However, local recurrence and metastasis after surgical resection have been described. Although malignant transformation of PMT-MCTs is extremely rare (12), the patient experienced multiple recurrence and developed histologic features that were highly suggestive of high-grade status, hypercellularity, and increased mitotic activity transformation of primary benign tumors.

Medical therapy with phosphorus and calcitriol is often given after incomplete resection of the tumor, resulting in anatomic restrictions or medical comorbidities. Although somatostatin receptors have been identified on PMT-MCTs, octreotide therapy, which was based on decreasing FGF23 secretion, has not been effective. Periodic measurement of serum phosphate and FGF23 levels has been advocated as a means to detect recurrences (3,60,68).

The prognosis for most patients with PMT-MCTs is good; however, a delay in the diagnosis and surgical treatment can increase the overall mortality rates associated with this tumor (69,70).

In conclusion, the present report suggested that once patients have been diagnosed with oncogenic osteomalacia, a whole-body screening scan, such as ⁶⁸Ga-DOTANOC or ¹⁸F-FDG PET/CT, should be performed to search for the underlying causative tumor, especially when this occurs in an odd location. After identifying the tumor with functional imaging, anatomic imaging analysis, such as CT or MRI, should be used to investigate the radiological features of the tumor and define the exact location.

Acknowledgements

This study was supported by the Science and Technology Department of Fujian Province (grant no. 2016Y0039), the Health and Planning Committee of Fujian Province (grant no. 2016013), the Natural Science Foundation of Fujian province (grant no. 2015J01450) and the Fujian Provincial

Department of Finance (grant no. BPB-lym2014). The authors would like to thank Dr. Kamisha Ramen (Fujian Medical University, Fuzhou, Fujian, China) for her contribution to the language editing of the present manuscript.

References

- Shiba E, Matsuyama A, Shibuya R, Yabuki K, Harada H, Nakamoto M, Kasai T and Hisaoka M: Immunohistochemical and molecular detection of the expression of FGF23 in phosphaturic mesenchymal tumors including the non-phosphaturic variant. *Diagn Pathol* 11: 26, 2016.
- Nakamura K, Ohishi M, Matsunobu T, Nakashima Y, Sakamoto A, Maekawa A, Oda Y and Iwamoto Y: Tumor-induced osteomalacia caused by a massive phosphaturic mesenchymal tumor of the acetabulum: A case report. *Mod Rheumatol* 4: 1-5, 2016 (Epub ahead of print).
- Hautmann AH, Schroeder J, Wild P, Hautmann MG, Huber E, Hoffstetter P, Fleck M and Girlich C: Tumor-induced osteomalacia: Increased level of FGF-23 in a patient with a phosphaturic mesenchymal tumor at the tibia expressing periostin. *Case Rep Endocrinol* 2014: 729387, 2014.
- Norden AG, Laing RJ, Rowe P, Unwin RJ, Wrong O and Crisp AJ: Oncogenic osteomalacia, raised FGF-23 and renal Fanconi syndrome. *QJM* 107: 139-141, 2014.
- Larsson T, Zahradnik R, Lavigne J, Ljunggren O, Jüppner H and Jonsson KB: Immunohistochemical detection of FGF-23 protein in tumors that cause oncogenic osteomalacia. *Eur J Endocrinol* 148: 269-276, 2003.
- Dupond JL, Magy N, Mahammedi M, Prie D, Gil H, Meaux-Ruault N and Kantelip B: Oncogenic osteomalacia: The role of the phosphatonins. Diagnostic usefulness of the Fibroblast growth factor 23 measurement in one patient. *Rev Med Interne* 26: 238-241, 2005 (In French).
- Nelson AE, Bligh RC, Mirams M, Gill A, Au A, Clarkson A, Jüppner H, Ruff S, Stalley P, Scolyer RA, *et al*: Clinical case seminar: Fibroblast growth factor 23: A new clinical marker for oncogenic osteomalacia. *J Clin Endocrinol Metab* 88: 4088-4094, 2003.
- Qari H, Hamao-Sakamoto A, Fuselier C, Cheng YS, Kessler H and Wright J: Phosphaturic mesenchymal tumor: 2 New oral cases and review of 53 cases in the head and neck. *Head Neck Pathol* 10: 192-200, 2016.
- Okamiya T, Takahashi K, Kamada H, Hirato J, Motoi T, Fukumoto S and Chikamatsu K: Oncogenic osteomalacia caused by an occult paranasal sinus tumor. *Auris Nasus Larynx* 42: 167-169, 2015.
- Ledford CK, Zelenski NA, Cardona DM, Brigman BE and Eward WC: The phosphaturic mesenchymal tumor: Why is definitive diagnosis and curative surgery often delayed? *Clin Orthop Relat Res* 471: 3618-3625, 2013.
- Chiam P, Tan HC, Bee YM and Chandran M: Oncogenic osteomalacia-hypophosphataemic spectrum from 'benignancy' to 'malignancy'. *Bone* 53: 182-187, 2013.
- Morimoto T, Takenaka S, Hashimoto N, Araki N, Myoui A and Yoshikawa H: Malignant phosphaturic mesenchymal tumor of the pelvis: A report of two cases. *Oncol Lett* 8: 67-71, 2014.
- William J, Laskin W, Nayar R and De Frias D: Diagnosis of phosphaturic mesenchymal tumor (mixed connective tissue type) by cytopathology. *Diagn Cytopathol* 40 (Suppl 2): E109-E113, 2012.
- Guglielmi G, Bisceglia M, Scillitani A and Folpe AL: Oncogenic osteomalacia due to phosphaturic mesenchymal tumor of the craniofacial sinuses. *Clin Cases Miner Bone Metab* 8: 45-49, 2011.
- Chong WH, Molinolo AA, Chen CC and Collins MT: Tumor-induced osteomalacia. *Endocr Relat Cancer* 18: R53-R77, 2011.
- Kaul M, Silverberg M, Dicarlo EF, Schneider R, Bass AR and Erkan D: Tumor-induced osteomalacia. *Clin Rheumatol* 26: 1575-1579, 2007.
- Weidner N and Santa Cruz D: Phosphaturic mesenchymal tumors. A polymorphous group causing osteomalacia or rickets. *Cancer* 59: 1442-1454, 1987.
- Gatti AP, Tonello L, Neto JA, Teixeira UF, Goldoni MB, Fontes PR, Sampaio JA, Lima LM and Waechter FL: Oncogenic hypophosphatemic osteomalacia: From the first signal of disease to the first signal of healthy. *Int J Surg Case Rep* 30: 130-133, 2017.

19. Mok Y, Lee JC, Lum JH and Petersson F: From epistaxis to bone pain-report of two cases illustrating the clinicopathological spectrum of phosphaturic mesenchymal tumour with fibroblast growth factor receptor 1 immunohistochemical and cytogenetic analyses. *Histopathology* 68: 925-930, 2016.
20. Manara M and Sinigaglia L: 'Slow and steady wins the race': The importance of perseverance in the management of oncogenic osteomalacia. *Endocrine* 57: 1-2, 2017.
21. Leow MK, Hamijoyo L, Liew H, Thirugnanam U, Cheng MH, Loke KS, Teo MS, Chuah KL and Chng HH: Oncogenic osteomalacia presenting as a crippling illness in a young man. *Lancet* 384: 1236, 2014.
22. Kaniuka-Jakubowska S, Biernat W and Sworczak K: Oncogenic osteomalacia and its symptoms: Hypophosphatemia, bone pain and pathological fractures. *Postepy Hig Med Dosw (online)* 66: 554-567, 2012 (In Polish).
23. Chang CV, Conde SJ, Luvizotto RA, Nunes VS, Bonates MC, Felicio AC, Lindsey SC, Moraes FH, Tagliarini JV, Mazeto GM, *et al*: Oncogenic osteomalacia: Loss of hypophosphatemia might be the key to avoid misdiagnosis. *Arq Bras Endocrinol Metabol* 56: 570-573, 2012.
24. Ogose A, Hotta T, Emura I, Hatano H, Inoue Y, Umezaki H and Endo N: Recurrent malignant variant of phosphaturic mesenchymal tumor with oncogenic osteomalacia. *Skeletal Radiol* 30: 99-103, 2001.
25. Pallavi R, Ravella PM, Gupta P and Popescu A: A case of phosphaturic mesenchymal tumor. *Am J Ther* 22: e57-e61, 2015.
26. Fatani HA, Sunbuli M, Lai SY and Bell D: Phosphaturic mesenchymal tumor: A report of 6 patients treated at a single institution and comparison with reported series. *Ann Diagn Pathol* 17: 319-321, 2013.
27. Suryawanshi P, Agarwal M, Dhake R, Desai S, Rekhi B, Reddy KB and Jambhekar NA: Phosphaturic mesenchymal tumor with chondromyxoid fibroma-like feature: An unusual morphological appearance. *Skeletal Radiol* 40: 1481-1485, 2011.
28. Akhter M, Sugrue PA, Bains R and Khavkin YA: Oncogenic osteomalacia of the cervical spine: A rare case of curative resection and reconstruction. *J Neurosurg Spine* 14: 453-456, 2011.
29. Sidell D, Lai C, Bhuta S, Barnes L and Chhetri DK: Malignant phosphaturic mesenchymal tumor of the larynx. *Laryngoscope* 121: 1860-1863, 2011.
30. Hendry DS and Wissman R: Case 165: Oncogenic osteomalacia. *Radiology* 258: 320-322, 2011.
31. Shelekhova KV, Kazakov DV, Hes O, Treska V and Michal M: Phosphaturic mesenchymal tumor (mixed connective tissue variant): A case report with spectral analysis. *Virchows Arch* 448: 232-235, 2006.
32. Folpe AL, Fanburg-Smith JC, Billings SD, Bisceglia M, Bertoni F, Cho JY, Econs MJ, Inwards CY, Jan de Beur SM, Mentzel T, *et al*: Most Osteomalacia-associated mesenchymal tumors are a single histopathologic entity: An analysis of 32 cases and a comprehensive review of the literature. *Am J Surg Pathol* 28: 1-30, 2004.
33. Lopresti M, Daolio PA, Rancati JM, Ligabue N, Andreolli A and Panella L: Rehabilitation of a patient receiving a large-resection hip prosthesis because of a phosphaturic mesenchymal tumor. *Clin Pract* 5: 814, 2015.
34. Angeles-Angeles A, Reza-Albarrán A, Chable-Montero F, Cordova-Ramón JC, Albores-Saavedra J and Martínez-Benítez B: Phosphaturic mesenchymal tumors. Survey of 8 cases from a single mexican medical institution. *Ann Diagn Pathol* 19: 375-380, 2015.
35. Honda R, Kawabata Y, Ito S and Kikuchi F: Phosphaturic mesenchymal tumor, mixed connective tissue type, non-phosphaturic variant: Report of a case and review of 32 cases from the Japanese published work. *J Dermatol* 41: 845-849, 2014.
36. Deep NL, Cain RB, McCullough AE, Hoxworth JM and Lal D: Sinonasal phosphaturic mesenchymal tumor: Case report and systematic review. *Allergy Rhinol (Providence)* 5: 162-167, 2014.
37. Papierska L, Cwikła JB, Misirowski W, Rąbiejewski M, Sikora K and Wanyura H: Unusual case of phosphaturic mesenchymal tumor. *Pol Arch Med Wewn* 123: 255-256, 2013.
38. Gardner KH, Shon W, Folpe AL, Wieland CN, Tebben PJ and Baum CL: Tumor-induced osteomalacia resulting from primary cutaneous phosphaturic mesenchymal tumor: A case and review of the medical literature. *J Cutan Pathol* 40: 780-784, 2013.
39. Graham RP, Hodge JC, Folpe AL, Oliveira AM, Meyer KJ, Jenkins RB, Sim FH and Sukov WR: A cytogenetic analysis of 2 cases of phosphaturic mesenchymal tumor of mixed connective tissue type. *Hum Pathol* 43: 1334-1338, 2012.
40. Bower RS, Daugherty WP, Giannini C and Parney IF: Intracranial phosphaturic mesenchymal tumor, mixed connective tissue variant presenting without oncogenic osteomalacia. *Surg Neurol Int* 3: 151, 2012.
41. Woo VL, Landesberg R, Imel EA, Singer SR, Folpe AL, Econs MJ, Kim T, Harik LR and Jacobs TP: Phosphaturic mesenchymal tumor, mixed connective tissue variant, of the mandible: Report of a case and review of the literature. *Oral Surg Oral Med Oral Pathol Oral Radiol Endod* 108: 925-932, 2009.
42. Reis-Filho JS, Paiva ME and Lopes JM: Pathologic quiz case. A 36-year-old woman with muscle pain and weakness. Phosphaturic mesenchymal tumor (mixed connective tissue variant)/oncogenic osteomalacia. *Arch Pathol Lab Med* 126: 1245-1246, 2002.
43. Singh D, Chopra A, Ravina M, Kongara S, Bhatia E, Kumar N, Gupta S, Yadav S, Dabadghao P, Yadav R, *et al*: Oncogenic osteomalacia: Role of Ga-68 DOTANOC PET/CT scan in identifying the culprit lesion and its management. *Br J Radiol* 90: 20160811, 2017.
44. Basu S and Fargose P: 177Lu-DOTATATE PRRT in recurrent skull-base phosphaturic mesenchymal tumor causing osteomalacia: A potential application of PRRT beyond neuroendocrine tumors. *J Nucl Med Technol* 44: 248-250, 2016.
45. Kaneuchi Y, Hakozaiki M, Yamada H, Hasegawa O, Tajino T and Konno S: Missed causative tumors in diagnosing tumor-induced osteomalacia with (18)F-FDG PET/CT: A potential pitfall of standard-field imaging. *Hell J Nucl Med* 19: 46-48, 2016.
46. Agrawal K, Bhadada S, Mittal BR, Shukla J, Sood A, Bhattacharya A and Bhansali A: Comparison of 18F-FDG and 68Ga DOTATATE PET/CT in localization of tumor causing oncogenic osteomalacia. *Clin Nucl Med* 40: e6-e10, 2015.
47. Breer S, Brunkhorst T, Beil FT, Peldschus K, Heiland M, Klutmann S, Barvencik F, Zustin J, Gratz KF and Amling M: 68Ga DOTA-TATE PET/CT allows tumor localization in patients with tumor-induced osteomalacia but negative 111 In-octreotide SPECT/CT. *Bone* 64: 222-227, 2014.
48. Jing H, Li F, Zhong D and Zhuang H: 99 m Tc-HYNIC-TOC (99mTc-hydrazinonicotinyl-Tyr3-octreotide) scintigraphy identifying two separate causative tumors in a patient with tumor-induced osteomalacia (TIO). *Clin Nucl Med* 38: 664-667, 2013.
49. Nakanishi K, Sakai M, Tanaka H, Tsuboi H, Hashimoto J, Hashimoto N and Tomiyama N: Whole-body MR imaging in detecting phosphaturic mesenchymal tumor (PMT) in tumor-induced hypophosphatemic osteomalacia. *Magn Reson Med* 12: 47-52, 2013.
50. Andreopoulou P, Dumitrescu CE, Kelly MH, Brillante BA, Cutler Peck CM, Wodajo FM, Chang R and Collins MT: Selective venous catheterization for the localization of phosphaturic mesenchymal tumors. *J Bone Miner Res* 26: 1295-1302, 2011.
51. Hodgson SF, Clarke BL, Tebben PJ, Mullan BP, Cooney WP III and Shives TC: Oncogenic osteomalacia: Localization of underlying peripheral mesenchymal tumors with use of Tc 99 m sestamibi scintigraphy. *Endocr Pract* 12: 35-42, 2006.
52. Kimizuka T, Ozaki Y and Sumi Y: Usefulness of 201Tl and 99mTc MIBI scintigraphy in a case of oncogenic osteomalacia. *Ann Nucl Med* 18: 63-67, 2004.
53. Jan de Beur SM, Streeter EA, Civelek AC, McCarthy EF, Uribe L, Marx SJ, Onobrakpeya O, Raisz LG, Watts NB, Sharon M, *et al*: Localisation of mesenchymal tumours by somatostatin receptor imaging. *Lancet* 359: 761-763, 2002.
54. Reubi JC, Waser B, Laussue JA and Gebbers JO: Somatostatin and vasoactive intestinal peptide receptors in human mesenchymal tumors: In vitro identification. *Cancer Res* 56: 1922-1931, 1996.
55. Kong X, Liu Y, Li Y, Zhai Y and Wu Dan: Imaging diagnosis of tumor-induced osteomalacia. *Chin J Med Imaging* 22: 624-629, 2014 (In Chinese).
56. Cowan S, Lozano-Calderon SA, Uppot RN, Sajed D and Huang AJ: Successful CT guided cryoablation of phosphaturic mesenchymal tumor in the soft tissues causing tumor-induced osteomalacia: A case report. *Skeletal Radiol* 46: 273-277, 2017.
57. Fukumoto S, Takeuchi Y, Nagano A and Fujita T: Diagnostic utility of magnetic resonance imaging skeletal survey in a patient with oncogenic osteomalacia. *Bone* 25: 375-377, 1999.
58. Avila NA, Skarulis M, Rubino DM and Doppman JL: Oncogenic osteomalacia: Lesion detection by MR skeletal survey. *AJR Am J Roentgenol* 167: 343-345, 1996.
59. Monappa V, Naik AM, Mathew M, Rao L, Rao SK, Ramachandra L and PadmaPriya J: Phosphaturic mesenchymal tumour of the mandible-the useful criteria for a diagnosis on fine needle aspiration cytology. *Cytopathology* 25: 54-56, 2014.

60. Ulas A, Dede DS, Sendur MA, Akinci MB and Yalcin B: Expectations of response from octreotide therapy in recurrent phosphaturic mesenchymal tumors-do they reflect reality? *Asian Pac J Cancer Prev* 15: 10997-10998, 2014.
61. Dezfulian M and Wohlgenannt O: Revision hip arthroplasty following recurrence of a phosphaturic mesenchymal tumor. *J Surg Case Rep* 9: pii: rjt059, 2013.
62. Allevi F, Rabbiosi D, Mandalà M and Colletti G: Mesenchymal phosphaturic tumour: Early detection of recurrence. *BMJ Case Rep* 2014: bcr2013202827, 2014.
63. Kimura S, Yanagisawa M, Fujita Y, Sakihara S, Hisaoka M and Kurose A: A case of phosphaturic mesenchymal tumor of the pelvis with vascular invasion. *Pathol Int* 65: 510-512, 2015.
64. Syed MI, Chatzimichalis M, Rössle M and Huber AM: Recurrent phosphaturic mesenchymal tumour of the temporal bone causing deafness and facial nerve palsy. *J Laryngol Otol* 126: 721-724, 2012.
65. Okiror L, Khalil H, Vaiyapuri S and Kalkat M: Complete resection of a large phosphaturic mesenchymal tumour by chest wall resection and reconstruction. *Gen Thorac Cardiovasc Surg* 64: 355-358, 2016.
66. Farmakis SG and Siegel MJ: Phosphaturic mesenchymal tumor of the tibia with oncogenic osteomalacia in a teenager. *Pediatr Radiol* 45: 1423-1426, 2015.
67. Tarasova VD, Trepp-Carrasco AG, Thompson R, Recker RR, Chong WH, Collins MT and Armas LA: Successful treatment of tumor-induced osteomalacia due to an intracranial tumor by fractionated stereotactic radiotherapy. *J Clin Endocrinol Metab* 98: 4267-4272, 2013.
68. Chong WH, Andreopoulou P, Chen CC, Reynolds J, Guthrie L, Kelly M, Gafni RI, Bhattacharyya N, Boyce AM, El-Maouche D, *et al*: Tumor localization and biochemical response to cure in tumor-induced osteomalacia. *J Bone Miner Res* 28: 1386-1398, 2013.
69. Imanishi Y, Hashimoto J, Ando W, Kobayashi K, Ueda T, Nagata Y, Miyauchi A, Koyano HM, Kaji H, Saito T, *et al*: Matrix extracellular phosphoglycoprotein is expressed in causative tumors of oncogenic osteomalacia. *J Bone Miner Metab* 30: 93-99, 2012.
70. Jiang Y, Xia WB, Xing XP, Silva BC, Li M, Wang O, Zhang HB, Li F, Jing HL, Zhong DR, *et al*: Tumor-induced osteomalacia: An important cause of adult-onset hypophosphatemic osteomalacia in China: Report of 39 cases and review of the literature. *J Bone Miner Res* 27: 1967-1975, 2012.



This work is licensed under a Creative Commons Attribution-NonCommercial-NoDerivatives 4.0 International (CC BY-NC-ND 4.0) License.