

Experimental animal study of docetaxel combined with carboplatin in the treatment of retinoblastoma

CAIPING SONG¹ and QIANG ZHANG²

¹Department of Ophthalmology, Weihai Municipal Hospital, Weihai, Shandong 264200; ²Department of Ophthalmology, Yantai Hospital of Traditional Chinese Medicine, Yantai, Shandong 264000, P.R. China

Received February 20, 2018; Accepted April 25, 2018

DOI: 10.3892/ol.2018.8623

Abstract. The synergistic effects of docetaxel (DTX) combined with carboplatin in the treatment of retinoblastoma (RB) was explored in mouse RB xenografts compared with carboplatin alone and DTX alone groups. Retinoblastoma Y-79 cells ($4.0 \times 10^7/\text{ml}$) were injected into the vitreous body of the right eye of mice to establish the mouse model of RB xenografts. Then the mice were randomly divided into 4 groups ($n=30$): DTX combined with carboplatin group (group A), carboplatin group (group B), DTX group (group C) and blank control group (group D). The changes in tumors, the survival time of mice, and the synergistic effects of DTX combined with carboplatin were observed and analyzed. The diameters and weight of the right eyeballs of the Institute for Cancer Research (ICR) mice were significantly larger and higher than those of the left eyeballs in each group, respectively ($P<0.05$). The diameters and weight in group A were significantly shorter and lighter than those in the other three groups, respectively ($P<0.05$), and there was no significant difference compared with that of normal eyeballs ($P>0.05$). There was no difference in diameter and weight between group B and group C ($P>0.05$), but the diameters and weight were shorter and lighter than those in group D, respectively ($P<0.05$). The survival time of ICR mice in groups A, B and C was significantly longer than that in group D ($P<0.05$). The survival time in group A was significantly longer than that in groups B and C ($P<0.05$). There was no significant difference in the survival time between the group B and group C ($P>0.05$). DTX, carboplatin and the combination of the two have significant inhibitory effects on RB; however, DTX combined with carboplatin has a better therapeutic effect on RB.

Introduction

Retinoblastoma (RB) is a common cancer in ophthalmology caused by the mutation of the *RBI* gene, and it has been widely investigated in recent years (1). RB is more common in children, and the incidence rate is 7-25%. Approximately 70% of the patients develop a unilateral eye tumor. It is the first tumor found to have a genetic basis (2), and approximately 40% of RB is hereditary (3). Although the survival rate of RB patients is very high, its mortality cannot be ignored, because RB is easily complicated with other malignant tumors. Therefore, radiotherapy is often avoided in the treatment (4).

Drug treatment is a good direction. Docetaxel (DTX) is a second-line therapy for some tumors, and it can effectively prolong the survival period of patients, with less side effects (5). Platinum drugs, such as carboplatin, can destroy cancer cells by inducing double-stranded deoxyribonucleic acid (DNA) breaks (6).

In this study, effects of DTX combined with carboplatin treatment on the survival of RB mice were explored by establishing RB mouse models.

Materials and methods

Research objects. ICR mice, grade CL were purchased from Better Biotechnology Co., Ltd. (Nanjing, China). Shuke and Beita rat feed of specific-pathogen-free (SPF) grade was purchased from Jiangsu Xietong Organism Co., Ltd. (Nanjing, China) for feeding. ICR mice were aged 9-11 weeks and weighing 15-25 g. The animals had free access to food and water at room temperature of $21 \pm 2^\circ\text{C}$ and humidity of 30-70%, with fluorescent lighting; the feeding box was replaced weekly 1-2 times, and the bottle was replaced weekly 1-2 times. DTX was purchased from Shanghai Shifeng Biological Technology Co., Ltd. (Shanghai, China); carboplatin was purchased from Shenzhen Simeiquan Biotechnology Co., Ltd. (Shenzhen, China); and retinoblastoma Y-79 cell lines were purchased from the Institute of Basic Medicine, Chinese Academy of Medical Sciences.

Establishment of ICR mouse models. Establishment of ICR mouse models referred to the modeling methods of Corson *et al* (7). ICR mice received intraperitoneal anesthesia

Correspondence to: Dr Qiang Zhang, Department of Ophthalmology, Yantai Hospital of Traditional Chinese Medicine, 39 Xingfu Road, Yantai, Shandong 264000, P.R. China
E-mail: zqe8mr@163.com

Key words: docetaxel, retinoblastoma, animal experiment, carboplatin, drug combination therapy

Table I. Basic conditions of the four groups of mice.

	Group A	Group B	Group C	Group D	F value	P-value
Age (weeks old)	8.1±0.4	8.5±0.2	8.4±0.3	8.6±0.1	0.632	0.899
Body weight before the modeling (g)	19.4±1.3	16.5±1.8	14.2±1.5	17.1±1.2	0.512	0.645
Body weight after the modeling (g)	29.8±1.2	22.4±1.3	27.6±2.5	26.1±1.6	0.589	0.785

with 50 mg/kg pentobarbital sodium; retinoblastoma Y-79 cell lines were prepared into a cell suspension at a concentration of $4.0 \times 10^7/\text{ml}$ and injected into the vitreous body of the right eyes of ICR mice to establish mouse models of RB xenografts; lincomycin hydrochloride and erythromycin were used to reduce inflammation after operation; and observation was conducted for 7 days. The intraocular conditions of mice were recorded daily, and the success of models was determined through pathological diagnosis.

Treatment methods. A total of 120 RB ICR mouse models were successfully established and divided into four groups, A, B, C and D ($n=30$) by random number table method. Group A received DTX combined with carboplatin treatment, group B received DTX alone treatment, group C received carboplatin alone treatment, and group D was given normal saline. DTX, carboplatin and normal saline, all with a dose of 10 mg/kg, were injected into the caudal vein, once a day for one week.

Observation indexes. Among 150 ICR mice, a total of 120 ICR mice were pathologically diagnosed with positive RB. The survival time of ICR mice was observed. After a 1-week administration, the ICR mice were sacrificed with carbon dioxide (CO_2), both eyes were collected, and the size and weight of tumor were observed.

Statistical analysis. Statistical Product and Service Solutions (SPSS) 19.0 Asia Analytics (formerly SPSS China) was used for statistical analysis. The χ^2 test was used for comparison of the rates. Measurement data were expressed as mean \pm SD, and t-test was used for pairwise comparisons. Analysis of variance and Dunnett's post-hoc test was used for comparisons among multiple groups. $P < 0.05$ indicated that the difference was statistically significant.

Results

General data. The selected mice were healthy ICR mice of grade CL, and they were uniformly fed with Shuke and Beita rat feed of SPF grade. Among the 150 ICR mice, 120 mouse models were successfully established, the mortality rate was 20%. The 120 ICR mice with successful models had no difference in body weight ($F=1.225$, $P=0.48$) before and after the modeling. The average age of ICR mice was 10.5 ± 0.4 weeks (Table I).

Examination of eyeball diameter of ICR mice. After injection of retinoblastoma-79 cells for 2 days, the right eyeballs of ICR mice were slightly protuberant compared with the left eyeballs; 4 days after the modeling, the right eyeballs of ICR mice

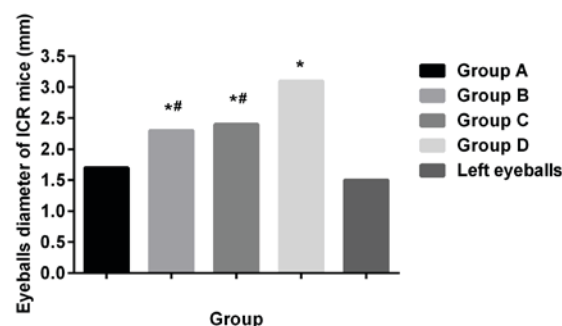

Figure 1. Examination of eyeball diameter of ICR mice. Seven days after the modeling, ICR mice were sacrificed with CO_2 , and both eyes of the mice were collected. Diameters of the right eyeballs in ICR mice were found significantly larger than those of the left eyeballs ($P < 0.05$), diameters of the affected eyeballs in group A were significantly shorter than those in the other three groups ($P < 0.05$), and there was no significant difference compared with normal left eyeballs ($P > 0.05$); diameters in group B and group C were not different from each other ($P > 0.05$), but shorter than those in group D ($P < 0.05$).

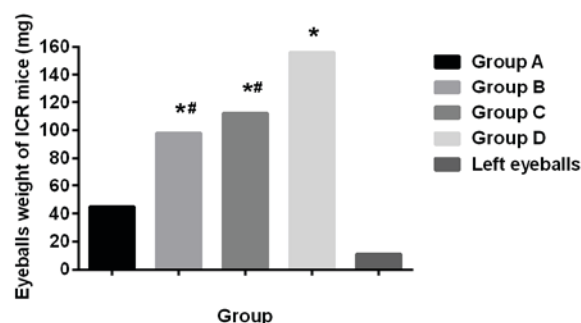

Figure 2. Comparisons of eyeball weight of ICR mice. The weight in group A was less than that in the other three groups ($P < 0.05$), and there was no significant difference compared with normal eyeball weight ($P > 0.05$). There was no difference in weight between groups B and C ($P > 0.05$), but the weight was less compared with that in group D ($P < 0.05$).

became more protuberant; and 7 days later, the right eyeballs were protruding outside the eye sockets. Seven days after the modeling, ICR mice were sacrificed with CO_2 , and both eyes were collected. Diameters of the right eyeballs in ICR mice were significantly larger than those of the left eyeballs ($P < 0.05$), diameters of the affected eyeballs in group A were significantly shorter than those in the other three groups ($P < 0.05$), and there was no significant difference compared with normal left eyeballs ($P > 0.05$). Diameters in group B and group C were not different from each other ($P > 0.05$), but shorter than those in group D ($P < 0.05$) (Fig. 1).

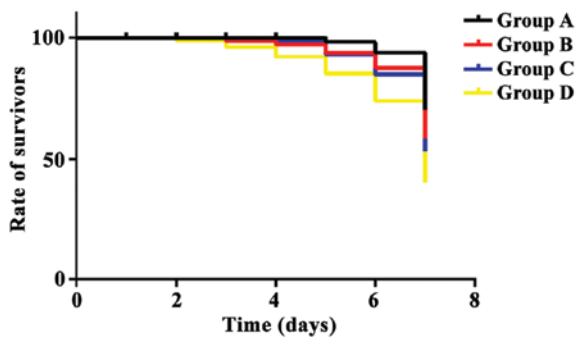

Figure 3. Comparisons of the survival time in ICR mice after treatment by Kaplan-Meier survival analysis and a log rank test. The survival time of ICR mice in group D was shorter than that in the other three groups ($P < 0.05$), the survival time of ICR mice in group A was significantly longer than that in groups B and C ($P < 0.05$). There was no significant difference in the survival time of mice between groups B and C ($P > 0.05$).

Comparison of eyeball weight of ICR mice. The weight of the right eyeballs of ICR mice was significantly heavier than that of the left eyeballs ($P < 0.05$). The weight of the affected eyes of ICR mice the groups A, B, C and D was different, the weight in group A was lighter than that in the other three groups ($P < 0.05$), and there was no significant difference compared with normal eyeball weight ($P > 0.05$); there was no difference in weight between group B and group C ($P > 0.05$), but the weight was lighter compared with that in group D ($P < 0.05$) (Fig. 2).

Comparison of the survival time in ICR mice after treatment. The survival time of ICR mice in groups A, B and C was significantly longer than that in group D ($P < 0.05$); the survival time of ICR mice in group A was significantly longer than that in group B and group C ($P < 0.05$). There was no significant difference in the survival time of mice between groups B and C ($P > 0.05$) (Fig. 3).

Discussion

RB is a very common primary malignant tumor among minors in ophthalmology (8). With the extension of the course of disease, the risks of bone tumors, soft tissue sarcoma and melanoma are also increasing (9,10). RB also becomes more harmful, so how to control and even cure RB is a very important issue.

In this study, RB ICR mouse models were established to explore the effects of DTX combined with carboplatin in the treatment of RB. All the mice selected in this study were of grade CL. Its advantages are that it avoids ethical disputes, has a wide source of materials, and avoids drug damage to patients.

In this study, ICR mice were given DTX treatment, carboplatin treatment, and combined treatment of the two, respectively. It was found that both DTX and carboplatin could prolong the survival time of ICR mice; however, DTX combined with carboplatin had a better effect on the prolongation of the survival time of mice. DTX has a significant antitumor activity. It can inhibit expression of cyclin dependent kinase 4 (CDK4), cyclin D1 and cyclin E1, induce low phosphorylation of RB, and block the transformation of cells

in G0/G1 to S phase (11). Carboplatin is a common second-generation platinum chemotherapy drugs, and it is also a non-specific antitumor drug applied by injection. It destroys the cytotoxicity of DNA and hinders the development of tumors (12). Our results show that the weight and diameters of the affected eyes were all improved after treatment with DTX and carboplatin, which was more obvious in the mice treated by DTX combined with carboplatin, indicating that the efficacy of DTX, carboplatin and the combination of the two in RB are confirmed.

In recent years, there are some reports on the therapeutic effects of DTX in RB. The study of DTX in non-small cell lung (13), breast (14) and prostate cancer (15) is widely reported, similarly to Carboplatin (16-18). In a study by Li and his colleagues (19), it was found that although DTX combined with cisplatin is more effective than monotherapy in the treatment of non-small cell lung cancer, combination therapy produces more frequent side effects, such as anemia, thrombocytopenia, nausea and vomiting. This problem was also found in patients with prostate cancer in the treatment with DTX combined with carboplatin by Bouman-Wammes and his colleagues (20). Changes in blood parameters of mice were not collected in this study, so they could not be compared. It will be the direction of our research in the next study, and we also need large clinical data to support us. Therefore, although DTX combined with carboplatin is more effective in the treatment of RB, its safety remains to be studied.

The therapeutic effects of DTX, carboplatin and the combination of the two in the treatment of RB are worthy of recognition. They can effectively prolong the survival time of mice, but their safety remains to be studied.

Acknowledgements

Not applicable.

Funding

No funding was received.

Availability of data and materials

The datasets used and/or analyzed during the present study are available from the corresponding author on reasonable request.

Authors' contributions

CS conceived and designed the study, and drafted the manuscript. CS and QZ established ICR mouse models, and analyzed and interpreted observation indexes. Both authors read and approved the final manuscript.

Ethics approval and consent to participate

The study was approved by the Ethics Committee of Weihai Municipal Hospital (Shandong, China).

Consent for publication

Not applicable.

Competing interests

The authors declare that they have no competing interests.

References

- Villanueva: Tumorigenesis: Establishing the origin of retinoblastoma. *Nat Rev Cancer* 14: 706-707, 2014.
- Thériault BL, Dimaras H, Gallie BL and Corson TW: The genomic landscape of retinoblastoma: A review. *Clin Exp Ophthalmol* 42: 33-52, 2014.
- Kamihara J, Bourdeaut F, Foulkes WD, Molenaar JJ, Mossé YP, Nakagawara A, Parareda A, Scollon SR, Schneider KW, Skalet AH, et al: Retinoblastoma and neuroblastoma predisposition and surveillance. *Clin Cancer Res* 23: e98-e106, 2017.
- Sethi RV, Shih HA, Yeap BY, Mouw KW, Petersen R, Kim DY, Munzenrider JE, Grabowski E, Rodriguez-Galindo C, Yock TI, et al: Second nonocular tumors among survivors of retinoblastoma treated with contemporary photon and proton radiotherapy. *Cancer* 120: 126-133, 2014.
- Borghaei H, Paz-Ares L, Horn L, Spigel DR, Steins M, Ready NE, Chow LQ, Vokes EE, Felip E, Holgado E, et al: Nivolumab versus docetaxel in advanced nonsquamous non-small-cell lung cancer. *N Engl J Med* 373: 1627-1639, 2015.
- Sikov WM, Berry DA, Perou CM, Singh B, Cirrincione CT, Tolane SM, Kuzma CS, Pluard TJ, Somlo G, Port ER, et al: Impact of the addition of carboplatin and/or bevacizumab to neoadjuvant once-per-week paclitaxel followed by dose-dense doxorubicin and cyclophosphamide on pathologic complete response rates in stage II to III triple-negative breast cancer: CALGB 40603 (Alliance). *J Clin Oncol* 33: 13-21, 2015.
- Corson TW, Samuels BC, Wenzel AA, Geary AJ, Riley AA, McCarthy BP, Hanenberg H, Bailey BJ, Rogers PI, Pollok KE, et al: Multimodality imaging methods for assessing retinoblastoma orthotopic xenograft growth and development. *PLoS One* 9: e99036, 2014.
- Wong JR, Morton LM, Tucker MA, Abramson DH, Seddon JM, Sampson JN and Kleinerman RA: Risk of subsequent malignant neoplasms in long-term hereditary retinoblastoma survivors after chemotherapy and radiotherapy. *J Clin Oncol* 32: 3284-3290, 2014.
- Kleinerman RA, Yu CL, Little MP, Li Y, Abramson D, Seddon J and Tucker MA: Variation of second cancer risk by family history of retinoblastoma among long-term survivors. *J Clin Oncol* 30: 950-957, 2012.
- Kleinerman RA, Schonfeld SJ and Tucker MA: Sarcomas in hereditary retinoblastoma. *Clin Sarcoma Res* 2: 15, 2012.
- Singh SK, Banerjee S, Acosta EP, Lillard JW and Singh R: Resveratrol induces cell cycle arrest and apoptosis with docetaxel in prostate cancer cells via a p53/ p21WAF1/CIP1 and p27KIP1 pathway. *Oncotarget* 8: 17216-17228, 2017.
- Kang KB, Francis JH and Abramson DH: What do we know about intraocular carboplatin? *J Ocul Pharmacol Ther* 30: 688-690, 2014.
- Brahmer J, Reckamp KL, Baas P, Crinò L, Eberhardt WE, Poddubskaya E, Antonia S, Pluzanski A, Vokes EE, Holgado E, et al: Nivolumab versus docetaxel in advanced squamous-cell non-small-cell lung cancer. *N Engl J Med* 373: 123-135, 2015.
- Swain SM, Kim SB, Cortés J, Ro J, Semiglazov V, Campone M, Ciruelos E, Ferrero JM, Schneeweiss A, Knott A, et al: Pertuzumab, trastuzumab, and docetaxel for HER2-positive metastatic breast cancer (CLEOPATRA study): Overall survival results from a randomised, double-blind, placebo-controlled, phase 3 study. *Lancet Oncol* 14: 461-471, 2013.
- Kwon ED, Drake CG, Scher HI, Fizazi K, Bossi A, van den Eertwegh AJ, Krainer M, Houede N, Santos R, Mahammedi H, et al: CA184-043 Investigators: Ipilimumab versus placebo after radiotherapy in patients with metastatic castration-resistant prostate cancer that had progressed after docetaxel chemotherapy (CA184-043): A multicentre, randomised, double-blind, phase 3 trial. *Lancet Oncol* 15: 700-712, 2014.
- Langer CJ, Gadgeel SM, Borghaei H, Papadimitrakopoulou VA, Patnaik A, Powell SF, Gentzler RD, Martins RG, Stevenson JP, Jalal SI, et al: KEYNOTE-021 investigators: Carboplatin and pemetrexed with or without pembrolizumab for advanced, non-squamous non-small-cell lung cancer: A randomised, phase 2 cohort of the open-label KEYNOTE-021 study. *Lancet Oncol* 17: 1497-1508, 2016.
- O'Shaughnessy J, Schwartzberg L, Danso MA, Miller KD, Rugo HS, Neubauer M, Robert N, Hellerstedt B, Saleh M, Richards P, et al: Phase III study of iniparib plus gemcitabine and carboplatin versus gemcitabine and carboplatin in patients with metastatic triple-negative breast cancer. *J Clin Oncol* 32: 3840-3847, 2014.
- Katsumata N, Yasuda M, Isonishi S, Takahashi F, Michimae H, Kimura E, Aoki D, Jobo T, Kodama S, Terauchi F, et al: Japanese Gynecologic Oncology Group: Long-term results of dose-dense paclitaxel and carboplatin versus conventional paclitaxel and carboplatin for treatment of advanced epithelial ovarian, fallopian tube, or primary peritoneal cancer (JGOG 3016): A randomised, controlled, open-label trial. *Lancet Oncol* 14: 1020-1026, 2013.
- Li A, Wei ZJ, Ding H, Tang HS, Zhou HX, Yao X and Feng SQ: Docetaxel versus docetaxel plus cisplatin for non-small-cell lung cancer: A meta-analysis of randomized clinical trials. *Oncotarget* 8: 57365-57378, 2017.
- Bouman-Wammes EW, de Munck L, van den Berg HP, Beeker A, Smorenburg CH, Verheul HMW, Gerritsen WR and van den Eertwegh AJM: A randomized phase II trial of docetaxel plus carboplatin versus docetaxel in patients with castration-resistant prostate cancer who have progressed after response to prior docetaxel chemotherapy: The RECARDO trial. *Eur J Cancer* 90: 1-9, 2018.



This work is licensed under a Creative Commons Attribution-NonCommercial-NoDerivatives 4.0 International (CC BY-NC-ND 4.0) License.