

# Imatinib therapy in acute myeloid leukemia with DEK-NUP214 and FIP1L1-PDGFR $\alpha$ rearrangement: A case report

YANPING YANG, HAI LIN, ZHONGHUA DU, RUIPING HU, YANG TANG,  
XINYUE LIANG, JINGNAN SUN and YEHUI TAN

Department of Hematology, First Bethune Hospital of Jilin University, Changchun, Jilin 130021, P.R. China

Received February 16, 2018; Accepted January 7, 2020

DOI: 10.3892/ol.2020.11455

**Abstract.** The fusion product of FIP1-like-1 (FIP1L1) and platelet-derived growth factor receptor  $\alpha$  (PDGFR $\alpha$ ) gene rearrangement is a tyrosine kinase oncoprotein sensitive to imatinib. This gene rearrangement characterizes a novel clinico-biological class of myeloid and lymphoid neoplasms with eosinophilia and PDGFR $\alpha$  abnormalities. The DEK proto-oncogene (DEK) and nucleoporin 214 (NUP214) rearrangement is rare in patients with acute myeloid leukemia (AML); therefore, the coexistence of DEK-NUP214 and FIP1L1-PDGFR $\alpha$  rearrangements in patients with AML is extremely rare. The present study presents a rare relapse case of a patient with AML with DEK-NUP214 and FIP1L1-PDGFR $\alpha$  rearrangements, without marked eosinophilia in the peripheral blood or bone marrow. Low-dose imatinib monotherapy without intensive chemotherapy was used to achieve complete hematological remission.

## Introduction

In 2016, the World Health Organization defined myeloid and lymphoid neoplasms with eosinophilia and abnormalities of platelet-derived growth factor receptor  $\alpha$  (PDGFR $\alpha$ ), platelet-derived growth factor receptor  $\beta$  (PDGFR $\beta$ ), fibroblast growth factor receptor 1 or pericentriolar material 1-janus kinase 2 (1,2). Although fusion genes are most frequently detected in patients with chronic clonal eosinophilic neoplasms, they are occasionally detected in patients with acute myeloid leukemia (AML) and acute lymphoblastic leukemia (3). In the presence of a ligand, FIP1-like-1 (FIP1L1)-PDGFR $\alpha$  fusion genes are constitutively active and encode novel chimeric kinases in a manner similar to

that of breakpoint cluster region-Abelson murine leukemia viral oncogene homolog 1 (BCR-ABL1) in chronic myeloid leukemia (CML) (4,5). Such activation results in hemopoiesis failure. Imatinib is a therapeutic inhibitor of tyrosine kinase enzymes, which is widely used in the treatment of patients with CML. The DEK proto-oncogene (DEK) and nucleoporin 214 (NUP214) rearrangement is indicated in 1% of patients with AML (6), and the coexistence of DEK-NUP214 and FIP1L1-PDGFR $\alpha$  rearrangements in patients with AML is extremely rare. The present study reports the case of a 23-year-old woman who was diagnosed with AML exhibiting both DEK-NUP214 and FIP1L1-PDGFR $\alpha$  rearrangements.

## Case report

In December 2016, a 23-year-old woman presented with fever and fatigue that had persisted for 1 month. Treatment with antibiotics for 2 weeks resulted in no clinical improvement. Following admittance to the First Bethune Hospital of Jilin University (Changchun, China), the patient developed a more serious fever associated with anemia (hemoglobin, 27 g/l), thrombocytopenia ( $8 \times 10^9$  cells/l) and leukocytosis ( $87 \times 10^9$  cells/l). There were 56.0% myeloblasts in the peripheral blood smear, in which no marked eosinophilia existed. A bone marrow smear exhibited 46.0% myeloblasts, also without marked eosinophilia, featuring 36.5% granular blasts and 9.5% monoblasts associated with Auer corpuscle (Fig. 1). The immunophenotype of the blasts from the fresh bone marrow samples was identified using fluorescence-activated cell sorting (FACS) analysis. A population of 2.5% dysplastic myeloblasts expressed CD38, CD33 and CD13<sup>dim</sup>, and did not express markers for myeloperoxidase and lymphocyte lineage.

A normal karyotype (20 metaphases with 46,XX) was identified in the bone marrow samples using a cytogenetic chromosome test. A normal karyotype without PDGFR $\alpha$  rearrangement was also identified by fluorescence *in situ* hybridization (FISH). Rearrangement in the FIP1L1-PDGFR $\alpha$  and the DEK-NUP214 fusion genes was identified using reverse transcriptase polymerase chain reaction (RT-PCR). Samples from the same individual were used to conduct RT-PCR and these data were analyzed using a paired t-test using GraphPad Prism (version 4; GraphPad Software, Inc.).  $P < 0.05$  was considered to indicate a statistically significant difference. The results for the other fusion

---

Correspondence to: Dr Yehui Tan, Department of Hematology, First Bethune Hospital of Jilin University, 71 Xinmin Street, Changchun, Jilin 130021, P.R. China  
E-mail: 402652173@qq.com

**Key words:** acute myeloid leukemia, DEK proto-oncogene-nucleoporin 214 rearrangement, FIP1-like-1-platelet-derived growth factor receptor  $\alpha$  rearrangement, imatinib, therapy

genes, FIP1L1-PDGFR $\alpha$  and fibroblast growth factor receptor 1 were negative. The relative expression of the FIP1L1-PDGFR $\alpha$  fusion gene was significantly decreased compared with the normal control PDGFR $\alpha$  gene ( $1.01 \pm 0.13$  vs.  $0.51 \pm 0.15$ ;  $P=0.03$ ; Fig. 2A). The relative expression of the DEK-NUP214 fusion gene was not significantly decreased compared with the normal control NUP214 gene ( $1.03 \pm 0.16$  vs.  $0.61 \pm 0.13$ ;  $P=0.08$ ; Fig. 2B). DNA sequencing analysis (7) mapping revealed that the exon 9 sequence of DEK was fused to the exon 18 sequence of NUP214 at the location indicated in Fig. 3A, and the exon 13 sequence of FIP1L1 was fused to the exon 12 sequence of PDGFR $\alpha$  at the location indicated in Fig. 3B. A conclusive diagnosis of AML associated with DEK-NUP214 and FIP1L1-PDGFR $\alpha$  rearrangements was thus made.

The patient was initially treated with 60 mg/m<sup>2</sup>/d daunorubicin (days 1-3) and 100 mg/m<sup>2</sup>/d cytarabine (days 1-7) by intravenous transfusion between January 13, 2017 and January 20, 2017. At the end of the treatment, the white blood cell count indicated a marked response, decreasing to  $0.42 \times 10^9$  cells/l. A total of 14 days following induction chemotherapy, the bone marrow smear exhibited 12.5% myeloblasts and the immunophenotype exhibited 1.97% myeloblasts. A total of 32 days following induction chemotherapy, the bone marrow smear exhibited 58.5% myeloblasts. The patient was then treated with a second course of induction chemotherapy involving 10 mg/m<sup>2</sup>/d idarubicin (days 1-3) and 100 mg/m<sup>2</sup>/d cytarabine (days 1-7) by intravenous transfusion between February 20, 2017 and February 27, 2017. A total of 14 days following chemotherapy, 1.5% myeloblasts were detected, as demonstrated by morphological analysis of the bone marrow, and 0.48% myeloid blasts, as demonstrated by FACS analysis. For the first time, the patient achieved complete hematological remission. Between April 15, 2017 and April 21, 2017, the patient received 2 g/m<sup>2</sup>/d cytarabine (every 12 h, days 1, 3 and 5) by intravenous transfusion. The patient maintained complete hematological remission following the third course of chemotherapy; however, therapy was discontinued due to personal reasons.

The patient refused intensive chemotherapy at the time of leukemia relapse on July 8, 2017. The patient consented to treatment with imatinib (Glivec), which is a first generation tyrosine kinase inhibitor. From July 12, 2017, the patient was treated with 200 mg imatinib oral administration once daily. After 30 days of targeted treatment with imatinib, 5% myeloblasts were detected in the bone marrow smear, which demonstrated effective control of leukemia progression. The patient maintained complete hematological remission with the same dose of imatinib for 2 months, but remained positive for both DEK-NUP214 and FIP1L1-PDGFR $\alpha$  rearrangements. On October 23, 2017, the leukemia relapsed and 47% myeloblasts were detected in the bone marrow smear. The patient received a re-induction chemotherapy regimen (10 mg/m<sup>2</sup>/d cytarabine, days 1-14; 14 mg/m<sup>2</sup>/d aclarubicin, days 1-4; and 5  $\mu$ g/m<sup>2</sup>/d recombinant human granulocyte-colony stimulating factor, days 1-14). After 14 days of chemotherapy, 38% myeloblasts were identified in the bone marrow smear indicating that the patient was not in remission. The patient left hospital without further intensive chemotherapy or hematopoietic stem cell transplantation.

## Materials and methods

**Antibodies and flow cytometry.** Single cell suspensions of bone marrow were prepared using the standard techniques. Fresh peripheral bone marrow was layered onto Ficoll (cat. no. 171440-02; GE Healthcare) and centrifuged at 400 x g for 10 min at room temperature. Antibodies purchased from BD Biosciences included: Mouse anti-human CD38-FITC (cat. no. 340909), mouse anti-human CD117-PE (cat. no. 652806), mouse anti-human CD45-percp (cat. no. 652803), mouse anti-human CD34-APC (cat. no. 652837), mouse anti-human CD19-APC (cat. no. 652804), mouse anti-human CD16-FITC (cat. no. 555406), mouse anti-human MPO-FITC (cat. no. 652821), mouse anti-human CD4-FITC (cat. no. 340133), mouse anti-human CD33-PE (cat. no. 347787), mouse anti-human CD56-PE (cat. no. 652825), mouse anti-human CD3-APC (cat. no. 662525) and CD13-PE (cat. no. 652820). The isotype control mouse IgG2a (cat. no. 551414) was obtained from BD Biosciences. Dead cells were excluded by propidium iodide (PI) staining, while PI negative live cells were gated in for analysis. A 100  $\mu$ l cell suspension ( $1 \times 10^7$ /ml) was incubated with antibodies (1:1,000) for 15 min at room temperature. This was followed by 3 washes with PBS buffer and centrifugation at 1,500 x g for 10 min at room temperature following each wash. Data acquisition was performed with the FACS Calibur flow cytometer (BD Biosciences) using CellQuest software (BD Biosciences). Data analysis was performed using FlowJo software v.7.6.1 (Tree Star, Inc.).

**Fluorescence in situ hybridization (FISH).** Single cell suspensions of bone marrow were prepared using the standard techniques. Vysis 4q12 Tri-Color Rearrangement FISH Probe Kit (cat. no. 05N52-020; Abbott Pharmaceutical) was used according to the manufacturer's protocols. The spectrumGreen probe spans ~703 kb (chr4:53159272-53862621) and is located centromeric to the FIP1L1 gene region. The spectrumOrange probe spans ~448 kb (chr4:54045936-54494304) and is located between the FIP1L1 and the CHIC2 gene regions. The SpectrumAqua probe spans ~578 kb (chr4:54840090-55418505) and extends from the telomeric end of the PDGFR $\alpha$  gene region to beyond the KIT gene region. Interphase cells at a density of  $1 \times 10^6$ /ml were used. For each target area, 7  $\mu$ l LSI/WCP Hybridization buffer, 1  $\mu$ l probe and 2 U/l purified water were mixed in a microcentrifuge tube at ambient temperature and centrifuged at 1,500 x g for 1-3 sec. The tubes were vortexed and centrifuged again. Following this, the tubes were placed in a 73°C water bath for 5 min and then on a 45-50°C slide warmer until ready to apply probe to target DNA. To hybridize the probe to the DNA the slides were taken out of 100% EtOH and dried using a blotter and paper towel. Subsequently, the slides were placed on a 45-50°C slide warmer for up to 2 min to evaporate the remaining EtOH. Probe mixture (10  $\mu$ l) was applied to 1 target area and immediately covered with a coverslip. The process was repeated for additional target areas. The coverslip was sealed with rubber cement and the slides placed in a pre-warmed humidified box in a 37°C incubator for 6-16 h. To produce an assay with sufficient signal, 12-16 h hybridization should be used for most LSI probes. As the samples were paraffin-embedded they were washed with 0.4\*SSC/0.3% NP-40 wash solution. The slides

were air-dried in the dark. DAPI II counterstain (10  $\mu$ l) was applied to the target area of slide. The slides were visualised using a suitable filter combination on an optimally performing fluorescence microscope Olympus BX63 (Olympus Corp.).

**RT-qPCR.** Total RNA was isolated from bone marrow cells using the RNAqueous™ Total RNA Isolation kit (cat. no. AM1912; Thermo Fisher Scientific, Inc.), followed by reverse transcription using the High-Capacity cDNA Reverse Transcription kit (cat. no. 4368814; Applied Biosystems Inc.) according to the manufacturer's protocols. In brief, samples were incubated at 42°C for 15 min followed by 95°C for 3 min. qPCR was performed using the SYBR® Green master mix (cat. no. 4334973; Applied Biosystems Inc.) on a QuantStudio™ 6 Flex Real-Time PCR system (Applied Biosystems Inc.). The primers for human FIP1L1-PDGFR (PDGFR-R1: 5'-TGA GAGCTTGTCTTCACTGGA-3'; PDGFR-R2: 5'-GGG ACCGGCTTAATCCATAG; FIP1L1-F1: 5'-ACCTGGTGC TGATCTTCTGAT-3'; FIP1L1-F2: 5'-AAAGAGGATACG AATGGGACTTG-3'). The primers for human DEK-NUP214 (R1: 5'-TCTCCCTGTTGGTTGATG-3'; F1: 5'-CCTACAGAT GAAGAGTAA-1; R2: 5'-GTGTCTCTCGCTCTGG-3'; F2: 5'-GGCCAGTGCTAACTTGG-3'). A total of 26 thermocycling cycles were performed as follows: 95°C for 5 min; 40 cycles of 95°C for 30 sec, 58°C for 30 sec and 72°C for 60 sec. Gene expression was normalized to an internal control, GAPDH: forward, 5'-CCGGAATTCCGTTATGGGGAA GGTGAAG-3' and reverse, 5'-CGCGGATCCGTTAACT CAATGGTGATG-3'. The relative mRNA expression level of each gene was determined using the  $2^{-\Delta\Delta C_q}$  method (3).

**Giemsa and hydrogen peroxide staining procedures.** Blood smears ~50-100  $\mu$ m thickness had 0.3% 4-8 drops of benzidine alcohol added to them drop-wise for 1 min. After 1 min, 4-8 drops of hydrogen peroxide were added immediately. When the slides turned blue they were washed immediately with water. Giemsa solution was diluted and used to stain the blood smears. The blood smears were fixed with formalin for 2-3 min at room temperature prior to staining. The blood smear should be thin and suitable and uniformly distributed. Giemsa was dropped to cover the blood smears at room temperature for 15-30 min. The slides were inspected using a fluorescent microscope OLYMPUS BX53 (Olympus Corp.) after drying.

## Discussion

Although FIP1L1-PDGFR rearrangement usually presents in patients with diseases such as chronic myeloproliferative neoplasms with eosinophilia, it also presents in patients with blastic phase chronic myeloproliferative neoplasms. In certain cases, FIP1L1-PDGFR rearrangement is involved in AML or T-cell lymphoblastic lymphoma associated with marked eosinophilia (8,9). The present study reported the rare case of a young woman who was diagnosed with AML associated with DEK-NUP214 and FIP1L1-PDGFR rearrangements. When the patient relapsed with leukemia, she achieved complete hematological remission within 1 month of imatinib monotherapy. The patient maintained complete hematological remission for 2 months. Therefore, imatinib monotherapy may

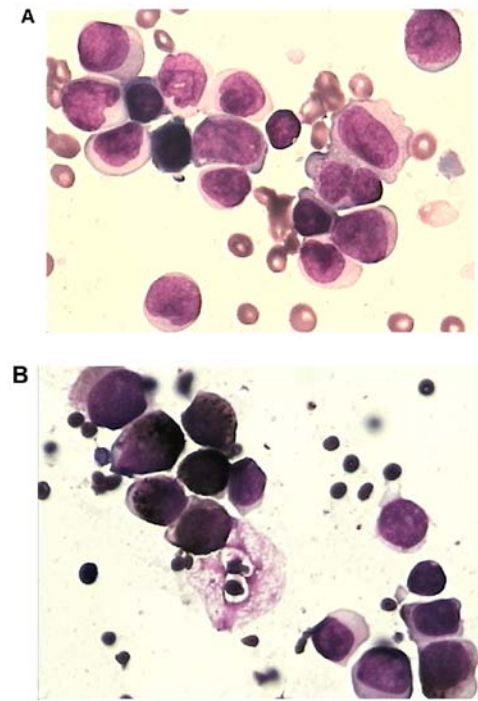

Figure 1. Bone marrow smears taken from the patient with AML. (A) Giemsa staining of a bone marrow smear taken at diagnosis of AML showing infiltration of granular blasts and monoblasts associated with Auer corpuscles. There was no increase in the levels of eosinophils (magnification, x1,000). (B) Peroxidase staining of a bone marrow smear exhibiting 47% strong positive, 20% weak positive and 33% negative staining (magnification, x1,000). AML, acute myeloid leukemia.

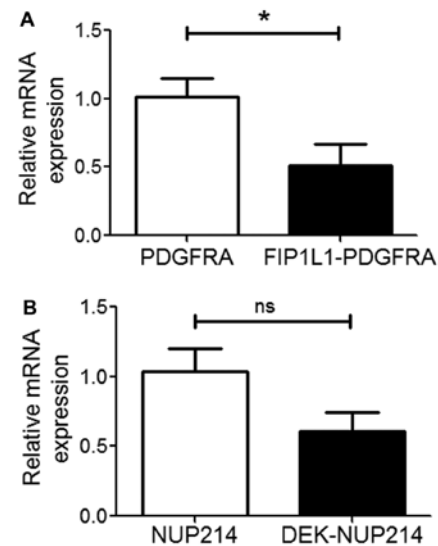

Figure 2. Relative expression levels of (A) FIP1L1-PDGFR fusion gene compared with the normal control PDGFR gene, which was significantly decreased ( $P=0.03$ ) and (B) DEK-NUP214 fusion gene compared with the normal control NUP214 gene, which was not significantly decreased ( $P=0.08$ ).  $n=5$  samples from the patient per group. Significance was determined using a paired Student's t-test. Values indicate mean  $\pm$  standard deviation. \* $P<0.05$ . DEK, DEK proto-oncogene; FIP1L1, FIP-like-1; ns, not significant; NUP214, nucleoporin 214; PDGFR, platelet-derived growth factor receptor  $\alpha$ .

effectively achieve complete hematological remission of this type of AML. Although remission lasted for only 2 months, this may provide enough time for the patient to prepare for



DEK-NUP214. The patient presented with an aggressive form of AML, relapsing twice following allogeneic stem cell transplantation; however, treatment with dasatinib (the second generation of tyrosine kinase inhibitors followed by imatinib; 100 mg once daily) concurrently with chemotherapy plus irradiation resulted in control of the disease for 30 months and resolution of eosinophilia, indicating that this fusion gene may be sensitive to dasatinib (17).

Two previous studies, Barraco *et al* (2) and Valent *et al* (12) describe cases that are consistent with the present study. In one of these studies, the patient received imatinib (100 mg/d), and achieved morphological and molecular remission within 6 months of the first administration, which lasted for 36 months (2). Barraco *et al* (2) reported a patient with acute eosinophilia leukemia associated with FIP1L1-PDGFR A rearrangement. The patient was treated with imatinib monotherapy and achieved complete hematological, cytogenetic and molecular remission within 1, 3 and 6 months, respectively. Furthermore, the remission response without relapse lasted for 5 years. In the present case report, monotherapy with imatinib resulted in complete morphological remission within 1 month of leukemia relapse. However, monotherapy with imatinib did not achieve cytogenetic or molecular responses, and the leukemia relapsed after 2 months. The DEK-NUP214 rearrangement, as a factor of poor prognosis in patients with AML, may have affected the molecular responses and prognosis in this case.

The FIP1L1-PDGFR A fusion gene is a powerful clonality marker for the direct diagnosis of eosinophilia-associated disease (18), which is generated from a submicroscopic 800 kb interstitial deletion on chromosome 4, del(4)(q12q12). It has been reported that the interstitial deletion cannot be detected by conventional cytogenetic analysis or FISH, as the deleted segment contains the basic gene structure required for FISH testing (18). As a result, the majority of patients who present with eosinophilia possess a normal karyotype (1). Therefore, a diagnosis of eosinophilia relies on FISH analysis to detect the del(4)(q12q12), as well as RT-PCR to test for the FIP1L1-PDGFR A fusion gene (18,19). Furthermore, false-negative results can occur in FISH or RT-PCR testing. To improve the diagnostic accuracy, these two tools should be used together.

In conclusion, the present study reported that monotherapy with imatinib induced hematological remission even in a rare case of AML associated with DEK-NUP214 and FIP1L1-PDGFR A rearrangements when leukemia relapsed. During hematological remission, the patient was in good compliance with imatinib without side effects. The present case study indicated that the tyrosine kinase inhibitor may be a sensitive and effective treatment for patients with AML with FIP1L1-PDGFR A rearrangement. However, for this type of AML associated with two types of fusion genes, particularly the DEK-NUP214 fusion gene with poor prognosis, it is difficult to eradicate minimal residual leukemia in order to acquire long-term survival using chemotherapy or molecular-targeted monotherapy. It is necessary to treat this type of AML with hematopoietic stem cell transplantation in order to improve survival time. Furthermore, the combination of FISH and RT-PCR testing should be used for accurate diagnosis of patients with eosinophilia.

## Acknowledgements

The authors would like to thank Dr Jing Bai Department of Hematology, First Bethune Hospital of Jilin University (Jilin, China) for their technical support.

## Funding

The present study was funded by the Norman Bethune Program of Jilin University (grant no. 2012224) and the National Natural Science Foundation of China (grant nos. 81770149 and 81100350).

## Availability of data and materials

The datasets used and/or analyzed during the current study is available from the corresponding author on reasonable request.

## Authors' contributions

YT was the chief physician who provided the case and was a major contributor in writing the manuscript. YY provided funding and was a major contributor in writing the manuscript and performing the analysis and interpretation of data. HL performed the FISH. ZD performed the immunohistochemistry. RH performed the flow cytometry experiments. TY and JS performed the FISH and analyzed data. ZD analyzed the data. All the authors read and approved the final manuscript.

## Ethics approval and consent to participate

Not applicable.

## Patient consent for publication

Written informed consent was obtained from the patient's father for publication of the present study; the patient authorized her father to provide informed consent as she was in ill health at the time.

## Competing interests

The authors declare that they have no competing interests.

## References

- Arber DA, Orazi A, Hasserjian R, Thiele J, Borowitz MJ, Le Beau MM, Bloomfield CD, Cazzola M and Vardiman JW: The 2016 revision to the World Health Organization classification of myeloid neoplasms and acute leukemia. *Blood* 127: 2391-2405, 2016.
- Barraco D, Carobolante F, Candoni A, Simeone E, Piccaluga P, Tabanelli V and Fanin R: Complete and long-lasting cytologic and molecular remission of FIP1L1-PDGFR A-positive acute eosinophilic myeloid leukemia, treated with low-dose imatinib monotherapy. *Eur J Haematol* 92: 541-545, 2014.
- Huang Q, Snyder DS, Chu P, Gaal KK, Chang KL and Weiss LM: PDGFR A rearrangement leading to hyper-eosinophilia, T lymphoblastic lymphoma, myeloproliferative neoplasm and precursor B-cell acute lymphoblastic leukemia. *Leukemia* 25: 371-375, 2011.
- Noel P: Eosinophilic myeloid disorders. *Semin Hematol* 49: 120-127, 2012.
- Savage N, George TI and Gotlib J: Myeloid neoplasms associated with eosinophilia and rearrangement of PDGFR A, PDGFR B, and FGFR1: a review. *Int J Lab Hematol* 35: 491-500, 2013.

6. Sandén C, Ageberg M, Petersson J, Lennartsson A and Gullberg U: Forced expression of the DEK-NUP214 fusion protein promotes proliferation dependent on upregulation of mTOR. *BMC Cancer* 13: 440, 2013.
7. Fanta PT, Sicklick JK, Betz BL and Peterson MR: In vivo imatinib sensitivity in a patient with GI stromal tumor bearing a PDGFRA deletion DIM842-844. *J Clin Oncol* 33: e41-e44, 2015.
8. Reiter A and Gotlib J: Myeloid neoplasms with eosinophilia. *Blood* 129: 704-714, 2017.
9. Metzgeroth G, Walz C, Score J, Siebert R, Schnittger S, Haferlach C, Popp H, Haferlach T, Erben P, Mix J, *et al*: Recurrent finding of the FIP1L1-PDGFR A fusion gene in eosinophilia-associated AML and lymphoblastic T-cell lymphoma. *Leukemia* 21: 1183-1188, 2007.
10. Deschler B and Lubbert M: Acute myeloid leukemia: Epidemiology and etiology. *Cancer* 107: 2099-2107, 2006.
11. Grimwade D, Hills RK, Moorman AV, Walker H, Chatters S, Goldstone AH, Wheatley K, Harrison CJ and Burnett AK; National Cancer Research Institute Adult Leukaemia Working Group: National Cancer Research Institute Adult Leukaemia Working Group Refinement of cytogenetic classification in acute myeloid leukemia: Determination of prognostic significance of rare recurring chromosomal abnormalities among 5876 younger adult patients treated in the United Kingdom Medical Research Council trials. *Blood* 116: 354-365, 2010.
12. Tarlock K, Alonzo TA, Moraleta PP, Gerbing RB, Raimondi SC, Hirsch BA, Ravindranath Y, Lange B, Woods WG, Gams AS and Meshinchi S: Acute myeloid leukaemia (AML) with t(6;9) (p23;q34) is associated with poor outcome in childhood AML regardless of FLT3-ITD status: A report from the Children's Oncology Group. *Br J Haematol* 166: 254-259, 2014.
13. Ishiyama K, Takami A, Kanda Y, Nakao S, Hidaka M, Maeda T, Naoe T, Taniguchi S, Kawa K, Nagamura T, *et al*: Allogeneic hematopoietic stem cell transplantation for acute myeloid leukemia with t(6;9)(p23;q34) dramatically improves the patient prognosis: A matched-pair analysis. *Leukemia* 26: 461-464, 2012.
14. Valent P, Gleich GJ, Reiter A, Roufosse F, Weller PF, Hellmann A, Metzgeroth G, Leiferman KM, Arock M, Sotlar K, *et al*: Pathogenesis and classification of eosinophil disorders: A review of recent developments in the field. *Expert Rev Hematol* 5: 157-176, 2012.
15. Baccarani M, Cilloni D, Rondoni M, Ottaviani E, Messa F, Merante S, Tiribelli M, Buccisano F, Testoni N, Gottardi E, *et al*: The efficacy of imatinib mesylate in patients with FIP1L1-PDGFR A-positive hypereosinophilic syndrome. Results of a multicenter prospective study. *Haematologica* 92: 1173-1179, 2007.
16. Ng HJ, Tan DCL, Yiu RC and How GF: Maintenance therapy with Imatinib appears necessary despite molecular remission in FIP1L1-PDGFR A fusion gene positive hypereosinophilic disorder. *Leuk Res* 32: 169-171, 2008.
17. Campregher PV, Halley NDS, Vieira GA, Fernandes JF, Velloso EDRP, Ali S, Mughal T, Miller V, Manguiera CLP, Odone V and Hamerschlag N: Identification of a novel fusion TBL1X R1-PDGFR B in a patient with acute myeloid leukemia harboring the DEK-NUP214 fusion and clinical response to dasatinib. *Leuk Lymphoma* 58: 2969-2972, 2017.
18. Pardanani A, Ketterling RP, Brockman SR, Flynn HC, Paternoster SF, Shearer BM, Reeder TL, Li CY, Cross NC, Cools J, *et al*: CHIC2 deletion, a surrogate for FIP1L1-PDGFR A fusion, occurs in systemic mastocytosis associated with eosinophilia and predicts response to imatinib mesylate therapy. *Blood* 102: 3093-3096, 2003.
19. Pardanani A, Brockman SR, Paternoster SF, Flynn HC, Ketterling RP, Lasho TL, Ho CL, Li CY, Dewald GW and Tefferi A: FIP1L1-PDGFR A fusion: Prevalence and clinicopathologic correlates in 89 consecutive patients with moderate to severe eosinophilia. *Blood* 104: 3038-3045, 2004.