

Coexistence of small gastrointestinal stromal tumor and pancreatic cancer: A case report and literature review

XIA CHEN^{1*}, YIWEI TAN^{2*} and AN'AN GONG²

Departments of ¹Endocrinology and ²Hepatopancreatobiliary Surgery,
Yiwu Central Hospital, Yiwu, Zhejiang 322000, P.R. China

Received May 12, 2023; Accepted August 16, 2023

DOI: 10.3892/ol.2023.14096

Abstract. Small gastrointestinal stromal tumors (GISTs) are rare and malignant tumors that originate in the mesenchymal tissue. Due to their insidious onset and nonspecific symptoms, they are often misdiagnosed, and are generally detected during the diagnosis and treatment of other diseases. The present case report reviewed the treatment process of a patient with a small GIST coexisting with pancreatic cancer who was admitted to the Yiwu Central Hospital (Yiwu, China) in June 2018. The patient was diagnosed and treated comprehensively using a combined approach of urology, and gastrointestinal and hepatobiliary surgery. The present case report provides important clinical insights, which allow for an improved understanding of GIST and provides a reference for clinical treatment.

Introduction

A gastrointestinal stromal tumor (GIST) is a spindle cell tumor of the gastrointestinal tract derived from mesenchymal tissue and accounts for ~0.2% of gastrointestinal tumors worldwide (1). In China, the incidence rate of GIST is 1-2/100,000 individuals (2,3). Clinical data have shown that GIST can occur in various parts of the digestive tract; however, the stomach is the most common location, accounting for 60-70% of cases, followed by the small intestine accounting for 20-30% of cases, and the colon and rectum accounting for 18.1% of cases. The disease may also present in the esophagus, mesentery, momentum and retroperitoneum (4,5). Small GISTs are rare with the incidence of small GISTs coexisting with pancreatic cancer even rarer and in recent years, to the best of our knowledge, only one case of pancreatic body cancer being mistaken for GIST has been

reported in Chinese and English literature (6). In the present study, a 54-year-old male patient with a primary small pelvic GIST coexisting with pancreatic cancer was reported on for the first time, to the best of our knowledge. The present case report provides interesting clinical insights that may assist in future diagnosis and treatment of similar cases.

Case report

A 54-year-old male patient was admitted to the Yiwu Central Hospital (Yiwu, China) for diagnosis and treatment in June 2018, due to 'right ureteral calculi found in physical examination for 2 days'. A total of 2 days before admission, a B-ultrasound examination of the patient's urinary system in Yiwu Second People's Hospital (Yiwu, China) showed 'right upper ureteral calculi and pelvic space occupation'. The patient reported frequent and urgent urination, pain during urination and occasional discomfort in the lower abdomen. Physical examination upon admission revealed a body temperature of 36.9°C, a pulse of 100 bpm, respiration of 19 breaths/min, blood pressure of 104/74 mmHg (1 mmHg=0.133 kPa) and oxygen saturation of 99%. No notable abnormalities were found in the cardiopulmonary examination. Urinary CT results indicated 'right upper ureteral calculi, dilation of the upper ureter and renal pelvis, low-density lesions of the left kidney and masses in the adnexal right lower abdomen'. An auxiliary examination was performed and routine blood testing revealed a white blood cell count of $12.01 \times 10^9/l$, CRP of 161.10 mg/l and a neutrophil count of $8.90 \times 10^9/l$. Coagulation parameter assessment revealed fibrinogen levels of 6.767 g/l and D-dimer levels of 2,330 mg/l, and the blood type of the patient was Rh-positive B. Urine analysis revealed sedimentary white blood cells at 102/ml and urinary sediment epithelial cells at 13/ml. Biochemical analysis indicated g-glutamyl transferase levels of 353 U/l and alkaline phosphatase levels of 349 U/l. A color Doppler ultrasound of the digestive system showed multiple calculi in the upper right ureter with right hydronephrosis and a left renal cyst with prostatic hyperplasia with calcification. Chest posterior-anterior CT showed no notable substantial lesions. The preliminary diagnoses were right ureteral calculi with hydronephrosis and a pelvic mass. As the nature of the pelvic space occupation was unknown and the routine blood test indicated an inflammatory reaction, broad-spectrum antibacterial drugs for anti-infection treatment were temporarily administered. Subsequently, an

Correspondence to: Dr An'an Gong, Department of Hepatopancreatobiliary Surgery, Yiwu Central Hospital, 699 Nanmen Street, Yiwu, Zhejiang 322000, P.R. China
E-mail: articsub@163.com

*Contributed equally

Key words: small gastrointestinal stromal tumor, pancreatic cancer, laparoscopic surgery

enhanced CT of the urinary system showed a pelvic space-occupying lesion, indicating the potential presence of a stromal tumor; due to these data, a puncture biopsy was recommended and space-occupying pancreatic cancer was considered (Fig. 1).

Additionally, the enhanced CT of the urinary system revealed that the distal pancreatic duct was dilated, with body and tail atrophy observed. Calculi were identified in the ventral segment of the right ureter with dilatation of the upper ureter and right renal pelvis, indicating a possible bilateral renal cyst or prostatic hyperplasia. In accordance with the opinion of experts in hepatobiliary surgery, a right indwelling ureteral stent was implanted after anti-infection treatment during urological surgery, and the pancreatic and pelvic space-occupying lesion was treated after infection control by hepatobiliary surgery. Implantation of the right indwelling ureteral stent was successfully performed under local anesthesia with antibiotics and fluid infusion administered as the postoperative treatment for the stent implantation. From these data, a postoperative diagnosis of right ureteral calculus with hydronephrosis, pelvic mass and pancreatic space-occupying lesion was made.

Following this, the patient was transferred to the hepatobiliary surgery department of the same hospital for further evaluation; subsequently, a comprehensive examination using a hepatobiliary 1.5T magnetic resonance imaging (MRI) protocol was conducted. This imaging protocol included plain scans, diffusion-weighted imaging and enhanced scans. The MRI findings revealed the presence of a space-occupying lesion in the pancreatic body, indicative of pancreatic cancer. Additionally, atrophy was observed in the distal body and tail glands of the pancreas, accompanied by pancreatic duct dilatation. Furthermore, the examination revealed multiple cysts in the liver with bilateral renal cysts observed, bilateral renal cysts have no pathological concern (Fig. 2). Diagnoses of a pancreatic space-occupying lesion in the pelvic space, a hepatic cyst, a renal cyst and a right ureteral calculus with hydronephrosis were made. A definitive diagnosis was ascertained for the patient following a multidisciplinary expert consultation and the evaluation indicated the presence of a space-occupying lesion in the pancreas, raising concern for possible pancreatic cancer. The presence of a pancreatic tumor could not be conclusively ruled out at this stage and additionally, a space-occupying lesion in the pelvic region was identified, warranting further investigation. Moreover, the expert consultation considered the possibility of a small GIST being present. Surgery was deemed the most appropriate primary treatment for pancreatic cancer with the aim to remove the tumor, and keep the biliary and pancreatic ducts unobstructed. General anesthesia was used in this case as in accordance with more extensive operations in similar cases.

The primary surgical method was laparoscopic distal pancreatectomy and small intestinal tumor resection. The specific surgical method was to be determined by the intraoperative pathological results during the operation. The patient underwent laparoscopic distal pancreatectomy, splenectomy, portal vein repair, porta hepatis, parapancreatic and paravascular lymph node dissection, and resection of the GIST, sigmoid colon and partial bladder under general anesthesia. Following successful anesthesia, the indwelling gastric tube and catheter were inserted, the 'Y' position was taken and the trocar laparoscopic guide hole was placed 10 mm below the umbilicus. Additionally, a 10-mm trocar was inserted into the midline of

the left and right clavicle above the umbilicus, and a 5-mm trocar was inserted into the anterior axillary line on both sides. During the operation, the pelvic GIST occupied ~15x10 cm. It was stiff and fixed to the anterior abdominal wall of the pelvic cavity and invaded the sigmoid bladder. Additionally, there was a palpable mass ~4 cm in diameter in the neck of the pancreas, which was invaded the splenic vein and surrounding tissue, and the tail of the pancreas was stiff. Distal pancreatectomy and splenectomy combined with porta hepatis, parapancreatic and mesenteric paravascular lymph node dissection were performed.

During the operation, multiple gastrointestinal surgery experts were consulted. In agreement with the consensus recommendation, the small intestine and the sigmoid colon were cut 5 cm away from the mass and closed, and 15 cm of the small intestine and 10 cm of the long intestine were removed. The long sigmoid colon was removed and the mass was resected after removing part of the bladder wall. Continuous suture was performed to repair the bladder. The small intestine and sigmoid colon were sutured end to end and the mesentery was repaired. The colon anastomosis was ~35 cm from the anus and the small intestine anastomosis was 85 cm away from the ileocecal loop. After the operation, meticulous hemostasis and abdominal cavity irrigation were performed, a drainage tube was inserted and the trocar laparoscopic hole was closed layer by layer. The operation lasted 97 min and the intraoperative bleeding volume was 72 ml. The operation was smooth, the anesthesia was satisfactory and the patient returned to the ward safely. After the operation, the patient was treated with antibiotics, stomach nourishment and fluid supplement. A plain abdominal CT scan showed postoperative tumor occupation changes in the pancreas and peripancreatic inflammatory exudation 8 days post-surgery (Fig. 3).

Postoperative hematoxylin and eosin (H&E) staining pathology findings showed: i) Moderately differentiated adenocarcinoma (pancreas) ~4.5x4x2 cm in size, invaded peripancreatic fibrous adipose tissue and invaded nerves (Fig. 4A); ii) no lymph node metastasis was observed with 0/8 lymph nodes (near the splenic portal) and 0/4 lymph nodes affected; iii) a stromal (small intestine) tumor ~8x7x5 cm in size (Fig. 4B), with necrosis, mitosis <5/50 high power field, moderate risk, invaded the myometrium of the sigmoid colon and mesentery of the small intestine and sigmoid. A small amount of bladder muscle wall adhered to and fused with the fibers and adipose tissue around the tumor; iv) negative margins of the pancreas, small intestine and sigmoid colon; and v) spleen tissue immunohistochemistry (Fig. 5). GIST1 and pancreatic cancer specimens were fixed with 4% neutral buffered formalin (at 35°C for 24 h), dehydrated and cleared with 70% ethanol for 3 h, 30% ethanol for 3 h, 90% ethanol for 2 h, 95% ethanol for 2.5 h, 100% ethanol I for 1.5 h and 100% ethanol II for 1.5 h before being embedded in paraffin and sectioned at 5 μ m. Immunohistochemistry was performed using EnVision (OriGene Technologies, Inc.) two-step method and DAB staining. Each specimen was subjected to immunohistochemical detection of antibodies against CD117 (cat. no. ZA-0523), Dog-1 (cat. no. ZM-0371), CD34 (cat. no. ZM-0046), Ki-67 (cat. no. ZM-0166), S-100 (cat. no. ZM-0224), Vim (cat. no. TA801297), SMA (cat. no. ZM-0003), Desmin (cat. no. ZM-0610), CK7 (cat. no. ZM-0071), CK19 (cat. no. ZA-0670), CK20 (cat. no. ZA-0574), P53 (cat. no. ZM-0408), TTF-1 (cat. no. ZM-0270), PSA

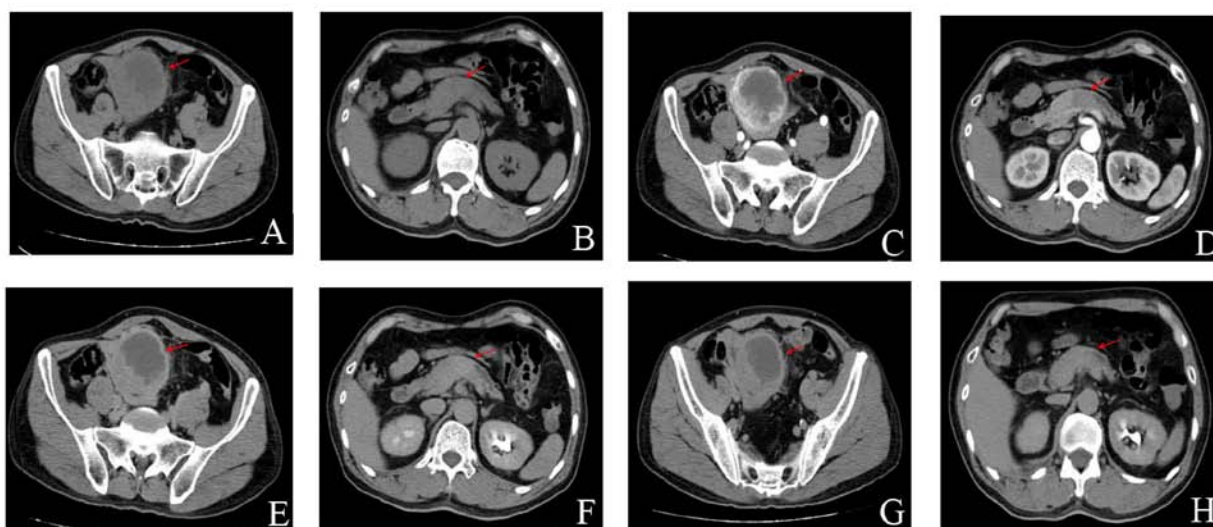

Figure 1. Enhanced CT scan of the urinary system. (A) Plain CT scan, Pelvic stromal tumor, (B) Plain CT scan, pancreatic cancer, (C) CT enhanced scan of cortical phase, pelvic stromal tumor, (D) CT enhanced scan of cortical phase, pancreatic cancer, (E) CT enhanced scan of medullary phase, pelvic stromal tumor, (F) CT enhanced scan of medullary phase, pancreatic cancer, (G) CT enhanced scan of the excretion period, pelvic stromal tumor and (H) CT enhanced scan of the excretion period, pancreatic cancer. The red arrows indicate the location of the lesion. CT, computerized tomography.

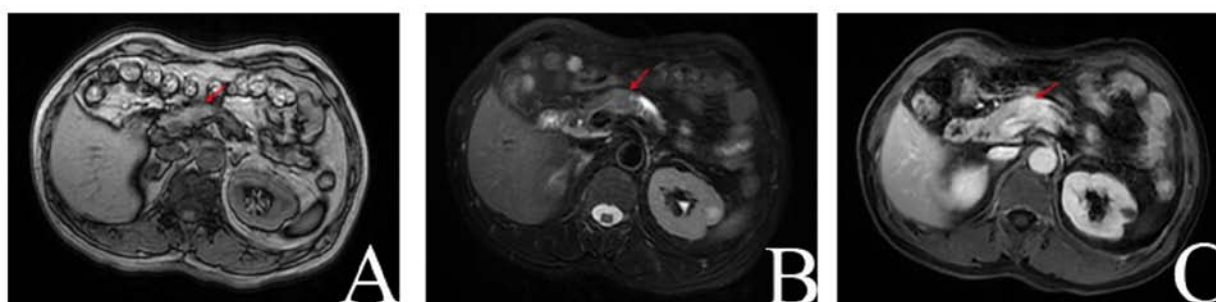

Figure 2. Hepatobiliary 1.5T magnetic resonance plain scan, diffusion weighted imaging and enhanced scan. (A) T1WI pancreatic cancer, (B) T2WI pancreatic cancer, (C) delay period, pancreatic cancer. T1WI, T1-weighted image; T2WI, T2-weighted image. The red arrows indicate the location of the lesion.

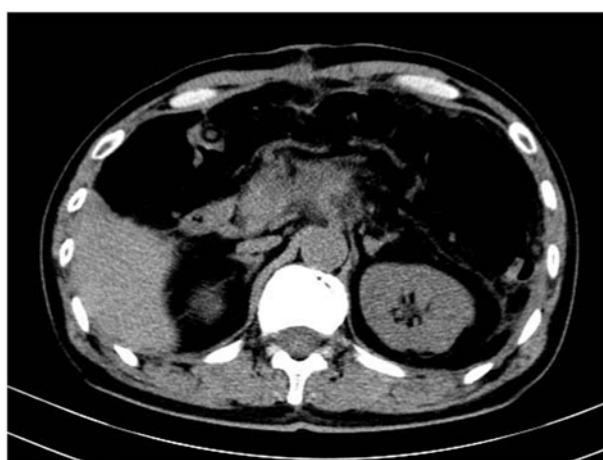

Figure 3. Plain abdominal CT scan showing the postoperative changes of the pancreas. CT, computerized tomography.

(cat. no. ZM-0218), and CAM5.2 (cat. no. ZM-0316). All antibody reagents were purchased from OriGene Technologies, Inc. with a dilution of 1:200. Goat anti IgG was the secondary

antibody (1:2,000; Abcam; cat. no. K006153P, K000328P). Section E (E is the serial number code in pathology): Discovered on GIST1 (DOG-1; +), CD117 (+), CD34 (+), Ki-67 (10%+), S-100 (-), vimentin (+), SMA (+) and desmin (-); section R (R is another serial number code in pathology): CK7 (+), CK19 (+), CK20 (+), Ki-67 (5%+), P53 (-), thyroid transcription factor-1 (-), prostate specific antigen (-), S-100 (+) and CAM5.2 (+). The patient had a cough, low percutaneous arterial oxygen saturation and a pulmonary infection in the first 2 days after surgery. On day 4 after surgery, the patient passed gas via the anus. the patient did not show signs of distension, nausea, vomiting or fever after eating. The patient was discharged from the hospital 22 days post-surgery.

Discussion

To the best of our knowledge, the present case report describes the first case of small GIST coexisting with pancreatic cancer. GIST has no specific clinical symptoms with symptoms generally related to the location and size of the tumor, the relationship between the tumor and the intestinal wall, and the benign or malignant nature of the tumor (7). Notably, the location and size of the tumor are the main factors that determine the change in

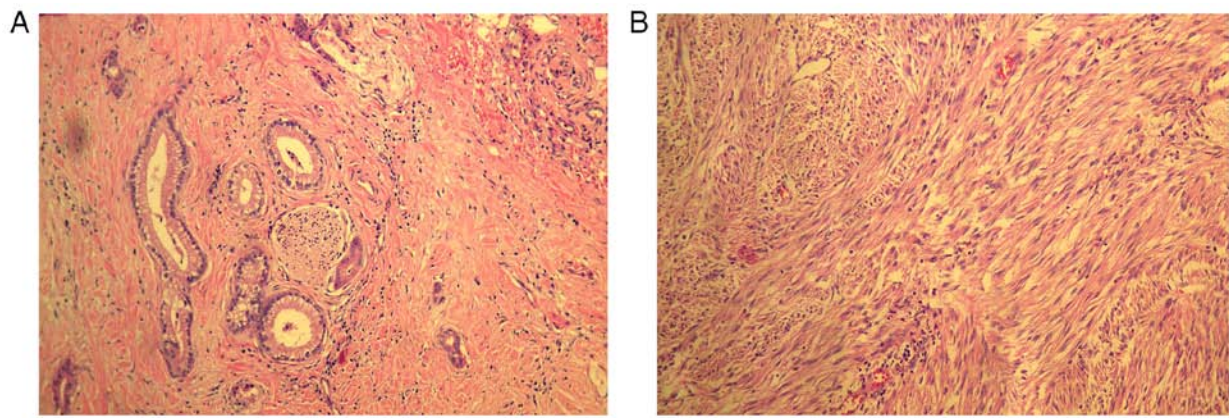

Figure 4. Pathological examination results. (A) Pancreatic cancer cells were arranged in a strip shape and inflammatory cell infiltration was visible. H&E staining, magnification, x200. (B) Mesenchymal tumor cells were mainly spindle-shaped and arranged in short bundles. The transition area between spindle-shaped cells and epithelioid cells could be seen. H&E staining, magnification, 200x. H&E, hematoxylin and eosin.

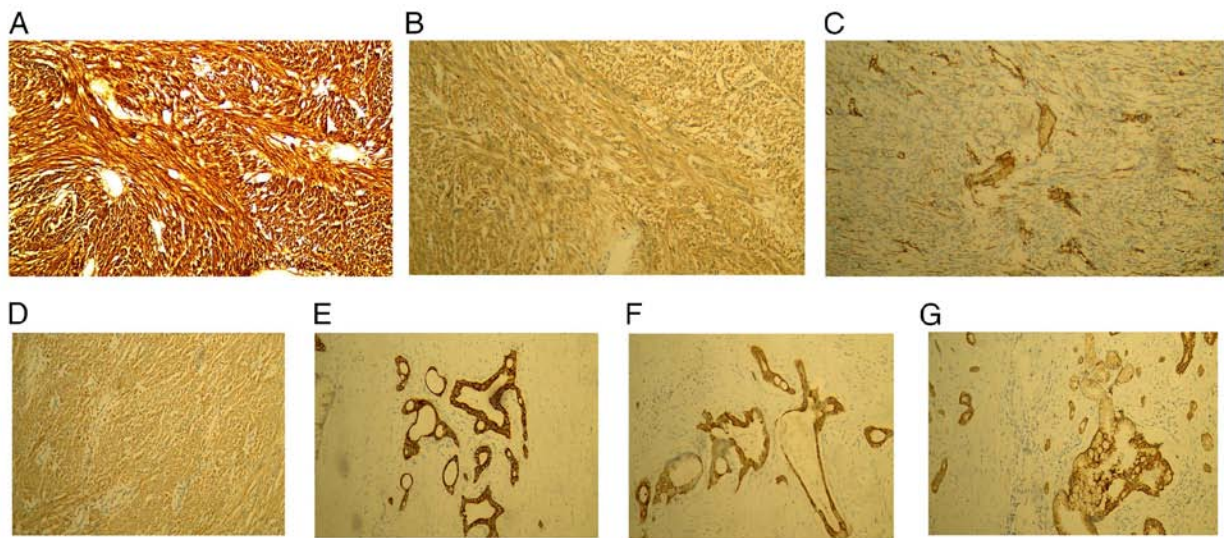

Figure 5. Immunohistochemical results. (A) dog-1 in small intestine, (B) CD117 in small intestine, (C) CD34 in small intestine, (D) vimentin in small intestine, (E) CK7 in pancreas, (F) CK20 in pancreas and (G) CAM5.2 in pancreas. GIST, small gastrointestinal stromal tumor.

symptoms (8). The most common symptoms are gastrointestinal bleeding, upper abdominal discomfort and dysphagia (9). In the present study, the patient had repeated right upper abdominal pain for 2 months, right lower back pain with hematuria for 20 days and was admitted to the hospital for examination after right ureteral calculi were found 2 days following physical examination. The diagnosis of GIST is generally difficult, and is mainly based on tumor location, histology and immunohistochemistry examination (10). In the present study, the case was complex with ureteral calculi, pancreatic cancer, pelvic small intestinal stromal tumor and hepatorenal cysts reported. During diagnosis and treatment, experts in imaging, urology, hepatobiliary surgery and gastrointestinal surgery made cooperative, comprehensive evaluations, which provided strong evidence for obtaining a more accurate diagnosis before the operation. Immunohistochemical CD117 (+) and DOG-1 (+) protein expression are the main criteria for the diagnosis of GIST (11). CD117 is highly consistent with DOG-1, with the positive rate of GIST diagnosis by CD117 being 94-98% and the positive diagnosis rate of DOG-1 being 94-96% (12). Other positive

antigens indicative of GIST include: CD34 (positive rate, 70%), SMA (positive rate, 30%), S-100 (positive rate, 5%) and desmin (positive rate, 2%) (13,14). The immunohistochemical results of the case in the present study were DOG-1 (+), CD117 (+), CD34 (+), S-100 (-), SMA (+) and desmin (-). These clinical data were consistent with the immunohistochemical diagnostic criteria of GIST (10).

GIST possesses the potential for malignant transformation and its biological behavior is assessed through tumor pathological classification. The 2017 edition of the Expert Consensus on the Diagnosis and Treatment of Gastrointestinal Stromal Tumor in China (15) divides the risk of GIST into four levels: Extremely low, low, medium and high. The risk of a tumor is directly related to its size with tumors <5 cm observed to constitute a low or moderate-low risk, and tumors >10 cm constituting a high risk (16). In the present study, the size of the small GIST tumor was 8x7x5 cm and was considered a moderate risk. During the operation, it was found that cancer cells had invaded the muscle layer of the sigmoid colon, and the mesentery of the small intestine and sigmoid colon. Additionally, a small portion

of the bladder muscle wall had adhered and was fused with the fibers and adipose tissue around the tumor. Previous clinical experience has shown that surgical resection is the preferred treatment for small GISTs and pancreatic cancer (17,18). However, due to multiple complications, the case in the present study was treated with laparoscopic distal pancreatectomy, splenectomy, portal vein repair, porta hepatis, parapancreatic and paravascular lymph node dissection, and resection of the small GIST, sigmoid colon and partial bladder under general anesthesia.

The diagnosis and treatment of the present case offers a distinct advantage as it involved cooperation among multi-disciplinary experts and the successful removal of multiple lesions through laparoscopic surgery. However, it is essential to acknowledge certain limitations, such as the rarity of the condition, resulting in limited diagnosis and treatment experience. Furthermore, the intricacies associated with diagnosis and treatment of this condition were compounded, making it challenging to arrive at a definitive diagnosis until after the surgical procedure. The results of the present study show that laparoscopic surgery for patients with small GISTs has a good clinical effect, which has clinical reference value.

In summary, GISTs are rare in clinical practice and even rarer when coinciding with pancreatic cancer. Collaborative diagnosis and treatment by multidisciplinary experts was present throughout the whole treatment process of the present case. It is hypothesized that with continuous improvement of the understanding of this disease, the ongoing in-depth study of the pathogenesis, as well as the development of more clinical studies, a more scientific basis can be provided, and ultimately reduce the recurrence rate, prolong the overall survival time and improve the overall efficacy of patients with GIST and pancreatic cancer.

Acknowledgements

Not applicable.

Funding

No funding was received.

Availability of data and materials

The datasets used and/or analyzed during the current study are available from the corresponding author on reasonable request.

Authors' contributions

XC carried out the study methodology, investigation, data curation and wrote the original draft. YT carried out the study investigation, and wrote and edited the review. AG conceived the idea for the study, supervised the study, and wrote and edited the review. XC, YT and AG confirm the authenticity of all the raw data. All authors read and approved the final version of the manuscript.

Ethics approval and consent to participate

Not applicable.

Patient consent for publication

The patient provided written informed consent for the publication of any data and/or accompanying images.

Competing interests

The authors declare that they have no competing interests.

References

1. Blay JY, Kang YK, Nishida T and von Mehren M: Gastrointestinal stromal tumours. *Nat Rev Dis Primers* 7: 22, 2021.
2. Mazur MT and Clark HB: Gastric stromal tumors. Reappraisal of histogenesis. *Am J Surg Pathol* 7: 507-519, 1983.
3. Sikai W: A national study on the incidence rate of gastrointestinal stromal tumors in urban population of China. *Chin J Med* 102: 467, 2022.
4. Miettinen M, Sarlomo-Rikala M and Lasota J: Gastrointestinal stromal tumors: Recent advances in understanding of their biology. *Hum Pathol* 30: 1213-1220, 1999.
5. Miettinen M, Majidi M and Lasota J: Pathology and diagnostic criteria of gastrointestinal stromal tumors (GISTs): A review. *Eur J Cancer* 38 (Suppl 5): S39-S51, 2002.
6. Bejiga G: Pancreatic body cancer presenting with dysphagia and palpable abdominal mass being mistaken for gastric gastrointestinal stromal tumor: 'Case report'. *Int J Surg Case Rep* 92: 106835, 2022.
7. Zhijun L, Mi Z and Shangming Y: Clinical analysis of extraabdominal and pelvic metastasis of gastrointestinal stromal tumors. *Shenzhen J Integrated Traditional Chin Western Med* 27: 143-144, 2017.
8. Wang YP, Li YI and Song C: Clinicopathological features and prognosis of small gastrointestinal stromal tumors outside the stomach. *Oncol Lett* 10: 2723-2730, 2015.
9. Fan X, Han H, Sun Z, Zhang L, Chen G, Mzee SAS, Yang H and Chen J: Prognostic value of bleeding in gastrointestinal stromal tumors: A meta-analysis. *Technol Cancer Res Treat* 20: 15330338211034259, 2021.
10. Hirota S: Differential diagnosis of gastrointestinal stromal tumor by histopathology and immunohistochemistry. *Transl Gastroenterol Hepatol* 3: 27, 2018.
11. Wu CE, Tzen CY, Wang SY and Yeh CN: Clinical diagnosis of gastrointestinal stromal tumor (GIST): From the molecular genetic point of view. *Cancers (Basel)* 11: 679, 2019.
12. Junjie Y, Yehong Y, Jinhua G, *et al*: A case of giant stromal tumor of the duodenum with cystic transformation. *Guangdong Med J* 38: 2616, 2017.
13. Arpacı T, Tokat F, Arpacı RB, Akbas T, Ugurluer G and Yavuz S: Primary pericardial extragastrointestinal stromal tumor: A case report and literature review. *Oncol Lett* 9: 2726-2728, 2015.
14. Hu D, Duan Y, Chen Y, Li B, Du Y and Shi S: A case report of gastrointestinal stromal tumor of the duodenum. *Am J Transl Res* 15: 8279-8285, 2022.
15. Gastrointestinal stromal tumor expert committee of the Chinese Society of Clinical Oncology Chinese Consensus on the Diagnosis and Treatment of Gastrointestinal Stromal Tumors (2017 Edition). *Electronic J Comprehensive Tumor Ther* 4: 31-43, 2018.
16. Shi P, Zhang J, Li Y and Ma L : Comparative study of ultrasound findings and pathological risk classification of gastrointestinal stromal tumors. *Modern Oncol Med*: 2795-2797, 2015 (In Chinese).
17. Madhavan A, Phillips AW, Donohoe CL, Willows RJ, Immanuel A, Verril M and Griffin SM: Surgical management of gastric gastrointestinal stromal tumours: Comparison of outcomes for local and radical resection. *Gastroenterol Res Pract* 2018: 2140253, 2018.
18. Masiak-Segit W, Rawicz-Pruszyński K, Skórzewska M and Polkowski WP: Surgical treatment of pancreatic cancer. *Pol Przegl Chir* 90: 45-53, 2018.



Copyright © 2023 XXXX et al. This work is licensed under a Creative Commons Attribution-NonCommercial-NoDerivatives 4.0 International (CC BY-NC-ND 4.0) License.