

Microwave ablation enhances the systemic immune response in patients with lung cancer

FUQI MA^{1*}, YUHUA LIN^{1*}, ZHENHUA NI², SHIQIANG WANG¹, MENGJIE ZHANG¹,
XIAOE WANG¹, ZHUHUA ZHANG¹, XUMING LUO¹ and XIAYI MIAO¹

¹Department of Respiratory Medicine, Putuo Hospital; ²Central Lab, Putuo Hospital,
Shanghai University of Traditional Chinese Medicine, Shanghai 200062, P.R. China

Received May 2, 2023; Accepted November 6, 2023

DOI: 10.3892/ol.2024.14239

Abstract. Microwave ablation (MWA) is a key alternative therapy to conventional surgery for the treatment of lung cancer. In addition to eliminating local tumors, MWA may promote antitumor immunological responses, such as abscopal effects in distant lesions. However, the intensity of MWA is limited and the underlying mechanisms are not well-defined. The present study assessed the impact of MWA on immune cell subsets and cytokines in patients with lung cancer. A total of 45 patients with lung cancer who underwent percutaneous lung tumor MWA were enrolled. Peripheral blood samples were collected before and 24 h after MWA and changes in immune cell subsets [lymphocytes, CD3⁺, CD4⁺ and CD8⁺ T cells, B cells and natural killer (NK) cells] and serum cytokine levels (IL-1 β , IL-2, IL-4-6, IL-8, IL-10, IL-12p70, IL-17A and F, IL-22, TNF- α , TNF- β and IFN- γ) were assessed by flow cytometry and ELISA. The number of total lymphocytes, CD4⁺ T and NK cells in the peripheral blood significantly decreased 24 h after MWA, while number of CD8⁺ T cells remained stable, leading to a higher proportion of CD8⁺ T cells. In addition, the serum levels of IL-2, IL-1 β , IL-6, IL-12p70, IL-22, TNF- α and IFN- γ were significantly increased 24 h after MWA, indicating a T helper 1 type immune response. The immune response in patients with advanced stage disease was comparable with patients in the early stage group; however, the number of total lymphocytes and CD3⁺ T cells significantly decreased and the ratio of CD4/CD8 and IL-2 levels significantly increased. The early immune response

after MWA may contribute to systemic antitumor immunity in patients with both early and advanced disease. Thus, MWA may exhibit potential as a local therapy and trigger abscopal effects in distant lesions in patients with lung cancer.

Introduction

Lung cancer is the leading cause of cancer-associated death, with high rates of morbidity and mortality (1,2). At present, surgery is the standard treatment for resectable cancer (3), however, it is associated with numerous complications and limitations, such as tissue damage and extensive thoracic adhesion. Thus, innovative treatments are required to eliminate tumors more effectively (4). Microwave ablation (MWA) is used in the treatment of inoperable early stage and metastatic lung cancer. MWA causes water molecules to vibrate and collide in microwave electromagnetic fields within tumor tissue, resulting in high temperatures and a coagulative necrotic zone that kills the local tumor (5). For local treatment, MWA is precise with minimal invasiveness and few complications (6,7). Notably, the clinical efficacy of MWA is comparable with that of surgery (8).

Unlike conventional surgery, MWA not only kills local tumors but produces abscopal effects in certain cases, resulting in reduction or removal of distant tumor lesions (9). Previous studies have reported that thermal ablation may promote the release of tumor-associated antigens (TAAs) (10,11). These may induce tumor-specific antitumor immune responses, which induce abscopal effects (12,13). Shao *et al* (14) reported that MWA induces abscopal effects and resistance to immunotherapy in a patient with advanced squamous non-small cell lung cancer (NSCLC). Xu *et al* (15) reported spontaneous regression of distant tumor lesions after MWA in patients with lung metastasis of endometrial carcinoma. To the best of our knowledge, however, few cases of MWA-induced abscopal effects have been reported (16), and the specific mechanisms underlying the abscopal effects remain to be elucidated.

In addition to MWA, other local therapies have demonstrated systemic antitumor immune responses, including abscopal effects. Radiofrequency ablation (RFA) reshapes the tumor microenvironment (TME) by promoting the recruitment of CD8⁺ T/natural killer (NK) cells and suppressing the accumulation of myeloid-derived suppressor

Correspondence to: Dr Xiayi Miao or Dr Xuming Luo, Department of Respiratory Medicine, Putuo Hospital, Shanghai University of Traditional Chinese Medicine, 164 Lanxi Road, Shanghai 200062, P.R. China
E-mail: miaoxiayi@shutcm.edu.cn
E-mail: luoxuming1@hotmail.com

*Contributed equally

Key words: lung cancer, microwave ablation, immune response, abscopal effect

and regulatory T cells (17). Notably, cryoablation induces a strong tumor-specific tumor-infiltrating lymphocyte response, increases CD8⁺ T cell and granzyme B levels and induces abscopal effects (18). Irreversible electroporation induces abscopal effects by increasing the infiltration of specific T cells and enhancing specific immune memory (19). In addition, both radiotherapy (20) and heavy ion therapy (21) may modulate occurrence of immune-induced abscopal effects.

Research into MWA-induced immune responses is primarily conducted in hepatocellular carcinoma (22) and breast cancer (23). To the best of our knowledge, MWA-induced immune responses in patients with lung cancer have rarely been reported in clinical studies (24,25). Thus, the present study assessed potential changes in immune response after MWA in patients with lung cancer. The present study aimed to provide a novel theoretical basis to study the mechanisms of MWA and occurrence of abscopal effects.

Materials and methods

Study design. Patients admitted to Putuo Hospital, Shanghai University of Traditional Chinese Medicine (Shanghai, China) were recruited. In total, 45 patients with lung cancer who successfully received MWA were involved in the present study between January 2021 and December 2022 (Table I). The inclusion criteria were as follows: i) Lung cancer (either primary or metastatic) diagnosed via histopathology or artificial intelligence-based lung computed tomography (CT) diagnostic system; ii) MWA guided by CT; iii) ≤ 5 lesions and iv) a maximum tumor diameter ≤ 3 cm. Patients were excluded according to the following criteria: i) Immunotherapy, chemotherapy, radiotherapy, glucocorticoid or immunosuppressive therapy < 3 months before enrollment; ii) serious complications after MWA, such as infection or high levels of bleeding and iii) refusal to participate in the study. Patients with lung cancer were divided into those with early (stage I-II) or advanced stage (stage III-IV) disease (26). The present study was approved by the Ethics Committee of Putuo Hospital, Shanghai University of Traditional Chinese Medicine [Shanghai, China; approval no. PTEC-A-2022-2(S)-1] and all patients provided written informed consent to participate. Peripheral blood samples were collected (prior to intervention and 24 h after MWA) to assess levels of immune cell subsets and cytokines (Fig. 1A).

CT-guided MWA. Under local anesthesia, CT-guided MWA (ECO-100E; Yigao Microwave Electric Institute) was performed. The microwave antenna was placed in the target lesion and MWA was performed by an experienced respiratory doctor under CT guidance. The ablation parameters were determined by tumor load, with a microwave irradiation frequency of 2,450 MHz and an ablation power of 40-60 W for 2-9 min. Ablation was performed according to the manufacturer's recommendations to generate a safety margin of ≥ 0.5 cm to achieve complete ablation.

Measurement of immune cell subset and cytokine levels. Briefly, peripheral blood samples were centrifuged at $1,600 \times g$ for 20 min at 4°C to separate cells and serum. Cells from blood samples were processed for immunophenotype analysis. Cells were incubated with Human TruStain FcX (No. 422302, BioLegend) for 10 min at

4°C to block the Fc receptors and fixated and permeabilized using a fix and perm buffer for 15 min at 20°C (No. GAS004, Thermo). Cells were stained with BD Multitest 6-Color TBNK Reagent (No. 644611, BD Biosciences, including CD45 PerCP-Cy5.5, CD3 FITC, CD4 PE-Cy7, CD8 APC-Cy7, CD16 PE, CD56 PE, CD19 APC). BD Multitest 6-Color TBNK dissolved in 1 ml buffered saline, and pipette 20 μ l of beforementioned antibodies into 50 μ l of blood sample according to the manufacturer's instructions. Incubate for 30 min in the dark at 20°C. Add 450 μ l of 1X BD FACS™ Lysing Solution (No. 349202, BD Biosciences) to the blood sample, and incubate for 30 min in the dark at 20°C. CD3⁺ (CD45⁺CD3⁺), CD4⁺ (CD3⁺CD4⁺) and CD8⁺ T (CD3⁺CD8⁺), B (CD3⁺CD19⁺) and NK cells (CD3⁺CD16⁺CD56⁺) were analyzed by flow cytometry (BD FACSCanto™ II, BD Biosciences), and data analysis was performed using FlowJo software (Tree Star, Inc., Ashland, OR, USA).

Cytokine concentrations in patients were quantified using ELISA kits according to the manufacturer's instructions, and these cytokines included IL-1 β (No. 20212400166, Hotgen), IL-2 (cat. no. 20222400096, Hotgen), IL-4 (No. 20222400091, Hotgen), IL-5 (No. 20222400088, Hotgen), IL-6 (No. 20172400287, Hotgen), IL-8 (No. 20212400164, Hotgen), IL-10 (No. 20212400165, Hotgen), IL-12p70 (No. ab213791, Abcam), IL-17A (No. ab216167, Abcam), IL-17F (No. ab309176, Abcam), IL-22 (No. ab216170, Abcam), TNF- α (No. 20212400161, Hotgen), TNF- β (No. ab229202, Hotgen) and IFN- γ (No. ab174443, Abcam). Briefly, serum was added to microplate strips and incubated at 20°C for 2 h. After a total of three washes with wash buffer, primary antibodies (1:100 dilution) were added and incubated for 2 h at 20°C. The wash step was then repeated. Finally, after incubation with substrate solution for 30 min at 20°C, stop solution was added. Wash buffer, substrate solution, primary antibodies and stop solution included in Elisa kit. The levels of cytokines were measured by a fully-automatic chemiluminescence platform (Hotgen c2000; Beijing Hotgen Biotech Co., Ltd.) according to the manufacturer's instructions.

Clinical observation of local effects of MWA. According to expert consensus (27), contrast-enhanced chest CT scans were performed monthly for the first 3 months after MWA. Thereafter, contrast-enhanced chest CT or positron emission tomography (PET)/CT scans and tumor markers were evaluated every 3 months to assess whether complete ablation was achieved. Complete ablation was defined as the absence of focal enhancement signals within or at the periphery of the tumor, confirmed via contrast-enhanced images.

Statistical analysis. Data are presented as the mean \pm standard error of the mean of three independent experimental repeats. GraphPad Prism 8 (Dotmatics) was used to analyze the data and generate heatmaps. Differences before and after ablation were assessed using paired Student's t-test. $P < 0.05$ was considered to indicate a statistically significant difference.

Results

Phenotypical characterization of peripheral blood mononuclear cells following MWA. Changes in immune cell subsets in peripheral blood of 45 patients with lung cancer were

Table I. Baseline characteristics of the study population.

Characteristic	Value
Median age, years (range)	59 (40-83)
Sex (%)	
Male	25 (55.56)
Female	20 (44.44)
Stage (%)	
I	33 (73.33)
II	0 (0.00)
III	4 (8.89)
IV	8 (17.78)
Number of tumors (%)	
1	22 (48.89)
2	15 (33.33)
≥3	8 (17.78)
Mean diameter of index tumor, cm	1.26±0.92
Previous treatment (%)	
Local ablative therapy	1 (2.22)
Surgical resection	6 (13.33)
None	38 (84.44)

Tumor stage was determined according to the 8th Edition of the American Joint Committee on Cancer Staging Manual (75).

assessed using flow cytometry before and 24 h after ablation (Fig. 1B). Characteristics of peripheral immune cells before and after ablation (Fig. 1C). Notably, the proportion of CD8⁺ T cells significantly increased after ablation (23.97±1.18% vs. 25.25±1.27%; Fig. 1D and E) and the CD4/CD8 ratio significantly decreased after ablation (1.95±0.13 vs. 1.74±0.13; Fig. 1F). Moreover, the proportion of CD3⁺ and CD4⁺ T, NK and B cells remained stable, with no significant differences before and after ablation (Fig. S1A-D). The proportion of immune cell subsets in the peripheral blood was also analyzed; MWA treatment notably reduced the proportion number of immune cells (Figs. 2A and B and S2). In addition, the number of total lymphocytes was not significantly increased after ablation (1,680.27±78.33 vs. 1,543.63±66.37 cells/ μ l; Fig. 3A and B), as well as the number of CD4⁺ T (689.41±37.83 vs. 630.95±37.37 cells/ μ l; Fig. 3D and E) and NK cells (304.58±22.09 vs. 260.05±16.90 cells/ μ l; Fig. 3F and G). Notably, the number of CD3⁺ T cells was markedly decreased, however, this was not significant (1,154.26±60.14 vs. 1,074.53±56.26 cells/ μ l; Fig. 3C). In addition, the number of circulating B and CD8⁺ T cells remained stable (Fig. S1E and F), with no significant difference before and after ablation.

MWA induces T helper (Th)1-type immune response. To assess serum cytokine levels after ablation in patients with lung cancer, peripheral Th1 and Th2 cytokines were measured, and the levels of multiple cytokines were altered (Figs. 4 and 5A-C). Levels of Th1 cytokines IL-2 (1.66±0.04 vs. 1.81±0.06 pg/ml; Fig. 5D), IFN- γ (0.93±0.02 vs. 0.99±0.03 pg/ml; Fig. 5E),

TNF- α (9.16±0.92 vs. 10.86±1.08 pg/ml; Fig. 5F) and IL-12p70 (1.44±0.04 vs. 1.52±0.05 pg/ml; Fig. 5G) were significantly elevated following ablation, indicative of MWA-activated Th1-type immune response. By contrast, the levels of Th2 cytokines, IL-4 and IL-10, were not significantly changed following ablation compared with before (Fig. S3A and B). In addition, significantly increased levels of proinflammatory cytokines IL-6 (20.73±2.81 vs. 29.54±5.06 pg/ml Fig. 5H), IL-1 β (1.16±0.05 vs. 1.39±0.09 pg/ml; Fig. 5I) and IL-22 (1.43±0.06 vs. 1.56±0.07 pg/ml; Fig. 5J) were observed after ablation, compared with before; however, no significant changes were observed in the levels of IL-5, IL-8, IL-17A, IL-17F and TNF- β (Fig. S3C-G).

MWA may induce immune responses in patients with early and advanced stage disease. To assess differences in immune responses after ablation according to tumor stage, patients with lung cancer were divided into early and advanced stage groups. Proportion of CD8⁺ T cells was significantly increased in patients with advanced stage disease following ablation, compared with before (26.41±2.62% vs. 27.79±2.72%; Fig. 6A), but there were no significant changes in CD3⁺, CD4⁺ T, NK and B cells. The overall number of lymphocytes was significantly decreased in patients with advanced stage disease following ablation (1,553.37±131.93 vs. 1,362.18±126.82 cells/ μ l; Fig. 6B), compared with before. This was markedly decreased in comparison with the early disease stage group, which had no significant difference between before and after ablation (1,726.44±95.29 vs. 1,609.28±75.75 cells/ μ l). Moreover, the number of CD3⁺ T cells was significantly reduced in patients with advanced stage disease after ablation compared with before (1,088.07±111.92 vs. 965.64±107.57 cells/ μ l; Figs. 6B and S1G). The number of CD4⁺ T cells was notably decreased in patients with both early (720.90±45.35 vs. 662.27±40.79) and advanced (602.97±63.94 vs. 544.83±79.49 cells/ μ l; Fig. 6B) stage disease following ablation compared with before; however, these results were not statistically significant. Results of the present study also demonstrated that the number of CD8⁺ T, NK and B cells remained unchanged after ablation (Fig. 6B).

In addition, differences in cytokine levels between groups were assessed. IL-2 levels were significantly higher in patients with advanced stage disease after ablation, compared with before (1.62±0.11 vs. 1.91±0.13; Fig. 6C), while levels remained stable in patients with early stage disease (1.68±0.05 vs. 1.77±0.07 pg/ml; Fig. 6C), with no significant differences demonstrated. There were no significant changes in the levels of IL-4, IL-5, IL-6, TNF- α , IL-1 β , IL-8, IL-10, IL-12p70, IL-17A, IL-17F, IL-22 TNF- β or IFN- γ in patients with early or advanced stage disease after ablation, compared with before (Fig. 6C-E).

Discussion

As a minimally invasive therapy, MWA is increasingly used in the treatment of lung cancer (28,29). In addition to elimination of local tumors by MWA, the resulting tumor fragments may serve as *in situ* vaccines that trigger a series of immune responses (30-32). A detailed study of MWA-mediated immunity is essential for combining MWA

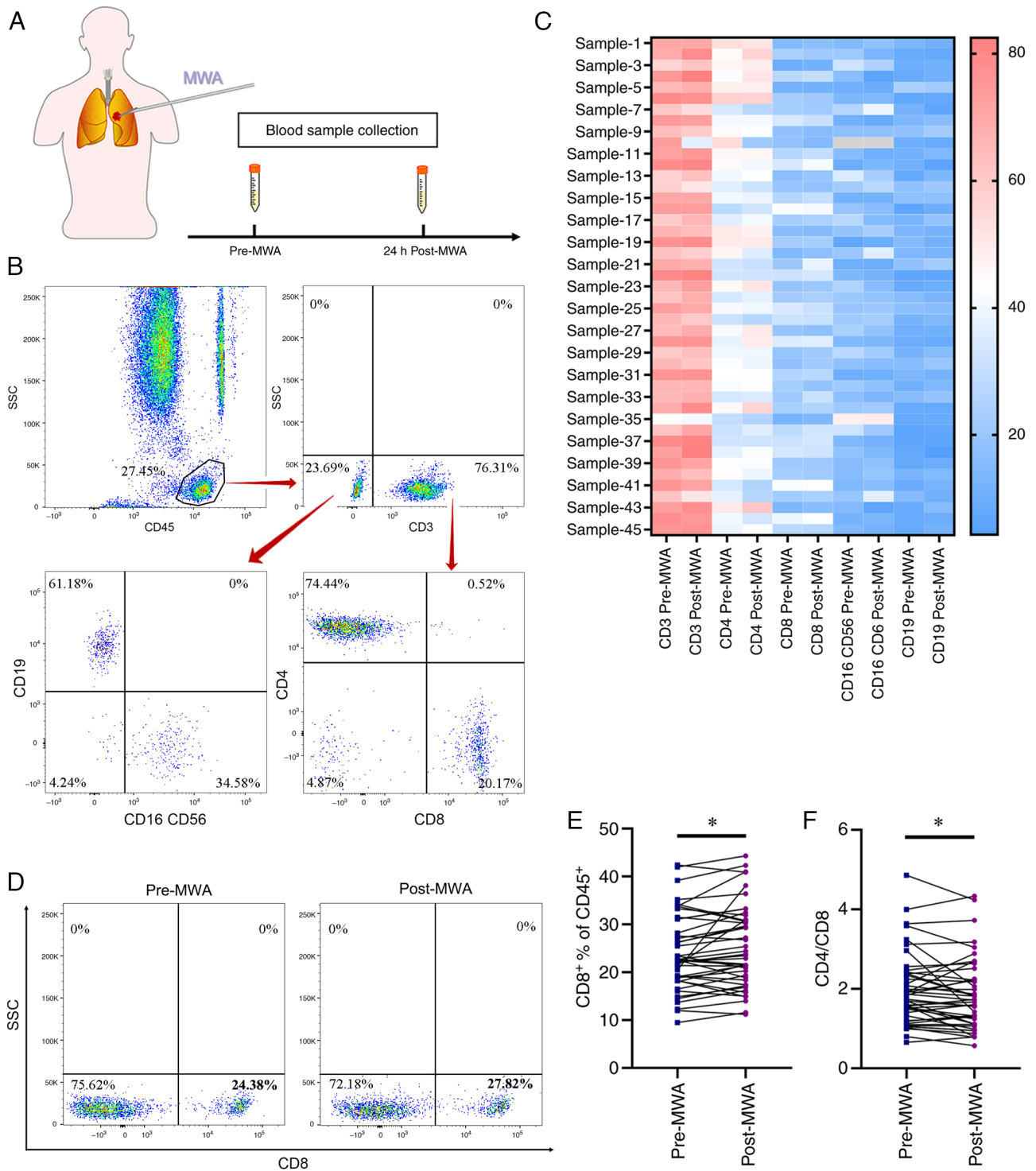

Figure 1. Proportion of peripheral lymphocytes in patients treated with MWA. (A) Study design schematic. (B) Immune cell expression was detected using flow cytometry. (C) Heatmap of changes in the proportions of peripheral CD3⁺, CD4⁺ and CD8⁺ T, NK and B cell subsets before and after ablation. Red, up-; blue, downregulation. (D) Flow cytometry analysis of CD8⁺ T cells in peripheral blood before and after ablation. (E) Increased proportions of CD8⁺ and (F) decreased ratio of CD4/CD8 in patients treated with MWA. *P<0.05. MWA, microwave ablation; NK, natural killer; SSC, side scatter.

with immunotherapy in future (33,34). In the present study, MWA induced Th1-type immune response and significantly increased the proportion of the peripheral CD8⁺ T cell subset. However, the number of peripheral total lymphocytes and CD4⁺ T and NK cells in patients with lung cancer decreased 24 h after ablation. To the best of our knowledge, these results have not been reported (24). Patients

with advanced stage disease had increased levels of CD8⁺ T cells and IL-2 and decreased levels of total lymphocytes and CD3⁺ T cells, compared with patients with early stage disease; however, the majority of parameters were comparable between groups. These results suggested that the stage of disease may not impact the MWA-induced immune response.

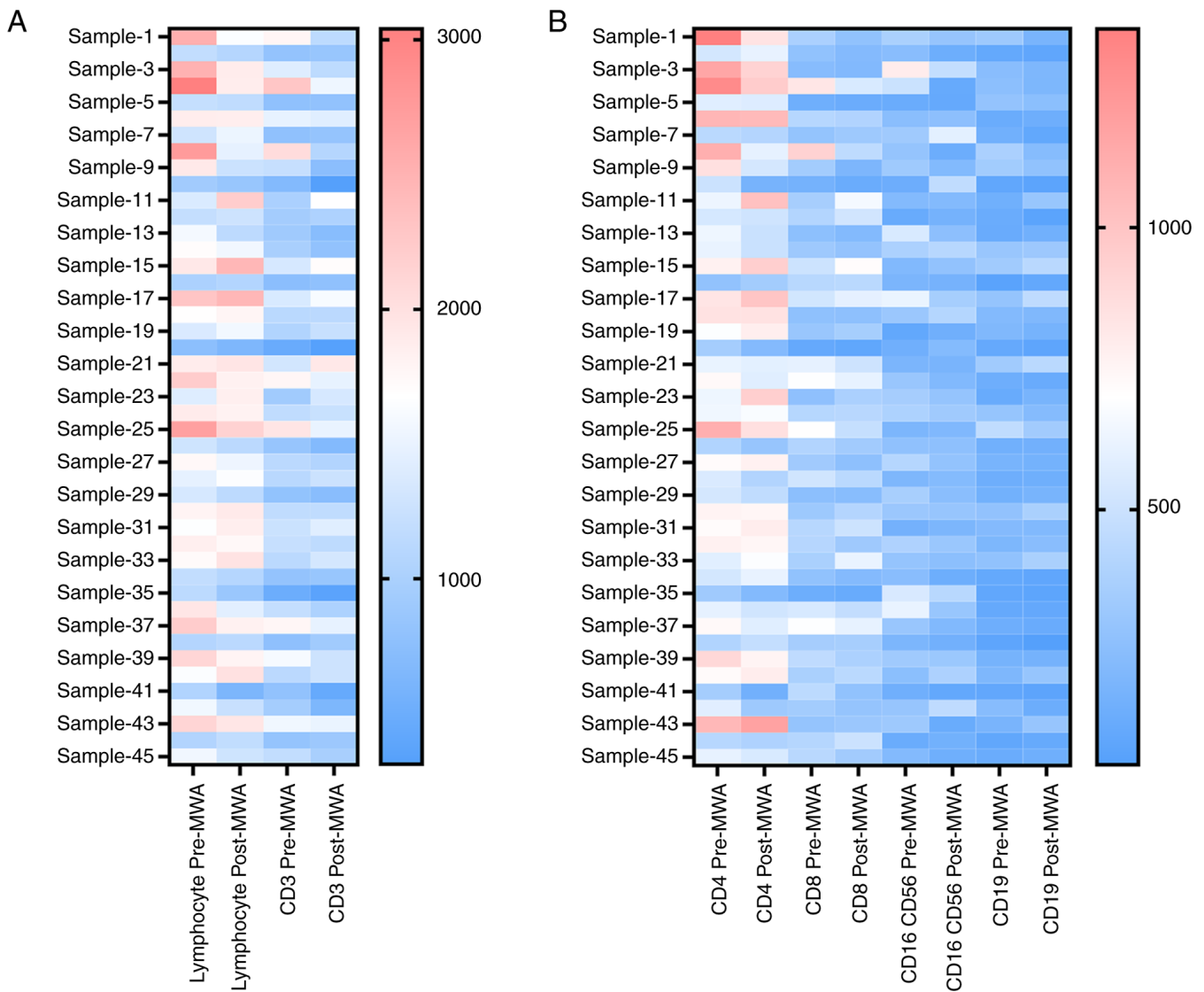

Figure 2. Number of peripheral lymphocytes in patients treated with MWA. Heatmap of changes in number of (A) peripheral total lymphocytes, including CD3⁺, (B) CD4⁺, CD8⁺ T and NK and B cell subsets before and after ablation. Red, up-; blue, downregulation. MWA, microwave ablation; NK, natural killer.

CD8⁺ T cells are immune cells that directly kill tumors. Notably, these may provide an important immune basis for abscopal effects or for the combination of MWA with immune checkpoint inhibitors in the treatment of cancer (31,35). Levels of CD8⁺ T cells increased and CD4/CD8 ratio decreased 24 h after ablation. By contrast, the proportions of CD3⁺ and CD4⁺ T, NK and B cells remained unchanged and these results were comparable with those reported in a previous study (24). Moreover, results of the present study demonstrated that MWA decreased the number of peripheral immune cells, including total lymphocytes and CD4⁺ T and NK cells; however, there were insignificant changes in number of CD8⁺ T cells. Notably, these data were not consistent with other reports: Zhou *et al* (23) reported that CD8⁺ T and NK cells are notably activated in patients with breast cancer 1 week after ablation. In addition, Wu *et al* (36) reported that the proportions of CD3⁺ and CD4⁺ T cell subsets and the CD4/CD8 ratio in the peripheral blood of patients with thyroid cancer, is significantly increased at 1 day and 2 weeks after ablation. Leuchte *et al* (22) reported that the proportion of CD3⁺ T cells in patients with hepatocellular

carcinoma is markedly increased 1 week after ablation. Thus, MWA may lead to different immune cell responses in patients with different tumors. In addition, the time after ablation is an important factor affecting the immune response (36). Further investigation with increased sample sizes is required to assess the response of immune cells.

The underlying mechanism of the MWA-induced systemic immune response is unclear. In the present study, the levels of Th1-type cytokines, such as IL-2, IFN- γ and TNF- α , were significantly elevated 24 h after ablation, while the levels of Th2-type-related cytokines, such as IL-4, IL-5 and IL-10, remained unchanged. Notably, these results were consistent with those of previous studies (25,37,38). IL-2 stimulates T cell proliferation and differentiation and enhances the function of cytotoxic T lymphocytes (39). Zhang *et al* (24) reported that levels of IL-2 notably decreased and the levels of TNF- α do not change in the peripheral blood 1 month after ablation in patients with lung cancer. In addition, Xu *et al* (25) reported that the levels of IL-2 and IFN- γ in the peripheral blood of patients with lung cancer markedly decrease 48 h after MWA

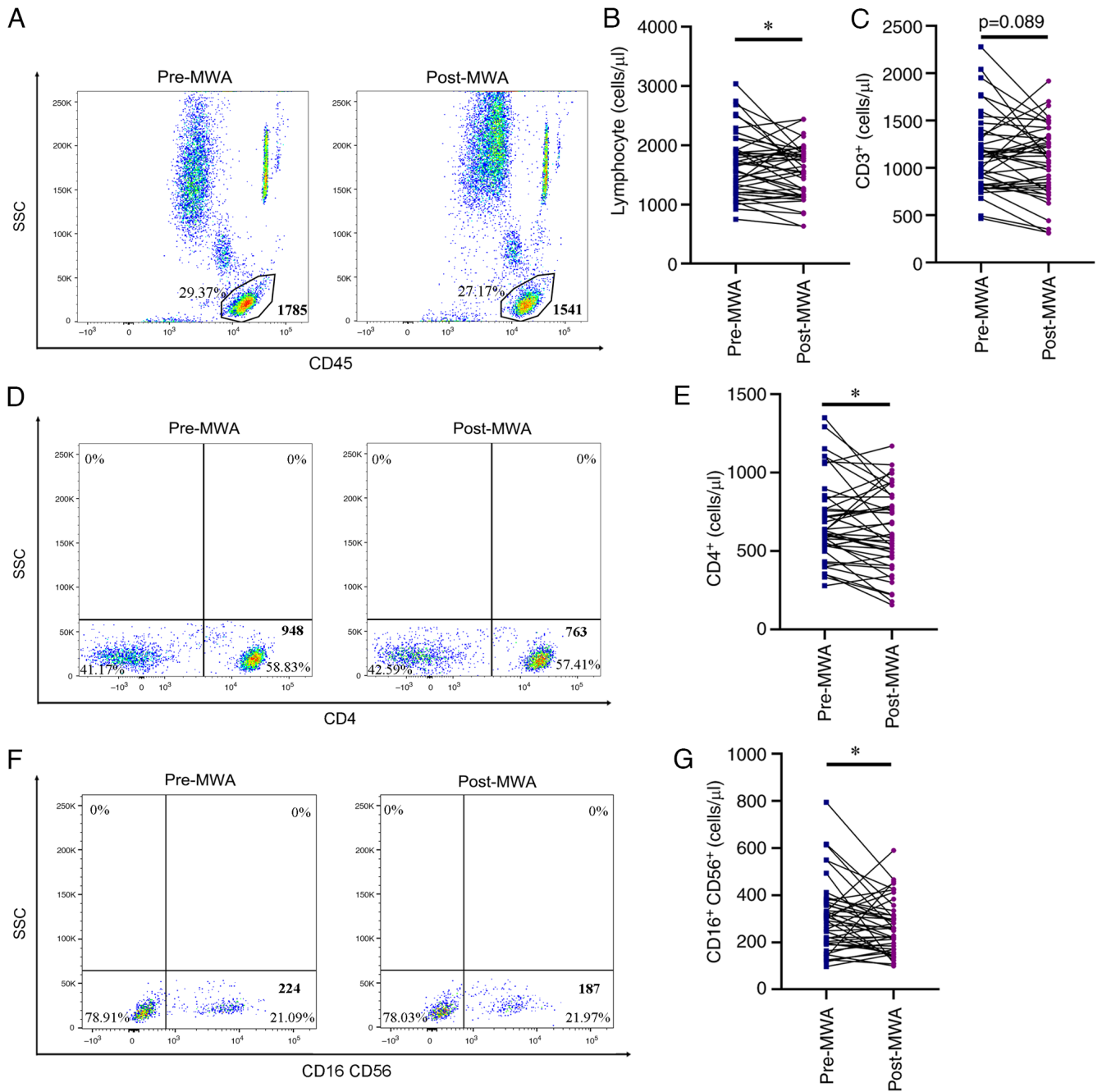

Figure 3. Number of immune cells in peripheral blood is regulated after MWA. (A) Flow cytometry analysis of (B) number of total lymphocytes in peripheral blood before and after ablation. (C) Characterization of the changes in number of CD3⁺ T cells in peripheral blood before and after ablation. (D) Flow cytometry analysis of (E) CD4⁺ T cells in peripheral blood before and after ablation. (F) Flow cytometry analysis of (G) NK cells in peripheral blood before and after ablation. *P<0.05. MWA, microwave ablation; NK, natural killer; SSC, side scatter.

and increase after 1 month, while TNF- α levels were not significantly altered. The present study demonstrated that the levels of the Th1-type cytokine IL-12p70 were markedly elevated following ablation. IL-12p70 has been reported to independently induce the differentiation and proliferation of Th1 cells and promote proliferation and killing effects of T and NK cells, especially production of IFN- γ and the formation of cytotoxic T cells (40). Zhao *et al* (41) reported that IL-12p70 and IL-12p40 levels increase significantly 24 h following MWA in patients with hepatocellular carcinoma. In summary, MWA may induce Th1-type immune responses with antitumor effects (42), and these responses may be time-dependent.

In the present study, levels of cytokines were assessed after ablation; levels of proinflammatory cytokines IL-1 β , IL-6 and IL-22 were increased in the peripheral blood after ablation. These increases may be associated with tissue repair and the acute phase response (43-45). Notably, levels of IL-8, IL-17A, IL-17F and TNF- β were not significantly changed. IL-1 β is considered to serve a key role in initiation of adaptive anti-tumor responses, promoting Th1-type immune responses and activating dendritic cells and cytotoxic T lymphocytes (46). IL-6 serves a key role in T cell proliferation and survival (47) and is also a target of NF- κ B. The simultaneous activation of NF- κ B and STAT3 in non-immune cells triggers activation of

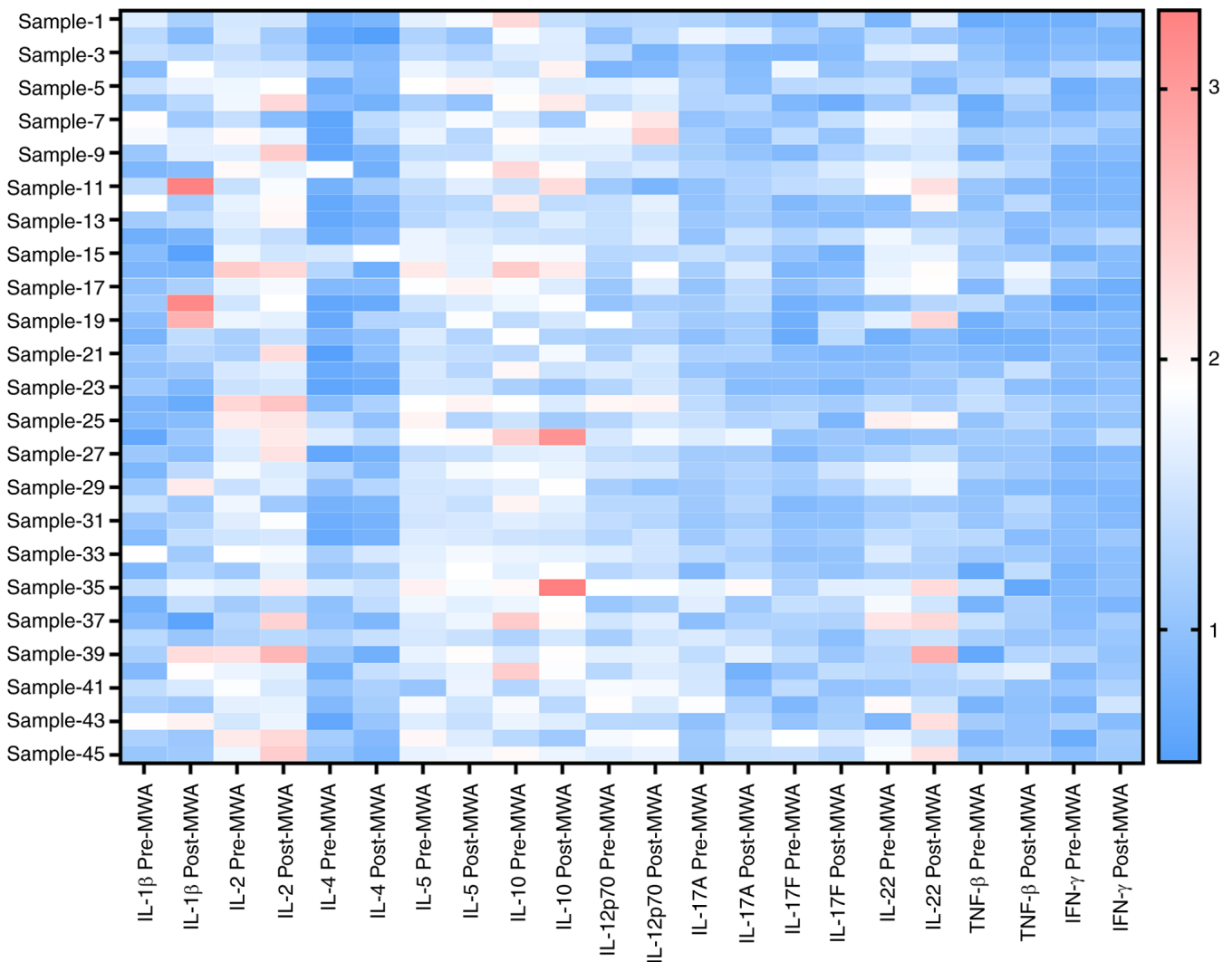

Figure 4. Heatmap of MWA-induced changes in levels of peripheral cytokines. Red, up-; blue, downregulation. MWA, microwave ablation.

the IL-6/STAT3 axis, which is closely associated with tumor development. IL-6 possesses both pro- and anti-inflammatory properties; thus, the ultimate impact of the immune response generated by IL-6 remains unclear (43). IL-22, expressed in activated T cells (48), exhibits dual functions in tumorigenesis. Notably, IL-22 has protective effects in the short term, whilst uncontrolled IL-22 activity promotes cancer growth (49). The cytokines IL-1β, IL-6 and IL-22 can be produced by macrophages, an important type of antigen-presenting cell (50-52). We hypothesized that tumor cell fragments produced by MWA may activate macrophages, potentially inducing specific antitumor immunity, which is consistent with a previous study (53). Further assessment of the specific roles of IL-1β, IL-6 and IL-22 in antitumor activity and changes in cytokine levels at different time points are required to determine the long-term effects of MWA on immune response. IL-8 is a key chemokine for chemotaxis of polymorphonuclear leukocytes and monocytes/macrophages (54), and to evaluate chemotaxis of immune cells in the short term after ablation, IL-8 levels were measured. The levels of IL-8 were not significantly changed after ablation, while Zhao *et al* (41) reported that IL-8 levels notably increase 24 h after MWA in patients with hepatocellular carcinoma. The cytokines IL-17A and IL-17F are

produced by differentiated Th17 cells (55,56). Zhou *et al* (57) reported that Th17 cells in patients with hepatocellular carcinoma are regulated 24 h after MWA, and the present study demonstrated that IL-17A and IL-17F levels did not change significantly after ablation. Th17 cells were not activated 24 h after MWA and these results were consistent with those obtained by Xu *et al* (25). TNF-β is an important Th1-type cytokine that is mainly produced by activated T cells (58). MWA did not affect levels of TNF-β in the peripheral blood; however, a Th1-type immune response was induced. Collectively, these results suggest that different tumor types induce different cytokine profiles following ablation.

It is crucial to understand the effects of MWA on immunity in patients with early or advanced stage lung cancer. However, to the best of our knowledge, there are no data describing the immune response following ablation in patients with different stages of lung cancer. In the present study, differences in immune response were investigated after ablation in patients with different stages of disease. The overall effects of MWA were comparable between patients; however, MWA decreased the number of total lymphocytes and CD3⁺ T cells and increased the proportion of CD8⁺ T cells, in patients with advanced stage disease;

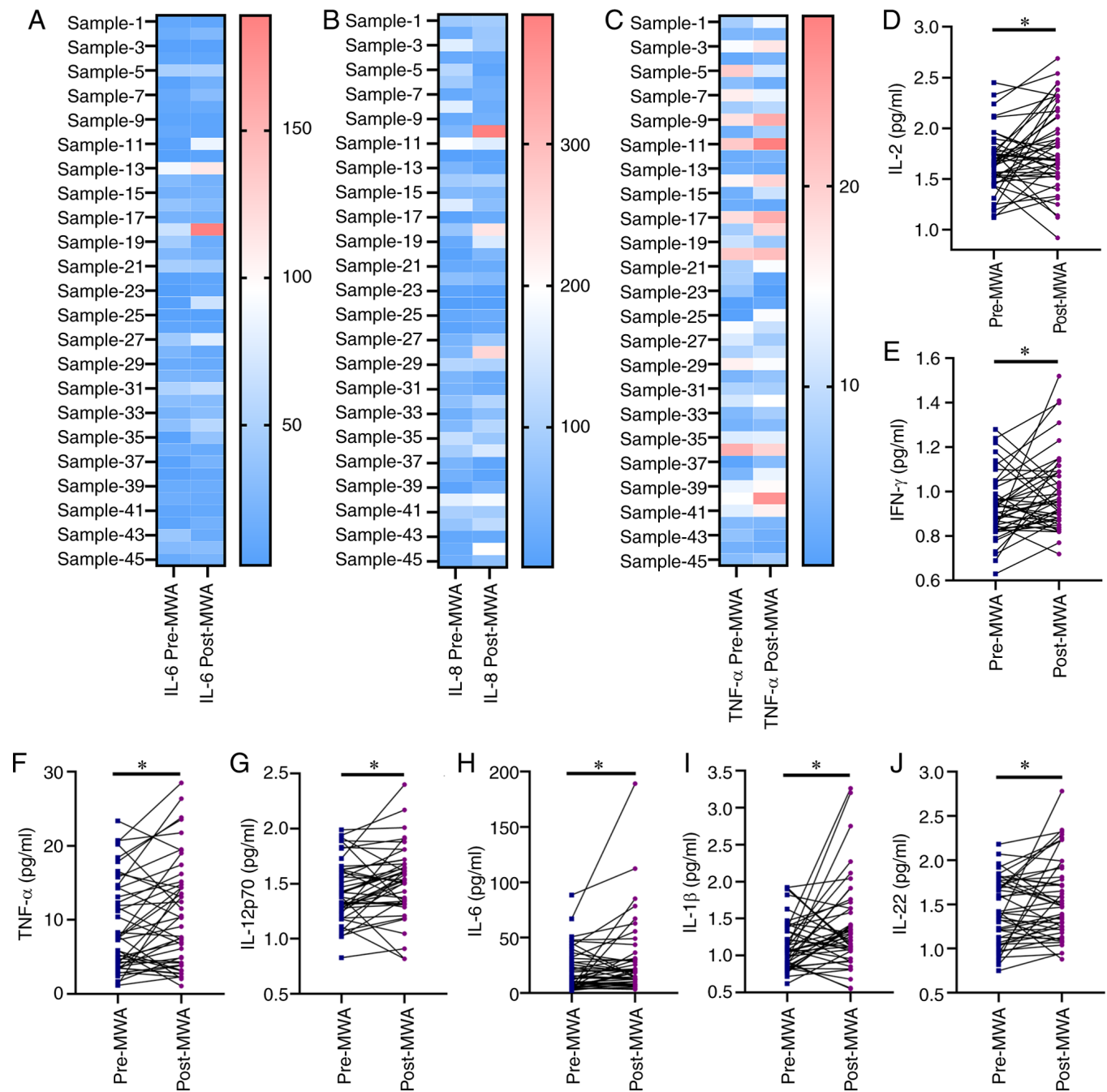

Figure 5. Changes in levels of peripheral cytokines induced by MWA. Heatmap of MWA-induced changes in levels of (A) IL-6, (B) IL-8 and (C) TNF- α peripheral cytokines. Changes in levels of (D) IL-2, (E) IFN- γ , (F) TNF- α , (G) IL-12p70, (H) IL-6, (I) IL-1 β and (J) IL-22 peripheral cytokines following ablation. * $P < 0.05$. MWA, microwave ablation.

these results were consistent with those of a previous study (59). These results indicated that decreased levels of total lymphocytes may be reflected by reduced levels of CD3⁺, but not CD8⁺, T cells in patients with advanced stage disease. Moreover, levels of NK cells were markedly reduced in patients with advanced stage disease; however, these results were not significant. Thus, further investigation with increased sample sizes is required. Furthermore, the number of CD4⁺ T cells decreased in both groups after ablation; however, these results were not significant. Thus, the effects of MWA on CD4⁺ T cells was independent of disease stage. Gabrielson *et al* (60) reported that high

levels of CD3⁺ and CD8⁺ T cell infiltration are associated with prolonged relapse-free survival, and the function of immune cells is associated with numerous factors, such as surface costimulatory molecules (61). Therefore, further preclinical studies are required to determine the association between circulating and infiltrating immune cells and the differences in immune cell function after MWA.

In the present study, analysis of cytokines in the peripheral blood demonstrated that patients with different stages of disease responded differently to MWA. IL-2 levels were higher in patients with advanced stage disease, indicating that these patients were more susceptible to

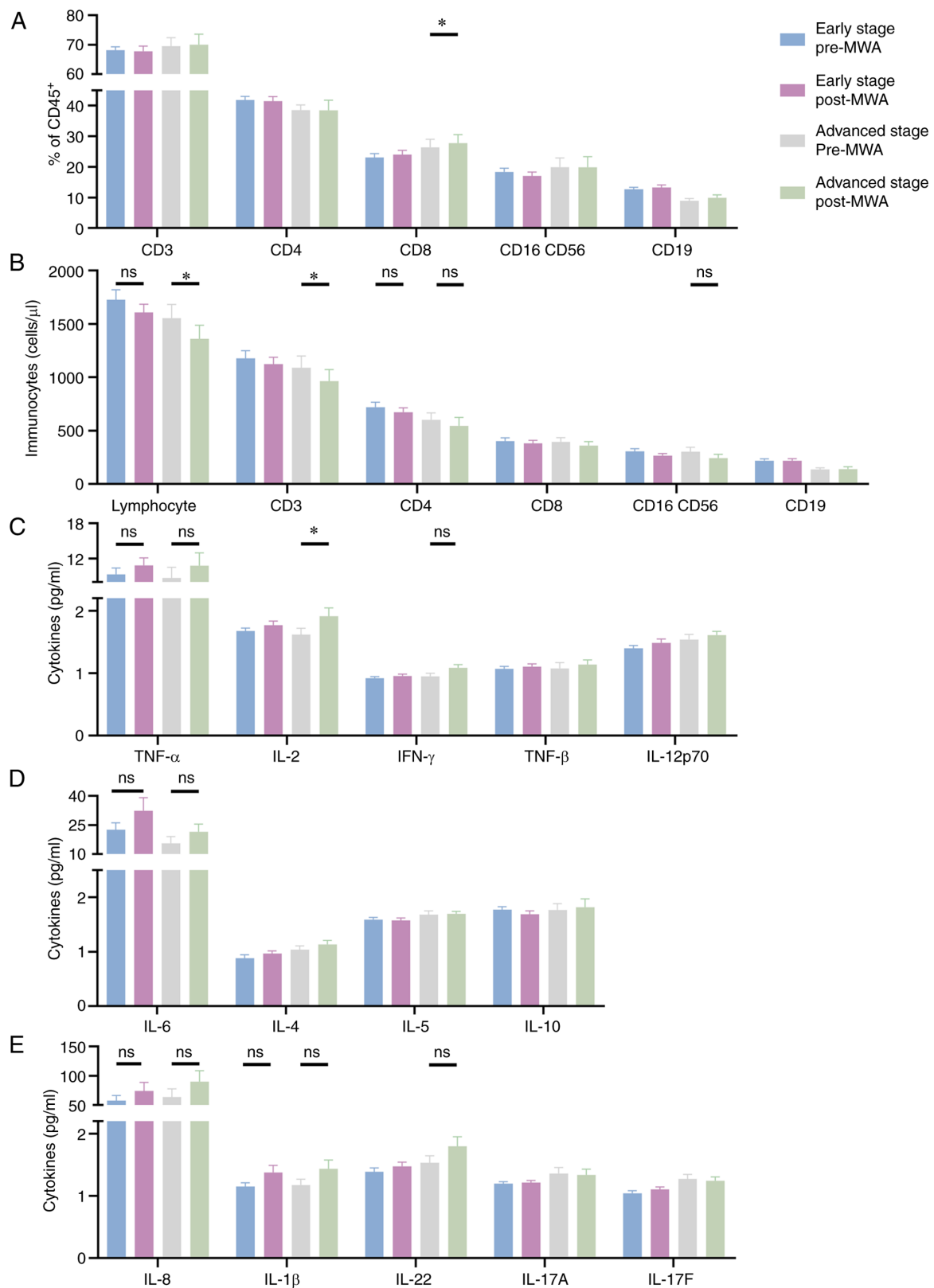

Figure 6. Phenotypical characterization of peripheral lymphocytes and cytokine levels before and after ablation in patients with early or advanced stage disease. Changes in (A) proportion and (B) levels of immunocytes after ablation in patients with early or advanced stage disease. Changes in (C) TNF- α , IL-2, IFN- γ , TNF- β and IL-12p70, (D) IL-6, IL-4, IL-5 and IL-10, and (E) IL-8, IL-1 β , IL-22, IL-17A and IL-17F peripheral cytokine levels following ablation in patients with early or advanced stages of disease. *P<0.05. MWA, microwave ablation.

T cell activation by MWA (39), which is beneficial in advanced tumor therapy (62). Cancer immune evasion is a major stumbling block to effective anticancer therapeutic

strategies as tumors progress, and T cell activation contributes to antitumor effects in these patients (63). IL-1 β and IL-6 levels were increased in both groups; however, these

results were not significant. The levels of IL-22 were increased following ablation in patients with advanced stage compared with patients with early stage disease; however, these results were not significant. Thus, MWA may primarily impact IL-22 levels in patients with advanced stage disease and may impact the TME (64). IL-10 levels remained stable after ablation in both groups of patients; however, Leuchte *et al* (22) demonstrated that IL-10 is notably modulated after ablation. The role of IL-10 in tumors is bidirectional, demonstrating protumor effects as a Th2-type cytokine (65). Qiao *et al* (66) reported that IL-10 notably exhibits antitumor effects by preventing dendritic cell-mediated apoptosis of CD8⁺ T cells; however, further clarification of the antitumor role of IL-10 is required. By contrast, levels of cytokines such as IL-4, IL-5, IL-8, IL-12p70, IL-17A, IL-17F, TNF- α , TNF- β and IFN- γ were not significantly different between groups after ablation and these results are consistent with those of a previous study (41). In summary, the immune response did not differ between patients with early or advanced stage disease and MWA may induce more T cell activation in patients with advanced stage disease, which may be beneficial in treatment of advanced stage disease.

Hyperthermia generated by thermal ablation releases TAAs, which are absorbed by antigen-presenting cells for presentation to T cells to stimulate specific antitumor immune responses (67). Faraoni *et al* (68) reported that RFA notably increases the number of dendritic cells in pancreatic ductal adenocarcinoma and induces CD4⁺ and CD8⁺ T cell-mediated abscopal effects. Kanegasaki and Tsuchiya (69) reported that RFA modulates an antitumor immune response in a CC-chemokine receptor 1-dependent manner. However, the immune response induced by thermal ablation alone remains low. Immune checkpoint inhibitors (ICIs) may enhance ablation (70) and combination of thermal ablation and ICIs may amplify the antitumor immune response. Yu *et al* (71) reported that MWA combined with immunotherapy markedly improves the long-term prognosis in patients with NSCLC. Huang *et al* (72) reported that MWA combined with cisplatin notably prolongs local progression-free survival in patients with large NSCLC. In addition, Feng and Lu (73) reported that systemic administration combined with MWA under CT and fiberoptic bronchoscopy is markedly more effective than systemic administration alone in treatment of lung cancer. Notably, incomplete thermal ablation may promote tumor progression and impede immunotherapy (74). The present study provides a novel theoretical basis for the study of abscopal effects and combination of MWA with immunotherapy in lung cancer; however, further investigations are required to improve the feasibility of combination therapy for long-term local efficacy and the systemic immune response.

Several limitations exist in the present study. The study used peripheral blood collected before and 24 h after MWA and changes in immunity in the peripheral blood may only indicate the short-term effects of MWA on the human immune response. Investigations at additional time points, for example at days 1 and 7 and months 1 and 3 following MWA, are required to study the effects of MWA on immunity. Moreover, the sample size was small and further

investigations using larger sample sizes are required. Thus, a potential association between the immune response and ablation of healthy lung tissue cannot be excluded.

In conclusion, MWA induced significant systemic immune responses in patients with lung cancer, particularly Th1-type immune responses. However, MWA may be more likely to induce an immune response in patients with advanced stage disease than those with early stage disease. A combination strategy using additional therapeutic approaches that promotes MWA-induced immune responses may exhibit potential in treatment of lung cancer.

Acknowledgements

Not applicable.

Funding

The present study was supported by The Clinical Research Special Project of Shanghai Municipal Health Commission (grant no. 20214Y0495), One Hundred Talents Project of Putuo Hospital, Shanghai University of Traditional Chinese Medicine (grant no. 2022-RCCY-01), Shanghai Science and Technology Committee (grant no. 20ZR1450400) and the Plan of Clinical Specialty Construction in Shanghai Putuo District Health System (grant no. 2020tszk02).

Availability of data and materials

The datasets used and/or analyzed during the current study are available from the corresponding author on reasonable request.

Authors' contributions

FM and YL performed the literature review, analyzed the data and wrote the manuscript. XM and XL designed the study and revised the manuscript. ZN designed the study. SW, MZ, XW and ZZ collected blood samples. FM, YL and XM confirm the authenticity of all raw data. All authors have read and approved the final manuscript.

Ethics approval and consent to participate

The present study was performed according to the guidelines of the Declaration of Helsinki and approved by the Ethics Committee of Putuo Hospital, Shanghai University of Traditional Chinese Medicine [Shanghai, China; approval. no. PTEC-A-2022-2(S)-1]. Informed written consent was obtained from all subjects involved in the study.

Patient consent for publication

Not applicable.

Competing interests

The authors declare that they have no competing interests.

References

- Wu F, Wang L and Zhou C: Lung cancer in China: Current and prospect. *Curr Opin Oncol* 33: 40-46, 2021.
- Gao S, Li N, Wang S, Zhang F, Wei W, Li N, Bi N, Wang Z and He J: Lung cancer in People's Republic of China. *J Thorac Oncol* 15: 1567-1576, 2020.
- Brody H: Lung cancer. *Nature* 587: S7, 2020.
- Aokage K, Yoshida J, Hishida T, Tsuboi M, Saji H, Okada M, Suzuki K, Watanabe S and Asamura H: Limited resection for early-stage non-small cell lung cancer as function-preserving radical surgery: A review. *Jpn J Clin Oncol* 47: 7-11, 2017.
- Ni Y, Xu H and Ye X: Image-guided percutaneous microwave ablation of early-stage non-small cell lung cancer. *Asia Pac J Clin Oncol* 16: 320-325, 2020.
- Ryan MJ, Willatt J, Majdalany BS, Kielar AZ, Chong S, Ruma JA and Pandya A: Ablation techniques for primary and metastatic liver tumors. *World J Hepatol* 8: 191-199, 2016.
- Vogl TJ, Nour-Eldin NA, Albrecht MH, Kaltenbach B, Hohenforst-Schmidt W, Lin H, Panahi B, Eichler K, Gruber-Rouh T and Roman A: Thermal ablation of lung tumors: Focus on microwave ablation. *Rofo* 189: 828-843, 2017.
- Chan MV, Huo YR, Cao C and Ridley L: Survival outcomes for surgical resection versus CT-guided percutaneous ablation for stage I non-small cell lung cancer (NSCLC): A systematic review and meta-analysis. *Eur Radiol* 31: 5421-5433, 2021.
- Liu Y, Dong Y, Kong L, Shi F, Zhu H and Yu J: Abscopal effect of radiotherapy combined with immune checkpoint inhibitors. *J Hematol Oncol* 11: 104, 2018.
- Chu KF and Dupuy DE: Thermal ablation of tumours: Biological mechanisms and advances in therapy. *Nat Rev Cancer* 14: 199-208, 2014.
- van den Bijgaart RJE, Eikelenboom DC, Hoogenboom M, Fütterer JJ, den Brok MH and Adema GJ: Thermal and mechanical high-intensity focused ultrasound: Perspectives on tumor ablation, immune effects and combination strategies. *Cancer Immunol Immunother* 66: 247-258, 2017.
- Vilinsonski O, Andrantschke N, Huellner M, Curioni-Fontecedro A and Kroeze SGC: True abscopal effect in a patient with metastatic non-small cell lung cancer. *Radiat Oncol* 16: 194, 2021.
- Pierini S, Mishra A, Perales-Linares R, Uribe-Herranz M, Beghi S, Giglio A, Pustynnikov S, Costabile F, Rafail S, Amici A, *et al*: Combination of vasculature targeting, hypofractionated radiotherapy, and immune checkpoint inhibitor elicits potent antitumor immune response and blocks tumor progression. *J Immunother Cancer* 9: e001636, 2021.
- Shao C, Yang M, Pan Y, Xie D, Chen B, Ren S and Zhou C: Case report: Abscopal effect of microwave ablation in a patient with advanced squamous NSCLC and resistance to immunotherapy. *Front Immunol* 12: 696749, 2021.
- Xu H, Sun W, Kong Y, Huang Y, Wei Z, Zhang L, Liang J and Ye X: Immune abscopal effect of microwave ablation for lung metastases of endometrial carcinoma. *J Cancer Res Ther* 16: 1718-1721, 2020.
- Yu L, Xie H, Wang L, Cheng M, Liu J, Xu J, Wei Z, Ye X, Xie Q and Liang J: Microwave ablation induces abscopal effect via enhanced systemic antitumor immunity in colorectal cancer. *Front Oncol* 13: 1174713, 2023.
- Song X, Li N, Liu Y, Wang Z, Wang T, Tan S, Li C, Qiu C, Gao L, Asano K, *et al*: CD169-positive macrophages enhance abscopal effect of radiofrequency ablation therapy in liver cancer. *Transl Oncol* 15: 101306, 2022.
- Khan SY, Melkus MW, Rasha F, Castro M, Chu V, Brandi L, Khan H, Gill HS, Pruitt K and Layeequr Rahman R: Tumor-infiltrating lymphocytes (TILs) as a biomarker of abscopal effect of cryoablation in breast cancer: A pilot study. *Ann Surg Oncol* 29: 2914-2925, 2022.
- He C, Huang X, Zhang Y, Lin X and Li S: T-cell activation and immune memory enhancement induced by irreversible electroporation in pancreatic cancer. *Clin Transl Med* 10: e39, 2020.
- Zhao Y, Zhang T, Wang Y, Lu D, Du J, Feng X, Zhou H, Liu N, Zhu H, Qin S, *et al*: ICAM-1 orchestrates the abscopal effect of tumor radiotherapy. *Proc Natl Acad Sci USA* 118: e2010333118, 2021.
- Zhang YS, Zhang YH, Li XJ, Hu TC, Chen WZ, Pan X, Chai HY and Ye YC: Bystander effect and abscopal effect in recurrent thymic carcinoma treated with carbon-ion radiation therapy: A case report. *World J Clin Cases* 9: 6538-6543, 2021.
- Leuchte K, Staib E, Thelen M, Gödel P, Lechner A, Zentis P, Garcia-Marquez M, Waldschmidt D, Datta RR, Wahba R, *et al*: Microwave ablation enhances tumor-specific immune response in patients with hepatocellular carcinoma. *Cancer Immunol Immunother* 70: 893-907, 2021.
- Zhou W, Yu M, Mao X, Pan H, Tang X, Wang J, Che N, Xie H, Ling L, Zhao Y, *et al*: Landscape of the peripheral immune response induced by local microwave ablation in patients with breast cancer. *Adv Sci (Weinh)* 9: e2200033, 2022.
- Zhang L, Zhang M, Wang J, Li Y, Wang T, Xia J, Feng B and Shen J: Immunogenic change after percutaneous microwave ablation in pulmonary malignancies: Variation in immune cell subsets and cytokines in peripheral blood. *Front Immunol* 13: 1069192, 2022.
- Xu H, Tan X, Kong Y, Huang Y, Wei Z and Ye X: Microwave ablation of non-small cell lung cancer tumors changes plasma levels of cytokines IL-2 and IFN- γ . *J Cancer Res Ther* 18: 532-544, 2022.
- Puri S, Shafique M and Gray JE: Immune checkpoint inhibitors in early-stage and locally advanced non-small cell lung cancer. *Curr Treat Options Oncol* 19: 39, 2018.
- Ye X, Fan W, Wang H, Wang J, Wang Z, Gu S, Feng W, Zhuang Y, Liu B, Li X, *et al*: Expert consensus workshop report: Guidelines for thermal ablation of primary and metastatic lung tumors (2018 edition). *J Cancer Res Ther* 14: 730-744, 2018.
- Palussière J, Cazayus M, Cousin S, Cabart M, Chomy F, Catena V and Buy X: Is there a role for percutaneous ablation for early stage lung cancer? What is the evidence? *Curr Oncol Rep* 23: 81, 2021.
- Wang L, Xu J, Yu J and Liang P: Review of clinical tumor ablation advance in Asia. *Int J Hyperthermia* 38: 1639-1649, 2021.
- Flynn MJ, Sayed AA, Sharma R, Siddique A and Pinato DJ: Challenges and opportunities in the clinical development of immune checkpoint inhibitors for hepatocellular carcinoma. *Hepatology* 69: 2258-2270, 2019.
- Rangamuwa K, Leong T, Weeden C, Asselin-Labat ML, Bozinovski S, Christie M, John T, Antippa P, Irving L and Steinfert D: Thermal ablation in non-small cell lung cancer: A review of treatment modalities and the evidence for combination with immune checkpoint inhibitors. *Transl Lung Cancer Res* 10: 2842-2857, 2021.
- den Brok MH, Suttmuller RP, van der Voort R, Bennink EJ, Figdor CG, Ruers TJ and Adema GJ: In situ tumor ablation creates an antigen source for the generation of antitumor immunity. *Cancer Res* 64: 4024-4029, 2004.
- Wang K, Wang C, Jiang H, Zhang Y, Lin W, Mo J and Jin C: Combination of ablation and immunotherapy for hepatocellular carcinoma: Where we are and where to go. *Front Immunol* 12: 792781, 2021.
- Keisari Y: Tumor abolition and antitumor immunostimulation by physico-chemical tumor ablation. *Front Biosci (Landmark Ed)* 22: 310-347, 2017.
- Wei Z, Zhan X, Fan L, Ye X, Yang X, Huang G, Li W, Wang J, Han X, Meng M, *et al*: Programmed death-ligand 1 expression and CD8⁺ tumor-infiltrating lymphocytes in advanced non-small cell lung cancer treated with microwave ablation and chemotherapy. *Int J Hyperthermia* 35: 591-598, 2018.
- Wu T, Sui GQ, Teng DK, Luo Q, Wang H and Lin YQ: Study on changes in immune function after microwave ablation of papillary thyroid microcarcinoma. *Cancer Manag Res* 14: 2861-2868, 2022.
- Li L, Wang W, Pan H, Ma G, Shi X, Xie H, Liu X, Ding Q, Zhou W and Wang S: Microwave ablation combined with OK-432 induces Th1-type response and specific antitumor immunity in a murine model of breast cancer. *J Transl Med* 15: 23, 2017.
- Zhang H, Hou X, Cai H and Zhuang X: Effects of microwave ablation on T-cell subsets and cytokines of patients with hepatocellular carcinoma. *Minim Invasive Ther Allied Technol* 26: 207-211, 2017.
- Volkó J, Kenesei Á, Zhang M, Várnai P, Mocsár G, Petrus MN, Jambrovics K, Balajthy Z, Müller G, Bodnár A, *et al*: IL-2 receptors preassemble and signal in the ER/Golgi causing resistance to antiproliferative anti-IL-2R α therapies. *Proc Natl Acad Sci USA* 116: 21120-21130, 2019.
- Nguyen KG, Vrabel MR, Mantooth SM, Hopkins JJ, Wagner ES, Gabaldon TA and Zaharoff DA: Localized interleukin-12 for cancer immunotherapy. *Front Immunol* 11: 575597, 2020.
- Zhao J, Li Q, Mukhtiali M, Ren B, Hu Y, Li D, Li Z, Li D, Xie Y, Tao M and Liang R: Effect of microwave ablation treatment of hepatic malignancies on serum cytokine levels. *BMC Cancer* 20: 812, 2020.

42. Zhou W, Yu M, Pan H, Qiu W, Wang H, Qian M, Che N, Zhang K, Mao X, Li L, *et al*: Microwave ablation induces Th1-type immune response with activation of ICOS pathway in early-stage breast cancer. *J Immunother Cancer* 9: e002343, 2021.
43. Bent EH, Millán-Barea LR, Zhuang I, Goulet DR, Fröse J and Hemann MT: Microenvironmental IL-6 inhibits anti-cancer immune responses generated by cytotoxic chemotherapy. *Nat Commun* 12: 6218, 2021.
44. Wu Y, Min J, Ge C, Shu J, Tian D, Yuan Y and Zhou D: Interleukin 22 in liver injury, inflammation and cancer. *Int J Biol Sci* 16: 2405-2413, 2020.
45. Sun R, Gao DS, Shoush J and Lu B: The IL-1 family in tumorigenesis and antitumor immunity. *Semin Cancer Biol* 86: 280-295, 2022.
46. Bent R, Moll L, Grabbe S and Bros M: Interleukin-1 beta-A friend or foe in malignancies? *Int J Mol Sci* 19: 2155, 2018.
47. Fisher DT, Appenheimer MM and Evans SS: The two faces of IL-6 in the tumor microenvironment. *Semin Immunol* 26: 38-47, 2014.
48. Hossein-Khannazer N, Zian Z, Bakkach J, Kamali AN, Hosseinzadeh R, Anka AU, Yazdani R and Azizi G: Features and roles of T helper 22 cells in immunological diseases and malignancies. *Scand J Immunol* 93: e13030, 2021.
49. Perez LG, Kempinski J, McGee HM, Pelzcar P, Agalioti T, Giannou A, Konzalla L, Brockmann L, Wahib R, Xu H, *et al*: TGF- β signaling in Th17 cells promotes IL-22 production and colitis-associated colon cancer. *Nat Commun* 11: 2608, 2020.
50. Rodriguez AE, Ducker GS, Billingham LK, Martinez CA, Mainolfi N, Suri V, Friedman A, Manfredi MG, Weinberg SE, Rabinowitz JD and Chandel NS: Serine metabolism supports macrophage IL-1 β production. *Cell Metab* 29: 1003-1011.e4, 2019.
51. Hirani D, Alvira CM, Danopoulos S, Milla C, Donato M, Tian L, Mohr J, Dinger K, Vohlen C, Selle J, *et al*: Macrophage-derived IL-6 trans-signalling as a novel target in the pathogenesis of bronchopulmonary dysplasia. *Eur Respir J* 59: 2002248, 2022.
52. Hou Y, Zhu L, Tian H, Sun HX, Wang R, Zhang L and Zhao Y: IL-23-induced macrophage polarization and its pathological roles in mice with imiquimod-induced psoriasis. *Protein Cell* 9: 1027-1038, 2018.
53. Nishiga Y, Drinas AP, Baron M, Bhattacharya D, Barkal AA, Ahrari Y, Mancusi R, Ross JB, Takahashi N, Thomas A, *et al*: Radiotherapy in combination with CD47 blockade elicits a macrophage-mediated abscopal effect. *Nat Cancer* 3: 1351-1366, 2022.
54. Teixeira A, Garasa S, Ochoa MDC, Cirella A, Olivera I, Glez-Vaz J, Andueza MP, Migueliz I, Alvarez M, Rodriguez-Ruiz ME, *et al*: Differential Interleukin-8 thresholds for chemotaxis and netosis in human neutrophils. *Eur J Immunol* 51: 2274-2280, 2021.
55. Yasuda K, Takeuchi Y and Hirota K: The pathogenicity of Th17 cells in autoimmune diseases. *Semin Immunopathol* 41: 283-297, 2019.
56. Liu T, Li S, Ying S, Tang S, Ding Y, Li Y, Qiao J and Fang H: The IL-23/IL-17 pathway in inflammatory skin diseases: From bench to bedside. *Front Immunol* 11: 594735, 2020.
57. Zhou Y, Xu X, Ding J, Jing X, Wang F, Wang Y and Wang P: Dynamic changes of T-cell subsets and their relation with tumor recurrence after microwave ablation in patients with hepatocellular carcinoma. *J Cancer Res Ther* 14: 40-45, 2018.
58. Takaoka Y, Abe Y, Haraguchi R and Kito K: Lymphotoxin (TNF-beta). *Nihon Rinsho* 68 (Suppl 7): S93-S95, 2010 (In Japanese).
59. Chen Z, Huang Y, Hu Z, Zhao M, Li M, Bi G, Zheng Y, Liang J, Lu T, Jiang W, *et al*: Landscape and dynamics of single tumor and immune cells in early and advanced-stage lung adenocarcinoma. *Clin Transl Med* 11: e350, 2021.
60. Gabrielson A, Wu Y, Wang H, Jiang J, Kallakury B, Gatalica Z, Reddy S, Kleiner D, Fishbein T, Johnson L, *et al*: Intratumoral CD3 and CD8 T-cell densities associated with relapse-free survival in HCC. *Cancer Immunol Res* 4: 419-430, 2016.
61. Huff WX, Kwon JH, Henriquez M, Fetcko K and Dey M: The evolving role of CD8⁺CD28⁻ immunosenescent T cells in cancer immunology. *Int J Mol Sci* 20: 2810, 2019.
62. Ren Z, Zhang A, Sun Z, Liang Y, Ye J, Qiao J, Li B and Fu YX: Selective delivery of low-affinity IL-2 to PD-1⁺ T cells rejuvenates antitumor immunity with reduced toxicity. *J Clin Invest* 132: e153604, 2022.
63. Tison A, Garaud S, Chiche L, Cornec D and Kostine M: Immune-checkpoint inhibitor use in patients with cancer and pre-existing autoimmune diseases. *Nat Rev Rheumatol* 18: 641-656, 2022.
64. Jiang R and Sun B: IL-22 signaling in the tumor microenvironment. *Adv Exp Med Biol* 1290: 81-88, 2021.
65. Rallis KS, Corrigan AE, Dadah H, Stanislovas J, Zamani P, Makker S, Szabados B and Sideris M: IL-10 in cancer: An essential homeostatic regulator between homeostatic immunity and inflammation-a comprehensive review. *Future Oncol* 18: 3349-3365, 2022.
66. Qiao J, Liu Z, Dong C, Luan Y, Zhang A, Moore C, Fu K, Peng J, Wang Y, Ren Z, *et al*: Targeting tumors with IL-10 prevents dendritic cell-mediated CD8⁺ T cell apoptosis. *Cancer Cell* 35: 901-915.e4, 2019.
67. Dromi SA, Walsh MP, Herby S, Traugher B, Xie J, Sharma KV, Sekhar KP, Luk A, Liewehr DJ, Dreher MR, *et al*: Radiofrequency ablation induces antigen-presenting cell infiltration and amplification of weak tumor-induced immunity. *Radiology* 251: 58-66, 2009.
68. Faraoni EY, O'Brien BJ, Strickland LN, Osborn BK, Mota V, Chaney J, Atkins CL, Cen P, Rowe J, Cardenas J, *et al*: Radiofrequency ablation remodels the tumor microenvironment and promotes neutrophil-mediated abscopal immunomodulation in pancreatic cancer. *Cancer Immunol Res* 11: 4-12, 2023.
69. Kanegasaki S and Tsuchiya T: Alarmins released during local antitumor treatments play an essential role in enhancing tumor growth inhibition at treated and non-treated sites via a derivative of CCL3. *Oncoimmunology* 3: e958956, 2014.
70. Yin J, Dong J, Gao W and Wang Y: A case report of remarkable response to association of radiofrequency ablation with subsequent Atezolizumab in stage IV nonsmall cell lung cancer. *Medicine (Baltimore)* 97: e13112, 2018.
71. Yu W, Sun J, Wang T and Du Y: The effect of microwave ablation combined with anti-PD-1 monoclonal antibody on T cell subsets and long-term prognosis in patients suffering from non-small-cell lung cancer. *Comput Math Methods Med* 2022: 7095423, 2022.
72. Huang G, Li W, Meng M, Ni Y, Han X, Wang J, Zou Z, Zhang T, Dai J, Wei Z, *et al*: Synchronous microwave ablation combined with cisplatin intratumoral chemotherapy for large non-small cell lung cancer. *Front Oncol* 12: 955545, 2022.
73. Feng K and Lu Y: Clinical analysis of systemic chemotherapy combined with microwave ablation in the treatment of lung cancer. *Asian J Surg* 45: 1107-1112, 2022.
74. Shi L, Wang J, Ding N, Zhang Y, Zhu Y, Dong S, Wang X, Peng C, Zhou C, Zhou L, *et al*: Inflammation induced by incomplete radiofrequency ablation accelerates tumor progression and hinders PD-1 immunotherapy. *Nat Commun* 10: 5421, 2019.
75. Kutob L, Schneider F: Lung cancer staging. *Surg Pathol Clin* 13: 57-71, 2020.



Copyright © 2024 Ma et al. This work is licensed under a Creative Commons Attribution-NonCommercial-NoDerivatives 4.0 International (CC BY-NC-ND 4.0) License.