

Efficacy of venetoclax and rituximab in the treatment of concurrent acute myeloid leukemia and untreated chronic lymphocytic leukemia: A case report and literature review

YAFANG CHEN^{1*}, LINYU YUAN^{1*}, XINXIAO LU¹, XUE WANG¹,
QIUQIU ZHANG¹, XIAOFANG WANG²⁻⁵ and XINGLI ZHAO¹

¹Department of Hematology, Oncology Center, Tianjin Union Medical Center of Nankai University, Tianjin 300121;

²Department of Hematology, Tianjin Medical University Cancer Institute and Hospital; ³Tianjin Medical University Cancer Institute and Hospital, National Clinical Research Center for Cancer; ⁴Tianjin's Clinical Research Center for Cancer;

⁵Key Laboratory of Cancer Prevention and Therapy, Tianjin Medical University, Ministry of Education, Tianjin 300060, P.R. China

Received September 18, 2023; Accepted February 9, 2024

DOI: 10.3892/ol.2024.14526

Abstract. To date, few cases of concurrent acute myeloid leukemia (AML) and untreated chronic lymphocytic leukemia (CLL) have been reported. Due to the complexity of the pathogenesis and the absence of a uniform treatment regimen, the associated prognosis remains poor. The present study reports the case of a 58-year-old male with asymptomatic leukocytosis, who was previously healthy with no malignancies. Flow cytometry analysis revealed protocytopia, monocytosis and monoclonal B lymphocytosis in a bone marrow specimen. Results of a gene rearrangement assay demonstrated positive immunoglobulin heavy-chain variable region gene status in monoclonal B lymphocytes. Thus, the patient was diagnosed with AML with maturation (AML-M2) that co-existed with untreated CLL. The normative daunorubicin (40 mg/m² on days 1-3) and cytarabine (80 mg/m² on days 1-7) regimen combined with venetoclax (400 mg on days 1-7) and rituximab (375 mg/m² on day 0) was used as induction chemotherapy. The patient achieved morphological complete remission in both AML and CLL following the first course of chemotherapy. In

addition, the present study retrospectively analyzed the data of 22 patients with concurrent AML and untreated CLL, and the results demonstrated that the median age at the time of AML diagnosis was 69 years (range, 52-86 years). Moreover, the male:female ratio was 6.33:1 and AML-M2 was the most frequent subtype at diagnosis. The presence of a complex karyotype was associated with the poorest prognosis, and patients who received venetoclax often exhibited an improved prognosis. In conclusion, the combination of venetoclax and rituximab improves the prognosis of patients with concurrent AML and untreated CLL.

Introduction

Chronic lymphocytic leukemia (CLL) is an indolent hematological malignancy characterized by the clonal proliferation of mature B lymphocytes (1). CLL is more prevalent in elderly patients, with a median patient age of 72 years at diagnosis (2). Results of a previous study demonstrated that CLL was associated with the development of secondary tumors, such as lung and skin cancer (3). In addition, CLL was associated with the development of hematological malignancies, such as myelodysplastic syndrome and acute myeloid leukemia (AML) (4). Notably, the number of patients diagnosed with concomitant AML and untreated CLL has increased in the last two decades due to advances in flow cytometry (FCM) analysis, as FCM can reduce the rate of misdiagnosis of this disease through immunophenotyping techniques. The prognosis of patients with concomitant AML and untreated CLL remains poor, due to limited treatment options. For example, as they are often older and more susceptible to infection, the majority of patients are not eligible for intensive chemotherapy and hematopoietic stem cell transplantation (5).

Bcl-2, an inhibitor of apoptosis, effectively suppresses apoptosis in diverse cellular systems (6). Results of numerous studies reported that members of the Bcl-2 family were abnormally expressed in various tumors, such as leukemia, lymphoma and breast cancer, and were associated with

Correspondence to: Professor Xingli Zhao, Department of Hematology, Oncology Center, Tianjin Union Medical Center of Nankai University, 190 Jieyuan Road, Hongqiao, Tianjin 300121, P.R. China

E-mail: insectzhao@163.com

Professor Xiaofang Wang, Department of Hematology, Tianjin Medical University Cancer Institute and Hospital, 1 West Huan-Hu Road, Ti Yuan Bei, Hexi, Tianjin 300060, P.R. China

E-mail: xiaofangwang2005@163.com

*Contributed equally

Key words: chronic lymphocytic leukemia, acute myeloid leukemia, venetoclax, rituximab, complete remission

pathogenesis and chemotherapeutic resistance (7,8). Venetoclax, which selectively binds to Bcl-2 to inhibit expression, thus inducing healthy apoptotic responses and protecting against cancer cell development, was the first Bcl-2 inhibitor to be discovered (5). Venetoclax was approved by the United States Food and Drug Administration for the treatment of CLL in 2016, and was approved for the treatment of AML that is ineligible for intensive chemotherapy in 2018. Venetoclax is considered an advance in traditional medicine methods for malignant hematology.

The pathogenesis, characteristics, treatment and prognosis of concomitant AML and untreated CLL remain poorly understood, due to a low incidence rate compared with CLL (4.9 per 100,000 individuals per year) and AML (4.34 per 100,000 individuals per year) (1,9). The present study reports the case of a 58-year-old male diagnosed with concurrent AML and untreated CLL. In addition, the data of 21 patients diagnosed with AML and untreated CLL reported between January 2000 and December 2023 were retrospectively analyzed, and the clinical characteristics of these patients were summarized.

Case report

A 58-year-old man was referred to Tianjin Union Medical Center of Nankai University (Tianjin, China) with asymptomatic leukocytosis, found via a routine blood test, in October 2022. The routine blood examination revealed a white blood cell (WBC) count of $11.71 \times 10^9/l$ (normal range, $3.5-9.5 \times 10^9$), with 48.51% lymphocytes (normal range, 20-50%), 6.32% monocytes (normal range, 3-10%) and 44.97% neutrophils (normal range, 40-75%). In addition, the routine blood examination revealed levels of hemoglobin at 104 g/l (normal range, 115-150 g/l) and a platelet count of $98 \times 10^9/l$ (normal range, $125-350 \times 10^9$). At 1 month prior to referral, the patient was diagnosed with acute cerebral infarction due to blurred vision in both eyes. The patient was previously healthy with no malignancies and no history of associated treatments. The patient did not present with a fever, night sweats or weight loss, and had no history of exposure to toxins or radiation. A physical examination revealed neither lymphadenopathy nor hepatosplenomegaly. The patient refused a bone marrow aspiration for personal reasons. A peripheral blood smear revealed small lymphocytes, and no blasts or abnormal monocytes. Results of the FCM analysis using a Navios 10 color flow cytometer with Kaluza analysis software (Beckman Coulter, Inc.) revealed a small B-cell population (41.43% of total cellularity), with positive CD5, CD19, CD20 and CD23 expression, negative CD10 expression and λ -light chain restriction in the peripheral blood. Thus, a diagnosis of CLL (Binet C and Rai IV) was made (1). As the patient was recovering from acute cerebral infarction, rituximab (375 mg/m^2 on day 0) plus cyclophosphamide (200 mg on day 1) and prednisone (60 mg/m^2 on days 1-3) chemotherapy was administered. In November 2022, the WBC count of the patient increased to $65.66 \times 10^9/l$, with 13.27% lymphocytes, 73.00% monocytes and 13.23% neutrophils. Results of the peripheral blood smear revealed protocytosis, monocytosis and small lymphocytes (Fig. 1). The patient subsequently consented to a bone marrow aspiration. FCM analysis revealed a primitive myeloid cell population (expressing CD117, CD34, CD33, CD13, human

leukocyte antigen-DR and CD7) accounting for 46.60% of total cellularity, an abnormal monocyte population (expressing CD4, CD11b, CD14, CD33, CD36 and CD64) accounting for 7.24% of total cellularity and a monoclonal B lymphocyte population (expressing CD5, CD19, CD22, CD23, CD200 and λ -light chain) accounting for 13.12% of total cellularity (Fig. 2). Cytogenetic analysis revealed a normal karyotype, and the hot spot fusion gene of leukemia was negative. Results of the gene rearrangement assay demonstrated positive immunoglobulin heavy-chain variable region gene expression in monoclonal B lymphocytes (IGH Somatic Hypermutation Detection Kit; Invivoscribe, Inc.). Based on these findings, disease progression was observed in the patient, and a diagnosis of AML-M2 with co-existing untreated CLL was determined. The corresponding treatment regimen consisted of 40 mg/m^2 daunorubicin on days 1 to 3 and 80 mg/m^2 cytarabine on days 1 to 7 (DA regimen), combined with a standard dose of 375 mg/m^2 rituximab on day 0 and 400 mg venetoclax on days 1 to 7 (VR regimen) every 28 days. This regimen was used as induction chemotherapy at 1 month after initial admission to the hospital. The patient achieved a morphological complete remission (CR) in both AML and CLL after the first course of chemotherapy. Notably, the patient refused further chemotherapy and died due to hemoptysis 1 month after the AML diagnosis.

Discussion

On admission to the hospital, the patient presented with leukocytosis as the first symptom. As the patient refused a bone marrow aspiration at the first presentation, and results of the peripheral blood smear and FCM analysis revealed no blasts, it was not possible to accurately determine the pre-treatment disease status. However, a previous study revealed that secondary tumors associated with treated CLL often occurred 1-3 years after chemotherapy, and the development of AML associated with therapy often occurred after 5-7 years, with an incidence of ~1% (10). In the present case, the duration between the appearance of blasts and initial treatment was 1 month; thus, the development of secondary AML was considered unlikely. However, the distribution of myeloblasts in the bone marrow and peripheral blood were typical of AML (11); thus, the patient was diagnosed with concurrent untreated CLL and AML-M2.

The PubMed database (<https://pubmed.ncbi.nlm.nih.gov/>) was screened for associated literature between January 2000 and December 2023, and the terms 'acute myeloid leukemia' and 'chronic lymphocytic leukemia' were used during the retrieval process. Patients with a history of CLL treatment were excluded. The data of 21 patients with concurrent untreated CLL and AML were extracted on July 2023. AML and CLL were defined based on the latest World Health Organization classification (12,13), and patients who had any history of exposure to chemotherapy or radiation were excluded. The clinical information of all patients is displayed in Table I (14-33). Results from the studies demonstrated a higher incidence of concurrent untreated CLL and AML in older individuals, with a median patient age at diagnosis of AML of 69 years (range, 52-86 years). Moreover, the male:female ratio was 6.33/1 and AML-M2 was the most

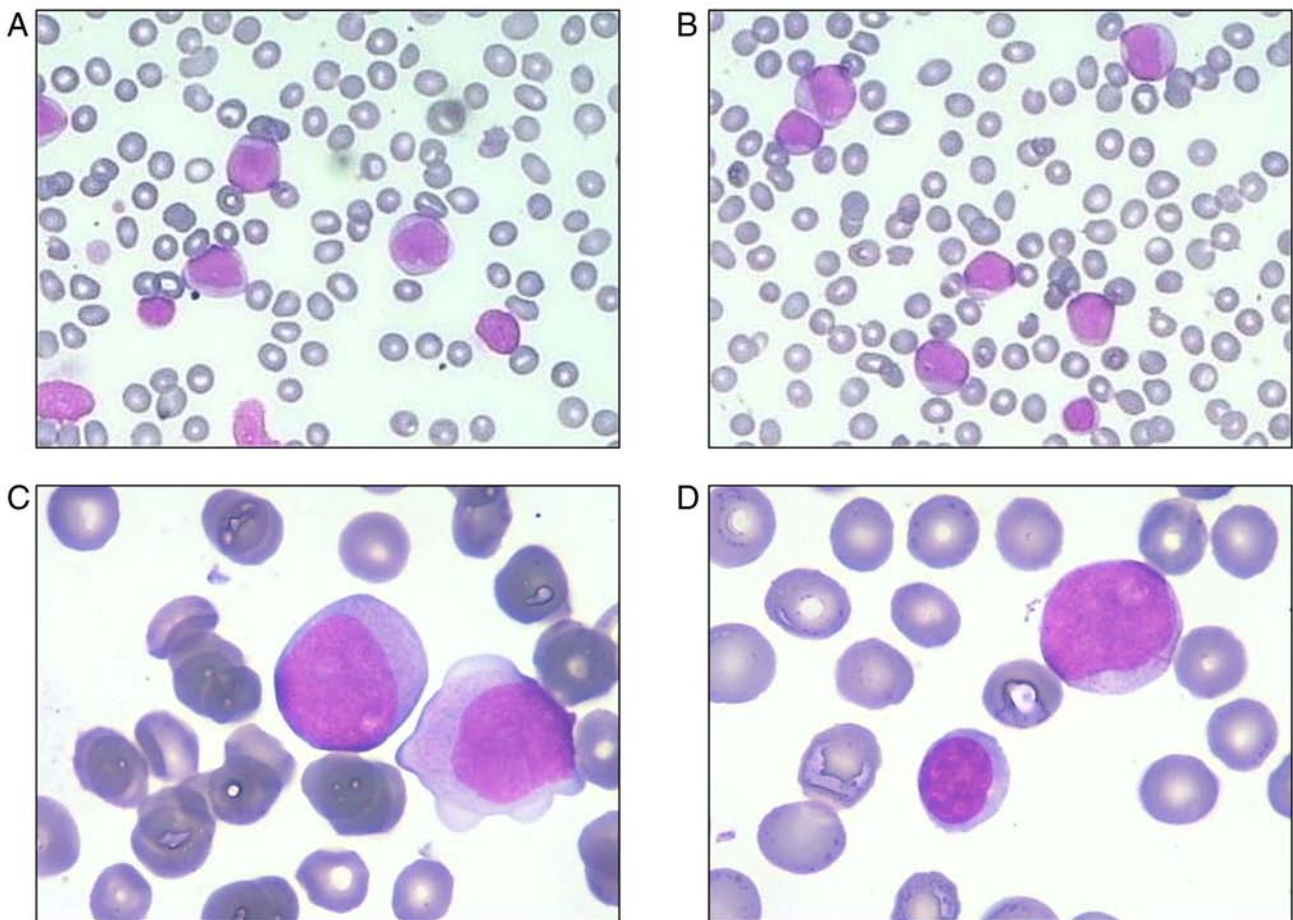

Figure 1. (A-D) Photomicrographs of peripheral blood smears. (A and B) Coexistence of blasts, promonocytes and small lymphocytes (Giemsa stain; x400 magnification). (C and D) Coexistence of blasts, promonocytes and small lymphocytes (Giemsa stain; x1,000 magnification).

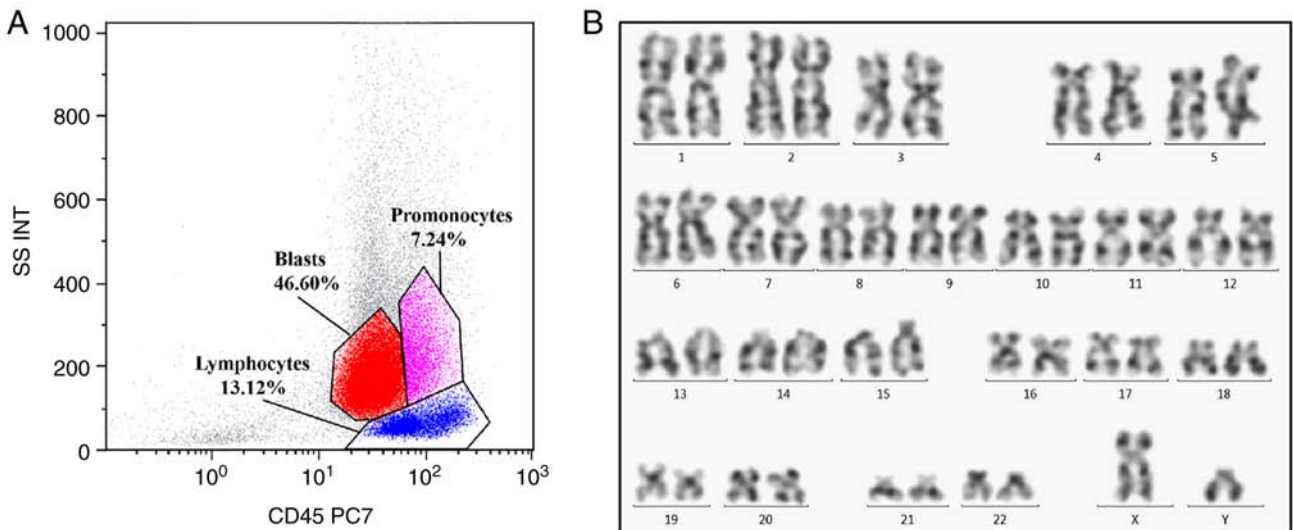

Figure 2. (A) Immunophenotyping of the bone marrow specimen. The red area indicate blasts, which accounted for 46.60% of total cellularity. The blue area indicates monoclonal small B lymphocytes, which accounted for 13.12% of total cellularity. The pink color indicates promonocytes, which accounted for 7.24% of total cellularity. (B) Normal karyotype: 46,XY. SS INT, side scatter intensity.

frequent subtype. Complex karyotype was observed in 4 cases, and this was associated with the poorest prognosis. In addition to the patient described in the present study, 2 patients were treated with venetoclax, and they exhibited

an improved prognosis. The CR rate of patients with AML was 27.27%, and the median overall survival time was only 3 months after the AML diagnosis. Moreover, patients who achieved CR tend to survive longer than those who did not.

Table I. Characteristics of previously reported patients with concomitant acute myeloid leukemia and untreated chronic lymphocytic leukemia.

First author, year	Age, years	Sex	FAB subtype	BM immunophenotype		Cytogenetics	Treatment	CR	Survival time, months	(Refs.)
				Blasts, %	Lymphocytes, %					
Xie <i>et al.</i> , 2000	64	M	M5	78.00	0.75	-7	Cytarabine			(14)
Omellas De Souza <i>et al.</i> , 2001	70	F	M2	27.00	49.00	47,XX,+12[10]/46,XX,del(5)(q31), t(8;13)(q22;q21)[4]/46,XX[6]	Hydroxyurea	No	<1	(17)
Miller <i>et al.</i> , 2001	55	M	M4							(15)
Muta <i>et al.</i> , 2002	84	M	M2	21.30	56.60	56,XY,+1,+6,+8,add(10)(q26), +11,+11,+13,+14,+15,+21,+21 [19/20]/46,XY[1/20]	No chemotherapy	No	3	(16)
Lu <i>et al.</i> , 2006	59	M	M4			inv(16)/+22	DA	Yes	>12	(18)
Gottardi <i>et al.</i> , 2006	69	M	M2			46,XY	Hydroxyurea	No	9	(19)
Katz <i>et al.</i> , 2010	76	F	M5				Hydroxyurea	No	<1	(22)
Zhang <i>et al.</i> , 2011	80	M	M0			46,XY,t(2;5;11)(q31;3;q21;2;p15), t(5;11)(q21.1;q14.2),t(5;11) (q35.2;p15)				(23)
DeFilipp <i>et al.</i> , 2012	55	M	M2	46.50	26.60	-7q	7+3+3, HiDAC, allo-HSCT	Yes	>12	(24)
Su <i>et al.</i> , 2017	52	M	M3			t(15;17)(q22;q12)	ATRA	No	<1	(33)
Kajtar <i>et al.</i> , 2015	74	M	M1	28.00	40.00	46,XY	hydroxyurea	No	9	(25)
Milosevic, 2016	76	M		30.00	65.00	46,XY	No chemotherapy	No	2	(26)
Al Mussaed <i>et al.</i> , 2016	77	M	M5	60.00	30.00	46,XY	Hydroxyurea	No	<1	(28)
Ito <i>et al.</i> , 2017	65	M		30.00	17.00	46,XY	DA	No	6	(29)
Lee <i>et al.</i> , 2017	76	M		21.60	16.60	46,XY,del(13)(q14),add(14)(q32) [3]/46,XY[17]	Decitabine	No		(30)
Boddu <i>et al.</i> , 2019	71	M	M3	18.00	0.07	46,XY,t(15;17)(q24;q21)[5]/ 46,XY[15]	ATRA + ATO	Yes	>12	(32)
Shoyele and Gupta, 2018	65	M	M4	34.00	3.20	inv(16)(p13.1q22)	DA	No	<1	(21)
Licci, 2020	86	M						No	<1	(27)

Table I. Continued.

First author, year	Age, years	Sex	FAB subtype	BM immunophenotype		Cytogenetics	Treatment	CR	Survival time, months	(Refs.)
				Blasts, %	Lymphocytes, %					
Chen <i>et al</i> , 2021	66	M	M2a	46.57	14.70	45,XY,-7[10]/46,XY[5]	Cytarabine + azacitidine, vincristine + azacitidine	Yes	>12	(20)
	62	F	M1	29.78	50.42		HA, cytarabine + VP16, HA + VP16	Yes	>12	
Kiso <i>et al</i> , 2021	69	M		21.40	34.80	46,XY,add(1)(p36.1),del(1)(p?), -5,-7,-8,-10,-12,-13,-14,-16,add (19)(p13),-21,+8mar [4]/46, XY[16]	BR, venetoclax	No	3	(31)
Present study	58	M	M2	46.6	13.12	46,XY	DA, venetoclax, rituximab	Yes	1	

FAB, French-American-British classification system; M, male; F, female; BM, bone marrow; CR, complete remission; DA, daunorubicin + cytarabine; 7+3+3, cytarabine + doxorubicin + etoposide regimen; HiDAC, high-dose cytarabine; Allo-HSCT, allogeneic hematopoietic stem cell transplantation; ATRA, all-trans retinoic acid; ATO, arsenic trioxide; HA, harringtonine + cytarabine; VP-16, etoposide; BR, bendamustine + rituximab.

The results of the present study demonstrate that the prognosis of patients with concurrent untreated CLL and AML remain poor due to a limited response to chemotherapy. However, a combination regimen of venetoclax and rituximab may improve outcomes in this subset of patients. Results of previous studies demonstrated that the limited response to chemotherapy in these patients may be due to poor humoral and cell-mediated immunity, including hypogammaglobulinemia and abnormal T-cell subsets, resulting in both impaired antitumor responses and increased susceptibility to infection (29,34). In addition, aberrant TP53 expression also played a key role in the poor prognosis of patients with untreated CLL and AML (35).

The mechanisms underlying concurrent untreated CLL and AML remain to be fully elucidated. The majority of studies supported the interpretation that the emergence of myeloblasts was not associated with that of monoclonal B lymphocytes. In some cases, the presence of different cytogenetic and biomolecular alterations has been reported (17). Lu *et al* (18) reported a case of concurrent AML with inversion (16) and CLL, and revealed that the CLL cells did not possess the same chromosome aberrations as myeloblasts, indicating that the myeloblasts and monoclonal B lymphocytes originated from disparate clones. Shoyele and Gupta (21) revealed that the myeloblast nuclei exhibited MYH11/CBFB fusion without trisomy 12 (in ~33% of patients with CLL); thus, supporting the hypothesis that AML and CLL were clonally independent. Results of an immunoglobulin H gene rearrangement assay demonstrated that AML and CLL had different origins (19). Moreover, Graf (36) confirmed that progenitor cells with plasticity undergo neoplastic transformation in the process of hematopoietic differentiation, and may develop into two independent lineages; namely, myeloid and lymphoid. Thus, patients may exhibit characteristics associated with leukemia, as well as certain tumor susceptibility factors affecting two or more hematopoietic stem cells, highlighting that CLL and AML may originate from different cell lines. In the present case, the patient refused a bone marrow aspiration at the onset of disease, and next-generation sequencing and single-cell sequencing were not performed. Thus, the origin of the disease was not determined. The coexistence of CLL and AML is inferred from previous domestic and international reports, and the patient's disease progression. We consider that these are two different groups of cells with different origins and different driving genes. Further investigations into the pathogenesis of concurrent untreated CLL and AML are required.

Due to the nature of the disease, timely treatment is required. In previous cases, the treatment of concurrent untreated CLL and AML was based on the treatment of AML; however, the response was not optimal. As patients with concurrent untreated CLL and AML are often older and more susceptible to infection, the development of an effective combination therapy regimen is required. Following advances in medicine, the treatment of hematological diseases tends to include targeted treatment regimens using small molecule inhibitors and antibodies. Since its approval, venetoclax has demonstrated efficacy in the treatment of both AML and CLL (37-39). Results of a previous study demonstrated that the progression-free survival time of patients treated with a combination of venetoclax and rituximab was significantly longer

than that of patients treated with a combination of bendamustine and rituximab. In addition, patients treated with a combination of venetoclax and rituximab demonstrated a higher minimal residual disease negativity rate, compared with those treated with a combination of bendamustine and rituximab (40). At present, numerous combination therapies that include venetoclax are considered for the treatment of CLL. Thus, the patient described in the present study was treated with a standard DA + VR regimen and achieved morphological CR after one course of chemotherapy. This response highlights that this combination therapy may be effective in patients diagnosed with concurrent AML and untreated CLL. However, future clinical trials are required to validate the findings of the present study.

In conclusion, together with the present study, the results of previous studies demonstrated that venetoclax is effective in the treatment of numerous types of leukemia. Thus, the comprehensive use of targeted drugs with different mechanisms may improve the prognosis of patients with relapse and refractory hematological malignancies, and improve the life quality of patients.

Acknowledgements

Not applicable.

Funding

Funding was provided by the Tianjin Key Medical Discipline (Specialty) Construction Project (grant no. TJYXZDXK-053B), the Tianjin Science and Technology Plan Project (grant no. 21JCYBJC00290) and the Hospital-level Project of Tianjin Union Medical Center of Nankai University (grant no. 2021YJ014).

Availability of data and materials

The data generated in the present study may be requested from the corresponding author.

Authors' contributions

XLZ, XFW and YFC made substantial contributions to the conception and design of the manuscript. XLZ provided suggestions for patient treatment and gave final approval of the version to be published. YFC and LYY drafted the manuscript and revised it critically for important content. YFC, LYY, XXL, XW and QQZ retrieved data from the literature, and analyzed the data. QQZ managed the patient, provided suggestions for patient treatment, and collected and analyzed patient data. XLZ, XFW and YFC confirm the authenticity of all the raw data. All authors read and approved the final version of the manuscript.

Ethics approval and consent to participate

Not applicable.

Patient consent for publication

Written informed consent for publication of the article was obtained from the patient on diagnosis.

Competing interests

The authors declare that they have no competing interests.

References

- Hallek M and Al-Sawaf O: Chronic lymphocytic leukemia: 2022 update on diagnostic and therapeutic procedures. *Am J Hematol* 96: 1679-1705, 2021.
- Tadmor T and Polliack A: Optimal management of older patients with chronic lymphocytic leukemia: Some facts and principles guiding therapeutic choices. *Blood Rev* 26: 15-23, 2012.
- Schöllkopf C, Rosendahl D, Rostgaard K, Pipper C and Hjalgrim H: Risk of second cancer after chronic lymphocytic leukemia. *Int J Cancer* 121: 151-156, 2007.
- Tambara FP, Garcia-Manero G, O'Brien SM, Faderl SH, Ferrajoli A, Burger JA, Pierce S, Wang X, Do KA, Kantarjian HM, *et al*: Outcomes for patients with chronic lymphocytic leukemia and acute leukemia or myelodysplastic syndrome. *Leukemia* 30: 325-330, 2016.
- Nicola P, Noguera NI, Catalano G, Cupelli L, Fratoni S, Giovannini M, Mazzone C, Neri B, Scaramucci L, Trawinska MM, *et al*: Double remission of simultaneously occurring secondary AML and CLL by venetoclax monotherapy. *Acta Oncol* 58: 888-8890, 2019.
- Xu Y and Ye H: Progress in understanding the mechanisms of resistance to BCL-2 inhibitors. *Exp Hematol Oncol* 11: 31, 2022.
- Del Poeta G, Venditti A, Del Principe MI, Maurillo L, Buccisano F, Tamburini A, Cox MC, Franchi A, Bruno A, Mazzone C, *et al*: Amount of spontaneous apoptosis detected by Bax/Bcl-2 ratio predicts outcome in acute myeloid leukemia (AML). *Blood* 101: 2125-2131, 2003.
- Lagadinou ED, Sach A, Callahan K, Rossi RM, Neering SJ, Minhajuddin M, Ashton JM, Pei S, Grose V, O'Dwyer KM, *et al*: BCL-2 inhibition targets oxidative phosphorylation and selectively eradicates quiescent human leukemia stem cells. *Cell Stem Cell* 12: 329-341, 2013.
- Stubbins RJ, Francis A, Kuchenbauer F and Sanford D: Management of acute myeloid leukemia: A review for general practitioners in oncology. *Curr Oncol* 29: 6245-6259, 2022.
- Guerra VA, DiNardo C and Konopleva M: Venetoclax-based therapies for acute myeloid leukemia. *Best Pract Res Clin Haematol* 32: 145-153, 2019.
- Chen WL, Hsu YJ, Tsai WC and Tsao YT: An unusual case of febrile neutropenia: Acute myeloid leukemia presenting as myeloid sarcoma of the spleen. *J Natl Med Assoc* 100: 957-959, 2008.
- Arber DA, Orazi A, Hasserjian R, Thiele J, Borowitz MJ, Le Beau MM, Bloomfield CD, Cazzola M and Vardiman JW: The 2016 revision to the World Health Organization classification of myeloid neoplasms and acute leukemia. *Blood* 127: 2391-2405, 2016.
- Alaggio R, Amador C, Anagnostopoulos I, Attygalle AD, Araujo IBO, Berti E, Bhagat G, Borges AM, Boyer D, Calaminici M, *et al*: The 5th edition of the World Health Organization Classification of Haematolymphoid Tumours: Lymphoid Neoplasms. *Leukemia* 36: 1720-1748, 2022.
- Xie XY, Filie AC, Jasper GA, Fukushima PI and Stetler-Stevenson M: Diagnosis of unexpected acute myeloid leukemia and chronic lymphocytic leukemia: A case report demonstrating the perils of restricted panels in flow cytometric immunophenotyping. *Cytometry* 42: 114-117, 2000.
- Miller MK, Strauchen JA, Nichols KT and Phelps RG: Concurrent chronic lymphocytic leukemia cutis and acute myelogenous leukemia cutis in a patient with untreated CLL. *Am J Dermatopathol* 23: 334-340, 2001.
- Muta T, Okamura T and Niho Y: Acute myelogenous leukemia concurrent with untreated chronic lymphocytic leukemia. *Int J Hematol* 75: 187-190, 2002.
- Ornellas De Souza MH, de Souza Fernandez T, Diamond HR, Maioli MC, Pitanga Bacha PC and De Lucena SB: Cytogenetic and immunophenotypic evidence of independent clonal origins of concomitant chronic lymphocytic leukaemia and acute myeloid leukaemia. *Eur J Haematol* 66: 281-283, 2001.
- Lu CM, Murata-Collins JL, Wang E, Siddiqi I and Lawrence H: Concurrent acute myeloid leukemia with inv(16)(p13.1q22) and chronic lymphocytic leukemia: Molecular evidence of two separate diseases. *Am J Hematol* 81: 963-968, 2006.
- Gottardi M, Gattei V, Degan M, Bomben R, Zucchetto A, Tecchio C, Laurino L, Zanatta L, Dei Tos AP, Mordacchini M, *et al*: Concomitant chronic lymphocytic leukemia and acute myeloid leukemia: Evidence of simultaneous expansion of two independent clones. *Leuk Lymphoma* 47: 885-889, 2006.
- Chen RR, Zhu LX, Wang LL, Li XY, Sun JN, Xie MX, Zhu JJ, Zhou D, Li JH, Huang X, *et al*: Synchronous diagnosis and treatment of acute myeloid leukemia and chronic lymphocytic leukemia: Two case reports. *World J Clin Cases* 9: 9144-9150, 2021.
- Shoyele O and Gupta G: Synchronous Diagnosis of de novo acute myeloid leukemia with inv(16)(p13q22) and chronic lymphocytic leukemia: A case report and review of the literature. *Ann Clin Lab Sci* 48: 790-796, 2018.
- Katz JB, Curran AL, Zemba-Palko V, Dabrow MB and Denshaw-Burke MT: Synchronous diagnosis of chronic lymphocytic leukemia and acute myeloid leukemia. *J Clin Oncol* 28: e726-e728, 2010.
- Zhang R, Kim YM, Lu X, Wang X, Pang H, Li Y, Li S and Lee JY: Characterization of a novel t(2;5;11) in a patient with concurrent AML and CLL: A case report and literature review. *Cancer Genet* 204: 328-333, 2011.
- DeFilipp Z, Huynh DV, Fazal S and Sahovic E: Allogeneic stem cell transplantation for acute myeloid leukemia with del(7q) following untreated chronic lymphocytic leukemia. *Hematol Oncol Stem Cell Ther* 5: 165-168, 2012.
- Kajtár B, Rajnics P, Egyed M and Alizadeh H: Case report: Concomitant chronic lymphocytic leukaemia and cytogenetically normal de novo acute leukaemia in a patient. *Ann Clin Lab Sci* 45: 602-606, 2015.
- Milosevic I: Coexistence of chronic lymphocytic leukemia and acute myeloid leukemia. *Turk J Haematol* 33: 353-354, 2016.
- Licci S: Concurrence of chronic lymphocytic leukaemia/small lymphocytic lymphoma and acute myeloid leukaemia in a bone marrow biopsy. *Pol J Pathol* 71: 285-287, 2020.
- Al Mussaed E, Osman H and Elyamany G: Simultaneous existence of acute myeloid leukemia and chronic lymphocytic leukemia: A case report. *BMC Cancer* 16: 739, 2016.
- Ito S, Fujiwara SI, Mashima K, Umino K, Minakata D, Nakano H, Yamasaki R, Kawasaki Y, Sugimoto M, Ashizawa M, *et al*: Development of acute myeloid leukemia in patients with untreated chronic lymphocytic leukemia. *Ann Hematol* 96: 719-724, 2017.
- Lee HY, Park CJ, You E, Cho YU, Jang S and Seo EJ: A case of acute myeloid leukemia concurrent with untreated chronic lymphocytic leukemia. *Ann Lab Med* 37: 336-338, 2017.
- Kiso S, Sugiura H, Kuroi T, Omote R, Toji T, Ishikawa T, Okamoto S, Nomura N, Masunari T, Sezaki N, *et al*: Concurrent onset of chronic lymphocytic leukemia and atypical phenotype acute myeloid leukemia revealed by autopsy. *Case Rep Oncol* 14: 1725-1732, 2021.
- Boddu P, Schlette E, Thakral B, Tang G, Pemmaraju N, Kadia T, Ferrajoli A, Ravandi F, Wierda W and Jain N: Acute promyelocytic leukemia in a patient with chronic lymphocytic leukemia-A case report. *Hematol Oncol Stem Cell Ther* 12: 161-165, 2019.
- Su J, Veillon D, Shackelford R, Cotelingam J, El-Osta H, Mills G, Munker R and Devarakonda S: Acute promyelocytic leukemia and chronic lymphocytic leukemia: Concomitant presentation of two molecularly distinct entities. *J La State Med Soc* 169: 68-70, 2017.
- Forconi F and Moss P: Perturbation of the normal immune system in patients with CLL. *Blood* 126: 573-581, 2015.
- Stengel A, Kern W, Haferlach T, Meggendorfer M, Fasan A and Haferlach C: The impact of TP53 mutations and TP53 deletions on survival varies between AML, ALL, MDS and CLL: an analysis of 3307 cases. *Leukemia* 31: 705-711, 2017.
- Graf T: Differentiation plasticity of hematopoietic cells. *Blood* 99: 3089-3101, 2002.
- Mato AR, Roeker LE, Jacobs R, Hill BT, Lamanna N, Brander D, Shadman M, Ujjani CS, Yazdy MS, Perini GF, *et al*: Assessment of the efficacy of therapies following venetoclax discontinuation in CLL Reveals BTK inhibition as an effective strategy. *Clin Cancer Res* 26: 3589-3596, 2020.
- Bewersdorf JP, Giri S, Wang R, Williams RT, Tallman MS, Zeidan AM and Stahl M: Venetoclax as monotherapy and in combination with hypomethylating agents or low dose cytarabine in relapsed and treatment refractory acute myeloid leukemia: A systematic review and meta-analysis. *Haematologica* 105: 2659-2663, 2020.

39. Held L, Siu C and Shadman M: Venetoclax as a therapeutic option for the treatment of chronic lymphocytic leukemia: The evidence so far. *Expert Opin Pharmacother* 22: 655-665, 2021.
40. Seymour JF, Kipps TJ, Eichhorst B, Hillmen P, D'Rozario J, Assouline S, Owen C, Gerecitano J, Robak T, De la Serna J, *et al*: Venetoclax-Rituximab in relapsed or refractory chronic lymphocytic leukemia. *N Engl J Med* 378: 1107-1120, 2018.



Copyright © 2024 Chen et al. This work is licensed under a Creative Commons Attribution-NonCommercial-NoDerivatives 4.0 International (CC BY-NC-ND 4.0) License.