

Prognostic significance of p21^{WAF1/CIP1}, p16^{INK4a} and CD44s in tongue cancer

M.A. GONZÁLEZ-MOLES¹, J.A. GIL-MONTOYA², I. RUIZ-AVILA³,
F. ESTEBAN⁴, M. DELGADO-RODRIGUEZ⁵ and A. BASCONES-MARTINEZ⁶

Departments of ¹Oral Medicine, ²Special Care in Dentistry, School of Dentistry, Granada University, Granada;
³Pathology Department, Jaen Central Hospital, Jaen; ⁴Department of Otorhinolaryngology, Virgen del Rocio University
Hospital, University of Sevilla, Sevilla; ⁵Public Health Department, School of Medicine, University of Jaen, Jaen;
⁶Department Oral Medicine, School of Dentistry, Complutense University, Madrid, Spain

Received January 26, 2007; Accepted March 22, 2007

Abstract. The role of lost or reduced expression of p21, p16 and CD44s in the survival of tongue cancer patients was investigated. Tumours and adjacent non-tumour epithelia (ANTE) from 36 patients with tongue cancer were retrospectively studied by immunohistochemistry using monoclonal antibodies against p21, p16 and CD44s proteins. Expression of p21, p16 and CD44s and their relationship with clinical and pathological parameters were analyzed. Of 36 patients, 12 (33.33%) developed recurrence and 12 died of the disease (mean survival, 25.5 months). In four cases (11.1%), concomitant low expression (<50% of tumour cells) of p21, p16 and CD44s was detected but had no effect on survival or recurrence in the univariate analysis. In the multivariate analysis, low expression of CD44s was the sole prognostic factor related to survival ($p=0.01$, hazards ratio: 0.749). There was no expression of p21, p16 or CD44s in ANTE from 3 out of 24 cases studied, and this finding was related to recurrence in the univariate analysis. In the multivariate analysis, low expression of CD44s in ANTE was again the sole factor related to recurrence ($p=0.002$, hazards ratio: 0.028). In conclusion, low expression of CD44s is related to tumour cell invasiveness and may be of clinical relevance as a prognostic factor.

Introduction

Cellular programs of proliferation, differentiation, senescence and apoptosis are closely linked to cell cycle regulation, and alterations of the cell cycle machinery have been described as a hallmark of cancer development (1). Molecular mechanisms controlling progression through the restriction point (R), such

as the retinoblastoma protein (pRB), are of paramount importance in this context (2). Hypophosphorylated pRB inhibits S phase entry (cell arrest near R point) by forming complexes with E2F transcription factors that actively repress transcription of DNA synthesis-regulating genes (3). Upon pRB phosphorylation, pRB/E2F complexes are disrupted and E2F can activate these promoters, allowing the advance of cells to late G1 and DNA synthesis. Therefore, pRB or members of this regulatory pathway are critical molecular targets for malignant transformation, and there is growing evidence that the pRB pathway is rendered dysfunctional in oral cancer (2). Down-regulation of p16^{INK4a}, a member of the INK family of CDK inhibitors (CDKis), has been described in oral cancer, and p16^{INK4a} inactivation is believed to be an early event in oral carcinogenesis (4-8). Some authors reported that loss of p16^{INK4a} is correlated with a poor prognosis in oral cancer patients (9-11), whereas others found no relationship with survival (12). In addition, some studies found loss of p21^{WAF1/CIP1}, a member of CIP/KIP family of CDKis, to be a very early event in oral carcinogenesis (13-17). However, the prognostic significance of p21^{WAF1/CIP1} expression is controversial, with several studies identifying it as a prognostic factor (18-20) and others finding no association (17,21-24).

Besides alterations in their cell-cycle control mechanisms, tumour cells must have the ability to invade adjacent and distant tissues. Although the phenotypic changes that increase the capacity of tumour cells for invasion are not well known (25), alterations in the expression of intercellular adhesion molecules on the tumour cell surface have been implicated (26-28). The CD44 molecule has been shown to be a major factor in cell-cell interactions and adhesion, and our group found that lost or reduced expression of CD44s was an early event in oral carcinogenesis (29) and a marker of a poor prognosis with an independent influence on survival (30).

The development of many solid tumours, including oral cancer, is the result of a multi-step process of accumulated genetic alterations that render tumour cells capable of proliferating and invading adjacent tissues; therefore, the associated phenotypic changes in these cells may have prognostic value. The objective of the present study was to investigate the prognostic role in tongue cancer of the

Correspondence to: Dr Miguel Angel González-Moles, Facultad de Odontología, Campus de Cartuja s/n, 18071 Granada, Spain
E-mail: magonzal@ugr.es

Key words: oral cancer, tongue cancer, p21^{WAF1/CIP1}, p16^{INK4a}, CD44, survival, recurrence

Table I. Clinical and pathological data from patients with tongue cancer.

Clinical data		Pathological data	
Variables	N (%)	Variables	N (%)
Clinical T		Pathological T	
T ₁	12 (33.3)	T ₁	11 (30.5)
T ₂	12 (33.3)	T ₂	14 (38.8)
T ₃	6 (16.6)	T ₃	5 (13.8)
T ₄	6 (16.6)	T ₄	6 (16.6)
Clinical N		Pathological N	
N ₀	18 (50)	N ₀	21 (58.3)
N ₁	12 (33.3)	N ₁	10 (27.7)
N _{2a}	2 (5.5)	N _{2b}	5 (13.8)
N _{2b}	4 (11.1)		
M		Pathological stage	
M ₀	36 (100)	I	9 (25.0)
M ₁	0	II	5 (13.8)
		III	10 (27.7)
		IV	12 (33.3)
Local recurrence		Extracapsular spread	
No	24 (66.6)	No	33 (91.6)
Yes	12 (33.3)	Yes	3 (8.3)
Death		Degree of differentiation	
No	24 (66.6)	Well-differentiated	22 (62.8)
Yes	12 (33.3)	Moderately-differentiated	12 (34.2)
		Poorly-differentiated	1 (2.8)
		Surgical margin involvement	
		Free	33 (91.6)
		Positive	3 (8.3)

concurrent loss of three proteins, two related to cell cycle regulation (p21^{WAF1/CIP1} and P16^{INK4a}) and one to cell adhesion (CD44s).

Patients and methods

The study, approved by the institutional human ethics committee of our university, included 36 patients with squamous cell carcinoma of the tongue treated at our University Hospital from 1990 to 1996 and followed up until 1998. Immunohistochemistry was used to assess expression of CD44s (standard form of CD44), p21^{WAF1/CIP1} and p16^{INK4a}. The mean age of patients was 58.3 years (range 34-88 years) and 29 were males.

Hospital medical records of the patients were searched to gather data on clinical T and N values (cervical lymph node involvement determined by clinical methods), presence of distant metastasis according to IUAC and AJCC criteria (31), type of treatment, local tumour recurrence after primary therapy and survival.

Pathologic data and tumour thickness measurements were obtained by hematoxylin-eosin staining of formalin-fixed

paraffin-embedded operative tissue sections. Pathologic T value and involvement of cervical lymph nodes (pathologic N) were assessed according to IUAC and AJCC criteria (31). Extranodal spread of the tumour, degree of differentiation and the status of the surgical margin were also evaluated. Tumour thickness was measured using a method reported elsewhere (32). Histopathological studies were all carried out by a single pathologist (IRA), who also evaluated adjacent non-tumour epithelium (ANTE).

For the immunohistochemical staining, 4- μ m sections were cut from the paraffin blocks. After blocking endogenous peroxidase with H₂O₂ in methanol for 30 min, sections were immersed in citrate buffer (pH 6.0) in a microwave-resistant container. Monoclonal antibodies (MoAbs) against CD44s (Clone DF1485; Dako Corporation, Carpinteria, CA), p21^{WAF1/CIP1} and p16^{INK4a} (Santa Cruz Biotechnology Inc., Santa Cruz, CA) were used. Sections were incubated overnight. Immunoperoxidase detection was employed using the ABC method (Dako Corporation) and diaminobenzidine substrate. Counter-staining was performed with haematoxylin. Antigen retrieval methods were used. Staining of infiltrating lymphocytes was considered as positive internal control for CD44s

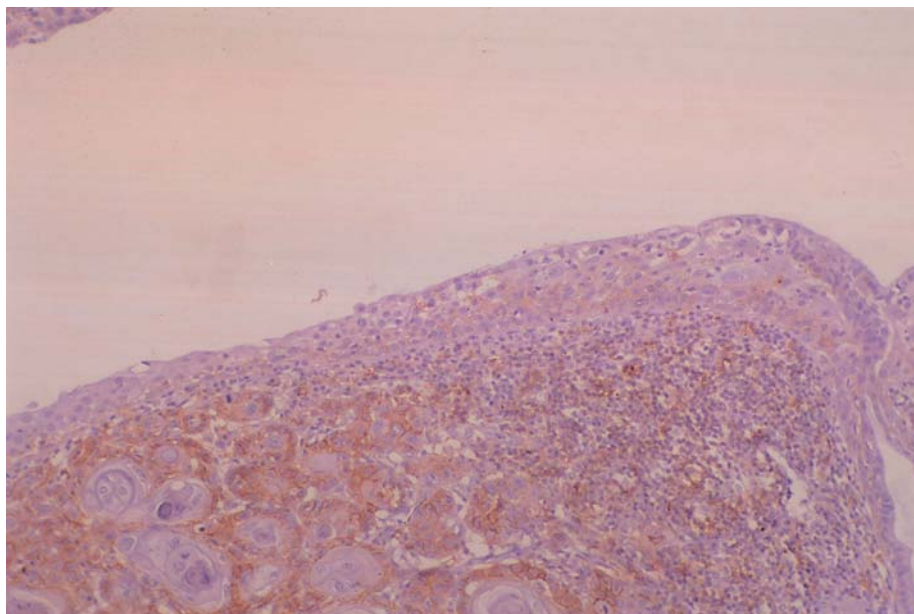

Figure 1. Intense CD44 expression in cohesive tumoral cell groups.

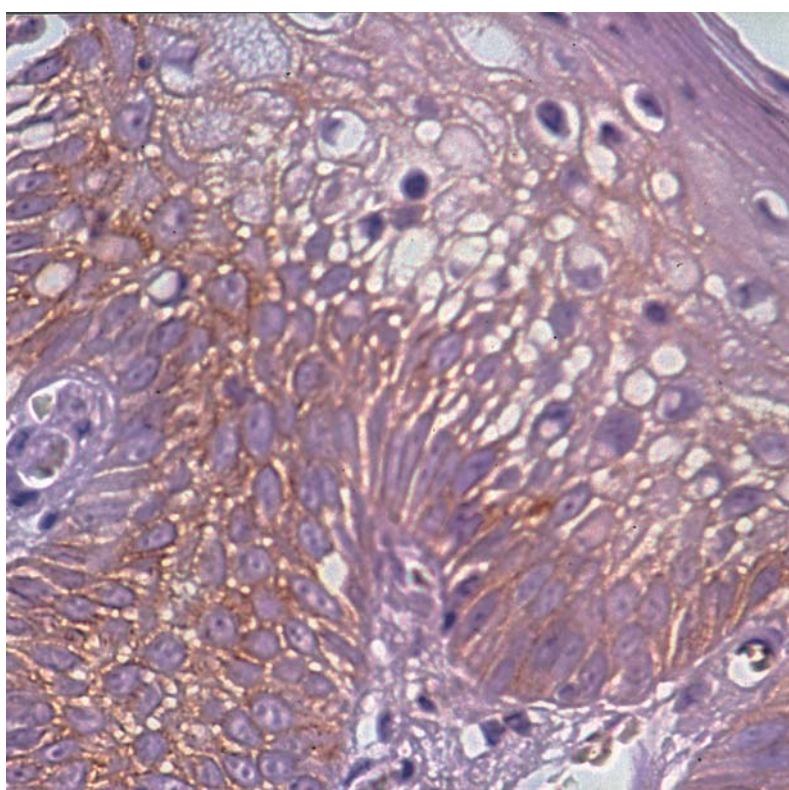

Figure 2. Basal and suprabasal CD44 expression in an adjacent non-tumoral epithelium.

expression. A section of a squamous cell carcinoma from a previous study with intense positivity for all three MoAbs was used as an additional positive control, and a carcinoma section that did not receive the primary antibodies was used as negative internal control. Membrane expression was considered for immuno-histochemical evaluation of CD44s, whereas only nuclear staining above any cytoplasmic background was considered for evaluation of p21^{WAF1/CIP1} and p16^{INK4a} proteins. Tumour expression was determined by

calculating the percentage of positive malignant cells with respect to the total number of cells encountered in 20 representative high-power fields. The intensity of the staining was disregarded. Groups were formed according to the percentage of positive cells (0-24, 25-49, 50-74 and $\geq 75\%$) (Fig. 1). Protein expression in ANTE was also evaluated. Following criteria used in previous studies (34-38), CD44s expression in basal and parabasal layers with absence of expression in superficial layers of ANTE was considered

Table II. Immunohistochemical results in the tongue cancers under study.

Variables	N (%)
p21	
+	20 (55.5)
++	5 (13.8)
+++	9 (25.0)
++++	2 (5.5)
p16	
+	26 (72.2)
++	7 (19.4)
+++	3 (8.3)
CD44	
+	4 (11.1)
++	7 (19.4)
+++	12 (33.3)
++++	13 (36.1)

+, <25% positive tumour cells; ++, 25-49% positive tumour cells; +++, 50-74% positive tumour cells; +++++, ≥75% positive tumour cells.

normal (positive) (Fig. 2). The immunohisto-chemical staining of p16^{INK4a} and p21^{WAF1/CIP1} proteins in ANTE was categorised as positive or negative (13,17).

The association of the different prognostic factors with recurrence and death was assessed by means of hazards ratio (HR) and its 95% confidence interval. Cox regression analysis was used to adjust for potential confounders and the assumption of proportional hazards was tested. To assess the statistical significance of a trend in multivariable analyses, the

Table III. Clinical and pathological variables with influence on survival in the statistical analysis.

Variable	N	Death (%)	Crude HR (95%CI)
Clinical T			
I and II	24	3 (12.50)	1 (reference)
III and IV	12	9 (75.0)	9.820 (2.570-37.513)
Pathological T			
I and II	25	4 (16.0)	1 (reference)
III and IV	11	8 (72.7)	20.96 (4.14-105.97)
Extracapsular spread			
No	33	9 (27.2)	1 (reference)
Yes	3	3 (100)	3.994 (1.06-15.0)

indices were introduced into the Cox model as a continuous variable (38). To determine the variables to be included in the Cox multivariate regression analysis, standard procedures were followed to control for confounding factors (39).

Results

The distribution of the clinical, pathological and immunohistochemical variables is shown in Tables I and II. One-third of the patients (12 cases) presented tumour recurrence in oral cavity and 12 died of the cancer. Mean time between primary surgery and local recurrence was 10.9 months (median 7.5, interquartile range 5.5-9). Mean survival of patients who died of tongue cancer was 25.5 months after treatment (median 19, interquartile range 12-37). p21^{WAF1/CIP1}, p16^{INK4a} and CD44s were expressed in <25% of tumour cells in 20

Table IV. Statistical analysis of the influence on survival of the immunohistochemical variables under study.

Variable	N	Death (%)	Crude HR (95% CI)	Adjusted ^a HR (95% CI)
p16				
≤50% cells +	33	9 (27.3)	1 (reference)	1 (reference)
>50% cells +	3	3 (100)	5.03 (1.32-19.20)	2.17 (0.39-12.16)
p21				
≤50% cells +	25	7 (28.0)	1 (reference)	1 (reference)
>50% cells +	11	5 (45.5)	1.54 (0.49-4.92)	1.00 (0.23-4.40)
CD44				
≤50% cells +	11	9 (81.8)	1 (reference)	1 (reference)
>50% cells +	25	3 (12.0)	0.10 (0.02-0.33)	0.54 (0.25-36.66)
p16+p21+CD44				
≤50% cells +	4	3 (75.0)	1 (reference)	1 (reference)
>50% cells +	32	9 (28.1)	0.33 (0.08-1.27)	3.05 (0.25-36.66)

^aAdjusted for CD44, tumour thickness, pathological T and extranodal spread.

SPANDIDOS PUBLICATIONS Immunohistochemical expression of p21, p16 and the non-tumour epithelium adjacent to tumour.

Variables	N (%) ^a
p21	
-	21 (87.5)
+	3 (12.5)
p16	
-	21 (87.5)
+	3 (12.5)
CD44s	
-	5 (20.8)
+	19 (79.1)

^aOnly 24 of the 36 studied tumours presented non-tumour epithelium adjacent to tumour.

(55.56% of series), 26 (72.22%) and 4 (11.11%) cases, respectively. The relationship between survival and clinical, pathological and immunohistochemical variables is shown in Tables III and IV. Four patients (11.11%) displayed staining in <50% of the tumour cells for the three proteins studied (p21^{WAF1/CIP1}, p16^{INK4a} and CD44s). No statistically significant association was found between low expression of all three proteins and survival (Table IV). Low tumoral expression of CD44s showed a significant relationship with survival that persisted after adjusting for other predictors of mortality (HR=0.04, 95% CI=0.01-0.30, p=0.01).

Fifteen patients (41.67%) showed low expression of both p21^{WAF1/CIP1} and p16^{INK4a}, but this was not significantly associated with the clinical and pathological parameters studied, including local recurrence (HR=0.841, 95%

Table VI. Clinical and pathological variables with influence on recurrence in the statistical analysis.

Variable	N	Recurrence (%)	Crude HR (95%CI)
Clinical T			
I and II	24	4 (16.6)	1 (reference)
III and IV	12	8 (66.6)	5.82 (1.17-19.53)
Pathological T			
I and II	25	5 (20.0)	1 (reference)
III and IV	11	7 (63.6)	6.50 (1.84-22.95)
Extracapsular spread			
No	33	9 (27.2)	1 (reference)
Yes	3	3 (100)	3.84 (1.02-14.39)
Tumour thickness			
<7 mm	15	2 (13.3)	1 (reference)
≥7 mm	21	10 (47.6)	5.156 (1.11-23.85)

CI=0.30-2.33, p=0.74) and survival (HR=0.839, 95% CI=0.28-2.50, p=0.75).

ANTE was studied in 24 out of the 36 patients (66.6%). Immunohistochemistry results are described in Table V. Three patients showed negative expression of all three studied proteins in ANTE and all presented with local recurrence; this association was significant (HR=0.03, 95% CI=0.00-0.29, p=0.002). Local recurrence was observed in only 5 out of the remaining 21 patients. Furthermore, local recurrence occurred earlier (mean of 7 months versus 28.8 months; p=0.03) in patients with loss of expression of p21^{WAF1/CIP1}, p16^{INK4a} and CD44s in ANTE. In the multivariate analysis, only loss of CD44s in ANTE was independently related to local recurrence (HR=0.1, 95% CI=0.02-0.45, p=0.005) (Tables VI and VII).

Table VII. Statistical analysis of the influence on recurrence of the immunohistochemical variables under study.

Variable	N	Recurrence (%)	Crude HR (95% CI)	Adjusted ^a HR (95% CI)
p16				
≤50% cells +	33	9 (27.3)	1 (reference)	1 (reference)
>50% cells +	3	3 (100)	5.12 (1.34-19.52)	1.98 (0.39-10.0)
p21				
≤50% cells +	25	7 (28.0)	1 (reference)	1 (reference)
>50% cells +	11	5 (45.5)	1.66 (0.52-5.30)	2.11 (0.50-8.78)
CD44				
≤50% cells +	11	8 (72.7)	1 (reference)	1 (reference)
>50% cells +	25	4 (16.0)	0.15 (0.04-0.50)	0.10 (0.02-0.45)
P16+p21+CD44				
≤50% cells +	4	3 (75.0)	1 (reference)	1 (reference)
>50% cells +	32	9 (28.1)	0.31 (0.83-1.18)	2.97 (0.40-21.80)

^aAdjusted for CD44, tumour thickness, pathological T and extranodal spread.

Discussion

Acquisition by neoplastic cells of an invasive phenotype is a critical event during the multi-step process of head and neck carcinogenesis (40). Alterations in some cell-adhesion molecules have been associated with basal membrane rupture and in-depth invasiveness of submucosal tissues (28,41-44). It appears that cancer with alterations in cell-cycle control mechanisms and adhesion molecules may carry a worse prognosis. The present study investigated whether alterations of proteins p21^{WAF1/CIP1} and p16^{INK4a} with concomitant alteration of adhesion molecule CD44s are of prognostic relevance in patients with tongue cancer.

Low expression (<50% of tumour cells) of all three proteins (p21^{WAF1/CIP1}, p16^{KIP4a} and CD44s) was observed in four of the present series of patients with tongue cancer (11.1% of the tumours) but no relationship with survival was found. It cannot be concluded, therefore, that alterations in the expression of all of these proteins is related to a worse prognosis. In fact, only low CD44s expression emerged as a factor independently related to survival in the multivariate analysis. Most authors also found no relationship between survival and lower expression of p16^{INK4a} (45-52) or p21^{WAF1/CIP1} (17,21-24,51). Nevertheless, this is a controversial issue, with other researchers reporting a relationship between these proteins and survival (9,18-20,53). In contrast, there is a wide consensus that loss of CD44 expression is an adverse prognostic factor in head and neck cancer (30,33,37,54,55). We believe that absent or low expression of the proteins p21^{WAF1/CIP1} and p16^{INK4a} may contribute to carcinogenesis by preventing progression from G1 to S phase of the cell cycle. However, the overall prognosis may be related to more aggressive phenotypes determined by losses or alterations in cell adhesion molecules. Cell adhesion molecule CD44 has been reported to modulate cell migration, invasiveness and metastatic ability. Several experimental studies support this view. Thus, Sato *et al* (42) studied the invasive gain of several oral cancer cell lines after treatment with antibodies against CD44v9. Cell lines with higher expression of CD44v9 (HSC 2 and 3) increased their invasive potential after the treatment, whereas cell lines with weak expression did not (HSC 4 and KB). Moreover, Sato *et al* (41) demonstrated a significant reduction in the invasive ability of cell line HSC 4 after transfection of the CD44v9 gene. Ogawa *et al* (44) found no differences in proliferation capacity between verrucous carcinoma and well-differentiated OSSC of the tongue but recorded a difference in CD44v9 expression, which was more frequently found in verrucous carcinoma. They concluded that this difference may be responsible for the variation in invasive and metastatic capacity between these tumour types. Verrucous carcinoma probably proliferates in large masses of cohesioned cells that are hampered, as a result of CD44-mediated adhesion, from passing through the basal membrane and invading surrounding tissues. Although our group previously demonstrated that depth of invasion was an important factor related to the survival of patients with tongue cancer (32), Cox multivariate analysis identified CD44s as the only independent factor related to survival (29). We believe that the reduced expression of CD44s increases tumour cell invasiveness and may explain the

worse survival detected in patients with tumours of greater thickness.

The appearance of tumour tissue after primary treatment is a dismal prognostic factor that can correspond to local recurrence, cervical node metastasis, second primary tumours (SPT) or second field tumours (SFT) (56). In our series, tumour tissue reappeared in the oral cavity in 12 patients (33.3%). Studies of clinicopathological data and molecular profiles (loss of heterozygosity and TP53 mutations) are required to differentiate among local recurrence of the primary tumour, regional metastasis, SPT and SFT (40,56). Thus, a common genetic pattern may explain a distant (metastasis) or local recurrence (secondary to involvement of surgical margins after treatment of primary tumour). Only 3 of our 36 cases presented tumour at the surgical margin, and this finding was not related to overall survival or recurrence rate. Hence, although no molecular study of these tumours (LOH and TP53 mutations) was performed, the recurrences observed in this study might have been largely due to SFT (partially shared genetic profile) or SPT (different genetic profiles) (56-58). In this context, we detected a significant association between concomitant losses of expression of p21^{WAF1/CIP1}, p16^{KIP4a} and CD44s in the ANTE and the post-treatment reappearance of tumour tissue in oral cavity after treatment. Thus, tumour tissue reappeared in all 3 cases (100%) with no expression of any of these proteins but in only 5 of the remaining 21 cases (23.8%), and the reappearance was earlier in the former than in the latter (7 months vs. 28.8 months). However, only loss of CD44s expression in the ANTE was independently related to tumour tissue reappearance in the multivariate analysis.

Alterations in cell cycle regulation proteins appear to be a precondition for the progression of premalignant clones, increasing cell proliferation and replacing normal cells, thereby expanding the premalignant field. However, loss of cell adhesion, i.e., loss of CD44 and other adhesion molecules (43), may be necessary to develop a definitively malignant phenotype with the ability to invade adjacent tissues. The present results suggest a critical role for these invasion-related molecular processes in the prognosis of tongue cancer patients.

Acknowledgements

This study was supported by a grant from the Spanish health ministry (FIS PI030712). We are grateful to Richard Davies for editorial assistance.

References

1. Lundberg AS and Weinberg RA: Control of the cell cycle and apoptosis. *Eur J Cancer* 35: 1886-1884, 1999.
2. Todd R, Hinds PW, Munger K, *et al*: Cell cycle dysregulation in oral cancer. *Crit Rev Oral Biol Med* 13: 51-61, 2002.
3. Nevins JR: E2F: a link between the Rb tumor suppressor protein and viral oncoproteins. *Science* 258: 424-429, 1992.
4. Loughran O, Owens D, Gallimore PH, *et al*: Association of CDKN2A/p16INK4a with human head and neck keratinocyte replicative senescence: relationship of dysfunction to immortality and neoplasia. *Oncogene* 13: 561-568, 1996.
5. Papadimitrakopoulo V, Izzo J, Lippman SM, *et al*: Frequent inactivation of p16INK4a in oral premalignant lesions. *Oncogene* 14: 1799-1803, 1997.
6. Rocco JW, Li D, Liggett WH, *et al*: p16INK4A adenovirus-mediated gene therapy for human head and neck squamous cell cancer. *Clin Cancer Res* 4: 1697-1704, 1998.



SPANDIDOS PUBLICATIONS: rmann S, Hinds PW and Munger K: Re-expression of

- novous p16ink4a in oral squamous cell carcinoma lines by 5-aza-2'-deoxycytidine treatment induces a senescence-like state. *Oncogene* 17: 3445-3453, 1998.
8. Chen Q, Lue G, Li B and Samaranyake LP: Expression of p16 and CDK4 in oral premalignant lesions and oral squamous cell carcinomas: a semi-quantitative immunohistochemical study. *J Oral Pathol Med* 28: 158-164, 1999.
 9. Bova RJ, Quinn DI, Nankervis JS, *et al*: Cyclin D1 and p16INK4A expression predict reduced survival in carcinoma of the anterior tongue. *Clin Cancer Res* 5: 2810-2819, 1999.
 10. Danahey DG, Tobin EJ, Schuller DE, Bier-Laning CM, Webhorst CM and Lang JC: p16 mutation frequency and clinical correlation in head and neck cancer. *Acta Otolaryngol* 119: 285-288, 1999.
 11. Weinberger PM, Yu Z, Haffty BG, *et al*: Prognosis significance of p16 protein levels in oropharyngeal squamous cell cancer. *Clin Cancer Res* 10: 5684-5691, 2004.
 12. Gonzalez-Moles MA, Esteban F, Bravo-Perez JJ, *et al*: Adhesion molecule CD44 expression in non-tumor epithelium adjacent to laryngeal cancer. *Onkologie* 29: 9-13, 2006.
 13. Chang KW, Lin SC, Kwan PC and Wong YK: Association of aberrant p53 and p21waf1/cip1(WAF1) immunoreactivity with the outcome of oral verrucous leukoplakia in Taiwan. *J Oral Pathol Med* 29: 56-62, 2000.
 14. Frank JL, Bur ME, Garb JL, Kay S, Ware JL, Sismanis A, *et al*: p53 tumor suppressor oncogene expression in squamous cell carcinoma of the hypopharynx. *Cancer* 73: 181-186, 1994.
 15. Agarwal S, Mathur M, Shukla NK and Ralhan R: Expression of cyclin dependent kinase inhibitor p21waf1/cip1waf1/cip1 in premalignant and malignant oral lesions: relationship with p53 status. *Oral Oncol* 34: 353-360, 1998.
 16. Kudo Y, Takata T, Ogawa I, Sato S and Nikai H: Expression of p53 and p21waf1/cip1/CIP1/WAF1 proteins in oral epithelial dysplasias and squamous cell carcinomas. *Oncol Rep* 6: 539-545, 1999.
 17. Gonzalez-Moles MA, Ruiz-Avila I, Fernandez-Martinez JA, *et al*: P21WAF1/CIP1 protein and tongue cancer prognosis. *Anticancer Res* 24: 3225-3232, 2004.
 18. Yuen PW, Chow V, Choy J, Lam KY, Ho WK and Wei WI: The clinicopathologic significance of p53 and p21waf1/cip1 expression in the surgical management of lingual squamous cell carcinoma. *Am J Clin Pathol* 116: 240-245, 2001.
 19. Xie X, Clausen OP and Boysen M: Prognostic significance of p21waf1/cip1/WAF1/CIP1 expression in tongue squamous cell carcinomas. *Arch Otolaryngol Head Neck Surg* 128: 897-902, 2002.
 20. Spandidos DA, Lamothe A and Field JK: Multiple transcriptional activation of cellular oncogenes in human head and neck solid tumours. *Anticancer Res* 5: 221-224, 1985.
 21. Pande P, Soni S, Kaur J, *et al*: Prognostic factors in betel and tobacco related oral cancer. *Oral Oncol* 38: 491-499, 2000.
 22. Tamemoto Y, Osaki T, Yoneda K, Yamamoto T, Ueta E and Kimura T: Expression of p53 and p21waf1/cip1 proteins in oral squamous cell carcinoma: correlation with lymph node metastasis and response to chemoradiotherapy. *Pathol Res Pract* 194: 821-830, 1998.
 23. Kapranos N, Stathopoulos GP, Manolopoulos L, *et al*: p53, p21waf1/cip1 and p27 protein expression in head and neck cancer and their prognostic value. *Anticancer Res* 21: 521-528, 2001.
 24. Tsuji T, Sasaki K and Shinozaki F: An expression of squamous cell carcinoma-related antigen in oral cancers. *Int J Oral Maxillofac Surg* 18: 241-243, 1989.
 25. Bryne M: Is the invasive front of an oral carcinoma the most important area for prognostication? *Oral Dis* 4: 70-77, 1998.
 26. Mori S, Nose M, Morikawa H, *et al*: A novel evaluation system of metastatic potential of oral squamous cell carcinoma according to the histopathological and histochemical grading. *Oral Oncol* 34: 549-557, 1998.
 27. Borland G, Ross JA and Guy K: Forms and functions of CD44. *Immunology* 93: 139-148, 1998.
 28. Mackay CR, Terpe HJ, Stauder R, Marston WL, Stark H and Gunthert U: Expression and modulation of CD44 variant isoforms in humans. *J Cell Biol* 124: 71-82, 1994.
 29. Gonzalez-Moles MA, Bravo M, Ruiz-Avila I, Esteban F, Bascones-Martinez A and Gonzalez-Moles S: Adhesion molecule CD44 expression in non-tumour epithelium adjacent to tongue cancer. *Oral Oncol* 40: 281-286, 2004.
 30. Esteban F, Bravo JJ, Gonzalez-Moles MA, Ruiz-Avila I, Bravo M and Gil-Montoya JA: Adhesion molecule CD44 as a prognosis factor in laryngeal cancer. *Anticancer Res* 25: 1115-1122, 2005.
 31. Spiessl B: International union against cancer. In: *TNM Atlas Illustrated Guide to the TNM, pTNM Classification of Malignant Tumors*. 3rd edition, 2nd rev. Springer-Verlag, Berlin, New York, 1992.
 32. Gonzalez-Moles MA, Esteban F, Rodriguez-Archilla A, Ruiz-Avila I and Gonzalez-Moles S: Importance of tumour thickness measurement in prognosis of tongue cancer. *Oral Oncol* 38: 394-397, 2002.
 33. Stoll C, Baretton G, Soost F, Terpe, Domide P and Lohrs U: Prognostic importance of the expression of CD44 splice variants in oral squamous cell carcinomas. *Oral Oncol* 35: 484-489, 1999.
 34. Hirvikoski P, Tammi R, Kumpulainen E, *et al*: Irregular expression of hyaluronan and its CD44 receptor is associated with metastatic phenotype in laryngeal squamous cell carcinoma. *Virchows Arch* 434: 37-44, 1999.
 35. Kanke M, Fujii M, Kameyama K, *et al*: Role of CD44 variant exon 6 in invasion of head and neck squamous cell carcinoma. *Arch Otolaryngol Head Neck Surg* 126: 1217-1223, 2000.
 36. Fonseca I, Pereira T, Rosa-Santos J and Soares J: Expression of CD44 isoforms in squamous cell carcinoma of the border of the tongue: a correlation with histological grade, pattern of stromal invasion, and cell differentiation. *J Surg Oncol* 76: 115-120, 2001.
 37. Sato S, Miyauchi M, Takekoshi T, *et al*: Reduced expression of CD44 variant 9 is related to lymph node metastasis and poor survival in squamous cell carcinoma of tongue. *Oral Oncol* 36: 545-549, 2000.
 38. Rothman KJ and Greenland S: *Modern Epidemiology*. 2nd edition. Lippincott-Raven, Boston, 1997.
 39. Sun GW, Shook TL and Kay GL: Inappropriate use of bivariable analysis to screen risk factors for use in multivariate analysis. *J Clin Epidemiol* 49: 907-916, 1996.
 40. Barnes L, Eveson JW, Reichart P and Sidransky D (eds): *Pathology and Genetics. Head and neck tumours*. In: *World Health Organization Classification of Tumours*. IARC Press, Lyon, 2005.
 41. Sato S, Miyauchi M, Kato M, *et al*: Upregulated CD44v9 expression inhibits the invasion of oral squamous cell carcinoma cells. *Pathobiology* 71: 171-175, 2004.
 42. Sato S, Miyauchi M, Ogawa I, *et al*: Inhibition of CD44v9 upregulates the invasion ability of oral squamous cell carcinoma cells. *Oral Oncol* 39: 27-30, 2003.
 43. Bankfalvi A, Krassort M, Buchwalow IB, Vegh A, Felszeghy E and Piffko J: Gains and losses of adhesion molecules (CD44, E-cadherin, and beta-catenin) during oral carcinogenesis and tumour progression. *J Pathol* 198: 343-351, 2002.
 44. Ogawa A, Fukuta Y, Nakajima T, *et al*: Treatment results of oral verrucous carcinoma and its biological behavior. *Oral Oncol* 40: 793-797, 2004.
 45. Yuen PW, Man M, Lam KY and Kwong YL: Clinicopathological significance of p16 gene expression in the surgical treatment of head and neck squamous cell carcinomas. *J Clin Pathol* 55: 58-60, 2002.
 46. Geisler SA, Olshan AF, Weissler MC, *et al*: p16 and p53 protein expression as prognostic indicators of survival and disease recurrence from head and neck cancer. *Clin Cancer Res* 8: 3445-3453, 2002.
 47. Chin D, Boyle GM, Williams RM, *et al*: Novel markers for poor prognosis in head and neck cancer. *Int J Cancer* 113: 789-797, 2005.
 48. Taylor D, Koch WM, Zahurak M, Shah K, Sidransky D and Westra WH: Immunohistochemical detection of p53 protein accumulation in head and neck cancer: correlation with p53 gene alterations. *Hum Pathol* 30: 1221-1225, 1999.
 49. Muirhead DM, Hoffman HT and Robinson RA: Correlation of clinicopathologic features with immunohistochemical expression of cell cycle regulatory proteins p16 and Rb: Distinct association with keratinization and differentiation in oral cavity squamous cell carcinoma. *J Clin Pathol* 59: 711-715, 2006.
 50. Soni S, Kaur J, Kumar A, *et al*: Alterations of rb pathway components are frequent events in patients with oral epithelial dysplasia and predict clinical outcome in patients with squamous cell carcinoma. *Oncology* 68: 314-325, 2005.
 51. Ralhan R, Chakravarti N, Kaur J, *et al*: Clinical significance of altered expression of retinoid receptors in oral precancerous and cancerous lesions: relationship with cell cycle regulators. *Int J Cancer* 118: 1077-1089, 2006.

52. Gonzalez-Moles MA, Rodriguez-Archilla A, Ruiz-Avila I, Martinez AB, Morales-Garcia P and Gonzalez-Moles S: p16 expression in squamous carcinomas of the tongue. *Onkologie* 25: 433-436, 2002.
53. Klusmann JP, Gultekin E, Weissenborn SJ, *et al*: Expression of p16 protein identifies a distinct entity of tonsillar carcinomas associated with human papillomavirus. *Am J Pathol* 162: 747-753, 2003.
54. Gonzalez-Moles MA, Bravo M, Ruiz-Avila I, Esteban F, *et al*: Adhesion molecule CD44 as a prognostic factor in tongue cancer. *Anticancer Res* 23: 5197-5102, 2003.
55. Spafford MF, Koeppe J, Pan Z, Archer PG, Meyers AD and Franklin WA: Correlation of tumor markers p53, bcl-2, CD34, CD44H, CD44v6, and Ki-67 with survival and metastasis in laryngeal squamous cell carcinoma. *Arch Otolaryngol Head Neck Surg* 122: 627-632, 1996.
56. Braakhuis B, Tabor M, Leemans CR, van der Waal I, Snow GB and Brakenhoff RH: Second primary tumors and field cancerization in oral and oropharyngeal cancer: molecular techniques provide new insights and definitions. *Head Neck* 24: 198-206, 2002.
57. Califano J, van der Riet P, Westra W, *et al*: Genetic progression model for head and neck cancer: Implications for field cancerization. *Cancer Res* 56: 2488-2492, 1996.
58. Tabor MP, Brakenhoff RH, van Houten VMM, *et al*: Persistence of genetically altered fields in head and neck cancer patients: biological and clinical implications. *Clin Cancer Res* 7: 1523-1532, 2001.