

Clinical characteristics of small cell carcinoma of the breast

NORIAKI SADANAGA^{1,2}, SATOKO OKADA¹, SATOKO SHIOTANI¹, MASARU MORITA¹, YOSHIHIRO KAKEJI¹,
KAORU KITAMURA², SADAFUMI TAMIYA³, KEIZO SUGIMACHI² and YOSHIHIKO MAEHARA¹

Departments of ¹Surgery and Science, and ³Anatomic Pathology, Pathological Sciences, Graduate School of Medical Sciences, Kyushu University; ²Department of Surgery, Kyushu Central Hospital, Fukuoka, Japan

Received September 21, 2007; Accepted November 20, 2007

Abstract. Primary small cell carcinoma of the breast is a rare tumor of which less than 40 cases have been reported in the literature. Because of its rarity, its biological and clinical characteristics are still not fully understood and, to date, no standard therapy has been developed. Here, we present a case and a review of the literature regarding this cancer, focusing on clinicopathological findings and treatment. Primary small cell carcinoma of the breast differs from more common types of breast cancer in its biological features. It is anticipated that an improved understanding of the clinical characteristics of this tumor will result in the development of new therapeutic modalities, which would improve its prognosis.

Introduction

The extrapulmonary occurrence of small cell carcinoma was reported only recently (1). Primary small cell carcinoma of the breast was first reported by Wade *et al* in 1983 (2). An uncommon neoplasm, less than 40 cases of it have been reported in the literature, and neither its characteristics nor a standard course of therapy have been clearly defined (3-21). In the present report, we describe a case we treated and review and discuss the literature on this tumor, with a focus on its clinical characteristics and treatment.

Case report

A 33-year-old premenopausal Japanese woman presented with a right breast lump. Clinical examination revealed two firm mobile masses (4.0 x 3.5 cm and 2.5 x 2.0 cm) in the upper outer quadrant of the right breast. A contrast-enhanced MRI of her breast showed several enhanced masses in the right upper outer and central quadrants (Fig. 1). A core needle biopsy was

performed and the tumor was diagnosed as an invasive carcinoma. A right total mastectomy with axillary lymph nodes dissection (levels I-III) was performed. The pathological diagnosis was of small cell carcinoma. The tumor was composed of fairly uniform small dark cells disposed in nests and trabecular patterns, separated by bands of fibrous tissue. The cells had a high nucleocytoplasmic ratio, small hyperchromatic nuclei with inconspicuous nucleoli, scanty cytoplasm and poorly-defined cytoplasmic borders (Fig. 2). An immunohistochemical study showed that both estrogen (ER) and progesterone receptors (PgR) were negative, as was HER2 expression. Neuron-specific enolase (NSE) gave a positive reaction, and chromogranin and synaptophysin a negative one. No lymph node metastasis was found (0/41). The patient received four courses of epirubicin (60 mg/m²) and cyclophosphamide (600 mg/m²) as postoperative adjuvant chemotherapy. Six months after surgery, MRI and an enhanced CT scan showed right parasternal lymph node recurrence (1.5 x 1.0 cm). The patient was treated with radiation (50 Gy) to the right chest wall, including the parasternal lymph nodes. The swollen lymph nodes decreased in size after radiation therapy and the patient is currently alive at 60 months after surgery.

Discussion

Primary small cell carcinoma of the breast is a rare tumor. A review of its clinicopathological characteristics in previous reports is summarized in Table I (2-21). Women were affected in all cases but one (3), and the reported age of incidence was 33-75 years (average, 54.7). Tumor size ranged from 1.0 to 18 cm (mean, 4.4 cm). Although the frequency of vascular invasion and lymph node metastasis was, respectively, about 30 and 40% in the common phenotype of invasive ductal carcinoma, 71% (10/14) of patients had vascular invasion and 59% (19/32) axillary lymph node metastasis. Intraductal lesions were seen in 61% (19/31) of the tumors. The presence of an *in situ* component was a useful, but not indispensable, discovery for the diagnosis of primary mammary tumors (4,10).

Table II summarizes our review of the immunohistochemical studies of previous reports. Regarding hormonal receptor findings, the positive ratio of ER was 27% (9/33) and of PgR 33% (9/27). Her2 overexpression was found in only 4.8% (1/21) of the reported cases. In general, the frequency of ER, PgR and HER2 overexpression was,

Correspondence to: Dr Noriaki Sadanaga, Department of Surgery and Science, Graduate School of Medical Sciences, Kyushu University, Fukuoka 812-8582, Japan
E-mail: nsadanag@surg2.med.kyushu-u.ac.jp

Key words: breast cancer, small cell carcinoma, clinicopathological findings, treatment

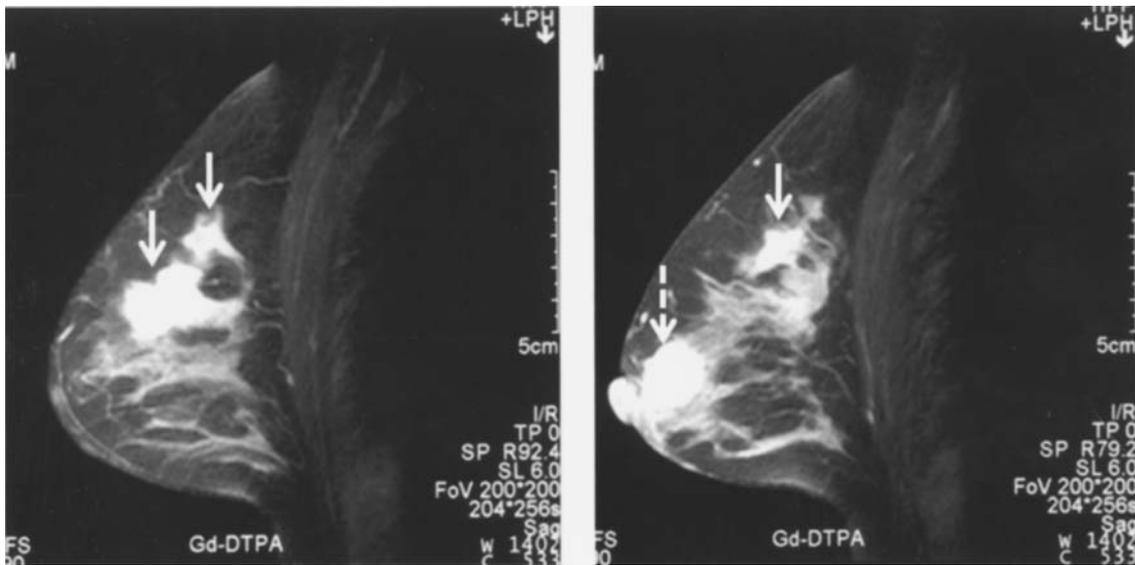

Figure 1. Contrast-enhanced MRI of the patient's breast. There were several enhanced masses in the right upper outer (solid arrow) and central (dotted arrow) quadrants.

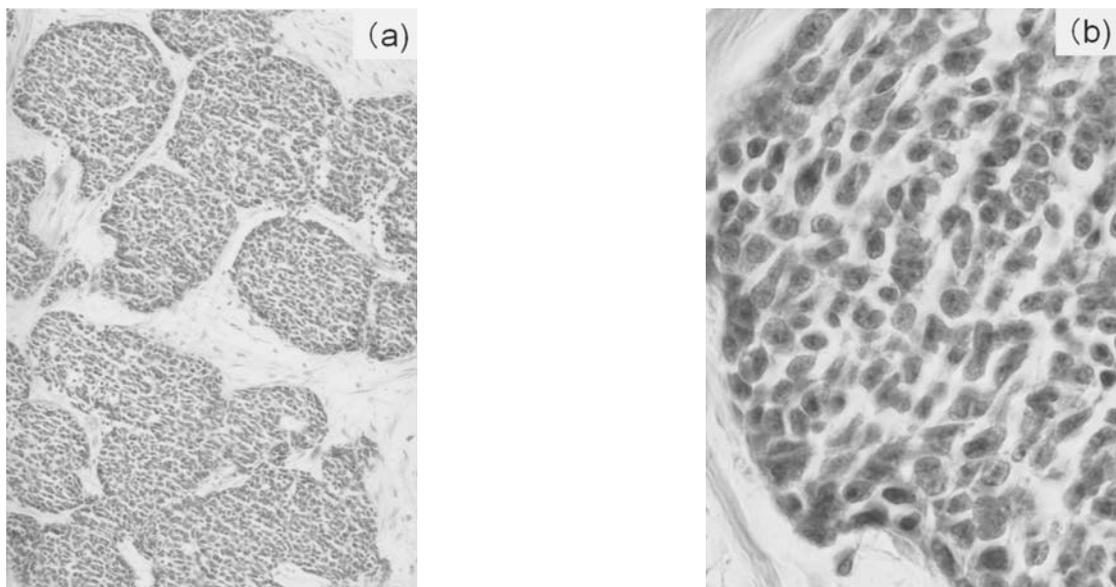

Figure 2. Small cell carcinoma of the breast. (a) Fairly uniform small dark cells disposed in nests and trabecular patterns separated by bands of fibrous tissue (x40). (b) Tumor cells have a high nucleocytoplasmic ratio, small hyperchromatic nuclei with inconspicuous nucleoli, scanty cytoplasm, and poorly defined cytoplasmic borders (x100).

Table I. Summary of clinicopathological findings in previously reported¹ primary small cell carcinoma of the breast.

Clinicopathological characteristics	Value
Gender (male/female)	1/36
Mean age (years)	54.7±10.3
Mean size (cm)	4.4±3.7
No./total no. lymph node metastasis (%)	19/32 (59.3)
No./total no. vascular invasion (%)	10/14 (71.4)
No./total no. intraductal lesion (%)	19/31 (61.3)

¹References 2-21.

Table II. Summary of immunohistochemical studies in previously reported¹ primary small cell carcinoma of the breast.

Immunohistochemical staining	No./total no. (%)
ER	9/33 (27.3)
PgR	9/27 (33.3)
HER2	1/21 (4.8)
NSE	30/34 (88.2)
Chromogranin	17/31 (54.8)
Synaptophysin	18/30 (60.0)

¹References 2-21.


  SPANDIDOS Summary of treatment and prognosis in previously reported primary small cell carcinoma of the breast.

Case	Author/(Refs.)	Year	TNM	Primary treatment	Site of recurrence	Additional treatment	Prognosis
1	Wade <i>et al</i> (2)	1983	T4N1M1	Bt/Ch (CDV)	Axillar LN, liver bone	VP-16, R	DOD 9M
2	Jundt <i>et al</i> (3)	1984	TxN1MX	R/Ch	Axillar LN, hepatic porta LN, bone	R/Ch	DOD 14M
3	Pappoti <i>et al</i> (4)	1992	T1N0M0	Bt	-	-	NED 44M
4	Pappoti <i>et al</i> (4)	1992	T2N1M0	Bt/R	Several organs	-	DOD 15M
5	Pappoti <i>et al</i> (4)	1992	T2N1M0	Bt/Ch (streptozotocin)	Liver, brain skin, lung	Ch (CMF)/R40Gy	DOD 14M
6	Pappoti <i>et al</i> (4)	1992	T3N1MX	Bt/tamoxifen	-	-	DOC 9M
7	Francois <i>et al</i> (5)	1995	T2N0M0	Bt/R	Subclavicular, inner mammary LN, lung	Ch (doxorubicin, cyclophosphamide, VP-16)	DOC 21M
8	Chua <i>et al</i> (6)	1997	T1NXM0	Bp	-	-	Not described
9	Fukunaga and Ushigome (7)	1998	T3N1M0	Bt	-	-	NED 48M
10	Sebenik <i>et al</i> (8)	1998	T4N0M0	Ch (VP16/CDDP), Bp/Rt	-	-	NED 33M
11	Samli <i>et al</i> (9)	2000	T4N1M0	Ch (FEC), Bt/R60Gy, Ch (VP16/CDDP, FEC)	Contralateral subclavicular LN	Not described	AWD 9M
12	Yamasaki <i>et al</i> (10)	2000	T2N0M0	Ch (CMF)	-	-	NED 16M
13	Shin <i>et al</i> (11)	2000	T1NXM0	Bp/R	-	-	NED 30M
14	Shin <i>et al</i> (11)	2000	T1N0M0	Bp/Ch/R	-	-	NED 27M
15	Shin <i>et al</i> (11)	2000	T2N1M0	Bt/Ch	Liver	Not described	AWD 11M
16	Shin <i>et al</i> (11)	2000	T2N1M0	Bp/Ch/R, tamoxifen	-	-	NED 35M
17	Shin <i>et al</i> (11)	2000	T1N0M0	Bp/R	-	-	NED 25M
18	Shin <i>et al</i> (11)	2000	T2N1M0	Bt/Ch	-	-	NED 10M
19	Shin <i>et al</i> (11)	2000	T2N1M0	Ch/Bt/Ch, tamoxifen	Bone	Not described	AWD 32M
20	Shin <i>et al</i> (11)	2000	T1N0M0	Bp/Ch	-	-	NED 10M
21	Shin <i>et al</i> (11)	2000	T2N1M0	Bp/Ch/R	-	-	NED 3M
22	Shin <i>et al</i> (11)	2000	T1N1M0	Bt	-	-	Not described
23	Salmo and Connolly (12)	2001	T2N0M0	Bp/Ch (VP16/CDDP), R	-	-	NED 9M
24	Hoang <i>et al</i> (13)	2001	T3NXMX	Not described	Not described	Not described	Not described
25	Hoang <i>et al</i> (13)	2001	T3NXMX	Unknown	Unknown	Unknown	Not described
26	Sridhar <i>et al</i> (14)	2004	T1N1M0	Bp/Ch (doxorubicin/ CDDP), R	-	-	NED 18M
27	Jochems and Tjalma (15)	2004	T2N0M0	Bt/tamoxifen	-	-	NED 12M
28	Yamamoto <i>et al</i> (16)	2004	T3N2M0	Surgery	-	-	NED 34M

Table III. Continued.

Case	Author/(Refs.)	Year	TNM	Primary treatment	Site of recurrence	Additional treatment	Prognosis
29	Yamamoto <i>et al</i> (16)	2004	T2N1M0	Surgery/Ch (CMF), tamoxifen, tremifene	-	-	NED 43M
30	Bergman <i>et al</i> (17)	2004	T2N1M0	Bt	Not described	Not described	Unknown
31	Mariscal <i>et al</i> (18)	2004	T3N1M0	Ch (CDDP/VP-16), Bp	-	-	NED 6M
32	Bigotti <i>et al</i> (19)	2004	T4N1M0	Ch, Bt	Skin, CNS	Not described	DOD 14M
33	Adegbola <i>et al</i> (20)	2005	T1N0M0	Bp/Ch (VP16/CDDP), R	-	-	NED 48M
34	Adegbola <i>et al</i> (20)	2005	T1N0M0	Bp, Ch (VP16/CDDP), R	Unknown	Unknown	DOD 20M
35	Adegbola <i>et al</i> (20)	2005	T1N1M0	Bp, Ch (VP16/CDDP), R	Lung	Not described	AWD 6M
36	Cabibi <i>et al</i> (21)	2005	T2N0M0	Bp, Ch, R	-	-	Unknown
37	Present study	-	T2N0M0	Bt/Ch (epirubicine, cyclophosphamide)	Parasternal LN	R (50 Gy)	NED 60M

Bt, total mastectomy; Bp, partial mastectomy; Ch, chemotherapy; R, radiotherapy; VP-16, etoposide; CDV, cyclophosphamide, doxorubicin, vincristine; CMF, cyclophosphamide, methotrexate, 5-fluorouracil; FEC, 5-fluorouracil, epirubicine, cyclophosphamide; LN, lymph node; CNS, central nerve system; DOD, died of disease; DOC, died of other cause; NED, no evidence of disease; AWD, alive with disease; M, months.

respectively, 60-70%, 50-60% and 20-30% in the common phenotype of invasive ductal carcinoma (22,23). Regarding the immunoreactivity of the neuroendocrine markers, the positive ratio of NSE, chromogranin and synaptophysin was 88% (30/34), 55% (17/31), and 60% (18/30), respectively. Diagnosis of these tumors was based on characteristic morphology, displayed by routine haematoxylin and eosin staining. It was found that the negative expression of neuroendocrine markers should not be used as an exclusion criterion (24). However, the presence of positive neuroendocrine markers strongly supports a positive diagnosis (11).

Due to their rarity, a standard course of therapy for primary small cell carcinoma of the breast has yet to be established (11). Although it seems logical that treatment of these tumors should be similar to that used for their pulmonary counterparts, most patients have been treated as standard cases of adenocarcinoma of the breast (Table III). The main treatment modalities are surgery, chemotherapy and irradiation. Regarding the chemotherapeutic regimens employed in the literature, standard chemotherapy for the treatment of adenocarcinoma of the breast, such as anthracycline (doxorubicin or epirubicine) combination regimen and CMF (cyclophosphamide, methotrexate, 5-fluorouracil), was performed in 6 cases. In 5 cases, tamoxifen was also used. CDDP and etoposide (VP-16), which are often used for pulmonary small cell carcinoma, were administered to 6 patients. Recent studies have suggested that irinotecan (CPT-11) is a key drug in the treatment of pulmonary small cell carcinoma. In fact, a combination of

CPT-11 and CDDP has been shown to be effective not only on pulmonary small cell carcinoma, but also on extrapulmonary small cell carcinoma such as esophageal small cell carcinoma (25). This suggests that the CPT-11 and CDDP combination may prove to be an effective treatment for small cell carcinoma of the breast.

In the literature, disease recurrence was reported in 10 cases. These recurrent tumors were located in the lymph node alone in 2 cases, the distant organs in 5 cases, and in the lymph nodes and distant organs in 3 cases. According to previous reports, treatment of recurrent sites was uniformly unsuccessful (2,3,5,7). In the present report, the patient received a mastectomy and was administered postoperative adjuvant chemotherapy. In addition, radiotherapy was administered due to recurrence in the parasternal lymph nodes. As the recurrent site was localized, radiotherapy was effective for disease control and recurrence of the cancer has not been seen to date.

It has generally been thought that the prognosis for these tumors is equally as poor as it is for their counterparts in the lung (1,3,7). However, recent reports (10,20), our case included, suggest that the prognosis would be better if such tumors were detected earlier, and that a combination therapy including surgery, chemotherapy and radiation may improve survival time. It is also expected that an improved understanding of the clinical characteristics of the tumor will result in the development of new therapeutic modalities, which would presumably improve patient outcome.

We thank Brian T. Quinn for his critical comments on the manuscript.

References

- Ibrahim NB, Briggs JC and Corbishley CM: Extrapulmonary oat cell carcinoma. *Cancer* 54: 1645-1661, 1984.
- Wade PM Jr, Mills SE, Read M, *et al*: Small cell neuroendocrine (oat cell) carcinoma of the breast. *Cancer* 52: 121-125, 1983.
- Jundt G, Schulz A, Heitz PU, *et al*: Small cell neuroendocrine (oat cell) carcinoma of the male breast. Immunocytochemical and ultrastructural investigations. *Virchows Arch A Pathol Anat Histopathol* 404: 213-221, 1984.
- Papotti M, Gherardi G, Eusebi V, *et al*: Primary oat cell (neuroendocrine) carcinoma of the breast. Report of four cases. *Virchows Arch A Pathol Anat Histopathol* 420: 103-108, 1992.
- Francois A, Chatikhine VA, Chevallier B, *et al*: Neuroendocrine primary small cell carcinoma of the breast. Report of a case and review of the literature. *Am J Clin Oncol* 18: 133-138, 1995.
- Chua RS, Torno RB and Vuletin JC: Fine needle aspiration cytology of small cell neuroendocrine carcinoma of the breast. A case report. *Acta Cytol* 41: 1341-1344, 1997.
- Fukunaga M and Ushigome S: Small cell (oat cell) carcinoma of the breast. *Pathol Int* 48: 744-748, 1998.
- Sebenik M, Nair SG and Hamati HF: Primary small cell anaplastic carcinoma of the breast diagnosed by fine needle aspiration cytology: a case report. *Acta Cytol* 42: 1199-1203, 1998.
- Samli B, Celik S, Evrensel T, *et al*: Primary neuroendocrine small cell carcinoma of the breast. *Arch Pathol Lab Med* 124: 296-298, 2000.
- Yamasaki T, Shimazaki H, Aida S, *et al*: Primary small cell (oat cell) carcinoma of the breast: report of a case and review of the literature. *Pathol Int* 50: 914-918, 2000.
- Shin SJ, De Lellis RA, Ying L, *et al*: Small cell carcinoma of the breast: a clinicopathologic and immunohistochemical study of nine patients. *Am J Surg Pathol* 24: 1231-1238, 2000.
- Salmo EN and Connolly CE: Primary small cell carcinomas of the breast: report of a case and review of the literature. *Histo-pathology* 38: 277-278, 2001.
- Hoang MP, Maitra A, Gazdar AF and Albores-Saavedra J: Primary mammary small-cell carcinoma: a molecular analysis of 2 cases. *Hum Pathol* 32: 753-757, 2001.
- Sridhar P, Matey P and Aluwihare N: Primary carcinoma of breast with small-cell differentiation. *Breast* 13: 149-151, 2004.
- Jochems L and Tjalma WA: Primary small cell neuroendocrine tumour of the breast. *Eur J Obstet Gynecol Reprod Biol* 115: 231-233, 2004.
- Yamamoto J, Ohshima K, Nabeshima K, *et al*: Comparative study of primary mammary small cell carcinoma, carcinoma with endocrine features and invasive ductal carcinoma. *Oncol Rep* 11: 825-831, 2004.
- Bergman S, Hoda SA, Geisinger KR, *et al*: E-cadherin-negative primary small cell carcinoma of the breast. Report of a case and review of the literature. *Am J Clin Pathol* 121: 117-121, 2004.
- Mariscal A, Balliu E, Diaz R, *et al*: Primary oat cell carcinoma of the breast: imaging features. *AJR Am J Roentgenol* 183: 1169-1171, 2004.
- Bigotti G, Coli A, Butti A, *et al*: Primary small cell neuroendocrine carcinoma of the breast. *J Exp Clin Cancer Res* 23: 691-696, 2004.
- Adegbola T, Connolly CE and Mortimer G: Small cell neuroendocrine carcinoma of the breast: a report of three cases and review of the literature. *J Clin Pathol* 58: 775-778, 2005.
- Cabibi D, Cipolla C, Maria Florena A, *et al*: Solid variant of mammary 'adenoid cystic carcinoma with basaloid features' merging with 'small cell carcinoma'. *Pathol Res Pract* 201: 705-711, 2005.
- Rhodes A, Jasani B, Balaton AJ, *et al*: Frequency of oestrogen and progesterone receptor positivity by immunohistochemical analysis in 7016 breast carcinomas: correlation with patient age, assay sensitivity, threshold value, and mammographic screening. *J Clin Pathol* 53: 688-696, 2000.
- Press MF, Sauter G, Bernstein L, *et al*: Diagnostic evaluation of HER-2 as a molecular target: an assessment of accuracy and reproducibility of laboratory testing in large, prospective, randomized clinical trials. *Clin Cancer Res* 11: 6607, 2005.
- Guinee DG Jr, Fishback NF, Koss MN, *et al*: The spectrum of immunohistochemical staining of small-cell lung carcinoma in specimens from transbronchial and open-lung biopsies. *Am J Clin Pathol* 102: 406-414, 1994.
- Endo K, Kohnoe S, Toh Y, *et al*: A case of esophageal small cell carcinoma with multiple liver metastases responding to chemotherapy with irinotecan plus cisplatin. *J Exp Clin Cancer Res* 24: 647-650, 2005.