

Nuclear translocation of glutathione transferase omega is a progression marker in Barrett's esophagus

SIMONA PIAGGI¹, SANTINO MARCHI², EUGENIO CIANCIA³, NICOLA DEBORTOLI²,
ALESSANDRA LAZZAROTTI¹, MICHELA SAVIOZZI¹, CHIARA RAGGI¹, VANNA FIERABRACCI¹,
ATHANASE VISVIKIS⁴, HANNE C. BISGAARD⁵, ALESSANDRO F. CASINI¹ and ALDO PAOLICCHI¹

¹Dipartimento di Patologia Sperimentale, Biotechnologie Mediche, Infettivologia ed Epidemiologia, Sezione di Patologia Generale, ²Dipartimento di Medicina Interna, Università di Pisa; ³Azienda Ospedaliera Universitaria Pisana, Pisa, Italy; ⁴Centre du Médicament, Université Henri Poincaré, Nancy, France; ⁵Department of Medical Biochemistry and Genetics, The Panum Institute, University of Copenhagen, Copenhagen, Denmark

Received June 2, 2008; Accepted September 9, 2008

DOI: 10.3892/or_00000219

Abstract. Barrett's esophagus (BE) represents a major risk factor for esophageal adenocarcinoma (AC). For this reason, patients with BE are subjected to a systematic endoscopic surveillance to detect initial evolution towards non-invasive neoplasia (NiN) and cancer, that eventually occurs only in a small fraction of BE patients. This study was aimed to investigate the possible role of glutathione-S-transferase-omega 1 (GSTO1), a recently discovered member of the glutathione-S-transferase family, as a progression marker in the Barrett's disease in order to improve the diagnosis of NiN in BE and to understand the mechanisms of the progression from BE to AC. We investigated the expression and subcellular localization of GSTO1 in biopsies from patients with BE and in human cancer cell lines subjected to heath shock treatment. A selective nuclear localisation of GSTO1 was found in 16/16 biopsies with low- or high-grade NiN, while it appeared in only 4/22 BE biopsies without signs of NiN ($P < 0.0001$). Among biopsies of BE without NiN, diffuse (nuclear and cytoplasmic) staining was found in 5/22 cases, while selective cytoplasmic localisation was found in 13/22. The 6 cases with indefinite grade of NiN were equally divided between nuclear, cytoplasmic and diffuse staining (2 each, respectively). Experiments *in vitro*

showed that in human HeLa cancer cells, GSTO1 translocates into the nucleus as a consequence of heath shock. These findings suggested that the nuclear translocation of glutathione-S-transferase-omega 1 could be involved in the stress response of human cells playing a role in the cancer progression of Barrett's esophagus. Its immunohistochemical detection could represent a useful tool in the grading of Barrett's disease.

Introduction

Barrett's esophagus (BE), i.e., the presence of intestinal metaplasia and goblet cells in biopsies from lower esophagus, is observed in 5-15% of individuals with chronic gastro-esophageal reflux disease (1,2), and represents the main risk factor for adenocarcinoma (AC) of the esophagus (3,4) AC of the esophagus may develop through stages from metaplasia to increasing grade of non-invasive neoplasia (NiN) (low- and high-grade NiN) (5).

The mechanisms leading to the substitution of squamous epithelium by specialized intestinal epithelium are poorly understood, but it is commonly accepted that Barrett esophagus follows the insufficiency of defence mechanisms of the esophageal mucosa (luminal secretion of mucus, bicarbonate, growth factors, etc.) to cope with repeated mucosal injury (3). Hydrogen ion, pepsin, trypsin and bile acids invade the esophageal mucosa as a consequence of gastresophageal reflux, and are thought to act synergistically to harm the epithelium of the lower part of the esophagus to determine the intestinal metaplasia (6).

The same agents that cause metaplasia are thought to act synergistically with carcinogens to cause cancer progression that leads to NiN and overt adenocarcinoma of the esophagus (6). Factors determining the survival of proliferating cells and their ability to withstand the hostile environment of the Barrett esophagus are thus likely to play a crucial role in esophageal carcinogenesis.

Recently, a novel family of proteins has been described in mammals, characterized by a series of distinctive features: due to structural similarities with glutathione transferases

Correspondence to: Dr Simona Piaggi, Dipartimento di Patologia Sperimentale, BMIE, Sezione Patologia Generale, via Roma 55, Pisa, Italy
E-mail: s.piaggi@med.unipi.it

Abbreviations: BE, Barrett's esophagus; AC, adenocarcinoma; NiN, non-invasive neoplasia; LG-NiN, low-grade NiN; HG-NiN, high-grade NiN; GSTO, glutathione-S-transferase-omega; GERD, gastroesophageal reflux disease; Hp, *Helicobacter pylori*

Key words: glutathione transferase, Barrett's esophagus

(GST), they have been included in a new family, termed GST-omega (GSTO) (7). Despite belonging to the GSTs superfamily these proteins lack any appreciable glutathione transferase activity, but show a series of properties that indicate them as stress response proteins potentially involved in cancer progression: indeed, besides localizing into the cell nucleus after thermal damage in rodents (8), they i) induce resistance against anticancer drugs and ionizing radiations (8); ii) reduce the oxidized form of vitamin C, dehydroascorbic acid, to the native form, ascorbic acid, thus involving them in the antioxidant defense mechanisms (7,9-12), iv) catalyse thioltransferase reaction (7,11) and may reduce protein disulfides, thus contributing to the recovery from oxidative challenge to proteins (13). Polymorphisms of the two GSTO genes found in humans (GSTO1, GSTO2) have been associated with the risk of hepatocellular carcinoma, cholangiocarcinoma, breast cancer and ovarian cancer (14-16).

The present study was aimed to ascertain whether human GSTO1 retains the stress response properties found in rodents (8), and whether the activation of the human GSTO1 stress response, i.e., its nuclear translocation might serve as a progression marker of BE towards NiN and adenocarcinoma.

Materials and methods

Patients with diagnosis of Barrett's esophagus were identified from a database of Department of Medical and Surgical Gastroenterology spanning of a 2-year period (2004-2005).

This approach was necessary to compare two consecutive groups with intestinal metaplasia, one without non-invasive neoplasia (NiN) (22 patients), and the other with different grade of NiN (22 patients). For the sake of comparison, two esophageal adenocarcinomas were also included in the study. Patients with previous history of Barrett's disease were excluded from the study.

Patient evaluation and bioptic procedures. All patients were evaluated with a detailed history before undergoing upper endoscopy: global health status, the presence or absence of typical or atypical GERD symptoms (predominant symptom) and previous drug consumption were investigated.

All endoscopies were performed by the same operator using standard diagnostic endoscopes. BE was defined as a detectable upward displacement of the squamo-columnar junction at endoscopy, confirmed by intestinal metaplasia with goblet cells at histology. Systematic 4-quadrant biopsy specimens at 2-cm intervals along the entire length of the Barrett's segment starting from the gastroesophageal junction were obtained with standard-size forceps. Agreement on the presence and extension of BE mucosa and the degree of esophagitis was obtained in all cases. The esophagitis, if present, was classified into four grades (A through D) according to Los Angeles Classification (3).

All patients underwent gastric biopsies from antrum, greater curvature (two), and lesser curvature (two) for assessment of *Helicobacter pylori* (Hp) status; additional targeted biopsies were taken from erosions, nodules or ulcers. The esophageal biopsies specimen on Barrett's metaplasia were considered for this study.

Histology. All specimens were fixed in 10% formalin, embedded in paraffin, and cut into serial 4- μ m-thick sections for hematoxylin-eosin, PAS-alcian blue (alcian blue at pH 2.5, 1% periodic acid and Schiff's reagent), Giemsa stain, and for immunohistochemical evaluation.

Immunohistochemistry. Immunohistochemical studies were performed on sections placed on positively charged glass slides; after deparaffinization, the tissue sections were rehydrated, blocked for endogenous peroxidase activity with 3% hydrogen peroxidase in methanol (10 min), and washed under running water for 5 min and transferred to phosphate-buffered saline. The sections were then blocked with 2% horse serum for 15 min. The slides were incubated for 30 min with a 1:1000 dilution of the primary rabbit anti-GSTO1 antibody. The sections were then incubated with the secondary antibody (Vectastain Elite ABC Kit, Vector Laboratories Inc., Burlington, CA) according to the manufacturer's instructions. The slides were washed with phosphate-buffered saline between incubations. The tissue sections were developed using aminoethyl carbazole as the chromogen and counterstained with hematoxylin. All immunohistochemical stains were evaluated for the presence, extent and location of GSTO expression.

Pathological evaluation of biopsies. All biopsies were evaluated by the same pathologist. Histological slices were re-evaluated in a blinded manner by the same pathologist to reduce the risk of intra-observer variability. According to Sampliner's criteria (4) BE was classified as the presence of specialized intestinal-type metaplasia with goblet cells. Non-invasive neoplasia (NiN) was evaluated using the criteria of Rydell (17) and classified in three different groups: negative, indefinite and positive. Low-grade NiN and high-grade NiN represent two different subsets of the positive group: LG-NiN is defined by the presence of nuclear atypia involving the mucosal surface, nuclear stratification in the base of crypts, and preserved crypt architecture; HG-NiN is defined by the presence of marked nuclear atypia, distorted crypt architecture and nuclear stratification extending to the luminal surface.

Cell culture and heat shock experiments. HeLa cells were grown in D-MEM (Sigma) supplemented with 5% heat inactivated serum, 1% L-Glutamine, in a humidified atmosphere of 5% CO₂, at 37°C. For the heat shock experiments HeLa cells were incubated for 60, 120 and 180 min at 43°C in a humidified atmosphere of 5% CO₂. HeLa cells at various time after heat shock treatment were washed in PBS, scraped and centrifuged at 1000 g for 2 min. The cell pellet was washed with 500 μ l of buffer B (HEPES 10 mM pH 7.9, KCl 10 mM, MgCl₂ 2 mM, EDTA 200 μ M), centrifuged at 1000 g 2 min and lysed in buffer B with triton X100 1%, leupeptin 4 μ g/ml and aprotinin 1 μ g/ml on ice for 30 min. The cell suspension was then centrifuged at 3000 g at 4°C for 5 min, and the nuclear pellet was recovered and further washed with PBS. The nuclear fraction was stored at -20°C until used.

SDS-PAGE electrophoresis and immunoblot. Sodium dodecylsulphate-polyacrylamide gel electrophoresis was



essentially by the method of Laemmli (18), with 5% stacking gel and 15% separating gel. Immunoblot was performed by transferring proteins to nitrocellulose sheets (Bio-Rad Laboratories) following the methods of Towbin *et al* (19). Immunodetection was performed employing anti-GSTO1 serum and was revealed by peroxidase-labeled anti-rabbit IgG (Sigma) and BM Chemiluminescence Blotting Substrate (POD) (Roche).

Immunofluorescence microscopy. HeLa cells were fixed in 4% paraformaldehyde for 20 min on ice; at the end of incubation paraformaldehyde was removed and the cells were washed in PBS. For the blocking step the cells were incubated in 8% milk with 1% Triton X-100 in PBS for 30 min at room temperature. Then the cells were incubated for 60 min at room temperature with anti-GSTO1 serum diluted 1:100 in 0.8% milk and 0.1% Triton X-100. After rinsing twice in PBS, the cells were incubated for 30 min with the secondary anti-rabbit fluorescein labelled antibody (Sigma) diluted 1:100 in PBS. Images were captured using a Leica DM microscope (Leica, Germany).

Protein determination. Protein concentrations were determined using BCA method (Sigma) following the manufacturer's instruction.

Statistical analysis. Variables corresponding to the percentage of GSTO1-positive cells (+, ++ or +++, corresponding to <25, <50 or >50%), and to the prevalent subcellular localization of GSTO1 staining (nuclear, cytoplasmic or diffuse) in Barrett's epithelium were analyzed by the χ^2 test (GraphPad Prism Software).

Results

Subjects. Forty-six patients, 33 male and 12 female, with a mean age of 62.8 (± 14) were included into the study. The predominant symptoms recorded before diagnostic endoscopy were: heartburn in 24/46 (52.2%) patients, regurgitation in 11/46 (23.9%), non-cardiac chest pain in 5/46 (10.9%), epigastric pain in 3/46 (6.5%), chronic cough in 2/46 (4.3%) and dysphagia in 1/46 (2.2%).

Endoscopic findings detected in the selected patients at the time of diagnosis were: absence of esophageal flogosis in 32/46 (69.6%) patients, from A to D grade of esophageal flogosis in 12/46 (26.1%) and AC in 2/46 (4.3%).

Short-segment Barrett's esophagus (SSBE) (<3 cm) was detected in 28/44 (63.6%) and long-segment Barrett's esophagus (LSBE) (>3 cm) in 16/44 (36.4%). Among the selected patients with BE (44/46) NiN was absent in 22/44 (50%), low-grade NiN (LG-NiN) was present in 7/44 (15.9%), high-grade NiN (HG-NiN) in 9/44 (20.5%) and indefinite grade of NiN in 6/44 (13.6%).

Infection with *H. pylori* was histologically detected in gastric biopsies in 8/45 (17.8%) of selected patients. No previous treatment with proton pump inhibitors (PPI) or histamine H2 receptor antagonists had been performed within the previous year in all patients.

Immunohistochemistry of GSTO1. In the 46 biopsies of the lower esophagus studied, immunohistochemically detectable

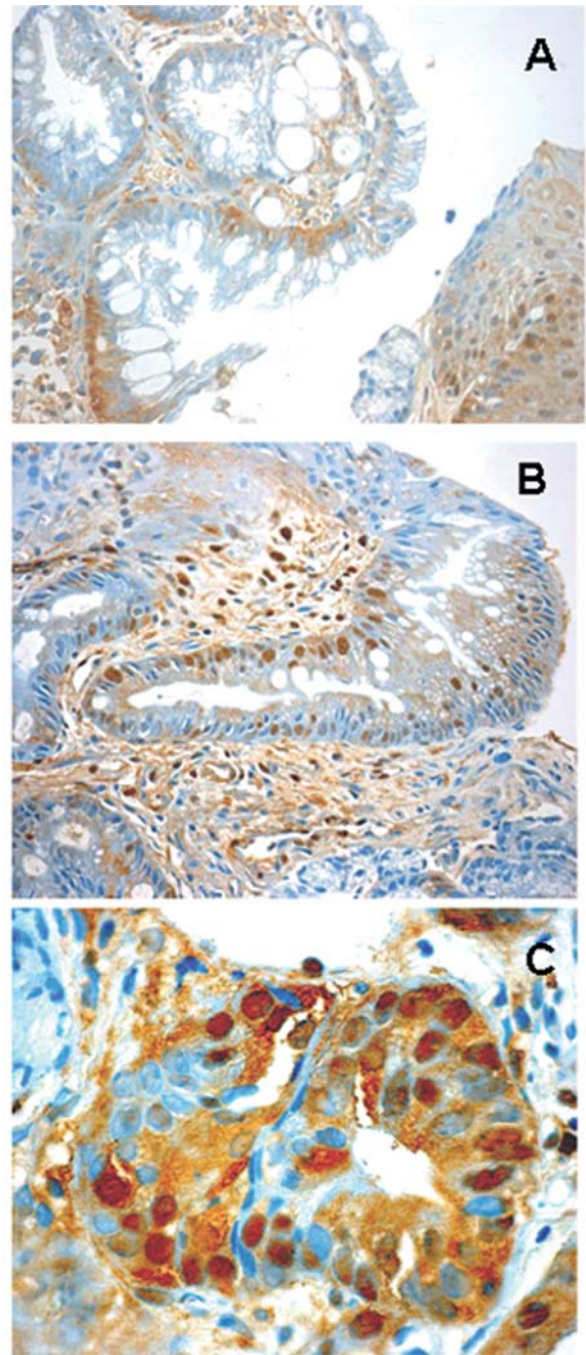

Figure 1. Immunolocalisation of GSTO1 in esophageal biopsies of subjects with Barrett's disease. Counterstaining: haematoxylin. (A) Barrett's esophagus without NiN. GSTO1 staining involves the cytoplasm of the metaplastic cells and appears to be more intense in the basal portion of the cells, while most nuclei stain negative. Original magnification x400. (B) Low-grade NiN, many dysplastic cells show a selective nuclear staining for GSTO1. Original magnification x400. (C) High-grade NiN, glandular acinus with intense and selective nuclear staining in most cells. Original magnification x1000.

GSTO1 was found to be localized in the surrounding esophageal epithelium, cardiac and fundic mucosa, and diffuse low-grade staining was found in the mesenchyma between the glands (Fig. 1A and B). Particularly intense staining was found in endothelial cells. Among the 44 patients with BE, absence of NiN was found in 22, while 7 showed low-grade NiN, and 9 high-grade NiN; 6 were indefinite for NiN.

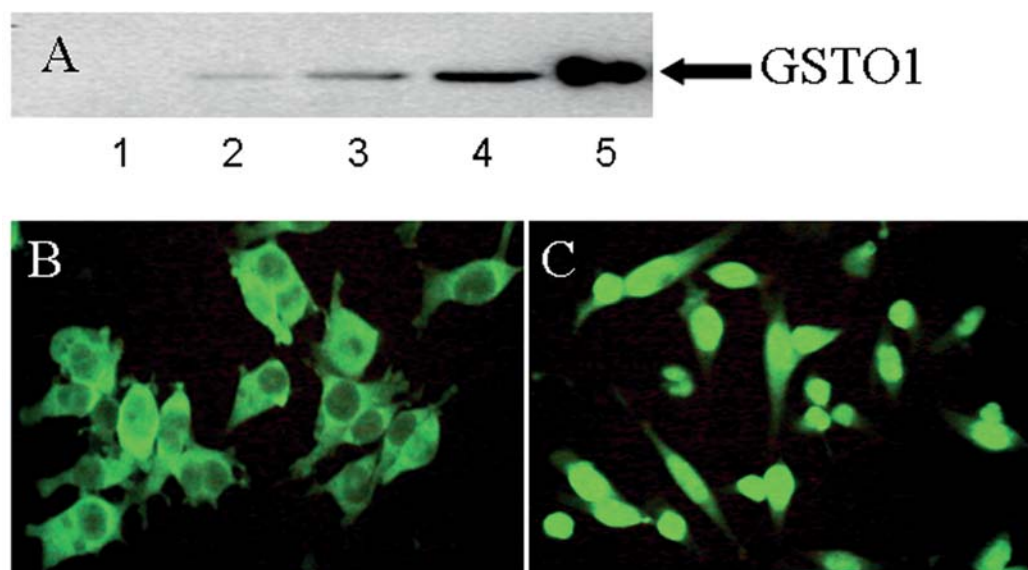

Figure 2. Effect of heat shock treatment at 43°C on subcellular localization of GSTO1 in HeLa cells. In (A) nuclear extracts of HeLa cells at different time intervals after initiation of thermal shock lane 1, control culture; lane 2, 60 min; lane 3, 120 min; lane 4, 180 min; Lane 5 human recombinant GSTO1. In (B) and (C), immunofluorescence of GSTO1 before and after 180 min of heat shock, respectively.

Among the 22 cases of Barrett's disease without NiN, 5/22 cases had <25% cells (+) stained positive for GSTO, 9/22 had 50% (++) and 8 >50% positive cells (+++). Among these cases without NiN, 4 showed prevalent nuclear localization, 13 cytoplasmic localization (Fig. 1A), and 5 diffuse cellular staining; no correlation was found between the proportion of cells stained and the localization of the staining. Out of the 22 cases with NiN, all the 7 cases (4+ and 3++) with low-grade NiN and the 9 cases with high-grade NiN (5++ and 4+++) showed prevalent nuclear localization of GSTO1 immunostaining (Fig. 1B and C). The prevalence of nuclear localization of GSTO1 among the cases with NiN was significantly higher than among cases without NiN ($P < 0.0001$). Out of the 6 cases not determined for NiN, 2 showed nuclear, 2 cytoplasmic and 2 diffuse staining. Of the 2 cases of adenocarcinoma of the esophagus, one case (+++) showed prevalent nuclear localization, and the other showed prevalent nuclear localization in the more differentiated areas (+++), and diffuse staining in the less differentiated (++).

Heat shock treatment. To investigate whether in human cells GSTO1 maintains the shock protein properties found in mice, HeLa cells, that were found to express GSTO1, were subjected to thermal stress at 43°C for different times. The nuclear translocation of immunoreactive protein to the nucleus started at the end of the first hour of incubation and reached the maximum level in 3 h (Fig. 2A). The nuclear translocation of GSTO1 was confirmed by immunofluorescence studies that showed the negative image of the nucleus in control cells (Fig. 2B), and the prevalent nuclear positivity after thermal shock (Fig. 2C).

Discussion

The glutathione transferases omega (GSTOs) are a new class of glutathione transferase that show a series of distinctive features which could make them relevant for cancer

progression. In mice GSTO1 acts as a shock protein, translocating into the nucleus as a consequence of thermal stress, while in murine leukemia cells its overexpression was found to associate with increased resistance to ionizing radiations (8). Increased expression of GSTO was found also in cisplatin-resistant ovarian cancer SKOV3 cells (20) and polymorphisms of the two GSTO genes found in humans (GSTO1, GSTO2) have been associated with the risk of hepatocellular carcinoma, cholangiocarcinoma, breast cancer and ovarian cancer (15,16).

In Barrett's esophagus the progression to invasive AC may develop through stages from metaplasia to increasing grade of NiN. Esophageal carcinogenesis is thus a multistep process of genetic instability due to the accumulation of the successive mutations in the columnar intestinal epithelial cells of BE, that lead to NiN and eventually to the cancer (5).

In the present work we found a selective nuclear localization of GSTO1 in all biopsies with NiN, while diffuse or selective cytoplasmic staining was found only in most BE biopsies without signs NiN. Our main finding was thus that the selective nuclear translocation of GSTO1 is a marker of NiN in Barrett's esophagus, suggesting a possible use of GSTO1 immunostaining for improving the diagnosis of NiN in BE. In addition we found, for the first time, that human GSTO1 translocates into the nucleus as a consequence of heat shock in human cancer cells. Although the biological consequences of the nuclear translocation of GSTO1 in Barrett cells are unknown, this finding supports the hypothesis that the nuclear translocation of GSTO1 is involved in the mechanisms of adaptation of dysplastic cells to the hostile environment of the lower esophagus, thus participating to the neoplastic progression towards esophageal cancer.

The involvement of GSTO1 translocation could extend beyond the simple adaptation to dysplastic environment, in fact among the several functions of GSTO1 ascertained until now, some could directly influence the mechanisms controlling cell proliferation and differentiation, in particular the



ferase activity of GSTO1 (8,11) might be involved in the control of redox-regulated transcription factors or signalling elements, such as AP-1 or NF- κ B, a function already demonstrated for other proteins such as thioredoxin (21,22). In view of this, understanding the functional effects of the polymorphism found to be associated with increased susceptibility to cancer could help in understanding the precise role of GSTOs in cancer progression.

In conclusion, the nuclear translocation of GSTO1 in Barrett's NiN suggests a specific function of human GSTO1 in the progression of esophageal cancer. Although further studies are needed to establish the precise biological relevance of this phenomenon and the functions of the translocated protein, the subcellular localization of GSTO1 in biptic specimens could provide, in addition to P53 and Ki67, a useful immunohistochemical diagnostic tool to increase specificity and sensitivity of the diagnosis of NiN in the Barrett's disease.

Acknowledgements

This study was supported by a 2007 PRIN grant of the Italian Ministry of University.

References

- Winters C Jr, Spurling TJ, Chobanian SJ, *et al*: Barrett's esophagus. A prevalent, occult complication of gastroesophageal reflux disease. *Gastroenterology* 92: 118-124, 1987.
- Csendes A, Smok G, Burdiles P, Korn O, Gradiz M, Rojas J and Recio M: Prevalence of intestinal metaplasia according to the length of the specialized columnar epithelium lining the distal esophagus in patients with gastroesophageal reflux. *Dis Esophagus* 16: 24-28, 2003.
- Falk JW: Barrett's esophagus. *Gastroenterology* 122: 1569-1591, 2002.
- Cameron AJ, Lomboy CT, Pera M and Carpenter HA: Adenocarcinoma of the esophagogastric junction and Barrett's esophagus. *Gastroenterology* 109: 1541-1546, 1995.
- Pera M, Cameron AJ, Trastek VF, *et al*: Increasing incidence of adenocarcinoma of the esophagus and esophagogastric junction. *Gastroenterology* 104: 510-513, 1993.
- Cameron AJ, Ott BJ and Payne WS: The incidence of adenocarcinoma in columnar-lined (Barrett's) esophagus. *N Engl J Med* 313: 857-859, 1985.
- Board PG, Coggan M, Chelvanayagam G, Eastaugh S, Jermini LS, Schulte GK, Danley DE, Hoth LR, Griffor MC, Kamath AV, Rosner MH, Chrnyk BA, Perreagaux DE, Gabel CA, Georghean FK and Pandit J: Identification, characterization, and crystal structures of the Omega Class Glutathione Transferases. *J Biol Chem* 275: 24798-24806, 2000.
- Kodym R, Calins P and Story M: The cloning and characterization of a new stress response protein a mammalian member of a family of teta class glutathione S-transferase-like protein. *J Biol Chem* 274: 5131-5137, 1999.
- Maellaro E, Del Bello B, Sugherini L, Santucci A, Comporti M and Casini AF: Purification and characterization of glutathione-dependent dehydroascorbate reductase from rat liver. *Biochem J* 301: 471-476, 1994.
- Xu DP, Washburn MP, Sun GP and Wells WW: Purification and characterization of a glutathione-dependent dehydroascorbate reductase from human erythrocytes. *Biochem Biophys Res Commun* 221: 117-121, 1996.
- Schmuck EM, Board PG, Whitbread AK, Tetlow N, Blackburn AC and Masoumi A: Characterization of the monomethylarsonate reductase and dehydroascorbate reductase activity of Omega class glutathione transferase variant. *Pharmacogenet Genomics* 15: 493-501, 2005.
- Ishikawa KA, Casini AF and Nishikimi M: Molecular cloning and functional expression of rat liver glutathione-dependent dehydroascorbate reductase. *J Biol Chem* 273: 28708-28712, 1998.
- Whitbread AK, Masoumi A, Tetlow N, Schmuck E, Coggan M and Board PG: Characterization of the omega class of glutathione transferases. *Methods Enzymol* 401: 78-102, 2005.
- Whitbread AK, Tetlow N, Eyre HJ, Sutherland GR and Board PG: Characterization of human Omega class glutathione transferase genes and associated polymorphisms. *Pharmacogenetics* 13: 131-144, 2003.
- Marahatta SB, Punyarit P, Bhudisawasdi V, Paupairoj A, Wongkham S and Petmitr S: Polymorphism of glutathione S-transferase Omega gene and risk of cancer. *Cancer Lett* 236: 276-281, 2006.
- Pangstaporn W, Rochanawutanon M, Wilailak S, Linasamita V, Weerakiat S and Petmitr S: Genetic alteration in chromosome 10q24.3 and glutathione S-transferase Omega 2 polymorphism in ovarian cancer. *J Exp Clin Cancer Res* 25: 107-114, 2006.
- Spechler SJ, Robbins AH, Rubins HB, Vincent ME, Heeren T, Doos WG, Colton T and Schimmel EM: Adenocarcinoma and Barrett's esophagus. An overrated risk? *Gastroenterology* 87: 927-933, 1984.
- Laemmli UK: Cleavage of structural proteins during the assembly of the head of bacteriophage T4. *Nature* 227: 680-685, 1970.
- Towbin H, Staehelin P and Gordon J: Electrophoretic transfer of protein from polyacrylamide gels to nitrocellulose sheets: procedure and some applications. *Proc Natl Acad Sci USA* 76: 4350-4354, 1976.
- Yan XD, Pan LY, Yuan Y, Lang JH and Mao N: Identification of platinum-resistance associated proteins through proteomic analysis of human ovarian cancer cells and their platinum-resistant sublines. *J Proteome Res* 6: 772-780, 2007.
- Weichsel A, Casdaska JR, Powis G and Montfort WR: Crystal structures of reduced, oxidized, and mutated human thioredoxin: evidence for a regulatory homodimer. *Structures* 4: 735-751, 1996.
- Arner ES and Holmgren A: Physiological functions of thioredoxin and thioredoxin reductase. *Eur J Biochem* 267: 6102-6109, 2000.